

Conflict of interest

The authors declare no conflict of interest.

Bibliografía

1. Miller IM, Ellervik C, Yazdanyar S, Jemec GB. Meta-analysis of psoriasis, cardiovascular disease, and associated risk factors. *J Am Acad Dermatol.* 2013;69:1014–24.
2. Hugh J, Van Voorhees AS, Nijhawan RI, Bagel J, Lebwohl M, Blauvelt A, et al. From the Medical Board of the National Psoriasis Foundation: the risk of cardiovascular disease in individuals with psoriasis and the potential impact of current therapies. *J Am Acad Dermatol.* 2014;70:168–77.
3. González-Gay MA, González-Vela C, González-Juanatey C. Psoriasis: a skin disease associated with increased cardiovascular risk. *Actas Dermosifiliogr.* 2012;103:595–8.
4. Gisondi P, Girolomoni G. Cardiometabolic comorbidities and the approach to patients with psoriasis. *Actas Dermosifiliogr.* 2009;100 Suppl. 2:14–21.
5. Skiveren J, Philipsen P, Therman G. Patients with psoriasis have insufficient knowledge of their risk of atherothrombotic disease and metabolic syndrome. *Clin Exp Dermatol.* 2015;40:600–4.
6. Gallefoss F, Bakke PS. Impact of patient education and self-management on morbidity in asthmatics and patients with chronic obstructive pulmonary disease. *Respir Med.* 2000;94:279–87.
7. Bryan TJ, Estrada CA, Castiglioni A, Snyder ED. Impact of an educational intervention on provider knowledge, attitudes, and comfort level regarding counseling women ages 40–49 about breast cancer screening. *J Multidiscip Healthc.* 2015;8:209–16.

F. Mota^{a,*}, M. Selores^{a,b,c}, T. Torres^{a,b,c}

^a *Department of Dermatology, Centro Hospitalar do Porto, Portugal*

^b *Dermatology Research Unit, Centro Hospitalar do Porto, Portugal*

^c *Unit for Multidisciplinary Research in Biomedicine, Instituto de Ciências Biomédicas Abel Salazar, University of Porto, Portugal*

*Corresponding author.

E-mail address: fernandojrmota@gmail.com (F. Mota).

<http://dx.doi.org/10.1016/j.ad.2015.12.011>

A case of Birt-Hogg-Dubé syndrome presenting with a single pedunculated fibrofolliculoma and a novel FLCN gene mutation



Un caso de síndrome de Birt-Hogg-Dubé presentando con un único fibrofolliculoma pediculado y una novedosa mutación en el gen FLCN

To the Editor:

In 1997, Birt, Hogg, and Dubé described multiple firm papules on the scalp, forehead, face, and neck in 15 persons belonging to a family of 70 individuals spanning 3 generations.¹ The skin lesions were classified as 3 benign variants of hair follicle hamartomas: fibrofolliculomas, trichodiscomas, and acrochordons. This triad was later designated as the Birt-Hogg-Dubé syndrome (BHDS) (Online Mendelian Inheritance in Man catalog number, #135150).

A number of cases of BHDS have been identified since the original description was published, and significant associations have been reported, particularly with multiple lung cysts^{2,3} and renal cancer.^{2–4} A study in 2002 found that patients with BHDS have a 9.3-fold risk of developing renal tumors and a 32.3-fold risk of spontaneous pneumothorax.²

Case description

A 28-year-old man presented to our department with a 1-year history of skin lesions on the nose. The patient's past medical history was unremarkable, except for 2 spontaneous

pneumothoraces at the age of 19 and 23 years. The patient also mentioned that his mother underwent right nephrectomy for a renal tumor at the age of 38 years.

Physical examination revealed 2 wine-colored, pedunculated papules, 1 measuring 3 mm on the right side of the columella, the other measuring 2 mm on the left alar rim (Fig. 1A and B). No other significant alterations were observed on examination.

Both lesions were excised. Histological examination of the papule from the left alar rim was compatible with a vascular hamartoma. The lesion from the columella showed features compatible with a fibrofolliculoma (Fig. 2A and B).

Sequencing of the coding exons (exons 4–14) and the intron-exon boundaries of the *FLCN* gene revealed a heterozygous *FLCN*:c.50G>C missense variant (p.Arg17Pro) in exon 4, both in the patient and in his mother. Numerous small cysts were observed in the basal regions of both lungs on computed tomography (CT) of the chest (Fig. 1C).

Applying the diagnostic criteria of the European BHD Consortium (Table 1),⁵ we made a diagnosis of BHDS based on 1 major criterion (an *FLCN* germline mutation) and 2 minor criteria (multiple lung cysts and a first-degree relative with BHDS).

Currently, the patient remains under regular follow-up because of the increased risk of developing renal cancer. Additionally, the patient's first-degree relatives have been referred for gene analysis.

BHDS is an inherited autosomal dominant disorder caused by germline mutations of the folliculin (*FLCN*) gene located on chromosome 17(17p11.2).⁵ BHDS-associated renal tumors display inactivation of the wild-type *FLCN* allele (for example, loss of heterozygosity, mutation, methylation), confirming that *FLCN* is a tumor suppressor gene that fits the classic 2-hit model.^{6,7} This gene encodes folliculin, a 579 amino acid protein expressed in a variety of tissues

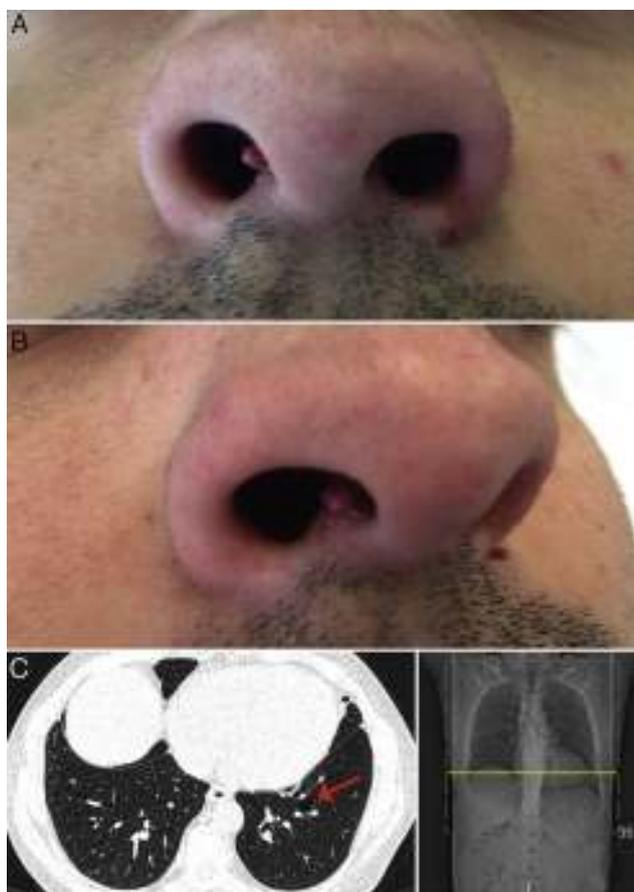

Figure 1 (A and B) Pedunculated papules on the columella and left alar rim. (C) Axial CT image demonstrating lung cysts in the basal regions (arrow).

including stromal cells, the distal nephron, and type I pneumocytes, as well in the skin and skin appendages.⁸ This widespread expression of folliculin may explain the multisystem involvement of BHD. Despite some recent research implicating possible interference with the energy-sensing mammalian target of rapamycin (mTOR) pathway in BHD, the precise role of folliculin remains unknown. Most of the reported pathogenic *FLCN* mutations are of frameshift

Table 1 Diagnostic criteria of the European BHD Consortium.

Major	At least 5 fibrofolliculomas or trichodiscomas with onset in adult life and with at least 1 confirmed histopathologically A pathogenic <i>FLCN</i> germline mutation
Minor	Multiple lung cysts: bilateral basal cysts with no other apparent cause, with or without spontaneous pneumothorax Multifocal or bilateral renal cancer of early onset (>50 years), or renal cancer of mixed chromophobe and oncocytic histology A first-degree relative with Birt-Hogg-Dubé syndrome

Diagnosis of Birt-Hogg-Dubé syndrome requires the presence of 1 major or 2 minor criteria.

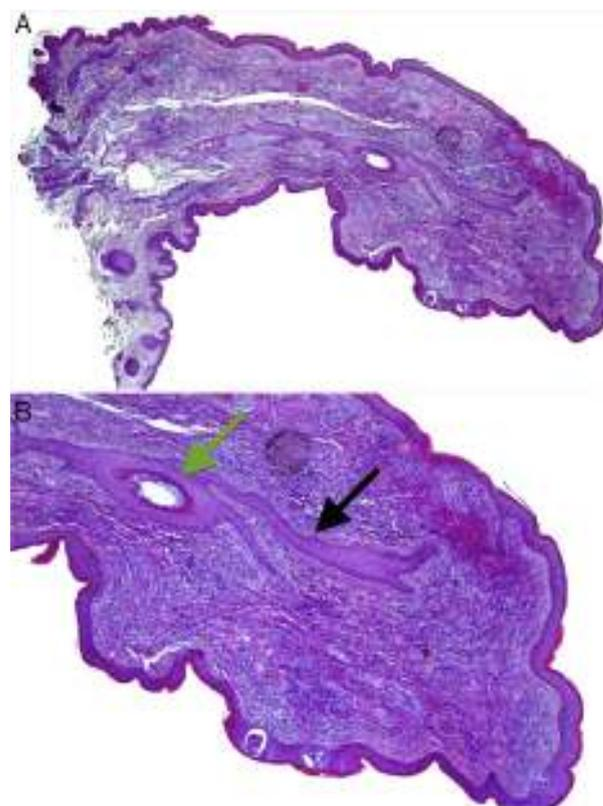

Figure 2 (A) Histopathology of the papule located on the columella. Hematoxylin and eosin, original magnification 20 \times . (B) A central hair follicle (green arrow) with anastomosing bands of follicular epithelium extending from the central hair follicle into the adjacent stroma (black arrows), compatible with a fibrofolliculoma. Hematoxylin and eosin, original magnification 100 \times .

or nonsense types, which result in protein truncation.⁹ In contrast, the mutation identified in our patient, the heterozygous *FLCN*:c.50G>C, is a missense variant in exon 4 and has not previously been described in any patient or control.

In addition to identification of this novel mutation, our case is of particular interest because of the pedunculated clinical appearance of the fibrofolliculoma. Most cases of fibrofolliculoma and trichodiscoma present as multiple, dome-shaped, skin-colored or whitish papules on the face and neck. As observed in the majority of patients with BHD, the skin lesions in our patient arose after the age of 20 years; however, it is estimated that 25% of all *FLCN*-mutation carriers older than 20 years will never develop skin lesions.¹⁰

As with the skin lesions, the involvement of internal organs in BHD tends to develop after the second decade of life. The reported age range of renal cancer is of 25–75 years,⁵ and that of spontaneous pneumothoraces is of 22–71 years.³ Accordingly, the recommended screening of asymptomatic *FLCN*-mutation carriers should start at 20 years of age. There is no clear indication for routine CT-scanning of the lungs, and preventive measures are aimed largely at the early recognition and treatment of renal cancer. Annual renal MRI scans appear to be the best available screening method, with a high sensitivity and an absence of ionizing radiation. Whenever a pathogenic mutation is detected,

gene analysis aimed at identifying and counseling asymptomatic family members should be offered.⁵

Our case underlines the importance of considering BHDS in the differential diagnosis of facial papules, even if inconspicuous or of atypical morphology. This is especially important if a positive personal or family history of pneumothorax or renal tumors is discovered. Finally, an early diagnosis of BHDS should be followed up with appropriate screening for renal cancer, not only for affected patients but also for their relatives who carry the *FLCN* mutation, improving their outcomes.

Ethical disclosures

Protection of human and animal subjects. The authors declare that the procedures followed were in accordance with the regulations of the relevant clinical research ethics committee and with those of the Code of Ethics of the World Medical Association (Declaration of Helsinki).

Confidentiality of data. The authors declare that no patient data appear in this article.

Right to privacy and informed consent. The authors declare that no patient data appears in this article.

Conflict of interest

The authors declare no conflict of interest.

Acknowledgment

We would like to thank Dr. J. Pardal, MD from the Department of Pathological Anatomy, Centro Hospitalar São João EPE in Oporto, Portugal, for providing the histologic images.

Bibliografía

1. Birt AR, Hogg GR, Dube WJ. Hereditary multiple fibrofolliculomas with trichodiscomas and acrochordons. *Arch Dermatol.* 1977;113:1674–7.
2. Zbar B, Alvord WG, Glenn G, Turner M, Pavlovich CP, Schmidt L, et al. Risk of renal and colonic neoplasms and spontaneous pneumothorax in the Birt-Hogg-Dubé syndrome. *Cancer Epidemiol Biomarkers Prev.* 2002;11:393–400.
3. Toro JR, Pautler SE, Stewart L, Glenn GM, Weinreich M, Toure O, et al. Lung cysts, spontaneous pneumothorax, and genetic associations in 89 families with Birt-Hogg-Dubé syndrome. *Am J Respir Crit Care Med.* 2007;175:1044–53.
4. Pavlovich CP, Grubb RL 3rd, Hurley K, Glenn GM, Toro J, Schmidt LS, et al. Evaluation and management of renal tumors in the Birt-Hogg-Dubé syndrome. *J Urol.* 2005;173:1482–6.
5. Menko FH, van Steensel MA, Giraud S, Friis-Hansen L, Richard S, Ungari S, et al. Birt-Hogg-Dubé syndrome: diagnosis and management. *Lancet Oncol.* 2009;10:1199–206.
6. Benusiglio PR. The Birt-Hogg-Dubé cancer predisposition syndrome: current challenges. *Intractable Rare Dis Res.* 2015;4:162–3.
7. Schmidt LS, Linehan WM. Molecular genetics and clinical features of Birt-Hogg-Dubé syndrome. *Nat Rev Urol.* 2015;12:558–69.
8. Nickerson ML, Warren MB, Toro JR, Matrosova V, Glenn G, Turner ML, et al. Mutations in a novel gene lead to kidney tumors, lung wall defects, and benign tumors of the hair follicle in patients with the Birt-Hogg-Dubé syndrome. *Cancer Cell.* 2002;2:157–64.
9. Baba M, Furihata M, Hong SB, Tessarollo L, Haines DC, Sout-hon E, et al. Kidney-targeted Birt-Hogg-Dubé gene inactivation in a mouse model: Erk1/2 and Akt-mTOR activation, cell hyperproliferation, and polycystic kidneys. *J Natl Cancer Inst.* 2008;100:140–54.
10. Wei MH, Blake PW, Shevchenko J, Toro JR. The folliculin mutation database: an online database of mutations associated with Birt-Hogg-Dubé syndrome. *Hum Mutat.* 2009;30:E880–90.

A. César^{a,b,*}, T. Baudrier^a, A. Mota^{a,b}, F. Azevedo^a

^a *Department of Dermatology and Venereology, Centro Hospitalar São João EPE, Porto, Portugal*

^b *Faculty of Medicine, University of Porto, Porto, Portugal*

* Corresponding author.

E-mail address: arturjfc@gmail.com (A. César).

<http://dx.doi.org/10.1016/j.ad.2015.12.010>