

NOVELTIES IN DERMATOLOGY

Laser-Assisted Drug Delivery $\stackrel{\star}{\sim}$



A. Alegre-Sánchez,* N. Jiménez-Gómez, P. Boixeda

Unidad de Láser, Servicio de Dermatología, Hospital Universitario Ramón y Cajal, Madrid, España

Received 20 May 2018; accepted 13 July 2018 Available online 7 November 2018

KEYWORDS

Laser-assisted drug delivery; Ablative fractional laser; CO₂ laser; Hypertrophic scars; Keloid scars Abstract Absorption of topical products through the epidermis is limited by the skin's barrier function. Numerous techniques and agents such as microneedling, dermabrasion, radiofrequency, and lasers have been used to increase penetration within an approach known as transdermal drug delivery. One of these techniques is laser-assisted drug delivery (LADD), which often uses ablative fractional lasers (CO_2 or erbium:YAG lasers) because of their capacity to produce microscopic ablated channels. The parameters in LADD need to be adjusted to the patient, the skin condition and its location, and the drug. LADD has been used with various topical products, such as corticosteroids, photosensitizers, and immunotherapy agents (imiquimod or 5-fluorouracil) to treat numerous conditions, including scars, nonmelanoma skin cancer, and photodamage. LADD is a promising technique that enhances the absorption of topical molecules while adding the synergic effect of the laser.

© 2018 Elsevier España, S.L.U. and AEDV. Published by Elsevier España, S.L.U. All rights reserved.

PALABRAS CLAVE

Vehiculización de fármacos asistida por láser; Láser fraccional ablativo; Láser CO₂; Cicatrices hipertróficas; Queloides

Vehiculización de fármacos asistida por láser

Resumen La absorción de productos tópicos a través de la epidermis está limitada por la función de barrera cutánea. Existen distintas técnicas, tales como el *microneedling*, la dermoabrasión, la radiofrecuencia o los láseres, que se han empleado para aumentar la absorción de estas sustancias en una estrategia conocida como vehiculización transdérmica de fármacos. Entre estas técnicas destaca la vehiculización de fármacos asistida por láseres (VFAL), especialmente láseres fraccionales ablativos (CO₂/Er:YAG), por su capacidad de generar canales de microablación. En la VFAL se deben ajustar los parámetros en función del tipo de paciente, la dermatosis, la localización y el fármaco empleado. Se ha estudiado la VFAL en el uso de

* Corresponding author.

^{*} Please cite this article as: Alegre-Sánchez A, Jiménez-Gómez N, Boixeda P. Vehiculización de fármacos asistida por láser. Actas Dermosifiliogr. 2018;109:858–867.

E-mail address: adrian.alegresanchez@gmail.com (A. Alegre-Sánchez).

^{1578-2190/© 2018} Elsevier España, S.L.U. and AEDV. Published by Elsevier España, S.L.U. All rights reserved.

corticoides, fotosensibilizantes o inmunoterapia tópica (imiquimod o 5-fluorouracilo), entre otros, y en múltiples indicaciones: cicatrices, cáncer cutáneo no melanoma, fotodaño, etc. La VFAL es una técnica prometedora que permite aumentar la absorción de moléculas tópicas consiguiendo, además, el efecto sinérgico del láser.

© 2018 Elsevier España, S.L.U. y AEDV. Publicado por Elsevier España, S.L.U. Todos los derechos reservados.

Introduction

One of the most typical parts of the dermatologist's work is that of prescribing topical treatments to induce a local effect against a skin disease. However, absorption of these agents is limited by the skin's main function as a barrier to the external environment. Given its composition and location as the outermost layer, the stratum corneum is the key player in this defense function.¹

It is estimated that around 1%-5% of topical preparations cross an intact epidermis.² The epidermis can be crossed via 3 pathways: (1) the intercellular pathway, through which the most lipophilic substances are absorbed via the desmosomes in the spaces between cells; 2) the transcellular pathway, across the aqueous pores of the keratinocytes; and 3) the transappendageal pathway, which is mainly across hair follicles and, to a lesser extent, acrosyringea.³

We must also take account of the intrinsic properties of the drug that directly affect absorption. According to the Fick laws of diffusion, the flux of absorption is determined not only by differences in the concentration of drug absorbed between the external environment and the dermis, but also by the solubility and diffusion coefficient of the drug. The heaviest molecules, ie, those with the highest molecular weight, diffuse more slowly than smaller or neutral molecules. Lipophilic and hydrophobic substances make their way across the dermis more quickly.⁴

Topical drugs can be more easily absorbed by means of physical methods in what is known as transdermal delivery. One of the main methods involves lasers, which have led to exponential growth in the use of the technique known as laser-assisted drug delivery (LADD).¹

Transdermal Drug Delivery

Transdermal drug delivery involves assisted transport of substances across the epidermis using various physical methods. This promising method of drug delivery to the body makes it possible to increase the absorption achieved with respect to topical delivery. In addition, oral delivery often entails problems of real bioavailability owing to the first-pass effect and may be limited by the greater risk of adverse effects. Studies on transdermal drug delivery have investigated scraping, dermabrasion, microneedling, pressure waves, vacuum effect, and lasers. These modalities have been used to delivery various types of drugs and substances, such as triamcinolone, methyl aminolevulinic acid (MAL), 5-fluorouracil, and methotrexate.⁵⁻¹¹

Few studies have compared the efficacy of the various techniques available. One well-designed study compared the efficacy of topical MAL with that of photodynamic therapy (PDT) after application of MAL in addition to various physical methods, such as ablative fractional laser (AFL), nonablative fractional laser (NAFL), curettage, dermabrasion, and microneedling.¹² The authors concluded that there were no differences in the formation of protoporphyrin IX after application of MAL alone or in combination with NAFL. However, the remaining techniques did prove superior with respect to formation of protoporphyrin IX. The most effective of all was AFL. These results have been confirmed, at least partially, by subsequent studies; therefore, AFLs are currently considered the most effective drug delivery technique.^{13,14}

Laser-Assisted Drug Delivery: General Considerations

Lasers

Different types of laser have been used for LADD. Each type is more or less effective, although it is also important to know the individual safety profile. In practical terms, we can divide the lasers used in LADD into 4 groups: (1) Fully ablative lasers, such as the carbon dioxide (CO_2) laser (10 600 nm) or the erbium-doped yttrium aluminum garnet (Er:YAG) laser (2940 nm), whose main chromophore is water and which lead to heating and total vaporization of the skin; (2) AFLs, which are the same as the previous group, although when used fractionally, they lead to columns of thermal injury, which are microscopic treatment zones (MTZs); (3) NAFL, which are similar to the previous group and include lasers such as the erbium fiber laser (1550 nm). These also produce MTZs, although in the columns, only heating of the skin is observed, with no ablation of the dermal-epidermal junction; and (4) Nonablative dermal remodelling lasers. This group includes all lasers with chromophores other than water but which have been used to induce greater drug absorption. They also include lasers for the treatment of vascular anomalies, such as the 585/595nm pulsed dye laser or the neodymium-doped YAG laser (1064 nm).¹⁵ The characteristics of AFL have led it to be the most widely studied in LADD, followed by NAFL (Fig. 1).

While the risk of adverse effects such as erythema, vesiculation, crusting, or even scarring are lower with fractional lasers than with conventional ablative lasers, these effects may appear when high fluences and densities are applied.¹⁶⁻¹⁸ If AFLs are used for LADD, the settings must

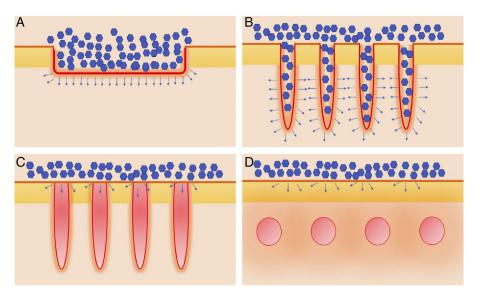

Figure 1 Various types of laser used in laser-assisted drug delivery. A, Fully ablative lasers, mainly CO_2 (10 600 nm) and Er:YAG (2940 nm). These perform full, not fractional ablation, of the epidermis, thus enabling the drug to reach the dermis. B, Ablative fractional lasers. These are a fractional version of the ablative lasers described in A. They generate microscopic ablation channels through which the drugs reach the dermis. C, Nonablative fractional lasers, such as Er:Glass 1550 nm, which generate microscopic columns of coagulated tissue without ablating the epidermis. D, Nonablative dermal remodelling. This subtype includes all those lasers with chromophores other than water, which deposit energy in the area of the chromophore, generally in the dermis, as, for example, with lasers used to treat vascular anomalies, such as the 585/595-nm pulsed dye laser or Nd:YAG (1064 nm). gr1.

be optimized to achieve the best results possible with the minimum risk.

The density of fractional lasers refers to the amount of tissue covered by the MTZs. The total density depends on both the number of channels and on the size of the laser beam. Initial studies with MAL, which were subsequently corroborated with other agents (diclofenac, tretinoin), showed that the concentrations of the product in skin increased with increases in density up to a maximum of 5%, at which point the concentrations stabilized.¹⁹⁻²² Thus, densities higher than 5% in treatment with AFL carry no clear benefits but do carry a greater risk of adverse events.

Another key parameter is the depth of the channel itself, which depends directly on laser fluence. As a general rule, we should apply higher fluences in order to reach the deeper layers of the dermis if we wish to treat conditions such as alopecia or scarring. The most superficial layers of the dermis would be appropriate for treatment of photodamage, melasma, or superficial scarring. In patients with melasma, vitiligo, or superficial nonmelanoma skin cancer, ablation restricted to the epidermis could be sufficient.²³

In the case of AFLs, drug absorption is affected by the coagulation zone (CZ) surrounding the channels, as well as by total ablation depth. The area of the CZ ranges from around 50 mm to 150 mm, depending on fluence and, in particular, laser wavelength, and is greater for CO_2 lasers (10 600 nm) than for Er:YAG lasers (2940 nm).^{24,25} The greater affinity of Er:YAG for water leads to ''purer'' ablation, with almost no heat given off around the MTZs, whereas in the case of CO_2 , a wider CZ is generated owing to the reduced affinity for water. The presence of CZs implies even greater absorption of the drug delivered across the channels, thus also explaining the superiority of AFL over modalities that do not involve the generation of heat around

the channels, as is the case in microneedling.¹² However, it is important to remember that the presence of CZs only reflects transmission of heat to the surrounding dermis, which may be associated with undesirable local reactions.²⁶

Drugs and Application Techniques

Given that lipophilic substances have a greater intrinsic ability to cross an intact epidermis, the more marked effect of LADD is observed with hydrophilic substances.⁴ Other relevant factors that affect absorption include the vehicle used, the type of preparation, and the presence of additives or excipients. Liquid and gel formulations cross the channels produced by AFL with greater affinity than more oily formulations in the form of creams or ointments.²⁷ This observation should be taken into account owing to the greater efficacy and the greater risk of adverse effects when these formulations are used.⁴

There is also some disparity between hydrophobic and hydrophilic substances and their association with penetration via the laser channels. In the case of hydrophilic substances, such as 5-fluorouracil or methotrexate, greater absorption has been detected in direct relation to AFL fluence and, therefore, the depth of the channels. However, this finding has not been confirmed in studies with hydrophobic substances such as imiquimod and lidocaine.^{8,9,23,28}

Various considerations must be taken into account with respect to the suitability of applying topical drugs directly to the dermis. First, we must ask whether the substances and excipients we intend to use are suitable for subcutaneous application. Local hypersensitivity has been reported with the application of vitamin C serum delivered via microneedling, which led to the formation of histologically

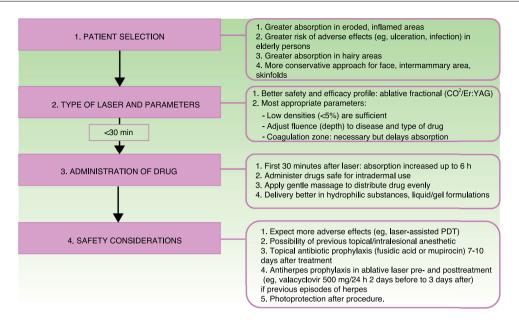

Figure 2 Laser-assisted drug delivery: steps and aspects to be taken into account. PDT indicates photodynamic therapy. gr2.

confirmed granulomas or even systemic hypersensitivity reactions.²⁹ Under ideal conditions, we would use only highly sterile products, although not all topical products are available as such. AFL itself carries some risk of bacterial infection owing to direct exposure of the dermis, and this risk increases when we apply drugs such as 5-fluorouracil, corticosteroids, and MAL.^{14,17,30,31} It is important to insist on aseptic conditions for application of LADD procedures.

Another key factor in LADD is the interval between use of the laser and application of the product to the skin. It is important to remember that the microscopic channels close with time owing to debris such as fibrin, inflammatory mediators, and keratinocytes.^{32–34} One study showed that topical application 6 hours after use of the laser increases absorption, which is most successful during the first 30 minutes. However, no increase in absorption is observed when the product is applied after 24 hours.³⁵ Figure 2 shows the appropriate steps for LADD and the considerations to be taken into account for each one.

Patients

As is the case with topical treatments, absorption of drugs using LADD depends on many characteristics that are intrinsic to the patient, the skin disease treated, and the area affected by the disease. Thus, absorption is more potent in cases of inflamed or eroded skin. Similarly, more hydrated skin exhibits greater affinity for the absorption of oily substances. Furthermore, the patient's age is important, given that atrophy, erosion, and ulceration are more likely to affect older people, who are also at greater risk of infection and take longer to recover.³⁶ Therefore, the ideal approach would be to make a correct evaluation of the patient's skin type, since there may be some atrophy due to solar elastosis in patients with low skin types, even younger patients. In such cases, laser fluence should be reduced, and in CO₂ AFL devices that allow it, pulses with a lower heat deposit should be administered to prevent pathological scarring. As for location, the drug is absorbed mainly across the transappendageal pathway through the follicles in hairy areas; therefore, the parameters for using LADD should be applied with greater caution.

Laser-Delivered Drugs

For practical purposes, we focus on 2 of the main applications of LADD: delivery of corticosteroids for hypertrophic and keloid scars and laser-assisted PDT.^{6,37-40} In addition to these 2 indications, numerous drugs have been delivered in many other dermatologic indications.^{7-9,17,23,28,41-50} Data on these studies are shown in Table 1.

Aminolevulinic Acid and Methyl 5-Aminolevulinate: Laser-Assisted Photodynamic Therapy

Some studies report enhanced absorption of aminolevulinic acid and methyl 5-aminolevulinate assisted by various types of laser, and there are even studies that use devices such as pulsed dye lasers as light sources. In the present analysis, we are interested in those studies that use lasers to deliver photosensitizers to the dermis and thus ensure greater effectiveness with PDT. Thus, studies of the usefulness of LADD in the context of PDT-both for treatment of actinic keratosis and for superficial basal cell and squamous cell carcinoma-have reported greater rates of effectiveness, but also more adverse effects (eg, crusting, pruritus, pain, and erythema).⁵¹⁻⁶⁰ Haedersdal et al.⁵⁶ demonstrated absorption rates for MAL that were 13.8 times greater with continuous-wave Er:YAG and up to 7.3 times greater with the fractional version. Similar results have been reported from animal models based on CO₂ lasers.

Drug Main Indications Assessed Design of Main Studies Outcome 1. Actinic keratosis⁴⁸ Aminolevulinic acid and 1. Response rate of 91% in 1. One session of fractional 5-MAL: laser-assisted 2. Fine nodular basal cell Er:YAG (550 µm; 22% laser-assisted PDT vs 65.6% PDT48-57 carcinoma (< 2 mm)⁵⁶ density) + PDT with in conventional PDT at 3 3. Superficial squamous cell conventional 5-MAL vs 1 months carcinoma⁵⁷ session of PDT with 2. Total response of 84% in conventional 5-MAL laser-assisted PDT vs 50% in 2. One session of fractional conventional PDT at 3 Er:YAG (550 μm; 22% months density) + PDT with 5-MAL vs 3. Total response of 84.3% 2 sessions with conventional in laser-assisted PDT vs 52% in conventional PDT at 3 PDT months 3. Two sessions of fractional Er:YAG (550 μm; 22% density) + PDT with 5-MAL vs 2 sessions of conventional PDT TCA35,58,59 Hypertrophic and keloid Fractional Er:YAG (first pass Improvement in both cases. scars 150-200 µm without No significant differences coagulation; second pass compared with postlaser $300-400 \,\mu m$ with intralesional or topical coagulation; 22% corticosteroids, although density) + intralesional TCA tolerance is much better 10% vs fractional with topical delivery and Er: YAG + topical patient preference is corticosteroids greater (desoximetasone 0.25%). Four sessions with intervals of 6 weeks35 Methotrexate⁹ Studies of absorption in an Topical application after Better outcome for animal model (murine) continuous-wave Er:YAG absorption with LADD (3-80 2940 nm vs electroporation times greater than topical treatment alone depending on fluence) vs electroporation (2 times greater than topical treatment alone) Imiquimod²² Studies on absorption in an 0.4% aqueous formulation of Similar intradermal imiquimod after fractional concentrations with the animal model (murine) with Er: YAG 2940 nm various types of laser 0.4% aqueous formulation in LADD and with topical imiquimod 5% cream Ingenol mebutate43 Bowen disease Complete response in 88.9% Ingenol mebutate 0.015% for 3 days on the face and of patients treated using 0.05% for 2 days on the rest LADD vs 12.5% with ingenol of the body; preceded or mebutate alone

not by fractional CO_2 laser on the first day of treatment (100 mJ; 100 spot/cm²)

Table 1	Medications I	Used in	Laser-Assisted	Drug	Deliverv.

Table 1 (Continued)

Drug	Main Indications Assessed	Design of Main Studies	Outcome
5-Fluorouracil ^{7,11}	 Absorption studies in an animal model (murine) with various types of laser Superficial basal cell carcinoma and Bowen disease on the trunk and limbs < 2 cm 	 Q-switched ruby laser (694 nm) vs continuous-wave Er:YAG (2940 nm) vs continuous-wave CO₂ Thirty patients treated with fractional CO₂ laser (0.12 mm spot; 10 mJ per pulse; density 5%) followed by 5-fluorouracil 5% under occlusion for 7 days 	 Better rates of absorption with continuous Er:YAG reaching × 156 Histologically confirmed cure of 87% cases of Bowen disease and 71% of cases of basal cell carcinoma
Timolol ⁴¹	Deep infantile hemangioma	Timolol 0.5% in ophthalmic solution applied 4-5 times per day with weekly sessions of ablative fractional CO_2 laser (0.12 mm spot; 25-30 mJ per pulse; density 5%)	Good/excellent response in more than 80% of patients with a mean of 14 weeks of treatment
Pimecrolimus, tretinoin, and bimatoprost ⁴⁹	Hypopigmented scars	Topical bimatoprost 0.03% + tretinoin 0.05% + pimecrolimus 1% twice daily for 3 mo. Combined with nonablative fractional laser (1550 nm; 20-70 mJ; 20%-32% density), mean of 4.5 sessions at intervals of 4-8 wk	Partial repigmentation > 50% in 86% of cases
Poly-L-lactic acid ⁴⁸	Atrophic scars	Sculptra (Valeant Aesthetics) reconstituted with saline solution, lidocaine, and epinephrine in combination with fractional CO ₂ laser (120 μ m spot size, 375-500 μ m depth, density 10%)	Improvement of more than 30% in most cases. Lower formation of delayed papules than with intralesional treatment
Finasteride ⁵⁰	Male pattern baldness	Combination of finasteride 0.05% and growth factors with nonablative fractional Er:Glass laser (1550 nm, 8 passes, 7 mJ, 3-9% density)	Improvement in follow-up photographs in 4 patients
Vitamins ⁴⁶	Recovery after rejuvenation treatment with ablative fractional laser	Formula with vitamin C, vitamin E, and ferulic acid applied with fractional CO ₂ laser daily during reepithelization. Randomized controlled study	Improved recovery with fewer adverse effects. In molecular terms, increase in expression of bFGF compared with placebo group
Anesthetics ^{28,42,43}	Studies on absorption of and preexposure to subcutaneous injections	Topical lidocaine 4% combined with ablative fractional Er:YAG laser	Increased serum levels of lidocaine and its metabolites in LADD vs topical administration. Lower pain scores in the group treated with lidocaine in LADD before subcutaneous injection

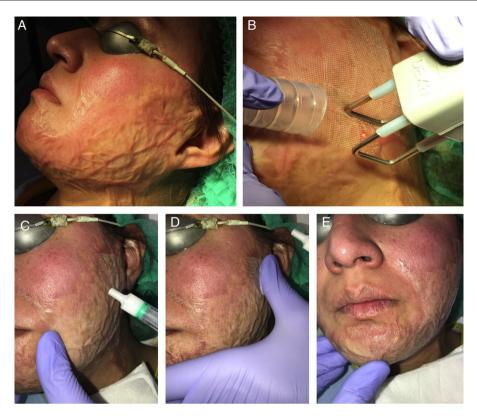

Figure 3 Example of delivery of triamcinolone acetonide assisted by ablative fractional CO_2 laser in a patient with sequelae of a facial burn. A, Before treatment. B, Pass of CO_2 laser with a fractional scanner over the whole surface of the facial burn; a smoke extractor is used alongside the treatment. C, Application of injectable triamcinolone acetonide 10% solution: the solution is applied topically over the area treated with the laser. D, Extension of the corticosteroid over the whole area of the burn. E, Smooth massage to ensure better penetration of the product. gr3.

Hypertrophic Scars: Triamcinolone Acetonide

Triamcinolone acetonide (TCA) is one of the most widely used intralesional or subcutaneous corticosteroids in various skin diseases owing to its sustained release. The main adverse effects include atrophy, ecchymosis, telangiectasia, infection, and even ulceration at the injection site.³⁰ Application of this agent using LADD has mainly been investigated in the treatment of pathologic scarring (hypertrophic and keloid scars) and in the sequelae of burns. While this drug has been investigated in several studies, that of Waibel et al.⁶ on hypertrophic scars causing functional restriction is noteworthy. The authors administered TCA using LADD (fractional CO₂ laser), with 3-5 treatments every 2-3 months. Improvement was recorded not only in texture and thickness, but also for dyschromia and scar functionality. Several studies have reported similar results.^{37,38,61,62} Of particular interest is a study comparing effectiveness and tolerability in the treatment of hypertrophic scars using fractional Er:YAG followed by intralesional corticosteroid injections (TCA 10%) or topical corticosteroids (desoximetasone 0.25% under occlusion), with 4 sessions every 6 weeks. The results show the topical corticosteroid to be slightly more effective than the intralesional drug, although the difference was not statistically significant. The authors also reported much better scores for pain and patient preference.

Our experience shows that the combination of CO_2 laser and TCA 10% applied with smooth massage during the 15 minutes following application of the laser yields very good results both for hypertrophic and keloid scars and for the sequelae of burns (Fig. 3). In addition, the simple application of topical anesthetic before laser treatment ensures better tolerance than combining laser treatment with subsequent TCA injections. In the case of very vascularized erythematous scars, this technique can be combined with a previous vascular approach based on techniques such as pulsed dye laser or intense pulsed light. For this purpose, we generally use pulsed dye laser (595 nm) with pulses of 0.5-6 ms and fluence of 5-7 J/cm², followed immediately by AFL.

Application of Laser-Assisted Drug Delivery in Fields Other Than Dermatology

LADD has been used to introduce drugs and substances into the body for many and various reasons, in addition to those we have seen in dermatology. Studies in animals and humans have shown the efficacy of fully ablative and fractional lasers for introducing small interfering RNA molecules (siRNA) and antibodies.^{23,63} siRNA can inhibit translation of various genes, and this has proven useful in many diseases. Although the only studies on LADD with siRNA to

date have been performed in mice, this pathway could be explored in the future in dermatological diseases using siRNA, as is the case with microRNA 21 in psoriasis, for example.

LADD has even proven effective for generating a favorable immune response with topical vaccines.^{22,64,65} Even more advanced are pilot studies with hematopoietic stem cells applied topically in combination with ablative laser in mice, thus paving the way for possible application of LADD as an alternative in hematopoietic progenitor transplant.⁶⁶

Conclusions

LADD can yield better results with topical treatments by facilitating absorption and achieving a synergic effect between medical treatment (drugs) and physical treatment (lasers). Safety and the most appropriate technique remain controversial, although there is no doubt that these issues will gradually be resolved in the coming years.

Conflicts of Interest

The authors declare that they have no conflicts of interest.

References

- 1. Zaleski-Larsen LA, Fabi SG. Laser-assisted drug delivery. Dermatol Surg. 2016;42:919-31, http://dx.doi.org/10.1097/ DSS.000000000000556.
- Hauck WW. Bioequivalence studies of topical preparations: Statistical considerations. Int J Dermatol. 1992;31 Suppl 1:29–33 [Accessed April 29, 2018]. Available at: http://www. ncbi.nlm.nih.gov/pubmed/1428465
- Ibrahim O, Wenande E, Hogan S, Arndt KA, Haedersdal M, Dover JS. Challenges to laser-assisted drug delivery: Applying theory to clinical practice. Lasers Surg Med. 2018;50:20–7, http://dx.doi.org/10.1002/lsm.22769.
- Franz TJ. Kinetics of cutaneous drug penetration. Int J Dermatol. 1983;22:499–505 [Accessed April 29, 2018]. Available at: http://www.ncbi.nlm.nih.gov/pubmed/6358066
- Gupta J, Gill HS, Andrews SN, Prausnitz MR. Kinetics of skin resealing after insertion of microneedles in human subjects. J Control Release. 2011;154:148–55, http://dx.doi. org/10.1016/j.jconrel.2011.05.021.
- Waibel JS, Wulkan AJ, Shumaker PR. Treatment of hypertrophic scars using laser and laser assisted corticosteroid delivery. Lasers Surg Med. 2013;45:135–40, http://dx.doi.org/10.1002/lsm.22120.
- Wenande E, Olesen UH, Nielsen MMB, Janfelt C, Hansen SH, Anderson RR, et al. Fractional laser-assisted topical delivery leads to enhanced, accelerated and deeper cutaneous 5-fluorouracil uptake. Expert Opin Drug Deliv. 2017;14:307–17, http://dx.doi.org/10.1080/17425247.2017.1260119.
- Taudorf EH, Lerche CM, Erlendsson AM, Philipsen PA, Hansen SH, Janfelt C, et al. Fractional laser-assisted drug delivery: Laser channel depth influences biodistribution and skin deposition of methotrexate. Lasers Surg Med. 2016;48:519–29, http://dx.doi.org/10.1002/lsm.22484.
- Lee WR, Shen SC, Fang CL, Zhuo RZ, Fang JY. Topical delivery of methotrexate via skin pretreated with physical enhancement techniques: Low-fluence erbium:YAG laser and electroporation. Lasers Surg Med. 2008;40:468–76, http://dx.doi.org/10.1002/lsm.20655.

- Erlendsson AM, Doukas AG, Farinelli WA, Bhayana B, Anderson RR, Haedersdal M. Fractional laser-assisted drug delivery: Active filling of laser channels with pressure and vacuum alteration. Lasers Surg Med. 2016;48:116–24, http://dx.doi.org/10.1002/lsm.22374.
- Hsu SH, Gan SD, Nguyen BT, Konnikov N, Liang CA. Ablative fractional laser-assisted topical fluorouracil for the treatment of superficial basal cell carcinoma and squamous cell carcinoma in situ: A follow-up study. Dermatol Surg. 2016;42:1050–3, http://dx.doi.org/10.1097/DSS.0000000000814.
- 12. Bay C, Lerche CM, Ferrick B, Philipsen PA, Togsverd-Bo K, Haedersdal M. Comparison of physical pretreatment regimens to enhance protoporphyrin IX uptake in photodynamic therapy: A randomized clinical trial. JAMA Dermatol. 2017;153:270-8, http://dx.doi.org/10.1001/jamadermatol.2016.5268.
- Haak CS, Hannibal J, Paasch U, Anderson RR, Haedersdal M. Laser-induced thermal coagulation enhances skin uptake of topically applied compounds. Lasers Surg Med. 2017;49:582–91, http://dx.doi.org/10.1002/lsm.22642.
- 14. Torezan L, Chaves Y, Niwa A, Sanches JA, Festa-Neto C, Szeimies RM. A pilot split-face study comparing conventional methyl aminolevulinate-photodynamic therapy (PDT) with microneedling-assisted PDT on actinically damaged skin. Dermatol Surg. 2013;39:1197–201, http://dx.doi.org/10.1111/dsu.12233.
- Manstein D, Herron GS, Sink RK, Tanner H, Anderson RR. Fractional photothermolysis: A new concept for cutaneous remodeling using microscopic patterns of thermal injury. Lasers Surg Med. 2004;34:426–38, http://dx.doi.org/10.1002/lsm.20048.
- Alexiades-Armenakas MR, Dover JS, Arndt KA. The spectrum of laser skin resurfacing: Nonablative, fractional, and ablative laser resurfacing. J Am Acad Dermatol. 2008;58:719–37, http://dx.doi.org/10.1016/j.jaad.2008.01.003.
- Mohamed HA, Mohammed GF, Gomaa AHA, Eyada MMK. Carbon dioxide laser plus topical 5-fluorouracil: A new combination therapeutic modality for acral vitiligo. J Cosmet Laser Ther. 2015;17:216–23, http://dx.doi.org/10.3109/14764172.2014.1003241.
- Seo HM, Choi JY, Min J, Kim WS. Carbon dioxide laser combined with botulinum toxin A for patients with periorbital syringomas. J Cosmet Laser Ther. 2016;18:149–53, http://dx.doi.org/10.3109/14764172.2015.1052517.
- Haak CS, Christiansen K, Erlendsson AM, Taudorf EH, Thaysen-Petersen D, Wulf HC, et al. Ablative fractional laser enhances MAL-induced PpIX accumulation: Impact of laser channel density, incubation time and drug concentration. J Photochem Photobiol B. 2016;159:42–8, http://dx.doi.org/10.1016/j.jphotobiol.2016.03.021.
- Bachhav YG, Heinrich A, Kalia YN. Using laser microporation to improve transdermal delivery of diclofenac: Increasing bioavailability and the range of therapeutic applications. Eur J Pharm Biopharm. 2011;78:408–14, http://dx.doi.org/10.1016/j.ejpb.2011.03.006.
- 21. Chen WY, Fang CL, Al-Suwayeh SA, Yang HH, Li YC, Fang JY. Risk assessment of excess drug and sunscreen absorption via skin with ablative fractional laser resurfacing: Optimization of the applied dose for postoperative care. Lasers Med Sci. 2013;28:1363-74, http://dx.doi.org/10.1007/s10103-012-1257-2.
- Scheiblhofer S, Strobl A, Hoepflinger V, Thalhamer T, Steiner M, Thalhamer J, et al. Skin vaccination via fractional infrared laser ablation - Optimization of laserparameters and adjuvantation. Vaccine. 2017;35:1802-9, http://dx.doi.org/10.1016/j.vaccine.2016.11.105.
- Lee WR, Shen SC, Al-Suwayeh SA, Yang HH, Yuan CY, Fang JY. Laser-assisted topical drug delivery by using a lowfluence fractional laser: Imiquimod and macromolecules.

J Control Release. 2011;153:240-8, http://dx.doi. org/10.1016/j.jconrel.2011.03.015.

- 24. Kauvar AN, Waldorf HA, Geronemus RG. A histopathological comparison of ''char-free'' carbon dioxide lasers. Dermatol Surg. 1996;22:343–8 [Accessed April 29, 2018]. Available at: http://www.ncbi.nlm.nih.gov/pubmed/8624659
- Kaufmann R, Hibst R. Pulsed 2.94-microns erbium-YAG laser skin ablation-Experimental results and first clinical application. Clin Exp Dermatol. 1990;15:389–93 [Accessed April 29, 2018]. Available at: http://www.ncbi.nlm.nih.gov/pubmed/2225547
- Haak CS, Hannibal J, Paasch U, Anderson RR, Haedersdal M. Laser-induced thermal coagulation enhances skin uptake of topically applied compounds. Lasers Surg Med. 2017;49:582–91, http://dx.doi.org/10.1002/lsm.22642.
- Olesen UH, Mogensen M, Haedersdal M. Vehicle type affects filling of fractional laser-ablated channels imaged by optical coherence tomography. Lasers Med Sci. 2017;32:679–84, http://dx.doi.org/10.1007/s10103-017-2168-z.
- Oni G, Brown SA, Kenkel JM. Can fractional lasers enhance transdermal absorption of topical lidocaine in an in vivo animal model? Lasers Surg Med. 2012;44:168–74, http://dx.doi.org/10.1002/lsm.21130.
- Soltani-Arabshahi R, Wong JW, Duffy KL, Powell DL. Facial allergic granulomatous reaction and systemic hypersensitivity associated with microneedle therapy for skin rejuvenation. JAMA Dermatol. 2014;150:68, http://dx.doi.org/10.1001/jamadermatol.2013.6955.
- Vachiramon V, Chaiyabutr C, Rattanaumpawan P, Kanokrungsee S. Effects of a preceding fractional carbon dioxide laser on the outcome of combined local narrowband ultraviolet B and topical steroids in patients with vitiligo in difficult-to-treat areas. Lasers Surg Med. 2016;48:197–202, http://dx.doi.org/10.1002/lsm.22389.
- Braun SA, Schrumpf H, Buhren BA, Homey B, Gerber PA. Laser-assisted drug delivery: Mode of action and use in daily clinical practice. J Dtsch Dermatol Ges. 2016;14:480–8, http://dx.doi.org/10.1111/ddg.12963.
- Helbig D, Bodendorf MO, Grunewald S, Kendler M, Simon JC, Paasch U. Immunohistochemical investigation of wound healing in response to fractional photothermolysis. J Biomed Opt. 2009;14:64044, http://dx.doi.org/10.1117/1.3275479.
- Banzhaf CA, Wind BS, Mogensen M, Meesters AA, Paasch U, Wolkerstorfer A, et al. Spatiotemporal closure of fractional laser-ablated channels imaged by optical coherence tomography and reflectance confocal microscopy. Lasers Surg Med. 2016;48:157–65, http://dx.doi.org/10.1002/lsm.22386.
- 34. Liu X, Grice JE, Lademann J, Otberg N, Trauer S, Patzelt A, et al. Hair follicles contribute significantly to penetration through human skin only at times soon after application as a solvent deposited solid in man. Br J Clin Pharmacol. 2011;72:768–74, http://dx.doi.org/10.1111/j.1365-2125.2011.04022.x.
- 35. Banzhaf CA, Thaysen-Petersen D, Bay C, Philipsen PA, Mogensen M, Prow T, et al. Fractional laser-assisted drug uptake: Impact of time-related topical application to achieve enhanced delivery. Lasers Surg Med. 2017;49:348–54, http://dx.doi.org/10.1002/lsm.22610.
- Konda S, Meier-Davis SR, Cayme B, Shudo J, Maibach HI. Agerelated percutaneous penetration part 2: Effect of age on dermatopharmacokinetics and overview of transdermal products. Skin Therapy Lett. 2012;17:5-7 [Accessed April 29, 2018]. Available at: http://www.ncbi.nlm.nih.gov/pubmed/ 22735504
- 37. Park JH, Chun JY, Lee JH. Laser-assisted topcorticosteroid delivery for the ical treatment keloids. Lasers Med Sci. 2017;32:601-8, http://dx.doi.org/10.1007/s10103-017-2154-5.
- Cavalié M, Sillard L, Montaudié H, Bahadoran P, Lacour JP, Passeron T. Treatment of keloids with laser-assisted topical

steroid delivery: A retrospective study of 23 cases. Dermatol Ther. 2015;28:74-8, http://dx.doi.org/10.1111/dth.12187.

- 39. De Haas ER, de Vijlder HC, Sterenborg HJ, Neumann HA, Robinson DJ. Fractionated aminolevulinic acid-photodynamic therapy provides additional evidence for the use of PDT for non-melanoma skin cancer. J Eur Acad Dermatol Venereol. 2008;22:426–30, http://dx.doi.org/10.1111/j.1468-3083.2007.02445.x.
- 40. Halldin CB, Gillstedt M, Paoli J, Wennberg AM, Gonzalez H. Predictors of pain associated with photodynamic therapy: A retrospective study of 658 treatments. Acta Derm Venereol. 2011;91:545–51, http://dx.doi.org/10.2340/00015555-1101.
- 41. Ma G, Wu P, Lin X, Chen H, Hu X, Jin Y, et al. Fractional carbon dioxide laser-assisted drug delivery of topical timolol solution for the treatment of deep infantile hemangioma: A pilot study. Pediatr Dermatol. 2014;31:286–91, http://dx.doi.org/10.1111/pde.12299.
- Meesters AA, Bakker MM, de Rie MA, Wolkerstorfer A. Fractional CO₂ laser assisted delivery of topical anesthetics: A randomized controlled pilot study. Lasers Surg Med. 2016;48:208–11, http://dx.doi.org/10.1002/lsm.22376.
- Oni G, Rasko Y, Kenkel J. Topical lidocaine enhanced by laser pretreatment. Aesthet Surg J. 2013;33:854-61, http://dx.doi.org/10.1177/1090820X13496248.
- Lee DW, Ahn HH, Kye YC, Seo SH. Clinical experience of ingenol mebutate gel for the treatment of Bowen's disease. J Dermatol. 2018;45:425–30, http://dx.doi.org/10.1111/1346-8138.14240.
- 45. Sobhi RM, Sharaoui I, El Nabarawy EA, El Nemr Esmail RS, Hegazy RA, Aref DHF. Comparative study of fractional CO₂ laser and fractional CO₂ laser-assisted drug delivery of topical steroid and topical vitamin C in macular amyloidosis. Lasers Med Sci. 2018;33:909–16, http://dx.doi.org/10.1007/s10103-018-2457-1.
- 46. Waibel JS, Mi QS, Ozog D, Qu L, Zhou L, Rudnick A, et al. Laser-assisted delivery of vitamin C, vitamin E, and ferulic acid formula serum decreases fractional laser postoperative recovery by increased beta fibroblast growth factor expression. Lasers Surg Med. 2016;48:238–44, http://dx.doi.org/10.1002/lsm.22448.
- **47.** Lee WR, Shen SC, Aljuffali IA, Li YC, Fang JY. Erbium-yttriumaluminum-garnet laser irradiation ameliorates skin permeation and follicular delivery of antialopecia drugs. J Pharm Sci. 2014;103:3542–52.
- **48.** Rkein A, Ozog D, Waibel JS. Treatment of atrophic scars with fractionated CO2 laser facilitating delivery of topically applied poly-L-lactic acid. Dermatol Surg. 2014;40:624–31.
- 49. Massaki AB, Fabi SG, Fitzpatrick R. Repigmentation of hypopigmented scars using an erbium-doped 1,550-nm fractionated laser and topical bimatoprost. Dermatol Surg. 2012;38:995–1001.
- Bertin ACJ, Vilarinho A, Junqueira ALA. Fractional non-ablative laser-assisted drug delivery leads to improvement in male and female pattern hair loss. J Cosmet Laser Ther. 2018:1–4, http://dx.doi.org/10.1080/14764172.2017.1418516.
- 51. Choi SH, Kim KH, Song KH. Efficacy of ablative fractional laserassisted photodynamic therapy with short-incubation time for the treatment of facial and scalp actinic keratosis: 12-month follow-up results of a randomized, prospective, comparative trial. J Eur Acad Dermatol Venereol. 2015;29:1598–605, http://dx.doi.org/10.1111/jdv.12953.
- 52. Ko DY, Jeon SY, Kim KH, Song KH. Fractional erbium: YAG laser-assisted photodynamic therapy for facial actinic keratoses: A randomized, comparative, prospective study. J Eur Acad Dermatol Venereol. 2014;28:1529–39, http://dx.doi.org/10.1111/jdv.12334.
- Togsverd-Bo K, Haak CS, Thaysen-Petersen D, Wulf HC, Anderson RR, Hædersdal M. Intensified photodynamic therapy of actinic keratoses with fractional CO2 laser: A

randomized clinical trial. Br J Dermatol. 2012;166:1262-9, http://dx.doi.org/10.1111/j.1365-2133.2012.10893.x.

- 54. Helsing P, Togsverd-Bo K, Veierød MB, Mørk G, Haedersdal M. Intensified fractional CO₂ laser-assisted photodynamic therapy vs laser alone for organ transplant recipients with multiple actinic keratoses and wart-like lesions: A randomized half-side comparative trial on dorsal hands. Br J Dermatol. 2013;169:1087–92, http://dx.doi.org/10.1111/bjd.12507.
- 55. Togsverd-Bo K, Lei U, Erlendsson AM, Taudorf EH, Philipsen PA, Wulf HC, et al. Combination of ablative fractional laser and daylight-mediated photodynamic therapy for actinic keratosis in organ transplant recipients A randomized controlled trial. Br J Dermatol. 2015;172:467–74, http://dx.doi.org/10.1111/bjd.13222.
- 56. Haedersdal M, Erlendsson AM, Paasch U, Anderson RR. Translational medicine in the field of ablative fractional laser (AFXL)-assisted drug delivery: A critical review from basics to current clinical status. J Am Acad Dermatol. 2016;74:981–1004, http://dx.doi.org/10.1016/j.jaad.2015.12.008.
- Lippert J, Smucler R, Vlk M. Fractional carbon dioxide laser improves nodular basal cell carcinoma treatment with photodynamic therapy with methyl 5-aminolevulinate. Dermatol Surg. 2013;39:1202–8, http://dx.doi.org/10.1111/dsu.12242.
- 58. Song HS, Jung SE, Jang YH, Kang HY, Lee ES, Kim YC. Fractional carbon dioxide laser-assisted photodynamic therapy for patients with actinic keratosis. Photodermatol Photoimmunol Photomed. 2015;31:296–301, http://dx.doi.org/10.1111/phpp.12184.
- 59. Choi SH, Kim KH, Song KH. Er:YAG ablative fractional laser-primed photodynamic therapy with methyl aminolevulinate as an alternative treatment option for patients with thin nodular basal cell carcinoma: 12-month followup results of a randomized, prospective, comparative

867

trial. J Eur Acad Dermatol Venereol. 2016;30:783-8, http://dx.doi.org/10.1111/jdv.13453.

- 60. Choi SH, Kim KH, Song KH. Effect of methyl aminolevulinate photodynamic therapy with and without ablative fractional laser treatment in patients with microinvasive squamous cell carcinoma: A randomized clinical trial. JAMA Dermatol. 2017;153:289–95, http://dx.doi.org/10.1001/jamadermatol.2016.4463.
- Mamalis AD, Lev-Tov H, Nguyen DH, Jagdeo JR. Laser and light-based treatment of keloids - A review. J Eur Acad Dermatol Venereol. 2014;28:689-99, http://dx.doi.org/10.1111/jdv.12253.
- 62. Issa MC, Kassuga LE, Chevrand NS, Pires MT. Topical delivery of triamcinolone via skin pretreated with ablative radiofrequency: A new method in hypertrophic scar treatment. Int J Dermatol. 2013;52:367–70, http://dx.doi.org/10.1111/j.1365-4632.2012.05704.x.
- **63.** Yu J, Kalaria DR, Kalia YN. Erbium:YAG fractional laser ablation for percutaneous delivery of intact functional therapeutic antibodies. J Control Release. 2011;156:53–9.
- Hessenberger M, Weiss R, Weinberger EE, Boehler C, Thalhamer J, Scheiblhofer S. Transcutaneous delivery of CpGadjuvanted allergen via laser-generated micropores. Vaccine. 2013;25:3427–34.
- 65. Chen X, Shah D, Iositratna G, Manstein D, Anderson RR, Wu MX. Facilitation of transcutaneous drug delivery and vaccine immunization by safe laser technology. J Control Release. 2012;159:43–51.
- 66. Rodriguez-Menocal L, Salgado M, Davis S, Waibel J, Shabbir A, Cox A, et al. Percutaneous bone marrow transplantation using fractional ablative Erbium:YAG laser. PLoS One. 2014;9:e93004, http://dx.doi.org/10.1371/journal.pone.0093004.