

**REVIEW** 

# Kaposi Sarcoma and Cutaneous Angiosarcoma: Guidelines for Diagnosis and Treatment $^{\star}$



C. Requena,<sup>a</sup> M. Alsina,<sup>b</sup> D. Morgado-Carrasco,<sup>b</sup> J. Cruz,<sup>c</sup> O. Sanmartín,<sup>a</sup> C. Serra-Guillén,<sup>a</sup> B. Llombart<sup>a,\*</sup>

<sup>a</sup> Servicio de Dermatología, Instituto Valenciano de Oncología, Valencia, Spain

<sup>b</sup> Servicio de Dermatología, Hospital Clínic de Barcelona, Universitat de Barcelona, Barcelona, Spain

<sup>c</sup> Servicio de Anatomía Patológica, Instituto Valenciano de Oncología, Valencia, Spain

Received 11 February 2018; accepted 24 June 2018

## **KEYWORDS**

Sarcoma; Cutaneous; Angiosarcoma; Kaposi sarcoma; Diagnosis: Treatment

# PALABRAS CLAVE

Sarcoma: Cutáneo; Angiosarcoma; Sarcoma de Kaposi; Diagnóstico; Tratamiento

Abstract Kaposi sarcoma is a vascular sarcoma with 4 clinical variants: classic Kaposi sarcoma, which mainly affect the extremities of elderly patients and follows a chronic, generally indolent course; African Kaposi sarcoma; immunosuppression-associated Kaposi sarcoma; and AIDS-associated Kaposi sarcoma. Type 8 human herpesvirus is the etiologic agent in all 4 variants. Cutaneous angiosarcoma is a cutaneous neoplasm with a very poor prognosis. It carries a high probability of local relapse and has a 10% to 15% survival rate at 5 years. There are 3 main variants of cutaneous angiosarcoma: idiopathic angiosarcoma of the face and scalp; Stewart-Treves syndrome; and postradiation angiosarcoma. The only potentially curative treatment is surgery with or without radiotherapy. However, its indistinct borders and multicentric nature mean that treatment is often palliative with chemotherapy, radiotherapy, or both.

© 2018 Elsevier España, S.L.U. and AEDV. Published by Elsevier España, S.L.U. All rights reserved.

## Sarcoma de Kaposi y angiosarcoma cutáneo: directrices para el diagnóstico y tratamiento

Resumen El sarcoma de Kaposi es un sarcoma vascular con cuatro variantes clínicas: el clásico, que asienta preferentemente en las extremidades de pacientes ancianos, de curso crónico y poco agresivo; el endémico de África central; el de pacientes inmunodeprimidos, y el asociado a SIDA. En todas las variedades se ha demostrado que el virus herpes tipo 8 es el agente etiológico. El angiosarcoma cutáneo es una de las neoplasias cutáneas de peor pronóstico, con gran tendencia a la recidiva local y una supervivencia a 5 años del 10-50%. Existen 3 grandes

Corresponding author.

<sup>\*</sup> Please cite this article as: Requena C, Alsina M, Morgado-Carrasco D, Cruz J, Sanmartín O, Serra-Guillén C, et al. Sarcoma de Kaposi y angiosarcoma cutáneo: directrices para el diagnóstico y tratamiento. Actas Dermosifiliogr. 2018;109:878-887.

E-mail address: beatriz.llombart@uv.es (B. Llombart).

<sup>1578-2190/© 2018</sup> Elsevier España, S.L.U. and AEDV. Published by Elsevier España, S.L.U. All rights reserved.



variedades de angiosarcomas cutáneos: los idiopáticos de cara y cuero cabelludo, los desarrollados sobre áreas de linfedema crónico y los que aparecen sobre áreas de piel irradiada. El único tratamiento potencialmente curativo es la cirugía asociada o no a radioterapia, pero su mala delimitación y su carácter multicéntrico obligan en muchos casos a emplear tratamientos paliativos con quimio y/o radioterapia.

© 2018 Elsevier España, S.L.U. y AEDV. Publicado por Elsevier España, S.L.U. Todos los derechos reservados.

# Kaposi Sarcoma

Kaposi sarcoma (KS) is an angioproliferative tumor associated with human herpesvirus type 8 virus (HHV-8).<sup>1,2</sup> Four variants have been described (Table 1).

*Classic Kaposi sarcoma*. This is an uncommon tumor that tends to affect men<sup>1,3</sup> in the Mediterranean or central European region, with an incidence of between 0.18 and 13.2 cases/million.<sup>4</sup> It occurs more frequently in men with chronic leg edema, diabetes mellitus, and corticosteroid users. The lesions present as single or multiple slow-growing erythematous-violaceous plaques or nodules, on rare occasions associated with lymphedema in the extremities and gastrointestinal and lymph node involvement. It has an indolent clinical course, and 2% of the patients die of disseminated disease.

Endemic Kaposi sarcoma. This variant has been reported in equatorial Africa and affects young adults and prepubescent individuals. In adults, the variant follows an indolent or aggressive course, with involvement of subcutaneous and bone tissue, whereas in children it is manifest in an aggressive form with generalized lymph node involvement, involvement of internal organs, and absence of (or limited) skin lesions.<sup>5</sup>

Immunosuppression-associated Kaposi sarcoma (iatrogenic variant). This variant has been reported in patients in treatment with immunosuppressants and in transplant recipients in particular. The risk of developing KS is estimated to be between 150 and 200 times greater than in the general population, with a mean time to onset of 18 months.<sup>6</sup>

*HIV-associated Kaposi sarcoma (epidemic variant).* This variant has been reported in men with HIV infection who have sex with men (MSM-HIV<sup>+</sup>). Before the era of highly active antiretroviral therapy (HAART), it was calculated that 25% of MSM-HIV<sup>+</sup> would develop KS, although this percentage has decreased progressively<sup>2,7</sup> (Figs. 1 and 2). These patients may experience involvement of skin and mucosa, lymph nodes, gastrointestinal tract, lungs, spleen, and liver.<sup>7</sup> KS in MSM-HIV<sup>-</sup> has also been reported, in this case with an indolent course.<sup>8</sup>

## Diagnosis

Diagnosis is performed clinically, but it is recommended to obtain confirmation by biopsy. Histological study reveals spindle cells, proliferation of irregular vessels with slit-like forms, red blood cell extravasation, and leukocytic infiltrate with plasma cells and intra- and extracellular hyalin globules throughout the thickness of the dermis, as well as the socalled promontory sign (Fig. 3). Polymerase chain reaction and immunohistochemical staining for latency-associated nuclear antigen (LANA-1) of the HHV-8 virus are positive.<sup>1</sup>

 Table 1
 Epidemiology and Clinical Characteristics of the Different Types of Kaposi Sarcoma.

	Classic KS	Endemic KS	HIV-Associated Kaposi Sarcoma	Immunosuppression- Associated Kaposi Sarcoma	
Age Risk groups	> 60 years Mediterranean and Jewish descent	30-45 years African population	20-50 years HIV infection and MSM	< 60 years Transplant recipients, autoimmune diseases	
Site	Legs	Legs	Cephalic, oral, visceral	Limbs	
Extracutaneous manifestations	Infrequent	Often lym- phoadenopathic	Frequent	Possible	
Outcome	Indolent Course	Progressive	Aggressive, can be delayed with antiretroviral therapy	Variable, can regress with decreased immunosuppression	

Abbreviations: MSM, men who have sex with men; KS, Kaposi sarcoma.

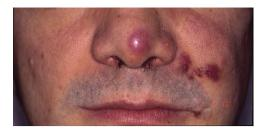

Figure 1 Kaposi sarcoma in a patient with acquired immunodeficiency syndrome. Erythematous-violaceous plaques on the tip of the nose, corner of the mouth, and left cheek.

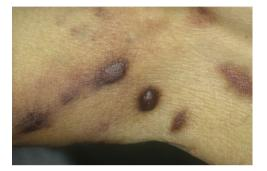

Figure 2 Classic Kaposi sarcoma on the legs. Erythematous brownish plaques on the leg.

## **Staging and Complementary Tests**

*Classic Kaposi sarcoma*. In view of the clinical presentation (age, local involvement, infrequent involvement of internal organs, and indolent course), skin and lymph node examination is sufficient. Complementary tests are performed if the patient presents symptoms of visceral compromise.<sup>5</sup>

Immunosuppression-associated Kaposi sarcoma. As for HIV-associated KS discussed below, there is no consensus staging for immunosuppression-associated KS. Given the lack of consensus, the tests and recommended applicable criteria are usually the same as for HIV-associated KS.

*HIV-Associated Kaposi Sarcoma* There is no accepted staging system for this variant. Chest X-ray is recommended and, in the event of abnormalities suggestive of respiratory compromise, bronchoscopy or computed chest tomography should be performed. It is also recommended to rule out fecal occult blood; if this test is positive, digestive endoscopy should be performed.

In 1989, the AIDS Clinical Trials Group Oncology Committee proposed staging (Table 2) based on disease extension, CD4T-cell count, and systemic compromise (opportunistic infections, B symptoms such as fever, weight loss, or persistent diarrhea, and Karnofsky performance status below 70 points). A prospective analysis showed that these variables were related to patient survival, with factors associated with good prognosis being limited disease, CD4 lymphocyte count greater than 150 cells/mm<sup>3</sup>, and absence of systemic compromise.<sup>9</sup>

These proposals for staging were put forward before HAART was available and do not include viral load, and so application of this staging system has been limited to clinical trials.

## Treatment

#### **Classic Kaposi Sarcoma**

There are few comparative clinical trials of the different treatments for classic KS. The same drugs and regimens as those applied for epidemic KS are usually used (Table 3).

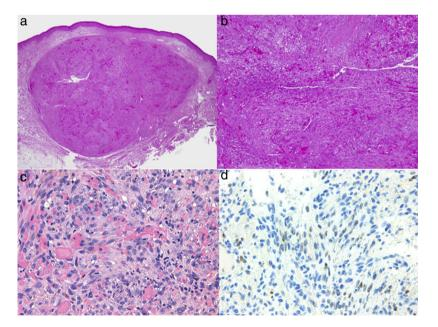

Figure 3 Histology of Kaposi sarcoma.

- A, Low-magnification view of Kaposi sarcoma in nodular phase. Well-defined dermal nodule.
- B, Highly cellular lesion with some gaps in the form of cracks.
- C, Detail of spindle cells and red blood cells within the small vessels.
- D, Immunohistochemical nuclear positivity for HHV-8 specific to Kaposi sarcoma.

	Good Prognosis (0)	Poor Prognosis (1)
Tumor	Tumor only found in the	Tumor causing or ulceration
	skin or lymph nodes, or	Severe oral involvement
	minimal oral	KS lesions in the gastrointestinal tract
	involvement	KS lesions on internal organs other than lymph nodes
Immunity	$CD4 \ge 200/\mu L$	CD4 < 200/µL
Systemic diseases	No opportunistic	Opportunistic infections or thrush
	infections or thrush	B symptoms <sup>a</sup>
	No B symptoms	Karnofsky performance status < 70
	Karnofsky performance	Other HIV-associated diseases (for example, neurological
	status $\geq$ 70	disease or lymphoma)

Table 2 Staging Proposed by the AIDS Clinical Trials Groups Oncology Committee.

Abbreviation; KS, Kaposi sarcoma.

<sup>a</sup> Prolonged fever, night sweating, more than 10% weight loss, or diarrhea lasting more than 15 days.

Table 3 Algorithm for Treatment of Kaposi sarcoma	Table 3	Algorithm for	Treatment of	Kaposi sarcoma
---	---------	---------------	--------------	----------------

Variant	Treatment		
Classic KS	Treatment of Choice I. Solitary or isolated lesions	Other Alternatives a. Consider clinical observation only. b. Local radiotherapy or surgical excision	Intralesional therapy
	II. Disseminated disease	Liposomal doxorubicin	Vinblastine, paclitaxel, etoposide
HIV-Associated Kaposi Sarcoma	I. Solitary or isolated lesions	Initiate HAART with or without local therapy (radiotherapy, surgical excision, or cryotherapy)	HAART and intralesional therapy
	II. Disseminated disease	HAART and liposomal doxorubicin	HAART with paclitaxel
latrogenic KS (associated with immunosuppression)	Suspend or reduce the dose of the immunosuppressant	Follow the regimen for treatment of HIV-associated KS	

Abbreviations: HAART, highly active antiretroviral therapy; KS, Kaposi sarcoma

## 1. Solitary lesions.

- *Clinical observation*. Given the age of the patients and low mortality, follow-up without treatment can be an option. In the case of lymphedema, elastic compression is recommended.<sup>10</sup>
- Local radiotherapy. Low-energy radiotherapy (100 kV: 8 Gy in a single application or 20-30 Gy as a fractionated dose) is effective for isolated lesions.<sup>10</sup> In a retrospective analysis of 68 patients treated with radiotherapy, good response was observed in 85% of patients, with complete response in 58% and improvement in symptoms in 95%.<sup>3</sup>
- Surgical excision. In the case of lesions that cause discomfort, such as those in acral areas, surgery is recommended. In a study of surgically excised lesions, patients were found to be relapse-free for a mean of 15 months after treatment.<sup>3</sup>
- Cryotherapy. Cryotherapy can be used in solitary lesions measuring  $\leq 1 \text{ cm}$ , particularly in acral regions, with applications lasting from 30 to 60 seconds. Both surgery and cryotherapy have the advantage that they can be repeated with good outcomes.

- Intralesional therapy. Intralesional treatment with vinblastine (0.2 mg/mL every 2 weeks), vincristine (0.03-0.08 mg), or interferon alfa (3-5 MIU/3 times a week for 4-5 weeks),<sup>10</sup> topical application of alitretinoin 0.1% gel (macular lesions) or imiquimod 5% cream (3 times a week for 24 weeks)<sup>10</sup> are treatments recommended in the literature, although there is limited experience with these regimens.<sup>5</sup>
- 2. Disseminated Disease
- Pegylated liposomal doxorubicin (PLD) (20 mg/m<sup>2</sup> every 3 weeks). PLD is the treatment of choice except in patients with heart disease. Response is good or excellent, with partial responses (50% decrease in number of tumor lesions) or complete response lasting 25 months in more than 70% of patients.<sup>11</sup> The duration of chemotherapy is not well established, although it is recommended to maintain treatment for 1-2 cycles after clinical response. Treatment with PLD is generally well tolerated, with limited side effects, and it is less cardiotoxic than treatment with traditional compounds. Higher cumulative doses and longer treatments can therefore be adminis-

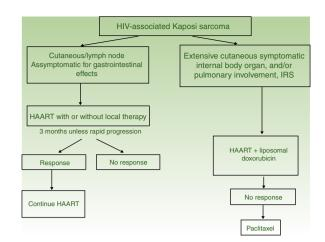

Figure 4 Treatment algorithm for HIV-associated Kaposi sarcoma.

Abbreviations: HAART, highly active antiretroviral therapy; IRS, immune reconstitution syndrome.

Adapted from the Consensus Group for treatment of HIVassociated Kaposi sarcoma. Consensus meeting. Barcelona: Saned; 1998.

tered. The most severe toxicities (grade 3 and 4) are infrequent and include neutropenia and anemia.  $^{12}\,$ 

- *Vinblastine* (3 mg/m<sup>2</sup>/week/intravenously [iv] or 6 mg/m<sup>2</sup>/2 weekly/iv). Vinblastine offers good outcomes, with responses rates between 50% and 90%, although leukopenia may occur.<sup>3,13</sup>
- Other chemotherapies associated with high response rates, but with adverse effects include paclitaxel iv (100 mg/week), bleomycin (15 U/week for 3 weeks and then every 3 weeks/intramuscularly), and oral etoposide (100 mg/day, 3-5 days a week).<sup>10</sup> There is only 1 randomized clinical trial that has compared vinblastine iv with oral etoposide; no significant differences were found in response or survival, but a higher proportion of adverse effects were reported with etoposide treatment.<sup>13</sup>

## **HIV-Associated Kaposi Sarcoma**

- 1. Solitary or Limited Lesions
- HAART in monotherapy or associated with local therapy (Fig. 4). HAART is administered as the initial treatment, given that such agents have been shown to reconstitute immune function and lower the incidence and severity of the sarcoma,<sup>2,7</sup> with reduction or disappearance of lesions. In symptomatic and antiesthetic lesions, surgery,<sup>14</sup> electrocoagulation, or cryotherapy are options. Intralesional vinblastin<sup>15</sup> (0.2 to 0.3 mg/mL, administering 0.1 mL for every 0.5 cm<sup>2</sup> lesion) or low-energy radiotherapy (100 kV, doses between 8 Gy/1 fraction or 30 Gy/10 fractions, more than 95% complete clinical response) can be considered.<sup>16</sup> Lesion-free survival at 5 years after HAART treatment, with or without local therapy was 92% in a series of more than 400 cases.<sup>14</sup>
- 2. Disseminated Disease

Systemic treatment is recommended in those patients treated with HAART and with extensive skin involvement

(more than 15 to 25 lesions), intense swelling, cutaneous KS that has not responded to local therapy or that is progressing rapidly, KS associated with immune reconstitution syndrome, or symptomatic involvement of internal organs.

- *PLD* (20 mg/m<sup>2</sup> every 3 weeks). HAART and PLD should be started at the same time,<sup>17</sup> as the combination is more effective than HAART alone.<sup>18</sup> Several courses of treatment are usually administered depending on clinical response. Complete/partial response is obtained with combination therapy in 80%,<sup>19</sup> with 5 year survival greater than 85%. Relapses are limited (13%) and occur in the first year after finishing treatment.<sup>20</sup> PLD response is higher than the combination of bleomycin, vincristine, or vinblastine and nonliposomal doxorubicin,<sup>21</sup> and liposomal daunorubicin.<sup>22</sup>
- Paclitaxel (100 mg/m<sup>2</sup> every 2 weeks). Paclitaxel is a second-line treatment with favorable responses in 71% of patients,<sup>23</sup> but with survival rates lower than PLD and higher rates of grade 3-5 toxicities.<sup>14,24</sup> Premedication with dexamethasone is required and severe drug-drug interactions may occur with antiretroviral agents.
- Other therapies. Other drugs, such as etoposide, vinorelbine, interleukin 12, bevacizumab, and imatinib have also been used, but experience is limited.<sup>5</sup>

#### Immunosuppression-Associated Kaposi Sarcoma

• Suspend the immunosuppressant or reduce the dose. Suspension or reduction of the immunosuppressant dose may induce spontaneous remissions. If this is ineffective or impractical, the approaches used in HIV-associated KS are usually applied.<sup>5</sup>

#### **Conclusions**

KS is an angioproliferative tumor with different subtypes associated with advanced age, certain African populations, iatrogenic immunosuppression, or HIV infection. Although HAART has led to a dramatic decrease in the incidence and severity of KS in individuals with HIV infection, it is important to be aware of the different therapeutic options according to the KS variant and its clinical presentation.

# **Cutaneous Angiosarcoma**

Angiosarcomas represent between 1% and 2% of all sarcomas, but at least half are cutaneous.<sup>25,26</sup> Of the cutaneous sarcomas, angiosarcoma is the fourth most frequent, behind KS, dermatofibrosarcoma, and leiomyosarcoma. Cutaneous angiosarcoma is one of the cutaneous neoplasms with worst prognosis, with 5-year survival between 10% in the oldest series<sup>27</sup> and 30%-50% in the most recent ones.<sup>25,28,29</sup> There are 3 main variants of cutaneous angiosarcomas: idiopathic lesions on the face and scalp of elderly patients (Wilson-Jones angiosarcoma), a variant which accounts for approximately 50% of cutaneous angiosarcomas, and 2 forms of secondary angiosarcoma, one localized in areas of chronic lymphedema, particularly in the arms of women who undergo radical mastectomy (Stewart-Treves syndrome) and another that develops over areas of irradiated skin. particularly in the pectoral area of women who undergo

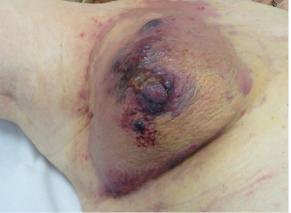

**Figure 5** Angiosarcoma. Reddish-violaceous papules and nodules on an erythematous-violaceous plaque on a breast previous irradiated for cancer.

radiotherapy after breast cancer (Fig. 5). This is a very aggressive cutaneous sarcoma with frequent local recurrence and poor prognosis.<sup>27,30</sup> The only potentially curative therapy is surgery with or without radiotherapy.

# **Epidemiology and Clinical Diagnosis**

The incidence of cutaneous angiosarcoma is difficult to calculate, but angiosarcomas together are reported at a rate of 0.4 cases per million inhabitants in the United States.<sup>31</sup> Cutaneous angiosarcomas account for between 35% and 60% of all angiosarcomas, with an approximate incidence of 0.2 cases per million inhabitants. They predominate in elderly patients with a mean age of 73 years. These lesions are very rare in children or young patients. The classic Wilson-Jones angiosarcoma predominates in men and after radiotherapy in women.<sup>29</sup> It also predominantly affects whites.<sup>25,29</sup> The majority of idiopathic angiosarcomas are located on the head and neck (62%), postradiation lesions predominate on the trunk (24%), particularly in the pectoral area (postradiation of the breast) and after lymphedema on the limbs (11%). Most postradiation angiosarcomas appear after radiotherapy due to breast cancer,<sup>32</sup> but there are cases in other irradiated areas and not just because of malignant processes. The latency time between radiotherapy and the development of angiosarcoma varies, with a mean of 5 years for breast sites and 10 years for other sites. Angiosarcomas due to lymphedema predominately occur in areas of chronic lymphedema on the arms of women who undergo radical mastectomy (Stewart-Treves syndrome),<sup>33</sup> but cases have been reported of lesions over lymphedema of any etiology. The time between presentation of lymphedema and development of angiosarcomas varies greatly between 1 year and 30 years.

The initial most characteristic form is a bruise-like lesion, at times edematous, with a poor defined frequency, that tends to go unnoticed initially, particularly on the scalp of patients with hair.<sup>34</sup> In the case of angiosarcoma of the head and neck, the true extent of the lesion can be better appreciated if the patient holds his or her head below the level of the heart for a few seconds. This maneuver will make the subclinical part become more visible as it takes

on a violaceous tone and edematous appearance.<sup>35</sup> Later in the clinical course, papules and nodules appear, occasionally with ulceration and bleeding in advanced phases. Some cases present directly with papules and nodules with hardly any prior bruise-like phase. The mean size on diagnosis is 3-5 cm.<sup>28,29</sup> Angiosarcomas can appear as a solitary or multifocal tumor and the lesion will often extend beyond the clinically appreciable limits. Clinical suspicion of cutaneous angiosarcoma should be confirmed by biopsy.

# **Histologic Diagnosis**

The 3 types of cutaneous angiosarcoma have overlapping histopathologic characteristics. Well-differentiated angiosarcomas show vascular lumina lined by flattened endothelial cells, dissecting collagen bundles, with limited cell atypia. Histologic diagnosis is complex in these phases and it is useful to recognize some endothelia with prominent, pleomorphic cells with hyperchromatic nuclei that tend to protrude and create some papillae, with several endothelial cell layers in the vascular lumina.<sup>36,37</sup> The vascular conduits are irregular and tend to form anastomosing channels (Fig. 6). In the worst differentiated cases, tumor cells are epithelioid or fusiform, with marked atypia and abundant mitosis and a more solid growth pattern with few vascular lumina, such that they can be confused with carcinoma or even melanomas or fibrosarcomas. The presence of intracytoplasmic vacuoles as expression of primitive vascular differentiation can be very useful for suspicion of correct diagnosis in these cases. Infiltration in the case of undifferentiated angiosarcomas is very destructive and normal components of the dermis and skin appendages disappear. A patchy inflammatory infiltrate often accompanies the process and this infiltrate may at times be so dense that it resembles lymphoma.<sup>38</sup> The extent of accompanying red blood cells and hemosiderin is very variable. Different degrees of differentiation may often be found in the same angiosarcoma. The epidermis may be normal, atrophic, or ulcerated. The extent of differentiation of cutaneous angiosarcomas is not traditionally thought to have an impact on prognosis, and so, unlike with other sarcomas, the histologic grade is not taken into account for staging.<sup>3</sup> This approach may change in the future, as a recent study with the largest series of cutaneous angiosarcomas and soft tissue angiosarcomas published to date, with 821 patients, developed a prognostic model for survial which included histopathologic grade.<sup>25</sup>

Study of angiosarcoma should be completed with an immunohistochemical panel that includes a basic panel for spindle-cell tumors (CD31, pancytokeratins, S110, and actin) and additional vascular markers (CD34, erythroblast transformation-specific-related gene [ERG], podoplanin). Some cases of angiosarcoma with predominance of epithe-lioid cells may be positive for cytokeratins; however, positivity for vascular markers such as CD31, ERG, and/or podoplanin can rule out undifferentiated carcinoma. In recent years, it has been shown that many angiosarcomas have MYC amplification/overexpression. In most studies, MYC amplification is found in between 50% and 100% of secondary angiosarcomas but not generally in idiopathic ones,<sup>40-42</sup> but MYC amplification or overexpression has also

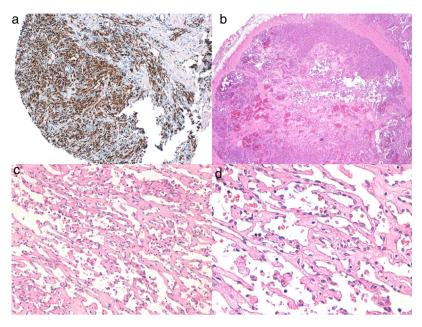

Figure 6 A, Immunohistochemistry of cutaneous angiosarcoma that is positive for ERG (typically with a nuclear pattern). B, Angiosarcoma with predominance of areas with vasoformative pattern. C, D, Detailed images of neoplastic endothelial cells, which in this case are prominent but without noteworthy atypia.

been detected in some idiopathic angiosarcomas.<sup>43,44</sup> However, almost all studies have shown the absence of MYC amplification or overexpression in atypical postradiation vascular proliferations, and so positivity in a doubtful case of vascular proliferation in the irradiated area almost rules out angiosarcoma.

The origin of angiosarcoma in blood vessels or lymphatic vessels is subject to debate. Expression of CD31 or CD34 is greater in the most differentiated areas, but in neither case is it constant.<sup>45</sup> Immunohistochemical markers relatively specific for lymphatic vessels, such as podoplanin, D2-40, LYVE-1, and PROX-1, are usually positive in cutaneous angiosarcomas, often expressed with a mixed immunohistochemical pattern of endothelial blood vessels and endothelial lymphatic vessels.<sup>38,46,47</sup> Although exceptional, cases have been reported of cutaneous angiosarcomas that express S-100 protein,<sup>48</sup> or neuroendocrine markers.<sup>49</sup>

## Staging

Although there are no guidelines for the management of cutaneous angiosarcoma, given that the most frequent site of metastasis is the lung<sup>50</sup> followed by the lymph nodes,<sup>29,51</sup> thoracoabdominal computed tomography is usually recommended after pathological diagnosis. This imaging study should include the cervical region in the case of an angiosarcoma of the head and neck and the pelvis in in the case of abdominopelvic postradiation angiosarcomas. The presence of regional or distant dissemination is not uncommon with angiosarcomas, and is reported in 30% and 10% of cases, respectively.<sup>29</sup>

There is no TNM staging specific to angiosarcomas, and so the TNM staging for soft tissue sarcomas of the American Joint Committee on Cancer classification, adapted to angiosarcomas, is used. In the case of angiosarcomas, as histologic grade is not currently considered to impact prognosis, stage IA and IIA is grouped in some studies with stages IB and IIB, which in other sarcomas are differentiated only by histologic grade.

#### Treatment

The only treatment shown to be potentially curative in cutaneous angiosarcoma is surgery, although cure only occurs sporadically. However, in inoperable or metastatic cases, radiotherapy and/or chemotherapy have a recognized palliative role. Moreover, some recent studies have also included radiotherapy as an adjuvant to surgery in localized cases of angiosarcoma,<sup>50,51</sup> and some authors have even recommended to irradiate regional lymph nodes,<sup>52</sup> but this is not common practice. The problem with surgery in cutaneous angiosarcoma is at times the multicenter character and the poor clinical delimitation in others, as well as the fact that they are often diagnosed when lesions exceed 5 cm in size. In addition to these factors, patients are often elderly which makes it more difficult to obtain suitable surgical margins. In general, if the tumor characteristics and general state of the patient permit, treatment of cutaneous angiosarcoma is surgical excision with sufficient margins. The most accepted is surgery with 3 cm margin with respect to the clinically appreciable limits.<sup>53</sup> The depth of the margin is not well established, given that this is a dermal sarcoma, though it would appear reasonable to reach the fascia without excising them. In the most infiltrative cases, however, the muscle should be included to achieve clear margins. Margins with angiosarcoma involvement have been shown to be a factor for poor prognosis in several studies.<sup>28,30,51</sup> In the case of breast involvement, most studies suggest total mastectomy or more or less extensive excisions of irradiated skin. In complex cases, prior

biopsy mapping can help assist with presurgical planning. Whenever possible, in cutaneous oncology, direct closure, grafts, or second intent closures are preferred to facilitate follow-up and not mask possible local recurrence with surgical reconstruction, but this may be difficult or impossible after more radical excisions of mammary angiosarcomas that require total mastectomy with irradiation of the entire skin. In the case of angiosarcomas caused by lymphedema, a study reviewed reports of 160 patients with Stewart-Treves syndrome and found absence of benefit of amputation compared with radical surgery (with 2 or 3 cm margin) in these cases, and so limb amputation does not appear to be justified in such angiosarcomas.<sup>54</sup>

In cases in which surgery is impossible, that is multicentric or extensive lesions, or those that affect areas that complicate surgery, radiotherapy is the treatment of choice.<sup>55</sup> The dose of radiotherapy for cutaneous angiosarcoma is usually 60 Gy distributed in 20 sessions of 3 Gy each. When used as an adjuvant to surgery, the doses are similar, except when indicated for postradiation angiosarcomas, in which the dose will usually be lower (45-50 Gy).

The only role of chemotherapy in angiosarcoma is as a palliative treatment, reserved for relapsed or metastatic lesions not amenable to surgery. A neoadjuvant role has also recently been proposed for chemotherapy prior to surgery in periorbital sites.<sup>56</sup> The most widely used chemotherapies in angiosarcoma are docetaxel,<sup>57,58</sup> paclitaxel,<sup>59</sup> and liposomal doxorrubicin,<sup>60</sup> but the current NCCN guidelines also include vinorelbine, sorafenib, sunitinib, and bevacizumab, although the results with these latter 3 antiangiogenic agents have been disappointing. Combination with beta blockers in this phase of palliative treatment may be of some benefit for the patient.<sup>61,62</sup>

#### Follow-up

There are no standard guidelines for follow-up of cutaneous angiosarcomas. In our group, we have close clinical follow-up, with check-ups every 3-6 months for the first few years, and then yearly check-ups for 10 years. In these visits, we examine the entire skin and palpate the corresponding territorial lymph nodes. At least once a year, we perform a laboratory analysis and thoracoabdominopelvic computed tomography study.

# **Conflicts of Interest**

The authors declare that they have no conflicts of interest.

# References

- Hiatt KM, Nelson AM, Lichy JH, Fanburg-Smith JC. Classic Kaposi sarcoma in the United States over the last two decades: A clinicopathologic and molecular study of 438 non-HIV-related Kaposi sarcoma patients with comparison to HIV-related Kaposi sarcoma. Mod Pathol. 2008;21:572–82.
- Martro E, Esteve A, Schulz TF, Sheldon J, Gambus G, Munoz R, et al. Risk factors for human Herpesvirus 8 infection and AIDS-associated Kaposi's sarcoma among men who have sex with men in a European multicentre study. Int J Cancer. 2007;120:1129–35.

- Brenner B, Rakowsky E, Katz A, Gutman H, Sulkes A, Schacter J, et al. Tailoring treatment for classical Kaposi's sarcoma: Comprehensive clinical guidelines. Int J Oncol. 1999;14:1097–102.
- Geddes M, Franceschi S, Barchielli A, Falcini F, Carli S, Cocconi G, et al. Kaposi's sarcoma in Italy before and after the AIDS epidemic. Br J Cancer. 1994;69:333–6.
- PDQ Adult Treatment Editorial Board. Kaposi Sarcoma Treatment (PDQ<sup>®</sup>): Health Professional Version. En: PDQ Cancer Information Summaries. Bethesda (MD): National Cancer Institute (US); 2002 [consultado 23 Sep 2016]. Disponible en: http://www.ncbi.nlm.nih.gov/books/NBK65897/.
- 6. Raeisi D, Payandeh M, Madani SH, Zare ME, Kansestani AN, Hashemian AH. Kaposi's Sarcoma after kidney transplantation: A 21-years experience. Int J Hematol Oncol Stem Cell Res. 2013;7:29–33.
- 7. Grabar S, Abraham B, Mahamat A, del Giudice P, Rosenthal E, Costagliola D. Differential impact of combination antiretroviral therapy in preventing Kaposi's sarcoma with and without visceral involvement. J Clin Oncol. 2006;24:14–3408.
- Lanternier F, Lebbe C, Schartz N, Farhi D, Marcelin AG, Kerob D, et al. Kaposi's sarcoma in HIV-negative men having sex with men. AIDS. 2008;22:1163–8.
- Krown SE, Testa MA, Huang J. AIDS-related Kaposi's sarcoma: Prospective validation of the AIDS Clinical Trials Group staging classification AIDS Clinical Trials Group Oncology Committee. J Clin Oncol. 1997;15:3085–92.
- Regnier-Rosencher E, Guillot B, Dupin N. Treatments for classic Kaposi sarcoma: A systematic review of the literature. J Am Acad Dermatol. 2013;68:313–31.
- Di Lorenzo G, Kreuter A, di Trolio R, Guarini A, Romano C, Montesarchio V, et al. Activity and safety of pegylated liposomal doxorubicin as first-line therapy in the treatment of non-visceral classic Kaposi's sarcoma: A multicenter study. J Invest Dermatol. 2008;128:1578–80.
- **12.** Di Lorenzo G, di Trolio R, Montesarchio V, Palmieri G, Nappa P, Delfino M, et al. Pegylated liposomal doxorubicin as second-line therapy in the treatment of patients with advanced classic Kaposi sarcoma: A retrospective study. Cancer. 2008;112:1147–52.
- Brambilla L, Labianca R, Boneschi V, Fossati S, Dallavalle G, Finzi AF, et al. Mediterranean Kaposi's sarcoma in the elderly. A randomized study of oral etoposide versus vinblastine. Cancer. 1994;74:8–2873.
- Bower M, dalla Pria A, Coyle C, Andrews E, Tittle V, Dhoot S, et al. Prospective stage-stratified approach to AIDS-related Kaposi's sarcoma. J Clin Oncol. 2014;32:409–14.
- Boudreaux AA, Smith LL, Cosby CD, Bason MM, Tappero JW, Berger TG. Intralesional vinblastine for cutaneous Kaposi's sarcoma associated with acquired immunodeficiency syndrome. A clinical trial to evaluate efficacy and discomfort associated with infection. J Am Acad Dermatol. 1993;28:61–5.
- Conill C, Alsina M, Verger E, Henriquez I. Radiation therapy in AIDS-related cutaneous Kaposi's sarcoma. Dermatology. 1997;195:40–2.
- 17. Martin-Carbonero L, Barrios A, Saballs P, Sirera G, Santos J, Palacios R, et al. Pegylated liposomal doxorubicin plus highly active antiretroviral therapy versus highly active antiretroviral therapy alone in HIV patients with Kaposi's sarcoma. AIDS. 2004;18:1737–40.
- Gbabe OF, Okwundu CI, Dedicoat M, Freeman EE. Treatment of severe or progressive Kaposi's sarcoma in HIV-infected adults. Cochrane Database Syst Rev. 2014:CD 003256.
- Nunez M, Saballs P, Valencia ME, Santos J, Ferrer E, Santos I, et al. Response to liposomal doxorubicin and clinical outcome of HIV-1-infected patients with Kaposi's sarcoma receiving highly active antiretroviral therapy. HIV Clin Trials. 2001;2:429–37.
- 20. Martin-Carbonero L, Palacios R, Valencia E, Saballs P, Sirera G, Santos I, et al. Long-term prognosis of HIV-infected patients

with Kaposi sarcoma treated with pegylated liposomal doxorubicin. Clin Infect Dis. 2008;47:410-7.

- 21. Northfelt DW, Dezube BJ, Thommes JA, Miller BJ, Fischl MA, Friedman-Kien A, et al. Pegylated-liposomal doxorubicin versus doxorubicin, bleomycin, and vincristine in the treatment of AIDS-related Kaposi's sarcoma: Results of a randomized phase III clinical trial. J Clin Oncol. 1998;16:2445-51.
- 22. Cooley T, Henry D, Tonda M, Sun S, O'Connell M, Rackoff W. A randomized, double-blind study of pegylated liposomal doxorubicin for the treatment of AIDS-related Kaposi's sarcoma. Oncologist. 2007;12:114–23.
- 23. Welles L, Saville MW, Lietzau J, Pluda JM, Wyvill KM, Feuerstein I, et al. Phase II trial with dose titration of paclitaxel for the therapy of human immunodeficiency virus-associated Kaposi's sarcoma. J Clin Oncol. 1998;16:1112–21.
- 24. Cianfrocca M, Lee S, von Roenn J, Tulpule A, Dezube BJ, Aboulafia DM, et al. Randomized trial of paclitaxel versus pegylated liposomal doxorubicin for advanced human immunodeficiency virus-associated Kaposi sarcoma: Evidence of symptom palliation from chemotherapy. Cancer. 2010;116:3969–77.
- Sinnamon AJ, Neuwirth MG, McMillan MT, Ecker BL, Bartlett EK, Zhang PJ, et al. A prognostic model for resectable soft tissue and cutaneous angiosarcoma. J Surg Oncol. 2016;114:557–63.
- 26. Fayette J, Martin E, Piperno-Neumann S, le Cesne A, Robert C, Bonvalot S, et al. Angiosarcomas, a heterogeneous group of sarcomas with specific behavior depending on primary site: A retrospective study of 161 cases. Ann Oncol. 2007;18: 2030–6.
- Holden CA, Spittle MF, Jones EW. Angiosarcoma of the face and scalp, prognosis and treatment. Cancer. 1987;59:1046–57.
- Perez MC, Padhya TA, Messina JL, Jackson RS, Gonzalez RJ, Bui MM, et al. Cutaneous angiosarcoma: A single-institution experience. Ann Surg Oncol. 2013;20:3391–7.
- 29. Albores-Saavedra J, Schwartz AM, Henson DE, Kostun L, Hart A, Angeles-Albores D, et al. Cutaneous angiosarcoma. Analysis of 434 cases from the Surveillance, Epidemiology, and End Results Program, 1973-2007. Ann Diagn Pathol. 2011;15:93–7.
- **30.** Morgan MB, Swann M, Somach S, Eng W, Smoller B. Cutaneous angiosarcoma: A case series with prognostic correlation. J Am Acad Dermatol. 2004;50:867–74.
- **31.** Rouhani P, Fletcher CD, Devesa SS, Toro JR. Cutaneous soft tissue sarcoma incidence patterns in the U.S.: An analysis of 12,114 cases. Cancer. 2008;113:616–27.
- Hodgson NC, Bowen-Wells C, Moffat F, Franceschi D, Avisar E. Angiosarcomas of the breast: A review of 70 cases. Am J Clin Oncol. 2007;30:570–3.
- Stewart FW, Treves N. Lymphangiosarcoma in postmastectomy lymphedema; a report of six cases in elephantiasis chirurgica. Cancer. 1948;1:64–81.
- **34.** Bernstein JM, Irish JC, Brown DH, Goldstein D, Chung P, Razak ARA, et al. Survival outcomes for cutaneous angiosarcoma of the scalp versus face. Head Neck. 2017;39:1205–11.
- **35.** Asgari MM, Cockerell CJ, Weitzul S. The head-tilt maneuver: A clinical aid in recognizing head and neck angiosarcomas. Arch Dermatol. 2007;143:75–7.
- 36. Requena L, Sangueza OP. Cutaneous vascular proliferations. Part III. Malignant neoplasms, other cutaneous neoplasms with significant vascular component, and disorders erroneously considered as vascular neoplasms. J Am Acad Dermatol. 1998;38 2 Pt 1:143–75, quiz 76-8.
- **37.** Hunt SJ, Santa Cruz DJ. Vascular tumors of the skin: A selective review. Semin Diagn Pathol. 2004;21:166–218.
- Requena L, Santonja C, Stutz N, Kaddu S, Weenig RH, Kutzner H, et al. Pseudolymphomatous cutaneous angiosarcoma: A rare variant of cutaneous angiosarcoma readily mistaken for cutaneous lymphoma. Am J Dermatopathol. 2007;29: 342–50.

- Pawlik TM, Paulino AF, McGinn CJ, Baker LH, Cohen DS, Morris JS, et al. Cutaneous angiosarcoma of the scalp: A multidisciplinary approach. Cancer. 2003;98:1716–26.
- **40.** Manner J, Radlwimmer B, Hohenberger P, Mossinger K, Kuffer S, Sauer C, et al. MYC high level gene amplification is a distinctive feature of angiosarcomas after irradiation or chronic lymphedema. Am J Pathol. 2010;176:34–9.
- **41.** Fraga-Guedes C, Andre S, Mastropasqua MG, Botteri E, Toesca A, Rocha RM, et al. Angiosarcoma and atypical vascular lesions of the breast: Diagnostic and prognostic role of MYC gene amplification and protein expression. Breast Cancer Res Treat. 2015;151:131–40.
- **42.** Mentzel T, Schildhaus HU, Palmedo G, Buttner R, Kutzner H. Postradiation cutaneous angiosarcoma after treatment of breast carcinoma is characterized by MYC amplification in contrast to atypical vascular lesions after radiotherapy and control cases: Clinicopathological, immunohistochemical and molecular analysis of 66 cases. Mod Pathol. 2012;25:75–85.
- **43.** Shon W, Sukov WR, Jenkins SM, Folpe AL. MYC amplification and overexpression in primary cutaneous angiosarcoma: A fluorescence in-situ hybridization and immunohistochemical study. Mod Pathol. 2014;27:509–15.
- 44. Udager AM, Ishikawa MK, Lucas DR, McHugh JB, Patel RM. MYC immunohistochemistry in angiosarcoma and atypical vascular lesions: Practical considerations based on a single institutional experience. Pathology. 2016;48:697–704.
- **45.** Orchard GE, Zelger B, Jones EW, Jones RR. An immunocytochemical assessment of 19 cases of cutaneous angiosarcoma. Histopathology. 1996;28:235–40.
- 46. Kahn HJ, Bailey D, Marks A. Monoclonal antibody D2-40, a new marker of lymphatic endothelium, reacts with Kaposi's sarcoma and a subset of angiosarcomas. Mod Pathol. 2002;15:434–40.
- 47. Breiteneder-Geleff S, Soleiman A, Kowalski H, Horvat R, Amann G, Kriehuber E, et al. Angiosarcomas express mixed endothelial phenotypes of blood and lymphatic capillaries: Podoplanin as a specific marker for lymphatic endothelium. Am J Pathol. 1999;154:385–94.
- 48. Macías-García L, Lara-Bohorquez C, Jorquera-Barquero E, Ríos-Martín JJ. Recurrent cutaneous angiosarcoma of the scalp with aberrant expression of \$100: A case report. Am J Dermatopathol. 2018;40:419–22.
- 49. Machado I, Santonja C, Huerta V, Cruz J, Requena C, Requena L, et al. Unusual neuroendocrine differentiation in a small round cell angiosarcoma. A potential histologic mimicker of superficial Ewing sarcoma. Am J Dermatopathol. 2018, http://dx.doi.org/10.1097/DAD.00000000001130 [Epub ahead of print].
- Grundahl JE, Hallermann C, Schulze HJ, Klein M, Wermker K. Cutaneous angiosarcoma of head and neck: A new predictive score for locoregional metastasis. Transl Oncol. 2015;8:169–75.
- Dettenborn T, Wermker K, Schulze HJ, Klein M, Schwipper V, Hallermann C. Prognostic features in angiosarcoma of the head and neck: A retrospective monocenter study. J Craniomaxillofac Surg. 2014;42:1623–8.
- Mendenhall WM, Mendenhall CM, Werning JW, Reith JD, Mendenhall NP. Cutaneous angiosarcoma. Am J Clin Oncol. 2006;29:524–8.
- Lindford A, Bohling T, Vaalavirta L, Tenhunen M, Jahkola T, Tukiainen E. Surgical management of radiation-associated cutaneous breast angiosarcoma. J Plast Reconstr Aesthet Surg. 2011;64:1036–42.
- 54. Grobmyer SR, Daly JM, Glotzbach RE, Grobmyer A 3rd. Role of surgery in the management of postmastectomy extremity angiosarcoma (Stewart-Treves syndrome). J Surg Oncol. 2000;73:182–8.
- 55. Veness M, Cooper S. Treatment of cutaneous angiosarcomas of the head and neck. Australas Radiol. 1995;39:277–81.

- 56. DeMartelaere SL, Roberts D, Burgess MA, Morrison WH, Pisters PW, Sturgis EM, et al. Neoadjuvant chemotherapy-specific and overall treatment outcomes in patients with cutaneous angiosarcoma of the face with periorbital involvement. Head Neck. 2008;30:639–46.
- Veliz M, Chang V, Kasimis B, Choe JK. Durable response of angiosarcoma of the face and scalp to docetaxel. Clin Oncol (R Coll Radiol). 2007;19:210.
- Nagano T, Yamada Y, Ikeda T, Kanki H, Kamo T, Nishigori C. Docetaxel: A therapeutic option in the treatment of cutaneous angiosarcoma: Report of 9 patients. Cancer. 2007;110:648–51.
- 59. Fury MG, Antonescu CR, van Zee KJ, Brennan MF, Maki RG. A 14-year retrospective review of angiosarcoma: Clinical characteristics, prognostic factors, and treatment outcomes with surgery and chemotherapy. Cancer J. 2005;11:241–7.
- 60. Eiling S, Lischner S, Busch JO, Rothaupt D, Christophers E, Hauschild A. Complete remission of a radio-resistant cutaneous angiosarcoma of the scalp by systemic treatment with liposomal doxorubicin. Br J Dermatol. 2002;147: 150–3.
- **61.** Chow W, Amaya CN, Rains S, Chow M, Dickerson EB, Bryan BA. Growth attenuation of cutaneous angiosarcoma with propranolol-mediated beta-blockade. JAMA Dermatol. 2015;151:1226–9.
- **62.** Pasquier E, Andre N, Street J, Chougule A, Rekhi B, Ghosh J, et al. Effective management of advanced angiosarcoma by the synergistic combination of propranolol and vinblastine-based metronomic chemotherapy: A bench to bedside study. EBioMedicine. 2016;6:87–95.