

- with a reappraisal of histogenesis. *Am J Dermatopathol.* 2001;23:104–11.
4. Sandell RF, Carter JM, Folpe AL. Solitary (juvenile) xanthogranuloma: A comprehensive immunohistochemical study emphasizing recently developed markers of histiocytic lineage. *Hum Pathol.* 2015;46:1390–7.
 5. Niklitschek S, Niklitschek I, González S, Wortsman X. Color doppler sonography of cutaneous juvenile xanthogranuloma with clinical and histologic correlations. *J Ultrasound Med.* 2016;35:212–5.
 6. Huang CC, Ko SF, Huang HY, Ng SH, Lee TY, Lee YW, et al. Epidermal cysts in the superficial soft tissue: Sonographic features with an emphasis on the pseudotestis pattern. *J Ultrasound Med.* 2011;30:11–7.
 7. Choo HJ, Lee SJ, Lee YH, Lee JH, Oh M, Kim MH, et al. Pilomatricomas: The diagnostic value of ultrasound. *Skeletal Radiol.* 2010;39:243–50.
 8. Wortsman X. Sonography of facial cutaneous basal cell carcinoma: A first-line imaging technique. *J Ultrasound Med.* 2013;32:567–72.
 9. Wortsman X, Vergara P, Castro A, Saavedra D, Bobadilla F, Sazunic I, et al. Ultrasound as predictor of histologic subtypes linked to recurrence in basal cell carcinoma of the skin. *J Eur Acad Dermatol Venereol.* 2015;29:702–7.
 10. Echeverría-García B, Hernández-NunPez A, Borbujo J. Ecografía cutánea en el paciente pediátrico. *Actual Med.* 2014;99 Supl:52–68.
- C. Martínez-Morán,^{a,*} B. Echeverría-García,^a J.C. Tardío,^b J. Borbujo^a
- ^a *Servicio de Dermatología, Hospital Universitario de Fuenlabrada, Madrid, Spain*
^b *Servicio de Anatomía Patológica, Hospital Universitario de Fuenlabrada, Madrid, Spain*
- Corresponding author.
 E-mail address: cmmoran@salud.madrid.org
 (C. Martínez-Morán).
 1578-2190/
 © 2017 Elsevier España, S.L.U. and AEDV. All rights reserved.

Oral Ivermectin to Treat Papulopustular Rosacea in an Immunocompetent Patient[☆]



Tratamiento con ivermectina oral en un paciente inmunocompetente con rosácea pápulo-pustulosa

Dear Editor:

Papulopustular rosacea is a chronic inflammatory disease characterized by erythematous, papular, and papulopustular lesions on the face with variable ocular involvement. Various antimicrobial treatments such as erythromycin, metronidazole, permethrin, and oral tetracyclines have proven effective, as well as topical immunomodulators and, in severe cases, oral isotretinoin.¹ However, despite the varied therapeutic arsenal available, rosacea can be difficult to treat in some patients.

Our patient was a 44-year-old man who had had facial rosacea since age 30 years and no other past history of interest. Over the course of his illness, the patient had received treatment with retinoids and topical immunomodulators, oral cloxacillin, and repeated cycles of doxycycline, with only partial and/or transient improvement. Physical examination revealed diffuse erythema and a moderate number of papuloerythematous lesions on both cheeks and the dorsum of the nose (Fig. 1A). After obtaining informed consent from the patient, we recommended treatment with a single 250 µg/kg dose of oral ivermectin and specifically instructed

the patient not to apply any topical treatment. After 2 weeks, significant improvement was observed and the disease has remained in complete remission for 6 months after treatment (Fig. 1B).

The etiology and pathogenesis of rosacea is not fully understood. It is thought to be caused by a combination of factors, including augmented immune response, neuroimmune dysregulation, and vasoregulatory alterations.² There is growing evidence that *Demodex* mites play a role in the etiology and pathogenesis of rosacea. The density of *Demodex* organisms has been found to be greater in areas affected by rosacea than in healthy skin, and these mites have been found in a significant proportion of patients with rosacea.³ Good response to acaricidal agents has been reported.¹ In addition, *Demodex* mites have started to gain recognition as one of the numerous factors that trigger the expression of Toll-like receptors 2 (TLR-2), giving rise to the exacerbated immune response observed in patients with papulopustular rosacea.³ Ivermectin is an antiparasitic agent that has been widely used since 1988 for oral treatment of filariasis and other parasitic infections. Ivermectin not only has an antiparasitic effect but also has an immunomodulatory and anti-inflammatory effect by inhibiting the lipopolysaccharide-induced production of cytokines.⁴ The use of topical ivermectin for the treatment of rosacea was approved by the US Food and Drug Administration in 2014 and by the European Medicines Agency in 2015. Oral ivermectin has also been successfully used, without formal indication, in the treatment of demodicosis, in both immunosuppressed⁵ and immunocompetent patients.⁶ Oral ivermectin has also been used, with satisfactory results, in 2 healthy patients with papulopustular rosacea; in 1 case, the patient received 3 mg/d for 8 days in association with 5% topical permethrin 3 times a week,⁷ and in the other case, a child with severe oculocutaneous rosacea received a single dose of 250 µg/kg.⁸

[☆] Please cite this article as: Hernández-Martín Á. Tratamiento con ivermectina oral en un paciente inmunocompetente con rosácea pápulo-pustulosa. *Actas Dermosifiliogr.* 2017;108:685–686.

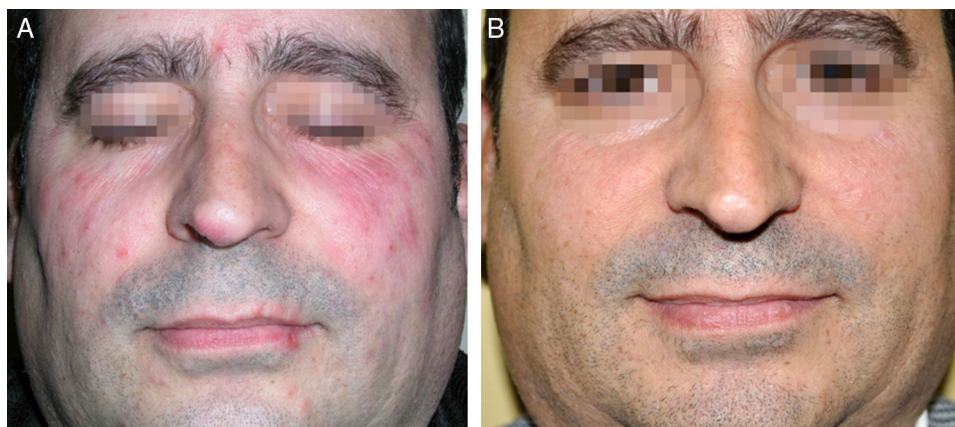

Figure 1 A, Clinical appearance of the lesions before treatment with a single dose of oral ivermectin (250 µg/kg). B, Clinical appearance 6 months later.

Rosacea can be treated but not cured. Like all chronic diseases, rosacea requires safe, effective treatment that achieves long periods of remission. In patients who have received oral ivermectin for the treatment of systemic infections, adverse effects have been very rare (<1%) over the past few decades and appear to be related to parasite load.⁹ Similarly, no serious adverse effects have been reported when a single dose (200 µg/kg) has been given for the treatment of scabies.¹ However, only short-term safety studies have been carried out and it is not known whether repeated treatment is safe. Our patient had no adverse effects and prolonged remission was achieved with a single dose, but prospective studies with large groups of patients are needed in order to confirm our results.

Conflicts of Interest

The authors declare that they have no conflicts of interest.

References

1. Van Zuuren EJ, Fedorowicz Z, Carter B, van der Linden MMD, Charland L. Interventions for rosacea. *Cochrane database Syst Rev.* 2015;4:CD003262.
2. Del Rosso JQ. Advances in understanding and managing rosacea: Part 1: Connecting the dots between pathophysiological mechanisms and common clinical features of rosacea with emphasis on vascular changes and facial erythema. *J Clin Aesthet Dermatol.* 2012;5:16–25.
3. Forton FMN. Papulopustular rosacea, skin immunity and Demodex: Pityriasis folliculorum as a missing link. *J Eur Acad Dermatology Venereol.* 2012;26:19–28.
4. Zhang X, Song Y, Ci X, An N, Ju Y, Li H, et al. Ivermectin inhibits LPS-induced production of inflammatory cytokines and improves LPS-induced survival in mice. *Inflamm Res.* 2008;57:524–9.
5. Clyti E, Nacher M, Sainte-Marie D, Pradinaud R, Couppie P. Ivermectin treatment of three cases of demodicidosis during human immunodeficiency virus infection. *Int J Dermatol.* 2006;45:1066–8.
6. Forstinger C, Kittler H, Binder M. Treatment of rosacea-like demodicidosis with oral ivermectin and topical permethrin cream. *J Am Acad Dermatol.* 1999;41 5 Pt 1:775–7.
7. Allen KJ, Davis CL, Billings SD, Mousdicas N. Recalcitrant papulopustular rosacea in an immunocompetent patient responding to combination therapy with oral ivermectin and topical permethrin. *Cutis.* 2007;80.
8. Brown M, Hernández-Martín A, Clement A, Colmenero I, Torreló A. Severe demodexfolliculorum-associated oculocutaneous rosacea in a girl successfully treated with ivermectin. *JAMA Dermatol.* 2014;150:61–3.
9. Mackenzie CD, Geary TG, Gerlach JA. Possible pathogenic pathways in the adverse clinical events seen following ivermectin administration to onchocerciasis patients. *Filaria J.* 2003;2 Suppl 1:55.

Á. Hernández-Martín^{a,b}

^a Servicio de Dermatología, Hospital Beata María Ana de Jesús, Madrid, Spain

^b Servicio de Dermatología, Hospital Infantil del Niño Jesús, Madrid, Madrid, Spain

E-mail address: ahernandez_hnj@yahoo.es

1578-2190/

© 2017 Elsevier España, S.L.U. and AEDV. All rights reserved.