

REVIEW

Immunohistochemistry in Dermatopathology: A Review of the Most Commonly Used Antibodies (Part II) $\stackrel{\mbox{\tiny $\%$}}{\sim}$

L. Fuertes,^a C. Santonja,^b H. Kutzner,^c L. Requena^{a,*}

^a Servicio de Dermatología, Fundación Jiménez Díaz, Universidad Autónoma, Madrid, Spain

^b Servicio de Anatomía Patológica, Fundación Jiménez Díaz, Universidad Autónoma, Madrid, Spain

 $^{\rm c}$ Dermatopathologische Gemeinschaftslabor, Friedrichshafen, Germany

Received 28 January 2012; accepted 2 February 2012 Available online 7 March 2013

KEYWORDS

Dermatopathology; Immunohistochemistry; Markers in skin infections; Muscle markers; Endothelial markers; Neural markers; Neuroendocrine markers; Lymphatic and hematologic markers; Melanocytic markers; Skin metastases

PALABRAS CLAVE

Dermatopatología; Inmunohistoquímica; Marcadores en infecciones cutáneas; Marcadores musculares; Abstract Dermatopathology includes a long list of disorders, some of which have very similar histopathology. Immunohistochemistry is an important auxiliary tool for diagnosis and differential diagnosis, and for predicting the outcome of many skin tumors. It is also the main technique for determining the origin of a tissue or the differentiation of neoplastic cells. In many cases, immunohistochemistry provides a more accurate diagnosis of the different processes that infiltrate the skin. This review examines the role of immunohistochemistry in studying the differentiation and biological behavior of the majority of tumors that can involve the skin. We review immunoperoxidase techniques, discuss the utility of the most commonly used antibodies, and highlight a number of diagnostic problems in which immunohistochemistry may be very useful. In each case, the goal is to reach a specific and definitive diagnosis. In the second part of our review, we examine the most useful and specific antibodies in the study of skin infections and of epithelial, muscular, lymphatic and hematologic, neural, neuroendocrine, and melanocytic neoplasms that affect the skin. Finally, we include a brief review of the immunohistochemical profile of skin metastases of malignant visceral tumors.

 $\ensuremath{\mathbb{C}}$ 2012 Elsevier España, S.L. and AEDV. All rights reserved.

Inmunohistoquímica en dermatopatología: revisión de los anticuerpos utilizados con mayor frecuencia (parte II)

Resumen La dermatopatología incluye una larga lista de entidades, algunas con una histopatología muy similar. La immunohistoquímica representa una importante herramienta de ayuda en el diagnóstico, diagnóstico diferencial y pronóstico de muchas de las neoplasias cutáneas. La inmunohistoquímica es también la mejor técnica para determinar el origen de un tejido o la diferenciación de las células neoplásicas. En muchos casos, la inmunohistoquímica permite un diagnóstico más preciso de los distintos procesos infiltrando la piel. Este artículo revisa

* Corresponding author.

^{*} Please cite this article as: Fuertes L, et al. Inmunohistoquímica en dermatopatología: revisión de los anticuerpos utilizados con mayor frecuencia (parte II). Actas Dermosifiliogr. 2013;104:181–203.

E-mail address: lrequena@fjd.es (L. Requena).

^{1578-2190/\$ -} see front matter © 2012 Elsevier España, S.L. and AEDV. All rights reserved.

Endoteliales; Neurales; Neuroendocrinos; Linfo-hematológicos; Melanocíticos; Metástasis cutáneas el papel de la inmunohistoquímica en el estudio de la diferenciación y el comportamiento biológico de la mayoría de las neoplasias que pueden afectar a la piel. Se revisan las técnicas de inmunoperoxidasa, se discute la utilidad de los anticuerpos utilizados con mayor frecuencia y se presentan una serie de problemas diagnósticos en los que la immunohistoquímica puede resultar muy útil. En cada caso, la finalidad es llegar a un diagnóstico concreto y definitivo. En esta segunda parte de nuestra revisión analizan los anticuerpos más útiles y específicos en el estudio de las infecciones cutáneas, así como de las neoplasias epiteliales, musculares, vasculares, linfo-hematológicas, neurales, neuroendocrinas y melanocíticas afectando a la piel. Al final, se incluye una breve revisión del perfil inmunohistioquímico de las metástasis cutáneas de neoplasias malignas viscerales.

© 2012 Elsevier España, S.L. y AEDV. Todos los derechos reservados.

Antibodies Used in the Identification of Microorganisms in Skin Infections

Only a small group of microbial antibodies are of actual use in dermatopathology, as other diagnostic methods, such as culture or polymerase chain reaction (PCR), have a superior diagnostic yield. Furthermore, immunohistochemical detection of microorganisms or antigens of microbial origin in skin infections requires a strong index of suspicion.¹

Immunostaining with anti-cytomegalovirus antibody gives a nuclear staining pattern in early-stage infections and a nuclear and cytoplasmic pattern in late-stage infections.

There are also commercial antibodies that can identify gene products from herpes simplex virus (HSV) types 1 and 2 (Fig. 1) and varicella-zoster virus (VZV) in skin infections. In all cases, the cells exhibit both nuclear and cytoplasmic staining. Nonetheless, the intensity of staining varies between cells depending on the type of infection. In infections by HSV-1 and HSV-2, for example, epidermal keratinocytes show the strongest staining, while in infections due to VZV, the strongest staining is seen in the cells of the outer root sheath of the hair follicle and in sebocytes of the sebaceous gland. Epidermal keratinocytes, on the contrary, tend to be negative for VZV, at least in the early stages of infection.²

Immunostaining with EPV-LMB (Epstein-Barr virus-encoded latent membrane protein) yields a cytoplasmic pattern. This marker is useful in the diagnosis of posttransplant lymphoproliferative disorder, Hodgkin lymphoma, and other lymphomas. It is also positive in 25% to 50% of nasopharyngeal carcinomas. In dermatopathology, EBV-LMB is also useful for demonstrating the presence of EBV gene products in hairy leukoplakia lesions in patients with acquired immunodeficiency syndrome.^{3,4}

Staining with anti-HHV-8 (human herpes virus 8) antibody yields a nuclear pattern. HHV-8 infects different types of cells, in which it is generally expressed in the latent form as an episomal nuclear structure. The antibody recognizes latent nuclear antigen of HHV-8 involved in the pathogenesis of several tumors, including Kaposi sarcoma (Fig. 2), systemic Castleman disease, and primary effusion lymphoma,

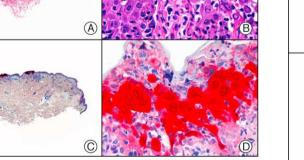

Figure 1 HSV (herpes simplex virus infection). A, Lowpower magnification. B, Characteristic cytopathic effect of HSV, showing nuclei of keratinocytes with peripheral margination of chromatin. C, The same specimen studied immunohistochemically with anti-HSV-1 antibody. D, Positive staining with anti-HSV-1 antibody in the same cells showing the cytopathic effect of HSV.

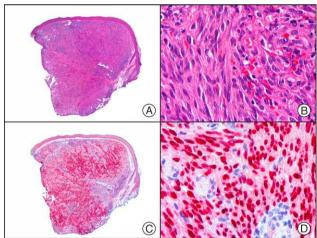

Figure 2 Nodular-stage Kaposi sarcoma. A, Low-power magnification. B, Detail of spindle-cell morphology of neoplastic cells intermingled with several red blood cells. C, The same specimen studied immunohistochemically with anti-HHV (human herpes virus) 8 antibody. D, HHV-8 positivity in the nuclei of most neoplastic cells.

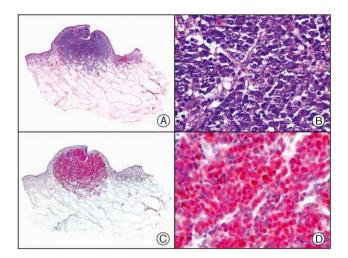

Figure 3 Merkel cell carcinoma. A, Low-power magnification. B, Detail of neoplastic cells showing finely granular nuclear chromatin. C, The same specimen studied immunohistochemically with anti-polyomavirus antibody. D, Detail of intense polyomavirus positivity in the nuclei of neoplastic cells.

and is a very useful diagnostic tool in these settings. It is also of value in differentiating these entities from mimickers.^{5,6}

The clonal integration of a new human polyomavirus was recently demonstrated in the nucleus of Merkel cell carcinoma cells, with viral DNA detected in tumor cells by both PCR and immunohistochemistry⁷ (Fig. 3). This polyomavirus, however, is not exclusive to Merkel cell carcinoma, as it has also been observed in certain squamous cell carcinomas in immunosuppressed patients. It does, however, appear to play a key role in the histogenesis of Merkel cell carcinoma.Human parvovirus B19 can be detected immunohistochemically in the endothelium of congested capillaries in the papillary dermis in skin lesions in papular-purpuric gloves and socks syndrome (Fig. 4) and infectious erythema.⁸⁻¹⁰

A new commercial polyclonal antitreponemal antibody recognizes Treponema pallidum, the bacteria responsible for syphilis, in formalin-fixed and even paraffin-embedded tissue, thus offering greater sensitivity and specificity than traditional silver impregnation methods, such as Steiner or Warthin-Starry stains.¹ Different staining patterns have been observed in skin and mucosal lesions in primary and secondary syphilis. In primary syphilitic sores (chancres), there are more treponemes at the interface between the skin epithelium and the underlying dermis, and also around blood vessels in the papillary dermis (skin lesions) and the chorion (mucosal lesions).¹¹ In secondary syphilis, however, abundant treponemes are only seen at the interface between the skin or mucosal epithelium and the underlying dermis or chorion (Fig. 5). It should, however, be borne in mind that this new antibody is not specific to Tpallidum, as it also identifies other spirochetes, raising the risk of false positives when syphilis is suspected in mucosal lesions.

The anti-BCG polyclonal antibody (B124) has proven to be an extremely valuable screening tool for the detection of bacteria or fungi in skin biopsy specimens. It recognizes all mycobacteria and practically all gram-positive and gramnegative bacteria (Fig. 6), as well as the spores and hyphae

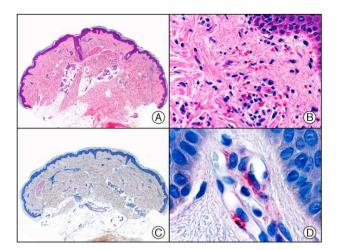

Figure 4 Papular-purpuric gloves and socks syndrome. A, Low-power magnification. B, Lymphocytic infiltrate and extravasated red blood cells surrounding the postcapillary venules in the superficial dermis. C, The same sample studied immunohistochemically with anti-PVB (human parvovirus) 19 antibody. D, Cytoplasmic expression of PVP-19 in endothelial cells.

of dermatophytes and other fungi. It does not recognize leishmaniasis or viral infections. It could perhaps be said that immunostaining with anti-BCG antibody produces similar results to those achieved with the combined use of Gram and periodic acid-Schiff staining.¹²

Lymphoproliferative Disorders

CD45 is a transmembrane glycoprotein with tyrosine phosphatase activity. It is also known as leukocyte common

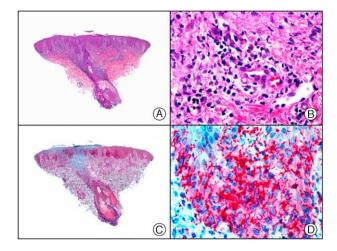

Figure 5 Secondary syphilis. A, Low-power magnification. B, Prominent endothelial and perivascular infiltrate with some plasma cells. C, The same specimen studied immunohistochemically with anti-*Treponema pallidum* antibody. D, High-power magnification showing numerous spirochetes dotted through the epidermal epithelium and showing strong staining for anti-*T pallidum* antibody.

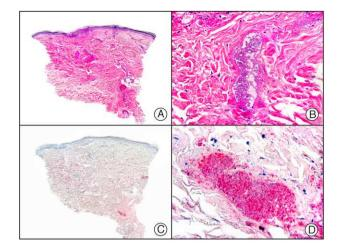

Figure 6 Ecthyma gangrenosum. A, Low-power magnification. B, High-power magnification showing aggregates of basophils in the lumen and the walls of the vessels, corresponding to numerous *Pseudomona aeruginosa* bacteria. C, The same specimen studied immunohistochemically with anti-BCG antibody. D, Detail of positive results obtained with anti-BCG antibody in the lumen and wall of a vessel in the deep dermis.

antigen and is expressed in myeloid leukocytes (Fig. 7) and in certain lymphoid cells, as well as in hematologic malignancies, such as Hodgkin and non-Hodgkin lymphoma, multiple myeloma, and even nonhematologic malignancies, such as histiocytic sarcoma or metastases from neuroen-docrine tumors. The main isoforms of CD45 are CD45RO and CD45RA. CD45RA has the highest molecular weight of the two and is expressed in circulating naïve T cells recognized by anti-CD45RA monoclonal antibodies. CD45RO, by contrast, is expressed in circulating activated T cells and is associated with the acquisition of immune memory (memory T cells).¹³

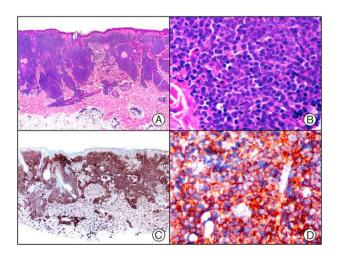

Figure 7 Cutaneous infiltration in chronic myeloid leukemia. A, Low-power magnification. B, Detail of myeloid cells infiltrating the dermis. C, The same specimen studied immuno-histochemically with CD45. D, Detail of CD45-positive neoplastic cells.

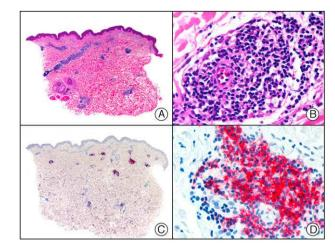

Figure 8 Cutaneous infiltration in chronic B-cell lymphocytic leukemia. A, Low-power magnification. B, Infiltrate composed of small lymphocytes around the dermal vessels. C, The same specimen studied immunohistochemically with CD20. D, Detail of CD20-positive neoplastic cells.

B Cells

CD20 is a B cell-specific marker. It is expressed in approximately 98% of all B-cell lymphomas and B-cell chronic lymphocytic leukemia (Fig. 8), in 50% of B-cell acute lymphoblastic leukemias (ALLs), and in just 10% of plasmablastic lymphomas, myelomas, and plasmacytomas. It is also positive in 20% of Reed-Sternberg cells in Hodgkin lymphoma. It is important to note that B-cell lymphomas treated with monoclonal anti-CD20 antibody (rituximab) may lose CD20 expression.¹⁴

CD79a is expressed before CD20 in the ontogenesis of B cells. It is, however, lost after CD20 during late differentiation stages, explaining why plasma cells are positive for CD79a and negative for CD20. CD79a stains both mature and immature B cells, and recognizes the majority of B-cell tumors, including B-cell ALL (precursor [pre-] B ALL), B-cell lymphoma treated with rituximab, and 50% of plasma cell neoplasms¹⁵ (Fig. 9).

B cell-specific transcription factors PAX-5 (paired box protein 5), BOB-1 (B-cell specific octamer binding protein 1), BLIMP-1 (B lymphocyte-induced maturation protein 1), OCT-2 (octamer-binding factor 2), MUM-1 (multiple myeloma oncogene 1), Bcl-6 (B-cell lymphoma 6), and CD10 can also be used as diagnostic immunohistochemical markers. PAX-5 is expressed in early development stages, while OCT-1 and BOB-1 are expressed in mature B cells; MUM-1 and BLIMP-1, by contrast, are associated with plasma cell differentiation. PAX-5 encodes a B cell-specific transcription factor expressed in pre-B cells and subsequently in B cells up to the moment they differentiate into plasma cells (in which it is downregulated and therefore not expressed). It yields a nuclear staining pattern in almost all B-cell lymphomas (including pre-B ALL), diffuse large B-cell lymphoma without plasmacytic differentiation (CD20-negative) and CD20-negative lymphomas following rituximab treatment. It is negative in tumors with plasma cell differentiation.¹⁵

MUM-1/IRF4 is a 50-kDa nuclear protein encoded by the *MUM1* gene, which was originally identified in multiple

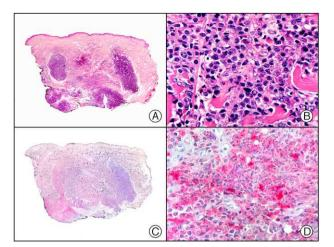

Figure 9 Specific cutaneous infiltration in multiple myeloma. A, Low-power magnification. B, Detail of neoplastic plasma cells. C, The same specimen studied immunohistochemically with CD79a. D, Detail of CD79a-positive neoplastic cells.

myeloma. It is expressed exclusively in cells of lymphocytic and melanocytic origin. It is a marker of postfollicular B cells and activated cells, and is particularly useful for characterizing the histogenesis of large B-cell lymphomas. In addition to multiple myeloma (Fig. 10), it is expressed in diffuse large B-cell lymphoma and activated T cells. The study of MUM-1, CD10, and Bcl-6 expression helps to distinguish between 2 types of tumor with different prognoses: germinal center B-cell lymphomas and the much more aggressive activated B-cell lymphomas. MUM-1 and OCT-2 staining patterns have also been seen to be much stronger in primary cutaneous diffuse large B-cell lymphoma, leg type than in primary cutaneous follicle center lymphoma (FCL), 2 entities that are positive for Bcl-6.¹⁵

The proto-oncogene *Bc16* encodes a 95-kDa protein expressed in normal tonsillar germinal center B cells and

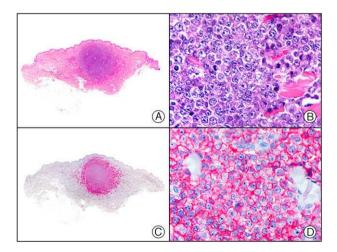

Figure 10 Specific cutaneous infiltration in multiple myeloma. A, Low-power magnification. B, Detail of neoplastic plasma cells. C, The same specimen studied immunohisto-chemically with MUM-1. D, Detail of MUM-1-positive neoplastic cells.

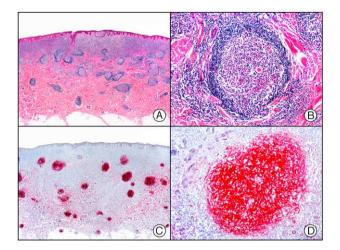

Figure 11 Primary cutaneous follicle center lymphoma. A, Low-power magnification. B, Detail of a neoplastic lymphoid follicle with a germinal center. C, The same specimen studied immunohistochemically with Bcl-6. D, Detail of Bcl-6-positive neoplastic lymphocytes.

related lymphomas. It is involved in the 3q27 translocation associated with non-Hodgkin lymphoma, as well as in large B-cell lymphoma, Burkitt lymphoma, and nodular lymphocyte-predominant Hodgkin lymphoma and nodular sclerosis classical Hodgkin lymphoma. It is negative in primary cutaneous marginal zone B-cell lymphoma and positive in primary cutaneous FCL¹⁶ (Fig. 11).

Bcl-2 is an apoptosis-inhibiting protein. The protooncogene *Bcl-2* is expressed in most T cells, but is absent from normal, activated B cells.¹⁷ It identifies marginal zone B-cell lymphomas and most diffuse large B-cell lymphomas, leg type, and is negative in the majority of cutaneous FCLs (Fig. 12). It can also be of use in identifying the origin of cutaneous follicular lymphoma as strong staining generally indicates spread of the tumor to the skin from the lymph nodes and therefore worse prognosis.¹⁶ Table 1 summarizes the use of B cell–specific transcription factors in the diagnosis of cutaneous B-cell lymphomas.

The expression of Bcl-1/cyclin D1 has relatively good sensitivity (50%-70%) and specificity for mantel cell lymphoma.

CD38 (Fig. 13) and CD138 (Syndecan-1) (Fig. 14) are expressed in normal plasma cells and in 60% to 100% of multiple myelomas and plasmablastic lymphomas; they are found, however, in less than 5% of other large-cell lymphomas with plasmacytic differentiation.¹⁵

Table 1Value of B-Cell Transcription Factors in the Diag-
nosis of Cutaneous B-Cell Lymphomas.

Cutaneous B-Cell lymphoma	Bcl-2	Bcl-6	MUM-1
Marginal zone	+	_	_
Follicle center	±	+	_
Leg-type	+	±	+

Abbreviations: Bcl, B-cell lymphoma; MUM-1, multiple myeloma oncogene 1.

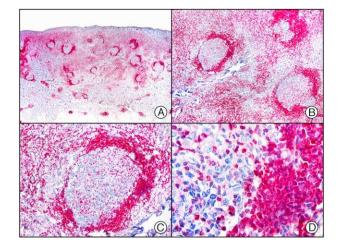

Figure 12 The same specimen as that shown in Figure 11 studied immunohistochemically with Bcl-2 (B-cell lymphoma 2). Note that absence of Bcl-2 expression in the neoplastic B cells but the positive staining in a peripheral ring of reactive lymphocytes.

CD10, also known as neprilysin or neutral endopeptidase, is a cell-surface glycoprotein expressed in a wide variety of normal tissue, such as the brush border of enterocytes in the upper gastrointestinal tract, bile canaliculi, glomerular epithelial cells in the kidney and the brush border of proximal tubular cells, myoepithelial cells of the breast and salivary and sweat glands, placental trophoblasts, and in a minority of myofibroblasts (including cutaneous periadnexal cells). It is also detected in apocrine metaplasia of the breast. In the bone marrow, it is expressed on the surface of stem cells and in myelopoietic cells (including neutrophils). In non-neoplastic lymphoid tissue, CD10 is strongly expressed in follicle center cells (secondary follicles). It is also found in certain mature B cells and in a subpopulation of parafollicular T cells. It stains normal

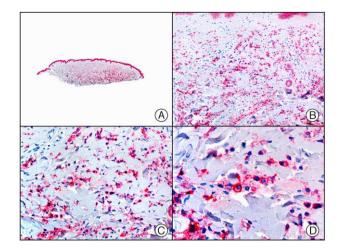

Figure 14 The same specimen as that shown in Figure 13 studied immunohistochemically with CD138. Note the expression of this marker in the neoplastic plasma cells.

germinal centers and approximately 90% of cases of pre-B ALL and blast crisis in chronic myeloid leukemia. It is positive in Burkitt lymphoma and in most FCLs as well as in some cases of diffuse large B-cell lymphoma and mantle cell lymphoma. It is, however, negative in marginal zone B-cell lymphoma.¹⁶ There have been recent reports of CD10 expression in many other cutaneous tumors of very different lineage, including dermatofibroma, dermatofibrosarcoma protuberans, squamous cell carcinoma, atypical fibroxanthoma (Fig. 15), basal cell carcinoma, trichoepithelioma, and melanoma. Finally, CD10 is also expressed in other extracutaneous tumors, such as renal cell carcinoma, endometrial carcinoma, and hepatocellular carcinoma.¹⁸

CD23 is a low-affinity immunoglobulin (Ig) E receptor that is thought to participate in regulation of the IgE response and B-cell activation. It is expressed in mature B cells, including

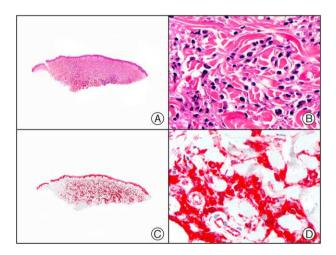

Figure 13 Specific cutaneous infiltration in multiple myeloma. A, Low-power magnification. B, Detail of neoplastic plasma cells. C, The same specimen studied immunohisto-chemically with CD38. D, Detail of CD38-positive neoplastic cells.

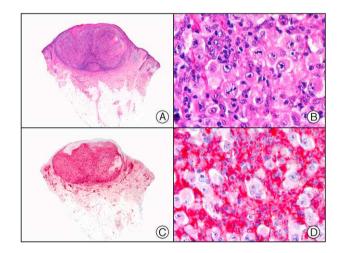

Figure 15 Atypical fibroxanthoma. A, Low-power magnification. B, Detail of neoplastic cells showing an atypical, pleomorphous nucleus and a wide cytoplasm with a foamy appearance. C, The same specimen studied immunohistochemically with CD10. D, Detail showing CD10 expression in many of the neoplastic cells.

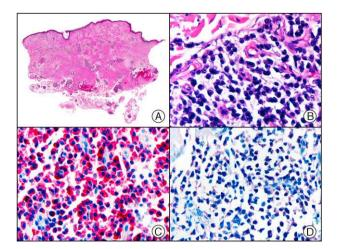

Figure 16 Marginal-zone B-cell lymphoma with differentiation towards plasma cells (this entity was originally called primary cutaneous plasmacytoma). A, Low-power magnification. The homogeneous eosinophilic appearance is due to presence of abundant amyloid deposits. B, Detail of neoplastic plasma cells. C, Strong staining with κ light chains in the cytoplasm of neoplastic cells. D, Negative expression of λ light chains in neoplastic cells.

those in the mantle zone, and, at low levels, in T cells, natural killer (NK) cells, Langerhans cells, and platelets. Although CD23 is positive in mantle cells, it has traditionally been considered to yield negative results in mantle cell lymphoma (with positivity rates ranging from 0%-13%, depending on the series). However, recent studies have reported CD23 positivity in almost 25% of mantel cell lymphomas using more sensitive methods, such as flow cytometric immunophenotyping; it has even been suggested that CD23 expression may be associated with better prognosis.¹⁹

The study of κ and λ light-chain restriction is very useful in demonstrating the monoclonality of B-cell and plasma cell proliferations. Conventional immunohistochemistry results are often difficult to interpret due to the frequent high background noise, but greater specificity is possible using in situ hybridization. The expression of a single κ or λ chain indicates monoclonality (Fig. 16). The expression of both chains in a lymphoid infiltrate, by contrast, reveals B-cell polyclonality, which in many cases is consistent with a reactive (non-neoplastic) process.

T Cells

The monoclonal antibodies anti-CD2, CD3, CD4, CD5, CD7, and CD8 are the main immunohistochemical markers used to study T-cell infiltrates. CD4 is a marker of helper T cells and is expressed in most cases of peripheral T-cell lymphoma, mycosis fungoides (Fig. 17), Sézary syndrome, CD4⁺ mediumsized T-cell lymphoma, adult T-cell leukemia/lymphoma linked to infection by human T-cell lymphotropic virus 1 (HTLV-1), and blastic plasmacytoid dendritic cell neoplasm. The loss of expression of any of these T-cell markers (e.g., CD2, CD5, or CD7) generally indicates malignancy and can help in the diagnosis of peripheral T-cell lymphoma, although it should be noted that loss of CD7 expression may

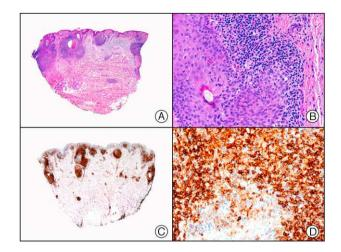

Figure 17 Folliculotropic mycosis fungoides. A, Low-power magnification showing an infiltrate with a perifollicular distribution. B, Details of lymphocytes dotted along the peripheral rows of the outer root sheath of the hair follicle. C, The same specimen studied immunohistochemically with CD4. Note the strong staining of the infiltrate. D, Detail of CD4-positive lymphocytes dotted through the follicular epithelium.

occur in inflammatory infiltrates in diseases such as psoriasis and lichenoid dermatitis.²⁰ In the case of mycosis fungoides, infiltrates are essentially composed of mature CD4⁺ T cells. The detection of a high CD4/CD8 ratio and a low (generally < 25%) CD8/CD3 ratio therefore aids diagnosis.

CD8 is a marker of cytotoxic T cells and certain NK cells. Within the category of primary cutaneous T-cell lymphomas, CD8 is expressed in neoplastic cells in panniculitis-like T-cell lymphoma (Fig. 18), epidermotropic CD8⁺ T-cell lymphoma, and certain types of γ - δ T-cell lymphoma.¹⁵

CD43 is an antibody that targets sialophorin and stains both normal and neoplastic T cells. It is expressed in almost

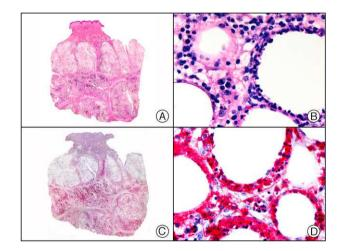

Figure 18 Subcutaneous panniculitic T-cell lymphoma. A, Low-power magnification showing more intense involvement of the subcutaneous tissue. B, Atypical lymphocytes with a hyperchromatic nucleus around the necrotic adipocytes. C, The same specimen studied immunohistochemically with CD8. D, Detail of CD8-positive neoplastic lymphocytes. Note the presence of cytophagocytosis.

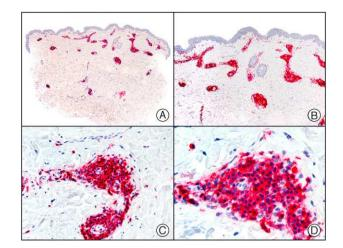

Figure 19 The same specimen as that shown in Figure 8 with cutaneous infiltration by chronic B-cell lymphocytic leukemia, with aberrant CD43 expression.

all cases of acute myeloid leukemia and in most T-cell lymphomas, and is aberrantly expressed in several cases of marginal zone B-cell lymphoma and chronic B-cell lymphocytic leukemia (Fig. 19). It is also useful in the identification of T cells when added to panels of pan B-cell markers.¹⁵

CD56 is a neural cell adhesion marker that is also expressed in NK cells. The antibody recognizes extranodal NK/T-cell lymphoma, nasal type (Fig. 20); plasmacytoid dendritic cell neoplasm; and a small subset of other aggressive T-cell lymphomas.

Granzyme, perforin, and TIA-1 (T cell-restricted intracellular antigen 1) are all cytotoxic T-cell markers.

The transmembrane protein CD25 is a marker of the α unit of the interleukin (IL) 2 receptor and is expressed in activated T cells and B cells, some thymocytes, myeloid precursor cells, and oligodendrocytes. It is expressed in

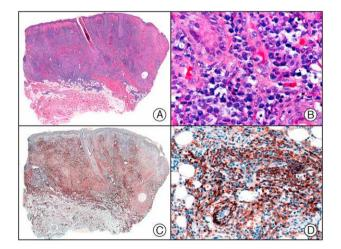

Figure 20 Natural killer T-cell lymphoma, nasal type. A, Lowpower magnification showing a diffuse infiltrate throughout the dermis. B, High-power magnification showing mediumsized pleomorphic lymphocytes. C, The same specimen studied immunohistochemically with CD56. D, Detail of CD56-positive neoplastic lymphocytes.

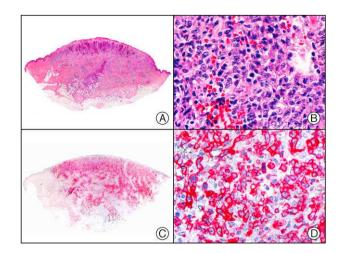

Figure 21 Type A lymphomatoid papulosis. A, Low-power magnification. B, Atypical and pleomorphic lymphocytes, some of which are undergoing mitosis. C, The same specimen studied immunohistochemically with CD30. D, Detail showing strong staining for CD30 in atypical lymphocytes.

the majority of B-cell tumors, certain types of ALL, neuroblastomas, and lymphocytic tumor infiltrates of different lineage. Its soluble form, known as sIL-2R, tends to be expressed at high levels in these tumors, and serum levels are occasionally used to monitor disease progression. CD25 is also expressed in HTLV1⁺ T-cell lymphoma and in a subset of mycosis fungoides.

CD30/Ki-1 is expressed in both T cells and activated B cells. It recognizes anaplastic large-cell lymphoma, lymphomatoid papulosis (Fig. 21), transformation of mycosis fungoides to large-cell lymphoma, and Hodgkin disease. However, it is also expressed in activated lymphoid cells in the infiltrate of certain reactive skin disorders, such as scabies, reactions to insect bites, and certain drug-induced rashes, as well as in the infiltrates of viral infections, such as those caused by HSV, ZHV, orf virus, and molluscum contagiosum.²¹⁻²⁴ Therefore, CD30 staining patterns in a cutaneous lymphoid infiltrate should be interpreted with caution. Staining of clusters of cells is characteristic of neoplastic disease, while that of isolated cells dotted through the infiltrate tends to be seen in reactive disease.²⁵⁻²⁷ Clinical manifestations are essential for differentiating between anaplastic large-cell lymphoma (whether primary cutaneous tumors or secondary tumors that have spread to the skin) and lymphomatoid papulosis, but CD30 is generally expressed in over 75% of neoplastic cells in both primary and secondary anaplastic large-cell lymphoma; the percentage of CD30-positive cells tends to be lower in lymphomatoid papulosis.¹⁵

CD21 and CD35 are markers of complement receptors, C3d and C3b, and are expressed in follicular dendritic cells and associated neoplasms.

Finally, β F1 (*TCR\beta chain*) is a specific and relatively sensitive marker of T-cell neoplasms with an α/β immunophenotype; clinically these tumors are much less aggressive than those that express γ/δ receptors.

CD123 is a marker of the IL-3 receptor α -chain. This cytokine promotes cell-cycle progression and differentiation

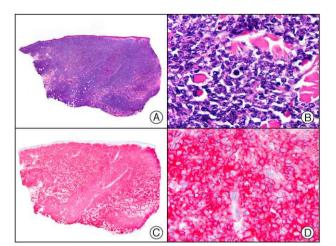

Figure 22 Blastic plasmacytoid dendritic cell neoplasm. A, Low-power magnification showing a diffuse infiltrate throughout the dermis. B, Characteristics of neoplastic cells, showing a monomorphous infiltrate consisting of medium-sized blastic cells. C, The same specimen studied immunohistochemically with CD123. D, Detail of CD123-positive neoplastic cells.

and inhibits hematopoietic cell apoptosis. It is expressed in precursor myeloid cells, macrophages, plasmacytoid dendritic cells, mastocytes, basophils, and megakaryocytes. It is also strongly expressed in numerous leukemic blasts and leukemia stem cells and would therefore appear to be an excellent therapeutic target.²⁸ Recent studies have shown high CD123 expression in the stem cells of patients with acute myeloid leukemia, and found a correlation with poorer prognosis.²⁹ CD123 is also highly expressed in the bone marrow of patients with myelodysplastic syndrome, and is useful in the diagnosis of B-cell disorders with circulating villous lymphocytes, as it is typically expressed in hairy cell leukemia.³⁰ Its most widespread application, however, is perhaps in the diagnosis of blastic plasmacytoid dendritic cell neoplasm³¹ (Fig. 22).

Myeloid Cells

The coexpression of myeloperoxidase, lysozyme, CD45, CD43, and CD74 supports a diagnosis of cutaneous infiltration by neoplastic cells of myeloid lineage. However, it should be noted that the negative expression of myeloid markers, such as lysozyme and myeloperoxidase, and the aberrant expression of T-cell markers, such as CD45RO, in certain cases of infiltration by leukemic cells can give rise to diagnostic errors. Furthermore, these markers are not exclusive to leukemic skin infiltrates, and are also seen in reactive disorders, such as histiocytoid Sweet syndrome³² (Fig. 23), in which the dermal infiltrate is composed of immature myeloid cells (granulocyte precursors), which have a very similar immunophenotype to that seen in true myeloid leukemia skin infiltrates.

Anti-CD68 antibody recognizes a 110-kDa protein in the cell cytoplasm, and more specifically in lysosomes. It yields positive results in different types of cells, including myeloid, monocytic, and histiocytic cells, and their respective tumors.³³ It stains monocytic macrophages, myeloid precur-

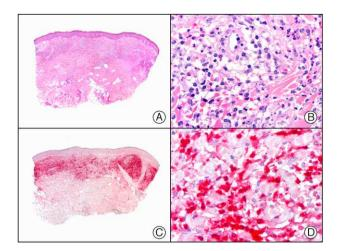

Figure 23 Histiocytoid Sweet syndrome. A, Low-power magnification showing a bandlike infiltrate in the superficial dermis. B, Detail of mononuclear cells in the infiltrate. C, The same specimen studied immunohistochemically with myeloperoxidase. D, Detail of myeloperoxidase staining in many of the mononuclear cells of the infiltrate.

sor cells in the bone marrow, histiocytes in normal lymphoid tissue, and Kupffer cells, although it is also expressed in mast and microglial cells.³⁴ CD68 is positive in histiocytic tumors, such as juvenile xanthogranuloma (Fig. 24), as well as in Langerhans cell histiocytosis and certain subtypes of myeloid leukemia (depending on the antibody used). It is, however, also expressed in several epithelial tumors and in the epithelioid cells of certain melanomas. It is positive in over 70% of melanomas and other skin tumors, such as angiosarcoma, atypical fibroxanthoma, squamous cell carcinoma, and leiomyosarcoma. Of the 2 commercial clones available for this antibody, PGM-1 (phosphoglucomutase 1) and Kp-1, PGM-1 has greater specificity for the recognition of histiocytic cells.

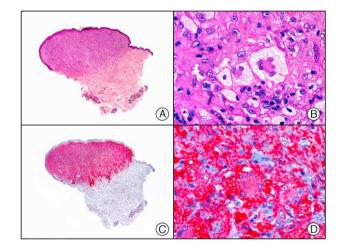

Figure 24 Juvenile xanthogranuloma. A, Low-power magnification. B, Detail showing Touton giant cells. C, The same specimen studied immunohistochemically with CD68. D, Detail of CD68-positive neoplastic cells.

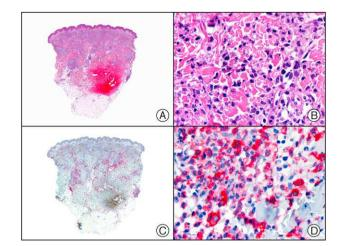

Figure 25 CANDLE (Chronic Atypical Neutrophilic Dermatosis with Lipodystrophy and Elevated temperature) syndrome. A, Low-power magnification. B, Numerous histiocyte-like cells in the infiltrate. C, The same specimen studied with CD163. D, Detail of CD163-positive cells in the infiltrate.

Compared with CD68, CD163 has high specificity for the identification of cells in the monocyte-macrophage system (Fig. 25). However, it is not a good marker of myeloid sarcoma or of acute myeloid leukemia of monocytic lineage.³⁴

CD34, as already mentioned, is a transmembrane glycoprotein expressed mainly in endothelial cells, dendritic fibroblasts, and hematopoietic stem cells. It is generally expressed in only 1.5% of bone marrow cells and in less than 0.5% of peripheral blood cells. Erythroid, myeloid, and megakaryocytic cells are CD34-positive, as are immature TdT-positive lymphoid cells. CD34 is thus a good marker of acute leukemia and precursor cells harvested for bone marrow transplantation. In the category of hematopoietic neoplasms, it is expressed in acute B-cell and T-cell lymphoblastic leukemia and acute myeloblastic leukemia.³⁵⁻³⁷ In myelodysplastic syndrome, it is a predictor of transformation, and therefore of poor prognosis. Recent studies have also confirmed its value as a marker of poor prognosis in acute myeloid leukemia.³⁸

CD15 (Leu M1) reacts with antigens in mature neutrophils, monocytes, and a subset of T cells. It is a known marker of Reed-Sternberg cells in classic Hodgkin lymphoma, but is not expressed in nodular lymphocytepredominant Hodgkin lymphoma. It is negative in most non-Hodgkin lymphomas, with the exception of some anaplastic large-cell lymphomas, above all those affecting the skin, and some peripheral T-cell lymphomas. It is expressed in 60% of adenocarcinomas. CD15 is of great value in the diagnosis of leukemia, as it recognizes practically all myeloid neoplasms, although staining patterns vary according to the antibody used. CD15 loss has been described in recurrences of certain acute myeloid leukemias, and has therefore been linked to poor prognosis. It is positive in almost all cases of chronic myeloid leukemia during the chronic phase and in approximately 50% of ALLs. Its levels are higher in common ALL antigen (CALLA)-negative cases, which are generally associated with poorer prognosis than CALLA-positive cases. Like CD34, the antibody stains neoplastic cells of granulocytic lineage.³⁹

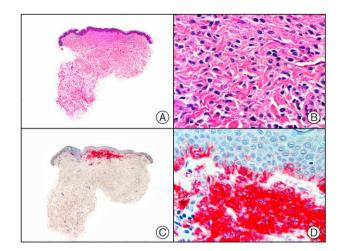

Figure 26 Urticaria pigmentosa. A, Low-power magnification. B, Cytologic features of mast cells infiltrating the dermis. C, The same specimen studied with CD117. D, Detail of high CD117 expression in the dermal mast cells. Note also the staining of the dendritic melanocytes at the dermal-epidermal junction.

Mast Cells

CD117 (c-Kit) and tryptase are the most useful immunohistochemical markers of mast cells. The proto-oncogene *c-kit* encodes a 145-kDa transmembrane receptor with tyrosine kinase activity that participates in hematopoiesis, gametogenesis, and melanogenesis. It is closely related to malignant transformation and the pathogenesis of several tumors. CD117 and tryptase are positive in the majority (>95%) of neoplastic cells in all types of mast cell disease⁴⁰ (Fig. 26).

Langerhans Cells

CD1a, a surface antigen expressed by Langerhans cells, is useful in the diagnosis of Langerhans cell histiocytosis. It should be noted, however, that Langerhans cells can be present in very large numbers in reactive disorders.¹⁵

CD207 (langerin) is a highly specific marker of Langerhans cells (even more so than CD1a), as it stains Birbeck granules and is positive in Langerhans cell histiocytosis (Fig. 27) and in a subset of histiocytic sarcomas.⁴¹

Immunohistochemical Markers With Prognostic Value

p53 antibody recognizes the N-terminal epitope of protein p53, which is encoded by the suppressor gene p53 on chromosome 17. Its immunohistochemical detection is associated with mutations and it is used as a predictive marker in different types of cancer.

The retinoblastoma *RB1* gene encodes the synthesis of the nuclear phosphoprotein, pRb, which plays a critical role in cell cycle control by interacting with the transcription factor E2F. Loss of pRb expression has been reported to have prognostic value in certain neoplasms.

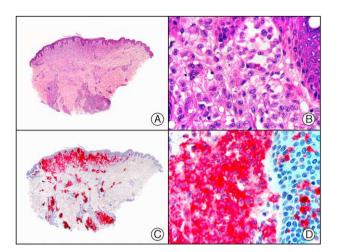

Figure 27 Langerhans cell histiocytosis. A, Low-power magnification. B, Detail of cytologic characteristics of Langerhans cells in the infiltrate. C, The same specimen studied immunohistochemically with CD207 (langerin). D, Detail of CD207-positive cells in the infiltrate. Note also the expression of CD207 in isolated intraepidermal cells.

p16 (INK4a) is a protein encoded by the suppressor gene *CDKN2*, which participates in the regulation of the G1 phase of the cell cycle. *CDKN2* mutations increase the risk of developing a variety of tumors, in particular melanoma, as they cause loss of tumor-suppressor function. The expression of p16 is strictly regulated in normal cells, in which the levels are very low and not detected by immunohistochemistry. The protein is, however, expressed in benign melanocytic lesions, such as Spitz nevus. Loss of expression (Fig. 28), together with high levels of a proliferation marker (e.g., Ki-67) and p53 overexpression is associated with progression in melanoma.

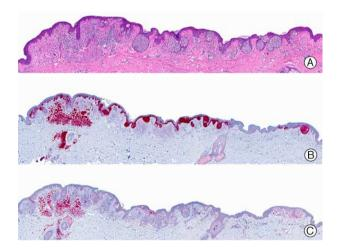

Figure 28 Melanoma with large melanocytic nests at the dermal-epidermal junction. A, Low-power magnification. B, The same specimen studied immunohistochemically with S-100 protein. C, The same specimen studied immunohistochemically with p16. Note the loss of p16 expression in many of the nests at the dermal-epidermal junction.

Immunohistochemical Markers Used in Certain Cutaneous Tumors

Melanocytic Tumors

As already mentioned, S-100 protein is one of the most sensitive markers of melanocytic tumors. Other markers, however, such as Melan-A, HMB-45 (human melanoma black-45), MiTF-1 (microphthalmia transcription factor-1), SOX-10 (Sry-related HMG-BOX gene-10), and tyrosine, are necessary, as S-100 protein is not exclusive to these tumors. The study of proliferation markers, such as Ki-67 and pHH3 (phosphohistone 3), is also very useful for distinguishing between benign and malignant tumors. Several of these markers have already been discussed, and Table 2 summarizes the main applications of the different immunohistochemical markers used in the study of melanocytic tumors.

Tyrosine is an enzyme involved in the final step of melanin biosynthesis. Thanks to its specificity and high sensitivity, it is an adequate marker of cells of melanocytic origin, together with S-100 protein, HMB-45, and Melan-A. Its diagnostic sensitivity in melanoma, however, is lower in more advanced tumors and in metastases.¹

CD99 was recently proposed as a useful marker for distinguishing between Spitz nevus and melanoma,¹ but further studies are required. Perhaps more interesting in this respect are the findings recently reported by Garrido-Ruiz et al.,⁴² who studied a panel of markers of cell cycle, apoptosis, DNA-repair proteins, and membrane receptors in 28 Spitz nevi and 62 primary vertical growth phase melanomas. The results showed overexpression of cyclin D2 and p21 in Spitz nevus compared with melanoma, higher expression of the proliferation markers Ki-67 and topoisomerase II α in deep areas of melanomas compared with Spitz nevi, and higher expression of nuclear survivin in melanomas. These 5 markers would, therefore, appear to be more useful than C99 for distinguishing between melanoma and Spitz nevus.

COX-2 (cyclooxygenase 2) is an inducible enzyme involved in the production of prostaglandins in several inflammatory processes. It is believed to play an important role in the pathogenesis of tumors in different organs, including the colon, the rectum, the stomach, the breast, the bladder, and the lungs. It is also overexpressed in malignant skin tumors, such as squamous cell carcinoma, basal cell carcinoma, Bowen disease, actinic keratosis, and malignant melanoma. Recent studies have shown much higher COX-2 expression in melanoma compared with melanocytic nevi, indicating that COX-2, used in combination with other markers, would be of great help in the complex task of distinguishing between benign and malignant melanocytic tumors.⁴³

As already discussed in the section on B-cell markers, MUM-1 is a 50-kDa nuclear marker, encoded by *MUM1*, that was originally identified in multiple myeloma.¹ It has since, however, also been detected in melanoma and its metastases, but not in other malignant tumors. It is also strongly expressed in benign melanocytic nevi, including Spitz nevus, but not in desmoplastic melanoma. It therefore has high sensitivity for certain melanocytic tumors.⁴⁴

Marker	Pattern	Application
S-100	Nuclear/cytoplasmic	Greatest sensitivity for melanoma and spindle cell melanoma/desmoplastic melanoma
HMB-45	Cytoplasmic	More specific than S-100 for melanoma; useful for distinguishing between melanoma and melanocytic nevus
Melan-A	Cytoplasmic	Similar sensitivity and specificity to HMB-45, more diffuse, intense staining
Tyrosinase	Cytoplasmic	High sensitivity and specificity for melanoma, but reduced sensitivity at more advanced stages and in metastases
Ki-67	Nuclear	Stains < 5% of cells in melanocytic nevi and 13%-30% of cells in melanoma; it also stains a considerable percentage of cells in Spitz nevus
SOX-10	Nuclear	More sensitive than S-100, as it stains S-100-negative melanoma; useful for distinguishing between desmoplastic melanoma and proliferation of melanocytes in surgical scars
MiTF-1	Nuclear	High sensitivity but lower specificity; very useful for identifying the nuclei of melanocytes in highly pigmented melanocytic tumors after bleaching

 Table 2
 Immunohistochemical Markers Used in Melanocytic Tumors.

Source: Adapted from Prieto et al.45

Abbreviations: HMB-45, human melanoma black 45; MiTF-1, microphthalmia transcription factor 1; S-100, S-100 protein; SOX-10, Sryrelated HMG-BOX gene 10.

Ki-67 (Mib-1) is the most widely used proliferation marker. It can be used in practically all tumors and is very useful for discerning between benign and malignant melanocytic lesions. It is generally expressed in the nucleus of less than 5% of neoplastic cells in benign melanocytic lesions, but higher levels tend to be seen in cells at the dermal-epidermal junction. Special caution should be taken not to interpret staining of the nuclei of basal epidermal keratinocytes as positive, as these cells generally have high proliferative activity.⁴⁵ Over 50% of neoplastic cells in malignant melanocytic tumors are generally Ki-67-positive, and it is not uncommon to observe nuclear staining in many cells in the deep areas of the lesion (Fig. 29). pHH3 is probably the most specific marker of mitosis. Histone H3 is a nuclear protein, whose phosphorylation reaches maximum levels during mitosis and minimum levels during interphase. Phosphorylation does not occur during apoptosis. pHH3 is therefore a highly sensitive marker of mitosis (Fig. 30), although it is not specific to any one cell type. To avoid confusion, it is sometimes necessary to use a second, cell-specific, marker. The findings of recent studies lend support to the value of pHH3 in the study of melanocytic tumors.¹

Elastin was recently proposed as a marker for differentiating between melanocytic nevus and melanoma, as it is expressed in the dermal nests of the former but not of the latter.⁴⁶

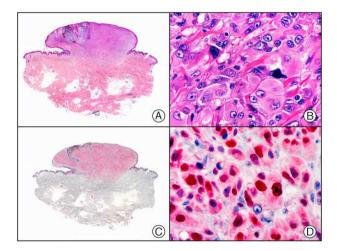

Figure 29 Nodular epithelioid cell melanoma. A, Low-power magnification. B, Detail of cytologic characteristics of neoplastic cells showing pleomorphic nuclei and an ample eosinophilic cytoplasm. C, The same specimen studied immunohistochemically with Ki-67. D, Detail showing Ki-67 staining in the nuclei of many neoplastic cells.

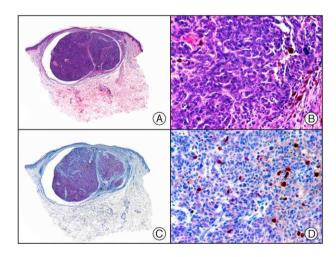

Figure 30 Melanocytic matricoma. A, Low-power magnification. B, Detail of matrical cells, some of which are undergoing mitosis. C, The same specimen studied immunohistochemically with pHH3 (phosphohistone 3). D, Numerous images of pHH3positive mitotic figures.

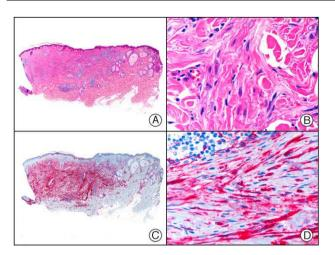

Figure 31 Desmoplastic melanoma. A, Low-power magnification showing a diffuse infiltrate throughout the dermis dotted with lymphoid nodules. B, Detail of spindle-cell morphology of neoplastic cells. C, The same specimen studied immunohistochemically with p75. D, Detail of p75-positive neoplastic cells.

It is sometimes necessary to distinguish histologically between pigmented lesions in melanoma surgical scars, the presence of residual melanoma after excision, and desmoplastic melanoma. S-100 protein is expressed in the melanocytes of all lesions. However, the detection of tumor cells expressing HMB-45, MiTF, or Melan-A should point to a diagnosis of residual melanoma. The problem is that these 3 markers are generally negative in desmoplastic melanoma. The value of S-100 protein and SOX-10 in desmoplastic melanoma has already been discussed. p75/NGFR (nerve growth factor receptor) is also expressed in most desmoplastic and neurotropic melanomas (Fig. 31), but at higher levels than S-100 protein.^{15,45}

Approximately 50% of melanoma metastases that are negative for S-100 protein are positive for MiTF1 and/or SOX-10, meaning that the combined use of these markers may be useful in certain cases. The use of KBA-62 was also recommended in a recent study, as it appears to be expressed in the majority of desmoplastic and spindle cell melanomas and in up to 91% of melanoma metastases.⁴⁷

As mentioned in the first part of this review, it is sometimes very difficult to distinguish between pigmented actinic keratosis and malignant melanoma in situ in skin with actinic damage. Melan-A stains both dendritic melanocytes and some pigmented basal keratinocytes, and results should therefore be interpreted with caution in such cases. In melanoma, one generally observes the staining of melanocytes arranged in confluent nests or forming a continuous border along the dermal-epidermal junction. In skin with chronic actinic damage or in pigmented actinic keratosis, by contrast, one generally observes isolated atypical melanocytes dotted along the basal layer and in the upper layers of the epidermis. Nevertheless, it is better not to use Melan-A in this setting. S-100 protein, HMB-45, and SOX-10 are more useful and easier to interpret, as they stain dendritic melanocytes in true melanoma in situ but not atypical pigmented keratinocytes in pigmented actinic keratosis.^{45,48}

Spindle Cell Tumors

In undifferentiated skin tumors, which are often located on the face of elderly patients with considerable chronic actinic damage, it is very difficult to distinguish histologically between different forms of cutaneous spindle cell tumors using conventional histologic techniques. In most cases, a definitive diagnosis can be established only by immunohistochemistry (Table 3).

Spindle cell (sarcomatoid) squamous cell carcinoma is a poorly differentiated squamous cell carcinoma that usually expresses CK903, CK34 β E12, CK5/6, and MNF-116. However, it also expresses vimentin, which when detected in conjunction with spindle cell morphology, can lead to a misdiagnosis of superficial sarcoma. p63 has proven to be a useful marker for discerning between spindle cell squamous cell carcinoma, fibroxanthoma, and cutaneous leiomyosarcoma, as it is positive in the majority of spindle cell squamous cell carcinomas, but in just 20% of fibroxanthomas and 50% of leiomyosarcomas.¹⁵

Fibroxanthoma is usually diagnosed by exclusion, following the ruling out of poorly differentiated squamous cell carcinoma (negative CK expression), spindle cell melanoma (negative S-100 protein and SOX-10 expression), and cutaneous leiomyosarcoma (negative actin and desmin expression). Most fibroxanthomas express histiocytic markers, such as CD68. CD99 has also proven useful, as there are reports of CD99 positivity in up to 73% of fibroxanthomas but in only 10% of desmoplastic melanomas; it is not found in spindle cell squamous cell carcinoma.⁴⁹ CD10 yields strong diffuse staining in most neoplastic cells in fibroxanthoma (Fig. 15). However, results should be interpreted with caution when studying cutaneous spindle cell tumors, as CD10 has also been observed in melanoma, dermatofibrosarcoma protuberans, and spindle cell carcinoma.¹⁸ Smooth muscle actin is positive in 45% of fibroxanthomas, while desmin is almost always negative.¹⁵

CD34 and factor XIIIa are the most useful markers for distinguishing between dermatofibroma and dermatofibrosarcoma protuberans. Factor XIIIa is expressed in the majority of dermatofibromas, but is negative in dermatofibrosarcoma protuberans. CD34, by contrast, is expressed in the majority of proliferating cells in dermatofibrosarcoma protuberans and negative in those in dermatofibroma. However, it should not be forgotten that the discriminatory power of these 2 antibodies is not absolute, as focal CD34 staining has been observed in the periphery of some dermatofibromas, particularly in deep, densely cellular lesions. There have also been reports of dermatofibrosarcoma protuberans not expressing CD34.¹⁵

Superficial acral fibromyxoma is composed of spindle cells that may be focally arranged in a storiform pattern, suggesting a possible diagnosis of dermatofibrosarcoma protuberans. CD34 is expressed in the neoplastic cells of both tumors, but ApoD (apolipoprotein D) is found only in dermatofibrosarcoma protuberans. EMA (epithelial membrane antigen) and CD99 tend to be positive in superficial acral

Marker	Melanoma	Atypical Fibroxanthoma	Sarcomatoid Squamous Cell Carcinoma	Leiomyosarcoma
S-100	+	_	_	-
CK903	_	_	+	-
p63	_	±	+	±
CD10	±	+	±	Unknown
Desmin	-	-	-	+

 Table 3
 Immunohistochemical Differential Diagnosis for Cutaneous Spindle Cell Tumors.

Source: Adapted from Hoang et al.¹⁵

Abbreviations: CK, cytokine; S-100, S-100 protein.

fibromyxoma and negative in dermatofibrosarcoma protuberans.

Cellular digital fibroma is another benign tumor formed by monomorphous spindle cells arranged in a storiform pattern, immersed in a stroma with abundant collagen; it is positive for CD34. The histologic findings may therefore suggest a diagnosis of dermatofibrosarcoma protuberans. However, with an adequate biopsy specimen that includes tumor margins, it is easy to distinguish between the 2 entities, as cellular digital fibroma is a superficial, welldelimited lesion that is confined to the reticular dermis. Dermatofibrosarcoma protuberans, by contrast, can extend to the subcutaneous tissue. Immunohistochemically, spindle cells in cellular digital fibroma, apart from being strongly positive for CD34, are also positive, to varying degrees, for factor X111a and generally negative for EMA and CD99.⁵⁰

Sebaceous Tumors

As already mentioned, EMA stains the sebaceous gland in normal skin; it labels both the excretory duct and sebocytes (with staining of cytoplasmic microvacuoles) in sebaceous lobules. The same occurs in tumors with sebaceous differentiation. It should be noted, however, that EMA is also positive in squamous cell carcinoma and other adnexal tumors, meaning that other markers may on occasions be necessary to confirm sebaceous differentiation.

Adipophilin is a monoclonal antibody that is very useful in the identification of intracytoplasmic lipids, such as those found in sebocytes. It is particularly useful in the identification of poorly differentiated sebaceous carcinomas, and in difficult cases of periocular sebaceous carcinoma with small biopsy specimens. It is essential to carefully observe the staining pattern produced by adipophilin. It specifically stains neoplastic sebaceous cells in the membrane delimiting multiple, small intracytoplasmic lipid vacuoles (Fig. 32), but weak focal staining and granular morphology may also be observed in other normal cells and in certain nonsebaceous clear-cell tumors. Adipophilin is also expressed in foamy histiocytes in xanthomatous lesions and in epithelial cells of cutaneous metastases from renal carcinoma, which are characterized by intracytoplasmic glycogen and multiple lipid vacuoles. Adipocytes and their respective tumors, however, are adipophilin-negative, as this antibody does not stain the membrane of the only large lipid vacuole occupying the entire cytoplasm of adipocytes. $^{\rm 51}$

Sebaceous adenoma, sebaceous epithelioma, and sebaceous carcinoma are all uncommon tumors, but it is important to diagnose them correctly as they are cutaneous manifestations of Muir-Torre syndrome. Muir-Torre syndrome is caused by a germline mutation in 1 or more of the DNA mismatch repair (*MMR*) genes *MSH2*, *MLH1*, *MSH6*, and *PMS2*. Screening for these genes can be performed immunohistochemically in formalin-fixed or even paraffin-embedded sections. It has been estimated that the combined study of MMR proteins has a positive predictive value of 55% for the diagnosis of Muir-Torre syndrome in sebaceous tumors that exhibit loss of MSH2 (Fig. 33) and MSH6, and of 100% in tumors that exhibit loss of MLH1 and MSH6, or of all 3 markers.⁵²⁻⁵⁴

Epidermal and Adnexal Neoplasms

Most reports of cutaneous eccrine and apocrine adnexal tumors in the literature use the term *eccrine* to describe all types of adnexal tumors. Eccrine poroma, eccrine spiradenoma, and eccrine syringoid carcinoma are good examples of this. Nonetheless, to date, nobody has established clear and precise histopathologic criteria to describe what

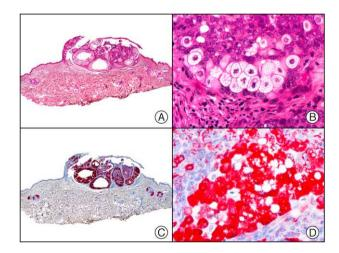

Figure 32 Sebaceoma. A, Low-power magnification. B, Sebocytes at different stages of maturation. C, The same specimen studied immunohistochemically with adipophilin. D, Detail showing adipophilin-positive lipid vacuoles in the sebocytes.

Marker	Pattern	Application
CEA	Cytoplasmic	Marker of glandular differentiation; can help distinguish extramammary Paget disease
GCDFP-15	Cytoplasmic	Marker of apocrine differentiation, although also stains eccrine glands
EMA	Cytoplasmic	Stains malignant eccrine tumors and occasionally apocrine tumors, as well as most sebaceous glands
CK7	Cytoplasmic	Sensitive and specific for Paget and extramammary Paget disease
AE1/AE3	Cytoplasmic	Pancytokeratin marker used in glandular tumors
Calretinin	Cytoplasmic	Marker of innermost layer of outer root sheath, sebaceous duct, and eccrine secretory portion; it is expressed in proliferations with trichilemmal, sebaceous ductal, and secretory eccrine differentiation
CD34	Cytoplasmic	Differentiation towards outer root sheath of the hair follicle (trichilemmal differentiation); also stains periadnexal dermal fibrocytes
Adipophilin	Cytoplasmic, vacuolar	Marker of sebaceous differentiation
BerEP4	Cytoplasmic	Positive in basal cell epithelioma and negative in basal cell carcinoma and trichoblastoma; also stains sebaceous tumors
Bcl-2	Cytoplasmic	Stains the basal layer of the epidermis; can be helpful in distinguishing basal cell epithelioma from trichoepithelioma

Table 4 Most Common Immunohistochemical Markers Used to Investigate Adnexal Tumor Differentiation.

Source: Adapted from Wasserman et al.¹

Abbreviations: Bcl, B-cell lymphoma; CEA, carcinoembryonic antigen; CK, cytokeratin; EMA, epithelial membrane antigen; GCDFP-15, gross cystic disease fluid protein 15.

constitutes an eccrine tumor. In theory, a tumor is said to display eccrine differentiation when it reproduces, with more or less success depending on its degree of differentiation, a structure of the normal eccrine gland. However, perhaps

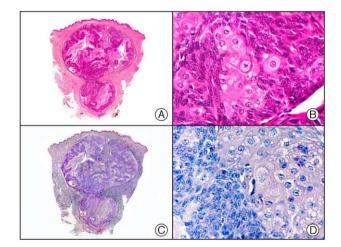

Figure 33 Cystic sebaceous carcinoma in a patient with Muir-Torre syndrome. A, Low-power magnification. B, Detail of a group of sebocytes at different stages of maturation. C, The same specimen studied immunohistochemically with MSH2. Note how the nuclei of the epidermal keratinocytes express MSH2 as a positive control. D, High-power magnification showing how the nuclei of neoplastic cells in this sebaceous carcinoma do not express MSH2.

with the exception of eccrine mixed tumor, there have been no reports of tumors reproducing the secretory portion of eccrine glands, i.e. of tumors comprised of glandular structures lined with a single row of columnar epithelial cells with alternating clear and dark cells and a discontinuous peripheral row of myoepithelial cells. However, the greatest problem is posed by ductal tumors, which constitute, by far, the largest proportion of tumors with eccrine or apocrine differentiation. It is currently impossible to know whether a particular ductal tumor is eccrine or apocrine, simply because the eccrine and apocrine ducts are, to date, histologically, immunohistochemically, and ultrastructurally indistinguishable. It is only in the case of normal eccrine and apocrine glands that it can be stated for certain whether a particular duct is eccrine (when it opens directly into the epidermis) or apocrine (when it opens into the infundibulum of a hair follicle). However, in the majority of ductal tumors, regardless of whether they are benign or malignant, all that can be said for certain is that they are ductal tumors. Any additional designation, such as eccrine or apocrine, is pure conjecture. Immunohistochemistry emerged as a possible solution to this problem and several markers have been proposed for distinguishing between eccrine and ductal differentiation. However, in practice, none of these markers have provided a reliable, reproducible way of differentiating between eccrine and apocrine ducts in normal eccrine and apocrine glands, meaning that their usefulness in differentiating between apocrine and eccrine ductal tumors is still questionable. Table 4 shows the main immunohistochemical markers used to study differentiation in cutaneous adnexal tumors.

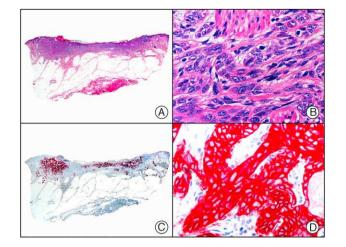

Figure 34 Morpheaform basal cell carcinoma. A, Low-power magnification. B, Detail of spindle-cell morphology of neoplastic cells. C, The same specimen studied immunohistochemically with BerEp4. D, Detail of BerEp4-positive neoplastic cells.

A number of differential diagnoses deserve special mention. At times, the detection of cords of basaloid epithelial cells immersed in a desmoplastic stroma can suggest a diagnosis of morpheaform basal cell carcinoma, desmoplastic trichoepithelioma, undifferentiated trabecular squamous cell carcinoma, microcystic adnexal carcinoma, or syringoid carcinoma. Most basal cell carcinomas are positive for CD10, but morpheaform basal cell carcinoma exhibits only weak staining for CD10 in tumor stromal cells. Stromal fibrocytes in desmoplastic trichoepithelioma also express CD10.⁵⁵ In such cases, immunostaining with BerEp4 can be useful, as this marker stains the neoplastic epithelium of almost all histopathologic variants of basal cell carcinoma (Fig. 34), but not that of trichoblastoma or squamous cell carcinoma.⁵⁶⁻⁵⁹ CEA (carcinoembryonic antigen) and EMA can be used to identify small ductal formations in microcystic adnexal carcinoma and syringoid carcinoma.

The histopathologic distinction between primary adnexal carcinoma and cutaneous metastasis from a visceral adenocarcinoma is also a common problem. CK5/6, p63, and podoplanin have been proposed as markers for such cases, as they are preferentially expressed in primary carcinomas but tend to be negative in metastases arising from visceral adenocarcinomas.⁶⁰ Nonetheless, the discriminatory capacity of these markers is not absolute, as recent studies have shown p63 to be expressed with relative frequency in cutaneous metastases from adenocarcinoma, which also exhibit focal podoplanin positivity in up to 5% of cases.^{61,62} GCDFP-15 (gross cystic disease fluid protein 15) has a sensitivity and specificity of 99% for metastases from breast adenocarcinoma, but is also positive in cutaneous eccrine and apocrine carcinomas.⁶³

Immunohistochemical Study of Skin Metastases

Table 5 shows the immunohistochemical features of most cutaneous metastases from malignant tumors.⁶⁴

In this section, we will briefly discuss the most useful markers used in this field in dermatopathology. TTF-1 (thyroid transcription factor 1) is expressed in approximately two-thirds of lung cancers and their metastases. The combined use of estrogen receptors and GCDFP-15 is very useful in the diagnosis of breast cancer. CDX-2 is an intranuclear marker expressed in the majority of colorectal carcinomas, but it is also found in a small number of other adenocarcinomas, such as gastric carcinoma, pancreaticobiliary carcinoma, and mucinous carcinoma of the ovary. Prostate-specific antigen (PSA) is used to confirm the prostatic origin of cutaneous metastases, although it is also positive in other tumors, such as metastatic melanoma. CK7 and CK20 are used as diagnostic markers in primary extramammary Paget disease and secondary extramammary Paget disease (epidermotropic spread to the anal or genital skin). PAX-8 is a transcription factor involved in the embryonic development of Müllerian structures; it is strongly expressed in cutaneous metastases from nonmucinous carcinoma of the ovary, endometrial carcinoma, and renal carcinoma. However, it is negative in metastases from cancer of the breast, lung, biliary tract, colon, and prostate, as well as in primary cutaneous adnexal adenocarcinomas and their skin metastases.⁶⁵ Arginase 1 is a characteristic liver tissue enzyme that catalyzes the hydrolysis of arginine to ornithine and urea. It is expressed in normal liver tissue and in benign and malignant hepatocytic tumors, but is negative in many other tumors, including renal cell carcinoma, neuroendocrine tumors, melanoma, gastric carcinoma, and adrenocortical carcinomas.⁶⁶ HER-2 (neu), also known as ERBB2, is an oncogene located on chromosome 17 that is expressed in approximately 25% to 30% of breast cancers, as well as in other adenocarcinomas and transitional cell carcinomas. Its expression in breast cancer is associated with disease progression and unfavorable outcome. Patients with HER-2 amplification in breast cancer are very likely to be resistant to treatment with tamoxifen (hormone therapy). They do, however, respond better to chemotherapy combined with trastuzumab, a humanized monoclonal antibody that targets the extracellular domain of the HER-2 receptor. In dermatopathology, this marker is useful in the differential diagnosis of skin metastases and in distinguishing Paget disease from pagetoid melanoma in situ.67

Claudins are integral membrane proteins involved in the formation of tight cell junctions; they are a variable component, with specific claudins associated with specific tissues. Claudin-1 is positive in epithelial and perineural cells and negative in many of the tumors included in the differential diagnosis of perineurioma (e.g., dermatofibrosarcoma protuberans, low-grade fibromyxoid sarcoma, and fibromatosis).⁶⁸ Claudin-3 is positive in epithelial cells in the lung and liver and claudin-5 is positive in endothelial cells. Claudin 18, in turn, is expressed in neoplastic cells of pancreatic adenocarcinoma but not in normal pancreatic epithelium.⁶⁹

E-cadherin is a 120-kDa transmembrane glycoprotein involved in epithelial cell adhesion. Its loss of expression is associated with disease progression in several carcinomas.^{70,71} In melanoma, it is more strongly expressed in primary lesions than in metastases.⁷² In breast cancer, detection of complete E-cadherin loss, which occurs in both

Origin	Histopathology	Immunohistochemical Markers	
		Positive	Negative
Breast	Ductal carcinoma	CK7, estrogen receptors, progesterone receptors, GCDFP-15, CEA, c- <i>erb-B</i> 2, mammaglobin, E-cadherin	CK20, CK5/6
	Lobular carcinoma	CK7, estrogen receptors, progesterone receptors, GCDFP-15, CEA, EMA, mammaglobin	S-100, E-cadherin, podoplanin, p63
	Inflammatory carcinoma	CD31, podoplanin	
	Telangiectatic carcinoma	CD31	Podoplanin
	Paget disease	MUC-1, CK7	MUC2, MUC5AC, CK20
Lung	Squamous cell carcinoma	CK5/6	CK7, CK20, TTF-1, CEA
-	Adenocarcinoma	CK7, TTF-1, Ber-EP4, CEA, surfactant apoprotein A	CK5/6, CK20
	Small-cell carcinoma	TTF-1, CAM 5.2, CK8/18, BerEP4, NSE	CK7, CK20, CD99
	Mesothelioma	CK5/6, calretinin, vimentin	CEA, TTF-1, S-100, CD31
Colorectal	Adenocarcinoma	CK20, CEA, CDX2	CK7
Small intestine	Squamous cell carcinoma	CK20, EMA, AE1/AE3	CK7
	Adenocarcinoma	CEA, EMA	
Stomach	Adenocarcinoma	CK20, CEA, EMA, CDX2, HIK1083	СК7+/-
Esophagus	Squamous cell	CK5/6, BerEP4	CK7, CK20
	carcinoma/adenocarcinoma		
Liver	Hepatocellular carcinoma	α -fetoprotein, polyclonal CEA, Her Par-1, arginase-1	CKs, EMA
Monoclonal, CEA			,
Biliary system	Adenocarcinoma	CK7, CK20	CDX2
Pancreas	Adenocarcinoma	CA19.9, CK7, CK8, CK18, CK19	СК20
Kidney	Renal carcinoma	AE1/AE3, MNF-116, CD31, RCC-Ma (> 2/3), vimentin	Inhibin, Melan-A, TTF-1, CK7, CK20
		CD10, EMA, S-100, adipophilin, PAX-8	··· , ···· , , , · , · , · · ·
Bladder and urethra	Transitional epithelial	CK7, CK19, CK20, CK14 (50%), thrombomodulin,	
	carcinoma	uroplakin III, CD10	
Prostate	Adenocarcinoma	PSA, acid phosphatase, AMACR (P504S), ERG	CK7, CK20, thrombomodulin
Testicle	Choriocarcinoma	β-HCG	- , ,
Ovary	Carcinoma	CA-125, CK7, PAX-8	CK20 (except for some mucinous
			carcinomas)
Cervix and vagina	Carcinoma	CK7, EMA+/-	CK20, CEA
Endometrium	Carcinoma	CK7, PAX-8	CK20, p63, podoplanin
Thyroids	Papillary	Thyroglobulin, TTF-1, PAX-8 (50%)	
	Follicular	Thyroglobulin, TTF-1, PAX-8 (50%)	
	Anaplastic	Thyroglobulin	
	Medullary	Calcitonin	Thyroglobulin, PAX-8
Carcinoid tumor	Enterochromaffin carcinoma	NSE, chromogranin, synaptophysin, CDX2 (intestinal	CK5/6, CK7, CK20, p63
		origin), TTF-1 (pulmonary origin)	

Table 5 Immunohistochemical Markers Used in Investigating the Origin of Cutaneous Metastases from Internal Malignant Tumors.

Table 5 (Continued)

Origin	Histopathology	Immunohistochemical Markers	
		Positive	Negative
Neuroblastoma		NSE, chromogranin, synaptophysin, peripherin, α -internexin, MAB-1B	CD99, desmin, myogenin
Soft-tissue sarcomas	Leiomyosarcoma	SMA, desmin	
	Rhabdomyosarcoma	Desmin, SMA, Myo-D1, vimentin, myogenin, CLA (CD45)	
	Angiosarcoma	CD31, ERG, podoplanin, c-Myc amplification	
		In epithelioid variants: CKs and EMA	
	Chondrosarcoma	CD99, vimentin, S-100 (focal), podoplanin, YKL-40, SMA,	AE1/AE3, SMA, CD117
		desmin, CAM 5.2	
	Ewing sarcoma	Vimentin, NSE, CD99, Leu7/CD57, FLI-1	Podoplanin
	Osteosarcoma	Ezrin, SMA, C- <i>erb</i> B-2 (50%)	
Salivary glands	Cystic adenoid carcinoma	CKs, CEA, S-100, CD117/c-Kit, SMA, vimentin (in myoepithelial component)	
	Mucoepidermoid carcinoma	CK5/6, EMA, CEA	
Larynx and trachea	Carcinoma	AE1/AE3, p53	
Nasopharynx	Carcinoma	EBV RNA	
Glioblastoma		GFAP, EGFR (\pm), vimentin, YKL-40	Neurofilaments, HMB-45, Melan-A, CKs
Medulloblastoma		Synaptophysin, NSE	Neurofilaments
Meningioma		Vimentin, EMA, S-100, progesterone receptors, CKs, CEA	
Adrenal gland	Carcinoma	NSE, inhibin, synaptophysin (focal), A103,	Melan-A, CD10
Ş		chromogranin, calretinin	,

Source: Adapted from Alcaraz et al.⁶⁴

Abbreviations: MACAR, alpha-methylacyl-CoA racemase; CEA, carcinoembryonic antigen; CK, cytokeratin; CLA, common leukocyte antigen; EBV, Epstein-Barr virus; EGFR, endothelial growth factor receptor; EMA, epithelial membrane antigen; FLI-1, friend leukemia virus integration 1; GCDFP-15, gross cystic disease fluid protein 15; GFAP, glial fibrillary acidic protein; HCG, human chorionic gonadotropin; HMB-45, human melanoma black 45; MAB, microtubule-associated protein; NSE, neuron-specific enolase; PAX-8, paired box 8; PSA, prostate-specific antigen; RCC-Ma, renal cell carcinoma marker; S-100, S-100 protein; SMA, smooth muscle actin; TTF-1, thyroid transcription factor 1.

in situ and invasive lobular carcinoma, allows lobular carcinoma to be distinguished from ductal carcinoma, in which E-cadherin expression is maintained. The marker has also been used to differentiate between epithelioid mesothelioma and pulmonary adenocarcinoma.⁷³

Nervous System and Neuroendocrine Tumors

Several cutaneous tumors with neural or neuroendocrine differentiation deserve a brief mention. Table 6 summarizes the main immunohistochemical markers used in the histopathologic study of these tumors.

Neurofibromas contain axons that stain with neurofilament markers, while Schwann cells express S-100 protein, CD57, and myelin basic protein; fibroblasts, by contrast, express factor XIIIa. Neurofibromas also express several growth factors and their receptors, such as the neural cell adhesion molecule CD56 and endothelial growth factors. In schwannoma, neoplastic cells express vimentin, S-100 protein, and myelin basic protein, but are negative for neurofilaments and factor XIIIa. SOX-10 was recently reported to exhibit strong positivity in Schwann cells and schwannomas, but unfortunately, it is not 100% specific, as it also stains melanocytes and benign and malignant melanocytic tumors. A small number of schwannoma cells express GFAP (glial fibrillary acidic protein). The peripheral capsule surrounding the lesion in schwannoma is comprised of perineural cells that express EMA. However, it was recently demonstrated that over 50% of conventional schwannomas contain neurofilament-positive axons, in a proportion that varies from one case to the next. It is therefore currently recommended that neurofilaments should not be used in isolation to distinguish between neurofibroma and schwannoma.⁷⁴ Schwannomas are strongly positive for calretinin and podoplanin, while neurofibromas are only weakly and focally positive for these markers. Nevertheless, in recent years, there have been several reports of tumors with hybrid features of neurofibroma and schwannoma^{75,76} and neurofibroma and perineuroma⁷⁷; the line separating different tumors affecting peripheral nerve roots, therefore, does not seem to be as clear as was originally thought.

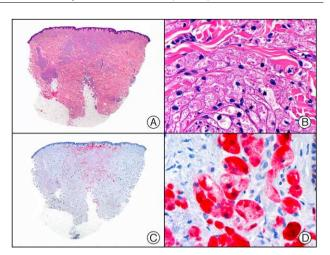

Figure 35 Granular cell tumor. A, Low-power magnification. B, Detail of neoplastic cells with a granular cytoplasm. C, The same specimen studied immunohistochemically with calretinin. D, Detail of calretinin-positive neoplastic cells.

Neoplastic cells in granular cell tumors express S-100 protein, neuron-specific enolase (NSE), PGP-9.5 (protein gene product 9.5), NK1/C3, CD68, NGFR-5, calretinin (Fig. 35), GLUT-1 (glucose transporter 1),¹⁵ MiTF-1, and α -inhibin.

Neoplastic cells in soft tissue perineurioma also express vimentin, EMA (Fig. 36), claudin-1,⁶⁸ and CD10.⁵⁵ In desmoplastic variants, however, the majority of cells express EMA, GLUT-1, claudin-1, type-IV collagen, CD99, smooth muscle actin, muscle-specific actin, and CKs in a lower proportion.⁶² Neoplastic cells are typically negative for S-100 protein, CD57, GFAP, neurofilaments, desmin, NSE, and chromogranin.

There are 2 histopathologic variants of nerve sheath myxoma (neurothekeoma): the classic, or myxoid variant, and the variant known as cellular neurothekeoma. The 2 tumors have a different immunohistochemical profile. In myxoid neurothekeoma, all the immunohistochemical findings support neural, and in particular, schwannian, differentiation, as the majority of tumor cells express S-100

Immunohistochemical Marker	Pattern	Application
S-100	Nuclear/cytoplasmic	Glioma, primitive neuroectodermal tumors, schwannoma, neurofibroma, and neuronal and chondroid tumors
NSE	Cytoplasmic	Neuroendocrine cells, Merkel cell carcinoma
EMA	Cytoplasmic	Perineural cells
PGP 9.5	Cytoplasmic	Pan-neuronal
GFAP	Cytoplasmic	Schwann cells
CK20	Perinuclear	Merkel cell carcinoma
Neurofilaments	Perinuclear	Axons, neuroendocrine cells, Merkel cell tumor cells
Chromogranin	Cytoplasmic	Neuroendocrine cells, Merkel cell carcinoma
Synaptophysin	Cytoplasmic	Neuroendocrine cells, Merkel cell carcinoma
TTF-1	Nuclear	Negative in Merkel cell carcinoma

Source: Adapted from Wasserman et al.¹⁵

Abbreviations: CK, cytokeratin; EMA, epithelial membrane antigen; GFAP, glial fibrillary acidic protein; NSE, neuron-specific enolase; PGP 9.5, protein gene product 9.5; S-100, S-100 protein; TTF-1, thyroid transcription factor 1.

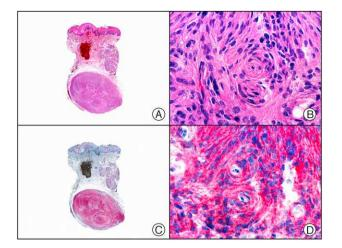

Figure 36 Perineurioma of the oral mucosa. A, Lowpower magnification. B, Detail of neoplastic cells arranged in concentric whorls. C, The same specimen studied immunohistochemically with EMA (epithelial membrane antigen). D, Detail of EMA-positive neoplastic cells.

protein, CD57, NSE, and GFAP, and are each surrounded by type-IV collagen. CD34 and factor XIIIa are expressed in several fibroblasts in the tumor lobules, while EMA tends to be observed in some cells (perineural cells) at the periphery of the lobules. Myxoid neurothekeoma cells do not express CKs, HMB-45, α -smooth muscle actin, desmin, CEA, CD68, synaptophysin, or chromogranin. Cellular neurothekeoma, by contrast, is negative for S-100 protein, GFAP, CD57, and EMA, which are largely considered markers of neural differentiation. The histogenesis of this variant, therefore, remains a mystery. The only markers that are typically positive in cellular neurothekeoma are NK1C3 (originally considered to be exclusive to melanocytes but now known to be expressed in all cells with abundant lysosomes), PGP-9.5 (a pan-neuronal marker), and protein S100-A6. Expression of PGP-9.5 and S100-A6 protein is the only immunohistochemical finding that supports neural differentiation in cellular neurothekeoma. Several cells in cellular neurothekeoma also express NSE and MiTF-1, but results vary from one case to the next. In summary, while immunohistochemical findings support the idea that myxoid neurothekeoma is mostly composed of Schwann cells, the true nature of neoplastic cells in cellular neurothekeoma remains unknown.78-85 Finally, the immunohistochemical profile of Merkel cell carcinoma has already been discussed. In brief, primary cutaneous lesions are negative for TTF-1, which allows primary Merkel cell carcinoma to be distinguished from cutaneous metastasis from small-cell lung cancer, which can exhibit very similar histologic findings. It has also been recently postulated that MASH1, a key gene in the embryonic development of brain cells and the neuroendocrine system, may be useful for distinguishing cutaneous metastases from small-cell lung cancer from Merkel cell carcinoma, particularly in the few cases when the latter is positive for TTF-1. MASH1 is negative in primary cutaneous Merkel cell carcinoma but positive in the majority of small-cell lung cancers.86

Ethical Disclosures

Protection of humans and animals

The authors declare that no tests were carried out in humans or animals for the purpose of this study.

Confidentiality of Data. The authors declare that no private patient data are disclosed in this article.

Right to Privacy and Informed Consent. The authors declare that no private patient data are disclosed in this article.

Conflicts of Interest

The authors declare that they have no conflicts of interest.

References

- Wasserman J, Maddox J, Racz M, Petronic-Rosic V. Update on immunohistochemical methods relevant to dermatopathology. Arch Pathol Lab Med. 2009;133:1053–61.
- Walsh N, Boutilier R, Glasgow D, Schaffelburg M. Exclusive involvement of folliculosebaceous units by herpes. A reflection of early herpes zoster. Am J Dermatopathol. 2005;27:189–94.
- Aragües M, Sánchez Pérez J, Fraga J, Burgos E, Noguerado A, García Díez A. Hairy leucoplakia-a clinical, histopathological and ultrastructural study in 33 patients. Clin Exp Dermatol. 1990;15:335–9.
- Fraga Fernández J, Chavez Benito MA, Burgos Lizaldez E, Aragües Montanes M. Oral hairy leukoplakia. A histopathologic study of 32 cases. Am J Dermatopathol. 1990;12:571–8.
- Robin YM, Guillou L, Michels JJ, Coindre JM. Human herpesvirus 8 immunostaining. A sensitive and specific method for diagnosing Kaposi sarcoma in paraffin-embedded sections. Am J Clin Pathol. 2004;121:330–4.
- Cheuk W, Wong KO, Wong CS, Dinkel JE, Ben-Dor D, Chan JK. Immunostaining for human herpesvirus 8 latent nuclear antigen-1 helps distinguish Kaposi sarcoma from its mimickers. Am J Clin Pathol. 2004;121:335–42.
- 7. Jung HS, Choi YL, Choi JS, Roh JH, Pyon JK, Woo KJ, et al. Detection of Merkel cell polyomavirus in Merkel cell carcinomas and small cell carcinomas by PCR and immunohistochemistry. Histol Histopathol. 2011;26:1231–41.
- Schwarz TF, Wiersbitzky S, Pambor M. Case report: detection of parvovirus B19 in a skin biopsy of a patient with erythema infectiosum. J Med Virol. 1994;43:171-4.
- Takahashi M, Ito M, Sakamoto F, Shimizu N, Furakawa T, Takahashi M, et al. Human parvovirus B19 infection: immunohistochemical and electron microscopic studies of skin lesions. J Cutan Pathol. 1995;22:168–72.
- 10. Santonja C, Nieto-González G, Santos-Briz A, De las Nieves Gutiérrez Zufiaurre M, Cerroni L, Kutzner H, et al. Immunohistochemical detection of parvovirus B19 in ''gloves and socks'' papular purpuric syndrome: direct evidence for viral endothelial involvement. Report of three cases and review of the literature. Am J Dermatopathol. 2011;33:790–5.
- Martín Ezquerra G, Fernández Casado A, Barco D, Jucglá A, Juanpere-Rodero N, Manresa JM, et al. Treponema pallidum distribution pattern in mucocutaneous lesions of primary and secondary syphilis: an immunohistochemical and ultrastructural study. Hum Pathol. 2009;40:624–30.

201

- 12. Kutzner H, Argenyi ZB, Requena L, Rütten A, Hügel H. A new application of BCG antibody for rapid screening of various tissue microorganisms. J Am Acad Dermatol. 1998;38:56–60.
- Khosravi Shahi P, Gil Herrera J, Del Castillo Rueda A. La importancia clínica de los polimorfismos del gen CD45. An Med Interna (Madrid). 2005;22:459–60.
- 14. Hiraga J, Tomita A, Sugimoto T, Shimada K, Ito M, Nakamura S, et al. Down-regulation of CD20 expression in B-cell lymphoma cells after treatment with rituximab-containing combination chemotherapies: its prevalence and clinical significance. Blood. 2009;113:4885–93.
- Hoang MP, Mahalingam M, Selim MA. Immunohistochemistry in the diagnosis of cutaneous neoplasms. Future Oncol. 2010;6:93–109.
- Hoefnagel JJ, Vemeer MH, Jansen PM, Fleuren GJ, Meijer CJ, Willemze R. Bcl-2, Bcl-6 and CD10 expression in cutaneous B-cell lymphoma: further support for a follicle centre cell origin and differential diagnostic significance. Br J Dermatol. 2003;149:1183–91.
- Cerroni L, Volkenandt M, Rieger E, Soyer HP, Kerl H. Bcl-2 protein expression and correlation with the interchromosomal 14;18 translocation in cutaneous lymphomas and pseudolymphomas. J Invest Dermatol. 1994;102:231–5.
- Kanner WA, Brill LB, Patterson JW, Wick MR. CD10, p63 and CD99 expression in the differential diagnosis of atypical fibroxanthoma, spindle cell squamous cell carcinoma and desmoplastic melanoma. J Cutan Pathol. 2010;37:744–50.
- Kelemen K, Peterson LC, Helenowski I, Goolsby CL, Jovanovic B, Miyata S, et al. CD23+ mantle cell lymphoma: a clinical pathologic entity associated with superior outcome compared with CD23- disease. Am J Clin Pathol. 2008;130:166–77.
- Murphy M, Fullen D, Carlson JA. Low CD7 expression in benign and malignant cutaneous lymphocytic infiltrates: experience with an antibody reactive with paraffin-embedded tissue. Am J Dermatopathol. 2002;24:6–16.
- Werner B, Massone C, Kerl H, Cerroni L. Large CD30-positive cells in benign, atypical lymphoid infiltrates of the skin. J Cutan Pathol. 2008;35:1100–7.
- De Diego J, Berridi D, Saracibar N, Requena L. Cutaneous pseudolymphoma in association with molluscum contagiosum. Am J Dermatopathol. 1998;20:518–21.
- 23. Nathan DL, Belsito DV. Carbamazepine-induced pseudolymphoma with CD30-positive cells. J Am Acad Dermatol. 1998;38:806–9.
- 24. Rose C, Starostik P, Broker EB. Infection with parapoxvirus induced CD-30 positive cutaneous infiltrates in humans. J Cutan Pathol. 1999;26:520–2.
- 25. Kim KJ, Lee MW, Choi JH, Sung KJ, Moon KC, Koh JK. CD30-positive T-cell rich pseudolymphoma induced by gold acupuncture. Br J Dermatol. 2002;146:882–4.
- 26. Gallardo F, Barranco C, Toll A, Pujol RM. CD30 antigen expression in cutaneous inflammatory infiltrates of scabies: a dynamic immunophenotypic pattern that should be distinguished from lymphomatoid papulosis. J Cutan Pathol. 2002;29:368–73.
- Moreno Ramírez D, García Escudero A, Ríos Martín JJ, Herrera Saval A, Camacho F. Cutaneous psudolymphoma in association with molluscum contagiosum in an elderly patient. J Cutan Pathol. 2003;30:473–5.
- 28. Yue LZ, Fu R, Wang HQ, Li LJ, Hu HR, Fu L, et al. Expression of CD123 and CD114 on the bone marrow cells of patients with myelodysplastic syndrome. Chin Med J. 2010;123:2034–7.
- Du X, Ho M, Pastan I. New immunotoxins targeting CD123, a stem cell antigen on acute myeloid leukemia cells. J Immunother. 2007;30:607–13.
- Del Giudice I, Matutes E, Morilla R, Morilla A, Owusu-Ankomah K, Rafiq F, et al. The diagnostic value of CD123 in B-cell disorders with hairy or villous lymphocytes. Haematologica. 2004;89:303–8.

- Cota C, Vale E, Viana I, Requena L, Ferrara G, Anemona L, et al. Cutaneous manifestations of blastic plasmacytoid dendritic cell neoplasm. Morphologic and phenotypic variability in a series of 33 patients. Am J Surg Pathol. 2010;34: 75–87.
- Requena L, Kutzner H, Palmedo G, Pascual M, Fernández-Herrera J, Fraga J, et al. Histiocytoid Sweet syndrome: a dermal infiltration of immature neutrophilic granulocytes. Arch Dermatol. 2005;141:834–42.
- Pulford KAF, Sipos A, Cordell JL, Stross WP, Mason DY. Distribution of the CD68 macrophage/myeloid associated antigen. Immunology. 1990;2:973–80.
- Lau SK, Chu PG, Weiss LM. CD163: a specific marker of macrophages in paraffin-embedded tissue samples. Am J Clin Pathol. 2004;122:794–801.
- Chu P, Chang K, Arber D, Weiss L. Inmunophenotyping of hematopoietic neoplasms. Sem Diag Pathol. 2000;17: 236–56.
- 36. Soslow RA, Bhargava V, Warnke RA. MIC2, TdT, bcl-2, and CD34 expression in paraffin-embedded high-grade lymphoma/acute lymphoblastic leukemia distinguishes between distinct clinicopathologic entities. Hum Pathol. 1997;28:1158–65.
- Traweek ST, Arber DA, Rappaport H, Brynes RK. Extramedullary myeloid cell tumors. An immunohistochemical and morphologic study of 28 cases. Am J Surg Pathol. 1993;17: 1011-9.
- de Jonge HJ, Woolthuis CM, Vos AZ, Mulder A, van den Berg E, Kluin PM, et al. Gene expression profiling in the leukemic stem cell-enriched CD34(+) fraction identifies target genes that predict prognosis in normal karyotype AML. Leukemia. 2011;25:1825–33.
- Bernstein ID, Andrews RG, Cohen SF, McMaster BE. Normal and malignant human myelocytic and monocytic cells identified by monoclonal antibodies. J Immunol. 1982;128:876–81.
- Natkunam Y, Rouse RV. Utility of paraffin section immunohistochemistry for C-KIT (CD117) in the differential diagnosis of systemic mast cell disease involving the bone marrow. Am J Surg Pathol. 2000;24:81–91.
- Lau SK, Chu PG, Weiss LM. Immunohistochemical expression of Langerin in Langerhans cell histiocytosis and non-Langerhans cell histiocytic disorders. Am J Surg Pathol. 2008;32:615–9.
- Garrido-Ruiz MC, Requena L, Ortiz P, Pérez-Gómez B, Alonso SR, Rodríguez Peralto JL. The immunohistochemical profile of Spitz nevi and conventional (non-Spitzoid) melanomas: a baseline study. Mod Pathol. 2010;23:1215–24.
- Minami S, Lum CA, Kitagawa KM, Namiki TS. Immunohistochemical expression of cyclooxygenage-2 in melanocytic skin lesions. Int J Dermatol. 2011;50:24–9.
- 44. Sundram U, Harvell JD, Rouse RV, Natkunam Y. Expression of the B-cell proliferation marker MUM1 by melanocytic lesions and comparison with S100, gp100 (HMB45), and MelanA. Mod Pathol. 2003;16:802–10.
- 45. Prieto VG, Shea CR. Use of immunohistochemistry in melanocytic lesions. J Cutan Pathol. 2008;35 Suppl 2:S1-10.
- Kamino H, Tam S, Tapia B, Toussaint S. The use of elastin immunostain improves the evaluation of melanomas associated with nevi. J Cutan Pathol. 2009;36:845–52.
- Pages C, Rochaix P, al Saati T, Valmaray-Degano S, Boulinguez S, Launay F, et al. KBA.62: a useful marker for primary and metastatic melanomas. Hum Pathol. 2008;39:1136–42.
- El Shabrawi-Caelen L, Kerl H, Cerroni L. Melan A: not a helpful marker in distinction between melanoma in situ in sun-damaged skin and pigmented actinic keratosis. Am J Dermatopathol. 2004;26:364–6.
- Monteagudo C, Calduch L, Navarro S, Joan-Figueroa A, Llombart-Bosch A. CD99 immunoreactivity in atypical fibroxanthoma: a common feature of diagnostic value. Am J Clin Pathol. 2002;117:126–31.

- McNiff JM, Subtil A, Cowper SE, Lazova R, Glusac EJ. Cellular digital fibromas. Distinctive CD34-positive lesions that may mimic dermatofibrosarcoma protuberans. J Cutan Pathol. 2005;32:413–8.
- Ostler DA, Prieto VG, Reed JA, Deavers MT, Lazar AJ, Ivan D. Adipophilin expression in sebaceous tumors and other cutaneous lesions with clear cell histology: an immunohistochemical study of 117 cases. Mod Pathol. 2010;23:567–73.
- 52. Orta L, Klimstra DS, Qin J, Mecca P, Tang LH, Busam KJ, et al. Towards identification of hereditary DNA mismatch repair deficiency: sebaceous neoplasm warrants routine immunohistochemical screening regardless of patient's age or other clinical characteristics. Am J Surg Pathol. 2009;33:934–44.
- Chhibber V, Dresser K, Mahalingam M. MSH-6: extending the reliability of immunohistochemistry as a screening tool in Muir-Torre syndrome. Mod Pathol. 2008;21:159–64.
- Popnikolov NK, Gatalica Z, Colombe-Grimmer MI, Sánchez RL. Loss of mismatch repair proteins in sebaceous gland tumors. J Cutan Pathol. 2003;30:178–84.
- Pham TT, Selim MA, Burchette Jr JL, Madden J, Turner J, Herman C. CD10 expression in trichoepithelioma and basal cell carcinoma. J Cutan Pathol. 2006;33:123–8.
- Sanders DSA, Carr RA. The use of immunohistochemistry in the differential diagnosis of common epithelial tumors of the skin. Curr Diagn Pathol. 2007;13:237–51.
- Tellechea O, Reis JP, Domínguez JC, Baptista AP. Monoclonal antibody Ber Ep4 distinguishes basal cell carcinoma from squamous-cell carcinoma of the skin. Am J Dermatopathol. 1993;15:452–5.
- Swanson PE, Fitzpatrick MM, Ritter JH, Glusac EJ, Wick MR. Immunohistologic differential diagnosis of basal cell carcinoma, squamous cell carcinoma, and trichoepithelioma in small cutaneous biopsy specimens. J Cutan Pathol. 1998;25: 153–9.
- 59. Beer TW, Sheperd P, Theaker JM. BerEP4 and epithelial membrane antigen aid distinction of basal cell, squamous cell and basosquamous carcinomas of the skin. Histopathology. 2000;37:218–23.
- Requena L, Prieto VG, Requena C, Sarasa JL, Manzano R, Seco M, et al. Primary signet-ring cell/histiocytoid carcinoma of the eyelid: a clinicopathologic study of 5 cases and review of the literature. Am J Surg Pathol. 2011;35:378–91.
- Ivan D, Nash J, Prieto V, Calonje E, Lyle S, Diwan AH, et al. Use of p63 expression in distinguishing primary and metastatic cutaneous adnexal neoplasms from adenocarcinoma to the skin. J Cutan Pathol. 2007;34:474–80.
- 62. Qureshi HS, Ormsby AH, Lee MW, Zarbo RJ, Ma CK. The diagnostic utility of p63, CK5/6, CK7, and CK20 in distinguishing primary cutaneous adnexal neoplasms from metastatic carcinomas. J Cutan Pathol. 2004;31:145–52.
- 63. Tsubura A, Senzaki H, Sasaki M, Hilgers J, Morii S. Immunohistochemical demonstration of breast-derived and/or carcinoma-associated glycoproteins in normal skin appendages and their tumors. J Cutan Pathol. 1992;19:73–9.
- Alcaraz I, Cerroni L, Rütten A, Kutzner H, Requena L. Cutaneous metastases from internal malignancies: a clinicopathologic and immunohistochemical review. Am J Dermatopathol. 2012;34:347–93.
- 65. Fujiwara M, Taube J, Sharma M, McCalmont TH, Kim J. PAX8 discriminates ovarian metastases from adnexal tumors and other cutaneous metastases. J Cutan Pathol. 2010;37: 938–43.
- 66. Yan BC, Gong C, Song J, Krausz T, Tretiakova M, Hyjek E, et al. Arginase-1: a new immunohistochemical marker of hepatocytes and hepatocellular neoplasms. Am J Surg Pathol. 2010;34:1147–54.
- Ramachandra S, Gillett CE, Millis RR. A comparative immunohistochemical study of mammary and extramammary Paget's

disease and superficial spreading melanoma, with particular emphasis on melanocytic markers. Virchows Arch. 1996;429:371–6.

- Folpe AL, Billings SD, McKenney JK, Walsh SV, Nusrat A, Weiss SW. Expression of claudin-1, a recently described tight junction-associated protein, distinguishes soft tissue perineurioma from potential mimics. Am J Surg Pathol. 2002;26: 1620-6.
- 69. Karanjawala ZE, Illei PB, Ashfaq R, Infante JR, Murphy K, Pandey A, et al. New markers of pancreatic cancer identified through differential gene expression analyses: claudin 18 and annexin A8. Am J Surg Pathol. 2008;32:188–96.
- Ohene-Abuakwa Y, Noda M, Perenyi M, Kobayashi N, Kashima K, Hattori T, et al. Expression of the E-cadherin/catenin (a-, b-, g-) complex correlates with the macroscopic appearance of early gastric cancer. J Pathol. 2000;192:433–9.
- Nakopoulou L, Gakiopoulou-Givalou H, Karayiannakis AJ, Giannopoulou I, Keramopoulos A, Davaris P, et al. Abnormal alpha-catenin expression in invasive breast cancer correlates with poor patient survival. Histopathology. 2002;40: 536–46.
- 72. Molina-Ortiz I, Bartolomé RA, Hernández-Varas P, Colo GP, Teixidó J. Overexpression of E-cadherin on melanoma cells inhibits chemokine-promoted invasion involving p190RhoGAP/p120ctn-dependent inactivation of RhoA. J Biol Chem. 2009;284:15147-57.
- 73. Abutaily AS, Addis BJ, Roche WR. Immunohistochemistry in the distinction between malignant mesothelioma and pulmonary adenocarcinoma: a critical evaluation of new antibodies. J Clin Pathol. 2002;55:662–8.
- Nascimento AF, Fletcher CD. The controversial nosology of benign nerve sheath tumors: neurofilament protein staining demonstrates intratumoral axons in many sporadic schwannomas. Am J Surg Pathol. 2007;31:1363–70.
- Feany MB, Anthony DC, Fletcher CDM. Nerve sheath tumors with hybrid features of neurofibroma and schwannoma: a conceptual challenge. Histopathology. 1998;32:405–10.
- Zamecnik M. Hybrid neurofibroma/schwannoma versus schwannoma with Antoni B areas. Histopathology. 2000; 36:473.
- 77. Kazakov DV, Pitha J, Sima R, Vanecek T, Shelekhova K, Mukensnabl P, et al. Hybrid peripheral nerve sheath tumors: schwannoma-perineuroma and neurofibroma-perineuroma. A report of three cases in extradigital locations. Ann Diagn Pathol. 2005;9:16–23.
- 78. Laskin WB, Fetsch JF, Miettinen M. The ''neurothekeoma'': immunohistochemical analysis distinguishes the true nerve sheath myxoma from its mimics. Hum Pathol. 2000;31: 1230-41.
- 79. Fetsch JF, Laskin WB, Miettinen M. Nerve sheath myxoma. A clinicopathologic and immunohistochemical analysis of 57 morphologically distinctive, S-100 protein- and GFAP-positive myxoid peripheral nerve sheath tumors with a predilection for the extremities and a high local recurrence rate. Am J Surg Pathol. 2005;29:1615–24.
- Fetsch JF, Laskin WB, Hallman JR, Lupton GP, Miettinen M. Neurothekeoma: an analysis of 178 tumors with detailed immunohistochemical data and long-term patient follow-up information. Am J Surg Pathol. 2007;31: 1103–14.
- Argenyi ZB, LeBoit PE, Santa Cruz DJ, Swanson PE, Kutzner H. Nerve sheath myxoma (neurothekeoma) of the skin: Light microscopic and immunohistochemical reappraisal of the cellular variant. J Cutan Pathol. 1993;20:294–303.
- Husain S, Silvers DN, Halperin AJ, McNutt NS. Histologic spectrum of neurothekeoma and the value of immunoperoxidase staining for S-100 protein in distinguishing it from melanoma. Am J Dermatopathol. 1994;16:496–503.

- Wang AR, May D, Bourne P, Scott G. PGP 9.5. A marker for cellular neurothekeoma. Am J Surg Pathol. 1999;23: 1401-7.
- Page RN, King R, Mihm Jr MC, Googe PB. Microphthalmia transcription factor and NKI/C3 expression in cellular neurothekeoma. Mod Pathol. 2004;17:230-4.
- 85. Fullen DR, Lowe L, Su LD. Antibody to S100a6 protein is a sensitive immunohistochemical marker for neurothekeoma. J Cutan Pathol. 2003;30:118–22.
- Ralston J, Chiriboga L, Nonaka D. MASH1: a useful marker in differentiating pulmonary small cell carcinoma from Merkel cell carcinoma. Mod Pathol. 2008;21:1357–62.