



ACTAS Derma-Sifiliográficas

Full English text available at
www.elsevier.es/ad



ORIGINAL ARTICLES

Nail Psoriasis: Treatment With Tazarotene 0.1% Hydrophilic Ointment[☆]

C. Fischer-Levancini,^{a,*} M. Sánchez-Regaña,^a F. Llambí,^b H. Collgros,^a
V. Expósito-Serrano,^a P. Umbert-Millet^a

^a Servicio de Dermatología, Hospital Universitari Sagrat Cor, Barcelona, Spain

^b UT Galénica, Facultad de Farmacia, Universidad de Barcelona, Barcelona, Spain

Received 20 September 2011; accepted 9 April 2012

Available online 26 September 2012

KEYWORDS

Nail diseases;
Nail psoriasis;
Tazarotene

PALABRAS CLAVE

Enfermedades de las
uñas;
Psoriasis ungueal;
Tazaroteno

Abstract

Introduction: Nail involvement is common in psoriasis and has a considerable impact on patient quality of life. Its clinical presentation depends on which part of the nail is affected: the bed or the matrix. Fifty percent of patients report associated pain. In this study, we analyzed the safety and effectiveness of tazarotene 0.1% in a hydrophilic ointment in the treatment of nail psoriasis.

Material and methods: We performed an open observational study of 6 patients diagnosed with nail psoriasis. The patients applied a compounded preparation of tazarotene 0.1% ointment under occlusion every night for 6 months in their homes. They were not receiving any other topical or systemic treatments. Nail psoriasis severity (assessed using the Nail Psoriasis Severity Index [NAPSI]), subungual hyperkeratosis, onycholysis, splinter hemorrhages, oil stains, and nail pitting were evaluated at baseline and at 3 and 6 months.

Results: A statistically significant improvement between baseline and 6 months was observed in all patients: the mean (SD) NAPSI went from 14.3 (6.3; 95% CI, 11.74-16.92) to 2.3 (1.21; 95% CI, 1.84-2.3) while the median went from 15 to 2.5 ($P = .007$). The percentage improvement at the end of treatment was 87.9%. No adverse effects were observed.

Conclusion: Our study shows the therapeutic potential of tazarotene ointment in nail psoriasis. © 2011 Elsevier España, S.L. and AEDV. All rights reserved.

Psoriasis ungueal: tratamiento con ungüento hidrófilo de tazaroteno al 0,1%

Resumen

Introducción: La afectación ungueal de la psoriasis es una presentación frecuente que interfiere de manera significativa en la calidad de vida de los pacientes. Su presentación clínica va a depender del área ungueal afecta: lecho o matriz. Un 50% de los pacientes refiere dolor

[☆] Please cite this article as: Fischer-Levancini C, Sánchez-Regaña M, Llambí F, Collgros H, Expósito-Serrano V, Umbert-Millet P. Psoriasis ungueal: tratamiento con ungüento. Actas Dermosifiliogr.2012;103:725-728.

* Corresponding author.

E-mail address: cfischer2@hotmail.com (C. Fischer-Levancini).

asociado. En este estudio evaluamos la eficacia y seguridad del tazaroteno 0,1% en ungüento hidrófilo.

Material y métodos: Estudio abierto y observacional de 6 pacientes diagnosticados de psoriasis ungueal. Se aplicó ungüento de tazaroteno 0,1% (fórmula magistral) en oclusión nocturna, en su domicilio durante 6 meses, sin otro tratamiento tópico o sistémico. Se determinó el *Nail Psoriasis Severity Index* (NAPSI) y se evaluaron la hiperqueratosis subungueal, onicólisis, hemorragias en astilla, manchas de aceite y piqueteado ungueal, en la visita basal, a los 3 y 6 meses.

Resultados: Se observó una mejoría estadísticamente significativa en todos los pacientes: NAPSI basal, media \pm DE 14,3 \pm 6,3; IC 95% 11,74-16,92; mediana 15; NAPSI a los 6 meses: media \pm DE 2,3 \pm 1,21; IC 95% 1,84-2,83; mediana 2,5; $p=0,007$. El porcentaje de mejoría fue del 87,9% al final del tratamiento. No se registraron efectos adversos.

Conclusión: Nuestro estudio muestra un potencial terapéutico del ungüento de tazaroteno en la psoriasis ungueal.

© 2011 Elsevier España, S.L. y AEDV. Todos los derechos reservados.

Introduction

Nail psoriasis is a therapeutic challenge for the dermatologist; consequently, new approaches to this condition should be investigated. Psoriasis is one of the diseases that most affect the nail bed, and the nails are involved in 10% to 50% of patients with psoriasis; we have observed a frequency of 53% among our patients.¹ The condition is less common in pediatric patients (7%-13%), but it increases to 80% in patients with psoriatic arthritis.¹

Nail psoriasis has a considerable psychosocial impact that affects quality of life and alters the patient's body image; in addition, associated pain can lead to a reduction in activities of daily living.

The clinical manifestations of nail dystrophy range from the more common ones, such as pitting, onycholysis, and subungual hyperkeratosis, to the less common splinter hemorrhages in the nail bed.

Today, the use of new vehicles and active substances at higher concentrations leads to better transungual absorption and increased penetration, thus considerably improving adherence to treatment and efficacy.² Tazarotene is a synthetic retinoid derived from vitamin A that has proven beneficial in modulating keratinocyte proliferation and in reducing inflammation, both of which are involved in the pathogenesis of nail psoriasis. It has beneficial effects on the matrix, bed, and periungual skin and induces few adverse effects.²

We analyze the efficacy and safety profile of tazarotene 0.1% hydrophilic ointment used to treat nail psoriasis.

Material and Methods

We performed an open-label observational study of patients diagnosed with nail psoriasis in the dermatology clinic.

The study population comprised 6 patients with nail psoriasis affecting both the matrix and the bed. None of the patients was receiving systemic treatment or using topical agents.

Home treatment was started with tazarotene 0.1% ointment (compounded formula) applied under occlusive dressings at night for 6 months.

The study started in October 2009 and ended in April 2010. All the patients gave their consent to participate in the study.

Patients underwent clinical assessment (including photographs of their lesions) at baseline, 3 months, and 6 months. The clinical parameters evaluated were subungual hyperkeratosis, onycholysis, splinter hemorrhage, oil spots, and pitting. The Nail Psoriasis Severity Index (NAPSI)³ was also calculated at baseline, 3 months, and 6 months by the same observer (MSR).

Results

A statistically significant improvement in the lesions was observed at 3 months ($P=.003$); this improvement increased at 6 months ($P=.007$) (Figures 1 and 2, Table 1). The NAPSI fell from a mean (SD) of 14.3 (6.34) at baseline (median, 15.0; 95% CI, 11.74-16.92) to 2.33 (1.21) at 6 months (median, 2.5; 95% CI, 1.84-2.83) ($P=.007$). In percentage terms, the lesions had improved by 48% at 3 months and 88% at 6 months (Tables 1 and 2).

The most outstanding clinical feature in most cases was remission of subungual hyperkeratosis, onycholysis, and associated pain. Splinter hemorrhages disappeared in two-thirds of patients and oil spots in one-third. Pitting improved considerably in half of the patients (Table 3).

No treatment-related adverse effects were observed in any patient.

Discussion

The main topical treatments for nail psoriasis have traditionally comprised potent corticosteroids administered intralesionally and in the form of nail lacquer applied under an occlusive dressing.^{4,5}

Corticosteroid infiltrations can cause considerable pain, atrophy, hypochromia, secondary infection, inclusion cysts, and tendon rupture. These agents are only recommended as a last resort in severe cases of intense trachyonychia, and only if 1 or 2 fingers are involved.

Favorable results have been observed with 8% clobetasol propionate lacquer, which improved pitting without

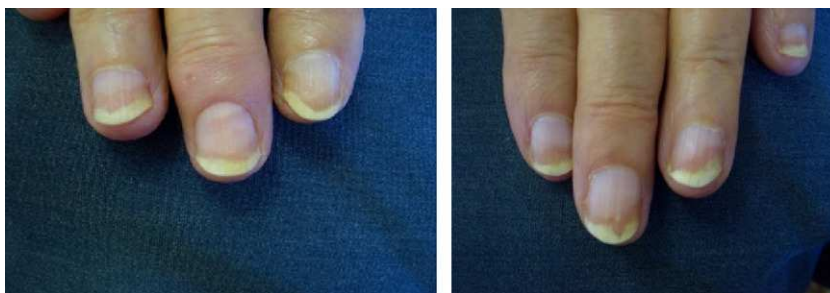

Figure 1 Onycholysis before initiation of treatment (baseline). Right and left hands of the same patient. Note the nail involvement, especially oil spots and onycholysis.



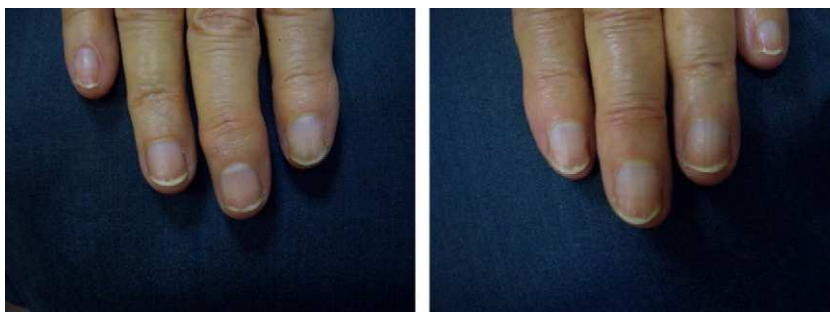

Figure 2 Patient from Figure 1 after 2 months of treatment with tazarotene 0.1% ointment. Note the markedly diminished nail involvement, especially the minimal presence of oil spots and the absence of onycholysis.

Table 1 Nail Psoriasis Severity Index Over Time.

	Mean (SD)	Minimum	Maximum	Median	95% CI (Lower Limit)	95% CI (Upper Limit)	P Value ^a
At baseline	14.3 (6.3)	6	24	15	11.74	16.92	
At 3 mo	8 (3.29)	4	12	9	6.66	9.34	.007
At 6 mo	2.3 (1.21)	1	4	2.5	1.84	2.83	.003

Abbreviations: CI, confidence interval.

^a t test.

producing atrophy.⁴ Compared with tazarotene 0.1% hydrophilic ointment, clobetasol has a more marked effect on psoriasis of the matrix, whereas tazarotene acts more on the nail bed.

Of the 3 vitamin D derivatives calcipotriol, tacalcitol, and calcitriol, the most widely studied in Spain is calcipotriol, which was effective in the nail bed (not in the matrix) and reduced hyperkeratosis. Calcipotriol should be administered in combination with corticosteroids.⁵⁻⁷

Psoralen (generally in the form of 8-methoxypsoralen) is another therapeutic option and can be administered topically or orally, followed by exposure to UV-A radiation (320-400 nm). Before the advent of clobetasol lacquer and vitamin D derivatives, psoralen UV-A was widely used to treat severe nail psoriasis. This approach continues to be effective, especially when treatment is combined with acitretin. Psoralen UV-A is particularly effective if psoriasis presents with pustules and hyperkeratosis.⁸

Also noteworthy are the usefulness and the favorable outcome obtained with photodynamic therapy and pulsed dye laser, which have even proven effective for treating the matrix; however, administration of the former is uncomfortable, and the cost of the latter is high.⁹

The therapeutic potential of tazarotene 0.1% gel was well established in 2 studies showing its safety and tolerability.^{10,11} Other studies show the efficacy of tazarotene 0.1% cream on comparison with clobetasol 0.05% cream.²

Table 2 Nail Psoriasis Severity Index (NAPSI) for Each of the Patients.

Patient	Baseline NAPSI	NAPSI at 3 mo	NAPSI at 6 mo
1	16	9	1
2	17	9	3
3	24	12	4
4	9	4	1
5	6	4	2
6	14	10	3
Mean	14.3	8	2.3
Percentage improvement		44.1%	87.9%

Table 3 Change in the Severity of the Signs Over Time.

	Baseline, No. of patients/Severity	At 3 mo, No. of patients/Severity	At 6 mo, No. of patients/Severity
Pitting	4/Moderate 2/Mild	1/Moderate 3/Mild	3/Mild
Subungual hyperkeratosis	2/Severe 2/Moderate 2/Mild	3/Moderate 1/Mild	1/Mild
Onycholysis	3/Severe 3/Moderate	6/Mild	3/Mild
Splinter hemorrhages	1/Moderate 4/Mild	3/Mild	2/Mild
Oil spots	2/Severe 3/Moderate 1/Mild	3/Mild	4/Mild

Notwithstanding, to our knowledge, this is the first study to examine tazarotene 0.1% hydrophilic ointment.

We observed a clinically significant improvement in nail involvement, especially subungual hyperkeratosis and onycholysis, in all 6 patients.

Despite its small sample size, our study reveals that tazarotene 0.1% ointment is a well-tolerated option for the treatment of nail psoriasis.

More clinical studies with larger sample sizes should be performed to obtain more significant results.

Conflicts of Interest

The authors declare that they have no conflicts of interest.

References

- Sánchez-Regaña M, Umbert P. Aspectos diagnósticos y terapéuticos de la psoriasis ungueal. *Actas Dermosifiliogr.* 2008;99:34–43.
- Rigopoulos D, Gregoriou S, Katsambas A. Treatment of psoriatic nails with tazarotene cream 0.1% vs clobetasol propionate 0.05% cream: a double blind study. *Acta Derm Venereol.* 2007;87:167–8.
- Rich P, Scher RK. Nail Psoriasis Severity Index: a useful tool for evaluation of nail psoriasis. *J Am Acad Dermatol.* 2003;49:206–12.
- Sanchez Regaña M, Martin G, Umbert P, Llanbí F. Treatment of nail psoriasis with 8% clobetasol nail lacquer: positive experience in 10 patients. *J Eur Acad Dermatol Venereol.* 2005;19:573–7.
- Sanchez Regaña M, Márquez G, Umbert P. Nail psoriasis: a combined treatment with 8% clobetasol nail lacquer and tacalcitol ointment. *J Eur Acad Dermatol Venereol.* 2008;22:963–9.
- Sánchez Regaña M, Ojeda R, Umbert P. Empleo de calcipotriol tópico en la psoriasis ungueal. *Piel.* 2002;17:104–8.
- Marquez Balbas G, Sanchez Regaña M, Umbert Millet P. Tacalcitol ointment for the treatment of nail psoriasis. *J Dermatol Treat.* 2009;20:308–10.
- Sánchez-Regaña M, Sola-Ortigosa J, Alsina-Gibert M, Vidal-Fernandez M, Umbert Millet P. Nail psoriasis: a retrospective study on the effectiveness of systemic treatments (classical and biological therapy). *J Eur Acad Dermatol Venereol.* 2011;25:579–86.
- Fernández-Guarino M, Harto A, Sánchez-Ronco M, García-Morales I, Jaén P. Pulsed dye laser vs. photodynamic therapy in the treatment of refractory nail psoriasis: a comparative pilot study. *J Eur Acad Dermatol Venereol.* 2009;23:891–5.
- Bianchi L, Soda R, Diluvio L, Chimenti S. Tazarotene 0.1% gel for psoriasis of the fingernails and toenails: an open, prospective study. *Br J Dermatol.* 2003;149:207–9.
- Scher RK, Stiller M, Zhu YI. Tazarotene 0.1% gel in the treatment of fingernail psoriasis: a double-blind, randomized, vehicle-controlled study. *Cutis.* 2001;68:355–8.