CASE AND RESEARCH LETTERS 547

References

- Cozen W, Bernstein L, Wang F, Press MF, Mack TM. The risk of angiosarcoma following primary breast cancer. Br J Cancer. 1999;81:532-6.
- Stewart FW, Treves N. Lymphangiosarcoma in postmastectomy lymphedema: a report of six cases in elephantiasis chirurgica. Cancer. 1948;1:64–81.
- 3. Tomita K, Yokogawa A, Oda Y, Terahata S. Lymphangiosarcoma in postmastectomy lymphedema (Stewart-Treves syndrome): ultrastructural and immunohistologic characteristics. J Surg Oncol. 1988;38:275–82.
- 4. Durr HR, Pellengahr C, Nerlich A, Baur A, Maier M, Jansson V. Stewart-Treves syndrome as a rare complication of a hereditary lymphedema. Vasa. 2004;33:42–5.
- Jansen AJ, Van Coevorden F, Peterse H, Keus RB, Dongen JA. Lymphedema-induced lymphangiosarcoma. Er J Surg Oncol. 1995:21:155–8.
- Rodríguez-Bujaldón A, Vázquez-Bayo M, Galán-Gutiérrez M, Jiménez-Puya R, Vélez García-Nieto A, Moreno-Giménez JC, et al. Angiosarcoma sobre linfedema crónico. Actas Dermosifiliogr. 2006;97:525–8.
- Cheng KC, Kim HJ, Jeffers LL. Lymphangiosarcoma (Stewart-Treves syndrome) in postmastectomy patients. J Hand Surg. 2000;25:1163-8.

- Aguiar Bujanda D, Camacho Galán R, Bastida Iñarrea J, Aguiar Morales J, Conde Martel A, Rivero Suárez P, et al. Angiosarcoma of the abdominal wall after dermolipectomy in a morbidly obese man. A rare form of presentation of Stewart-Treves syndrome. Eur J Dermatol. 2006;16:290–2.
- 9. Echenique-Elizondo M, Tuneu-Valls A, Zubizarreta J. Síndrome de Stewart Treves. Cir Esp. 2005;78:382-4.
- 10. Azurdia RM, Guerin DM, Verbov JL. Chronic lymphoedema and angiosarcoma. Clin Exp Dermatol. 1999;24:270–2.

M.T. Sánchez-Medina, a.* A. Acosta, J. Vilar, J. Fernández-Palacios

- ^a Servicio de Cirugía Plástica Estética y Reparadora, Hospital de Gran Canaria Dr. Negrín, Las Palmas de Gran Canaria, Spain
- ^b Servicio de Dermatología Médico-Quirúrgica y Venereología, Hospital de Gran Canaria Dr. Negrín, Las Palmas de Gran Canaria, Spain
- * Corresponding author.

 E-mail address: marisolsm_@hotmail.com
 (M.T. Sánchez-Medina).

Lymphangioma-Like Kaposi Sarcoma[☆]

Sarcoma de Kaposi a tipo linfangioma

To the Editor:

We report on a recent lesion in a 75-year-old woman who had been diagnosed with classic Kaposi sarcoma (KS) 8 years earlier, at which time she presented with plaques on the right thigh and right forearm (Fig. 1A) and no metastasis was detected. Findings from the initial biopsy of the forearm lesions were compatible with nodular KS. During the 8-year follow-up, the patient developed 7 recurrent skin tumors on the forearm and legs. Each tumor had the same clinical appearance in the form of plagues (Fig. 1B), and no systemic involvement was detected at any time. The lesions were treated with liposomal doxorubicin. Biopsies were taken from the forearm at each recurrence and histology continued to show findings consistent with nodular KS mixed with lymphangioma-like areas. These areas were comprised of irregularly-dilated ectatic vascular spaces in the reticular dermis that were lined by moderately atypical endothelial cells. These spaces were greater in number and size than normal lymphatic vessels (Fig. 2). Immunohistochemistry showed strong CD34 positivity. Endothelial cells lining the lymphangioma-like areas of the tumor were also positive on staining with human herpes virus type 8 (HHV-8) antibody (Fig. 2C) and the lymphatic endothelial marker podoplanin (D2-40) (Fig. 2D). Based on these findings, the patient was diagnosed with lymphangioma-like KS. Seven months after completing the most recent cycle of chemotherapy with doxorubicin, the patient presented with a serious recurrence consisting of localized, multinodular, ulcerated lesions on both legs but more severe on the right thigh; severe lymphedema was also noted (Fig. 1C). She was given radiotherapy, second-line chemotherapy with paclitaxel (taxol), and thorough local treatments. At the time of writing the lesions remained ulcerated and had not changed in size. The patient attended scheduled follow-up visits and did not show signs of systemic spread of disease.

Lymphangioma-like KS was first described in 1957 by Ronchese and Kern,¹ but the histologic characteristics of these tumors were not reported until the 1979 publication of Gange and Jones.² This tumor is a rare histopathologic variant comprising fewer than 5% of all KS cases and appearing among all KS epidemiological subtypes.³⁻⁵

Clinically, the presence of blistering vascular lesions has been described as a characteristic finding in lymphangiomalike KS, although such lesions may also appear in other more common KS presentations.¹⁻⁷

Histologically, and in contrast with classic KS, the lymphangioma-like variant does not normally have hemosiderin deposits. Red blood cells are found neither outside nor inside the vascular lumen, and spindle-shaped cells are scarce, contributing to the lymphangioma-like appearance of these lesions. As lymphangioma-like areas are typically found at points within a classic KS, the presence of classic KS areas would be an important factor to consider in the diagnosis. However, classic KS areas have been absent from some lymphangioma-like KSs, and the differential diagnosis with other benign and malignant vascular tumors is therefore considerably more complex and must include benign lymphangioma, spindle cell hemangioendothelioma, low-grade angiosarcoma, retiform hemangioendothelioma, and targetoid hemosiderotic

 [★] Please cite this article as: A. Agustí-Mejias, F. Messeguer,
 A. Pérez, V. Alegre de Miquel. Sarcoma de Kaposi a tipo linfangioma.

 Actas Dermosifiliogr. 2012;103:547-9.

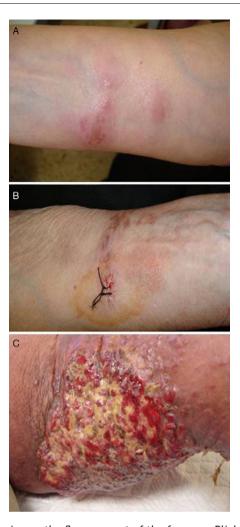

Figure 1 A, Initial presentation of the lesion on the flexor aspect of the forearm. Pliable, erythematous-violaceous plaques with poorly defined borders are shown. B, Lesion on the forearm during the fourth recurrence 3 years before development of the most recent lesion. This lesion is indurated and brownish, and the borders of the erythematous plaque are poorly defined. C, Lesion on the right thigh during the recurrence 6 months before the most recently developed lesion. The multinodular tumor is superficial and ulcerated and has a fleshy appearance.

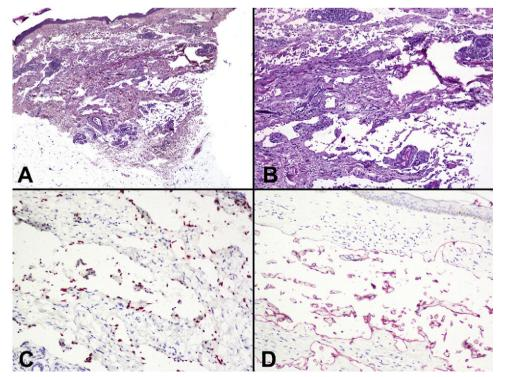

Figure 2 A, Poorly defined dermal tumor comprised of wide vascular spaces. Hematoxylin-eosin, original magnification $\times 10$. B, Dilated vascular lumen located among collagen bundles and lined by a flat endothelium with a benign appearance and without

hemangioma (hobnail hemangioma). ^{2,8,9} Immunohistochemistry with antibodies to HHV-8 plays an essential role in establishing the definitive diagnosis. ^{6,9,10}

The histogenesis of KS has been the subject of considerable debate; discussion centers on whether this disease is blood-borne or originates in the lymphatic endothelial cells. With regard to lymphangioma-like KS specifically, histologic findings suggest that it originates from lymphatic endothelial cells, as initially suggested by Gange and Jones.² This interpretation is consistent with recent immunohistochemical findings showing intense expression of several markers that are specific for the lymphatic endothelium; this was the pattern we saw in the neoplastic cells from our patient. It has been postulated that chronic lymphedema or a history of radiotherapy in the affected area could increase the risk of developing lymphangioma-like KS lesions. 1,5 Our patient had never received radiotherapy and did not present with chronic lymphedema. In addition, the lesion in which we detected the lymphangioma-like KS was located on the forearm, not on a lower limb as described in most cases of this type of KS.

This new case of lymphangioma-like KS involved a history of histologically classic KS with successive recurrences consisting of lesions with the same clinical appearance, but with histopathologic findings suggestive of lymphangioma. A detailed histologic study in combination with immunohistochemistry, such as staining for HHV-8 latent nuclear antigen, is essential for correctly diagnosing lymphangioma-like KS.

References

 Ronchese F, Kern AB. Lymphangioma-like tumors in Kaposi's sarcoma. AMA Arch Derm. 1957;75:418–27.

- Gange RW, Jones EW. Lymphangioma-like Kaposi's sarcoma. A report of three cases. Br J Dermatol. 1979;100:327–34.
- Cossu S, Satta R, Cottoni F, Massarelli G. Lymphangioma-like variant of Kaposi's sarcoma: clinicopathologic study of seven cases with review of the literature. Am J Dermatopathol. 1997;19:16–22.
- 4. Ramirez JA, Laskin WB, Guitart J. Lymphangioma-like Kaposi sarcoma. J Cutan Pathol. 2005;32:286–92.
- Davis DA, Scott DM. Lymphangioma-like Kaposi's sarcoma: etiology and literature review. J Am Acad Dermatol. 2000;43:123-7.
- Pantanowitz L, Duke WH. Lymphoedematous variants of Kaposi's sarcoma. J Eur Acad Dermatol Venereol. 2008;22:118–20.
- Borroni G, Brazzelli V, Vignoli GP, Gaviglio MR. Bullous lesions in Kaposi's sarcoma: case report. Am J Dermatopathol. 1997:19:379–83.
- Messeguer F, Sanmartín O, Martorell-Calatayud A, Nagore E, Requena C, Guillén-Barona C. Acquired progressive lymphangioma (benign lymphangioendothelioma). Actas Dermosifiliogr. 2010:101:792-7.
- 9. Requena L, Requena C. Histopathology of the more common viral skin infections. Actas Dermosifiliogr. 2010;101:201–16.
- 10. Courville P, Simon F, Le Pessot F, Tallet Y, Debab Y, Métayer J. Detection of HHV8 latent nuclear antigen by immunohistochemistry. A new tool for differentiating Kaposi's sarcoma from its mimics. Ann Pathol. 2002;22:267–76.
- A. Agustí-Mejias, a,* F. Messeguer, b A. Pérez, a
- V. Alegre de Miquel^a
- ^a Servicio de Dermatología, Hospital General Universitario de Valencia, Valencia, Spain
- ^b Servicio de Dermatología, Instituto Valenciano de Oncología, Valencia, Spain
- * Corresponding author.

E-mail address: annaagusti@comv.es (A. Agustí-Mejias).

Subungual Keratoacanthoma: The Importance of Distinguishing it From Subungual Squamous Cell Carcinoma*

Queratoacantoma digital distal: importancia del diagnóstico diferencial con el carcinoma escamoso subungueal

To the Editor:

Subungual keratoacanthoma is a rare, destructive variant of keratoacanthoma that seldom regresses spontaneously. It may involve the distal tissue under the nail or the proximal nail fold and sometimes also affects the underlying bone. Histopathology is similar to that of other solitary keratoacanthomas but the subungual form shows more pronounced dyskeratosis with little or no nuclear atypia.

We report the case of a 39-year-old Caucasian woman with no relevant past medical history who presented with a very painful hyperkeratotic nodular lesion under the distal portion of the nail of the fourth finger of her left hand; the lesion had grown rapidly during the previous month (Fig. 1). A radiograph of the left hand revealed an osteolytic lesion in the phalanx underlying the nodule. On the basis of these findings we carried out a complete excision of the lesion, adopting a conservative approach with regard to the underlying bone.

Histopathology using hematoxylin-eosin staining revealed epidermal hyperkeratosis, parakeratotic foci, and a

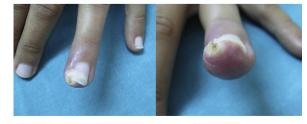

Figure 1 Nodular lesion in the distal subungual region of the fourth finger of the left hand.

^{*} Please cite this article as: A.J. González-Rodríguez, E.M. Gutiérrez-Paredes, E. Montesinos-Villaescusa, O. Burgués Gasión, E. Jordá-Cuevas. Queratoacantoma digital distal: importancia del diagnóstico diferencial con el carcinoma escamoso subungueal. Actas Dermosifiliogr. 2012;103:549-51.