

# CASE REPORT

# Tinea Capitis in Elderly Women: A Report of 4 Cases $^{\star}$

L. Morell,\* M.J. Fuente, A. Boada, J.M. Carrascosa, C. Ferrándiz

Servicio de Dermatología, Hospital Universitari Germans Trias i Pujol, Badalona, (Barcelona), Spain



\* Please cite this article as: Morell L, et al. *Tinea capitis* en mujeres de edad avanzada: descripción de 4 caso. Actas Dermosifiliogr.2012;103:144-148.

\* Corresponding author.

E-mail address: laiamorell@hotmail.com (L. Morell).

# Introduction

Tinea capitis was thought to be found almost exclusively in children<sup>1-4</sup> and most commonly caused by *Microsporum audouinii* or *Microsporum* canis.<sup>2-7</sup> In recent years, however, the epidemiological profile of the disease has changed in

1578-2190/\$ - see front matter  $\ensuremath{\mathbb{C}}$  2010 Elsevier España, S.L. and AEDV. All rights reserved.

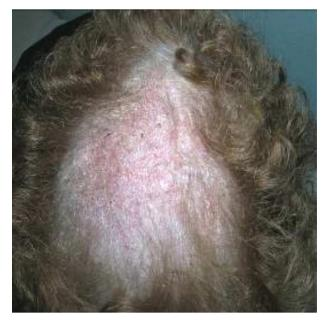

Figure 1 Case 1. Alopecic plaque with desquamation 3 months after onset.

terms of both incidence and causative agents, and its prevalence has increased in adult patients, especially elderly women.<sup>3-7</sup> In order to correctly diagnose and manage tinea capitis, physicians need to be familiar with the clinical signs of the disease in elderly patients, as well as the therapeutic responses seen in this age group.

We present 4 cases of tinea capitis in elderly women with atypical clinical manifestations and pathogens (Table 1). All 4 cases were diagnosed in the dermatology department of our hospital in the past 6 months.

## **Case Descriptions**

#### **Case Description 1**

The patient was a 71-year-old woman who presented with hair loss and pruritic lesions on her back and scalp. The symptoms had first appeared 3 months earlier. The patient had been diagnosed with eczema and had received treatment with topical corticosteroids for several months. The pruritus had decreased slightly, but the alopecia had progressively worsened. The patient had not been in contact with animals. Physical examination revealed a scaly, erythematous annular plaque covering the neck and the upper third of the back. A large alopecic plaque with abundant whitish desquamation was present on the scalp (Fig. 1), and hair fell out easily with traction. Skin-scale and hair samples were collected for direct microscopic examination using the potassium hydroxide technique, which revealed hyphae, and for culture, which was positive for Trichophyton tonsurans. Oral treatment with itraconazole (200 mg/day) resulted in marked improvement in the lesions at 1 month. After that, however, improvement slowed, despite the fact that the patient reported taking the drugs correctly. Clinical symptoms persisted and cultures were still positive 7 months

Summary of the 4 clinical cases.

Table 1

Complete remission Complete remission Complete remission Remission (5 weeks) **Clinical Course** (16 weeks) (6 weeks) (8 weeks) Itraconazole (3 erbinafine (1 traconazole traconazole **Ferbinafine** Treatment months), nonth) growth on the back of Erythematous plaque with alopecia on the pustules and crusts desquamation, and cranial vertex with **Clinical Findings** alopecic tumoral Annular plaque, Hyperkeratotic Hyperkeratotic plaque with suppuration the head alopecia nentagrophytes Trichophyton rubrum Trichophyton **Frichophyton** Trichophyton tonsurans consurans Culture Diagnosis, Delay in 1.5 ê m m Prior Diagnosis Bacterial infection Eczema Eczema None 3ack, neck, and scalp Scalp Scalp Scalp Site DM: diabetes mellitus; HT: hypertension. None of interest None of None of interest interest History 노 DŇ, Age 7 69 2 65 Case No. 2 m

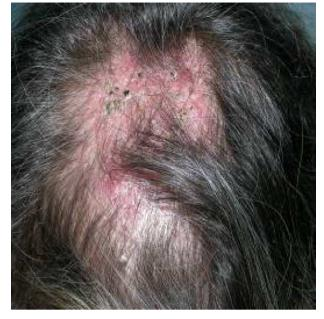

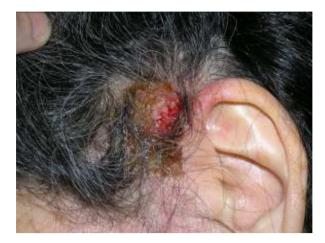

Figure 3 Case 4. Inflammatory, crusted plaque on the patient's scalp. Fungal culture was positive for *Trichophyton mentagrophytes*.

scarring alopecia but no signs of inflammation, desquamation, or traction hair loss.

# **Figure 2** Case 2. Erythematous, alopecic plaque with crusts and pustules on the cranial vertex. Fungal culture was positive for *Trichophyton rubrum*.

after the start of treatment. The treatment was therefore changed to oral terbinafine (250 mg/day), which resulted in complete resolution within 1 month.

## **Case Description 2**

The patient was a 65-year-old woman who presented with slightly pruritic scalp lesions that had appeared 3 months earlier. During the preceding 3 months, she had received treatment with topical corticosteroids, antibiotics, and ciclopirox olamine shampoo, but her condition had not improved. The patient had not been in contact with animals or with people who had similar lesions. Physical examination revealed an erythematous, partially alopecic plaque on the cranial vertex characterized by superficial crusts and pustules (Fig. 2). Histopathologic examination of the biopsy specimen revealed clear evidence of folliculitis and a granulomatous foreign-body reaction. The bacterial culture was negative and Trichophyton rubrum colonies were isolated in the fungal culture. Oral treatment with itraconazole (200 mg/day) was initiated and the clinical and microbiologic symptoms resolved completely after 6 weeks.

#### **Case Description 3**

The patient was a 69-year-old woman who presented with a crusted tumoral growth on her scalp that had appeared 6 weeks earlier. She had received no prior topical or systemic treatment. Physical examination revealed a crusted lesion on the back of the head. The crust concealed fleshy exophytic granulation tissue. Fungal culture was positive for T tonsurans. Eight weeks after oral treatment with terbinafine (250 mg/day) was initiated, there was still some evidence of

#### **Case Description 4**

The patient was a 72-year-old woman who presented with a 3-week history of 2 crusted, inflammatory lesions on her scalp. She had completed a 3-day treatment with topical corticosteroids and oral cloxacillin. The perilesional erythema had resolved but the rest of the lesion had not improved. The patient had no fever or other symptoms. Physical examination revealed one crusted lesion on the left parietal-temporal region of the scalp (Fig. 3) and another on the forehead. The crust was removed from the lesion on the forehead, revealing an eroded surface with suppuration at various points. Regional lymph nodes were enlarged and palpable.

Although an initial biopsy showed nonspecific changes, a second histologic study revealed the presence of mixed dermal infiltration with numerous eosinophils, as well as spores and filaments inside the follicles. These findings, together with positive culture results, allowed us to establish a diagnosis of *Trichophyton mentagrophytes* infection. Oral treatment with itraconazole (200 mg/day) was initiated. The symptoms improved slowly, resolving completely within 35 days of the start of treatment.

#### **Discussion**

This case series shows that scalp ringworm in elderly patients is relatively common and often presents with atypical clinical characteristics. Low clinical suspicion can lead to inappropriate empiric treatments that delay diagnosis and complicate the therapeutic response. Tinea capitis is usually seen in children between the ages of 3 and 7.<sup>1</sup> Although the disease was once thought to be rare in adulthood, a growing number of authors have reported an increase in tinea capitis among adults, particularly menopausal and elderly women.<sup>2–6</sup>

Factors that may favor the development of the disease at this age include hormonal changes, the use of certain haircare products, and using the services of hair salons, which can be a source of infection.<sup>6,7</sup>

In most of the cases that have been reported, including our own case series, diagnosis was delayed.<sup>5</sup> This delay is probably due to both the rarity of this infection in adults and its atypical clinical manifestations, which can be confused with inflammatory processes such as seborrheic dermatitis or psoriasis. Atypical manifestations seem to be more common in patients infected with T tonsurans (as in 2 of our cases), who often present either diffuse desquamation with mild alopecia and lesions suggestive of seborrheic dermatitis or pustular inflammatory lesions and associated regional lymphadenopathy, a clinical picture that can lead to an incorrect diagnosis of bacterial infection.<sup>4,5,8,9</sup> Although *M* canis remains the most common causative agent of tinea capitis in southern Europe, with a prevalence greater than 80%,<sup>3</sup> the epidemiology of these infections has changed considerably in recent years. A growing number of cases have been attributed to the following species: T mentagrophytes, Trichophyton verrucosum, T tonsurans, 3,10,11 and T rubrum. 10 Specifically in Barcelona, T mentagrophytes<sup>12</sup> has been highly prevalent, whereas T tonsurans is the species most frequently isolated in the United States, the United Kingdom, and Canada. 3,13,14

These changes are attributable to many factors, in particular the rise of travel to endemic areas and the migratory flows from the Southern to the Northern hemisphere. In addition to facilitating contagion, migration has also helped to spread species endemic to Africa and Asia-generally anthropophilic fungi-to urban areas in Europe, especially neighborhoods where immigrants make up a high percentage of the population.<sup>10,11,14</sup> In keeping with what seems to be the current trend for this disease, the species found in our 4 patients-all city dwellers-were anthropophilic.

It should be noted that fungal culture was essential to either confirming the clinical suspicion or redirecting the diagnosis in all 4 cases. Fungal culture should therefore be used routinely in cases of desquamative conditions of the scalp that involve pruritus or an inflammatory appearance, especially in elderly patients whose symptoms do not respond satisfactorily to the prescribed treatment. It should also be emphasized that patients with fungal infections of the skin are often referred to a specialist–as 3 of the patients in this series were–after receiving treatment with topical corticosteroids, which mask the clinical presentation and further modify the patient's response, or with azole shampoos, which do not resolve the process but can affect the sensitivity of diagnostic tests.

The diversity of the treatments prescribed in this series can be explained by the preferences of the various physicians caring for the different patients. Although griseofulvin remains, for some authors, the treatment of choice for scalp ringworm in children and adults, both terbinafine and itraconazole are considered acceptable alternatives (the latter in particular for cases caused by fungi of the genus *Trichophyton*).

It should be noted that the disease's apparent resistance to itraconazole-a drug considered effective against tinea capitis-in the case of the first patient may be associated with failure to follow the prescribed regimen strictly. Moreover, in most of the cases in the literature reporting a good response, the dose recommended is 200 mg/day, although some authors recommend a dose of 5 mg/kg/day. The recommended dose in the first patient in this series would therefore be between 300 and 400 mg/day as the patient weighed approximately 65 kg. No resistance to itraconazole has been reported in cases of scalp ringworm caused by *T tonsurans*. Itraconazole resistance has been reported, however, in cases caused by *T mentagrophytes* (in Latin America), and cases caused by *T tonsurans* have shown resistance to fluconazole.<sup>15-18</sup>

In conclusion, the differential diagnosis of any scaly and/or inflammatory skin condition in elderly patients, including those with alopecia, should include tinea capitis, and fungal cultures should be performed routinely in cases of suboptimal response to anti-inflammatory treatments.

# **Conflict of Interest**

The authors have no conflict of interest to declare.

#### References

- Verna S, Heffernan MP. Micosis superficiales: dermatofitosis, onicomicosis, tiña negra y piedra. In: Wolff K, Goldsmith LA, Katz FI, Gilchrest BA, Paller AS, Leffell DJ, editors. Fitzpatrick's Dermatología en Medicina General. 7<sup>th</sup> ed. New York: McGraw Hill; 2008. p. 1807–21.
- Higgins EM, Fuller LC, Smith CH. Guidelines for the management of tinea capitis. British Association of Dermatologists. Br J Dermatol. 2000;143:53–8.
- Ginter-Hanselmayer G, Weger W, Ilkit M, Smolle J. Epidemiology of tinea capitis in Europe: current state and changing patterns. Mycoses. 2007;50:6–13.
- Havlickova B, Czaika VA, Friedrich M. Epidemiological trends in skin mycoses worldwide. Mycoses. 2008;51:2–15.
- 5. Fuller LC. Changing face of tinea capitis in Europe. Curr Opin Infect Dis. 2009;22:115–8.
- 6. Rebollo N, López-Bárcenas AP, Arenas R. Tiña de la cabeza. Actas Dermosifiliogr. 2008;99:91–100.
- 7. Hay RJ, Robles W, Midgley G, Moore MK. Tinea capitis in Europe: new perspective on an old problem. JEADV. 2001;15:229–33.
- Morán D, Tarango-Martínez VM, González LA, Mayorga J. Tiña de la cabeza en un adulto. A propósito de un caso. Rev Iberoam Micol. 2005;22:54–6.
- Moreno-Giménez JC. Nuevos aspectos clínicos de las dermatomicosis. Rev Iberoam Micol. 1999;16:S22-5.
- Takwale A, Agarwal S, Holmes SC, Berth-Jones J. Tinea capitis in two elderly women: transmission at the hairdresser. Br J Dermatol. 2001;144:898–900.
- 11. Vozza A, Fiorentini E, Tripodi Cutri F, Di Girolamo F, Satriano RA. Tinea capitis in two young women: possible favouring role of hair styling products. JEADV. 2001;15:375–6.
- 12. Pandya AG. Seborrheic dermatitis or tinea capitis: don't be fooled. Int J Dermatol. 1998;11:827–8.
- 13. Babel DE, Baughman SA. Evaluation of the adult carrier state in juvenile tinea capitis caused by *Trichophyton tonsurans*. J Am Acad Dermatol. 1989;21:1209–12.
- 14. Triviño-Duran L, Torres-Rodríguez JM, Martínez-Roig A, Cortina C, Belver V, Pérez-Gonzélez M, et al. Prevalence of

tinea capitis and tinea pedis in Barcelona schoolchildren. Pediatr Infect Dis J. 2005;24:137-41.

- 15. Kakourou T, Uksal U, European Society for Pediatric Dermatology. Guidelines for the management of tinea capitis in children. Pediatr Dermatol. 2010;27:226–8.
- Del Palacio A, Garau M, Tena D, Sánchez G. Tratamiento antifúngico: últimos avances en dermatología. Rev Iberoam Micol. 1999;16:86–91.
- Korting HC, Schöllmann C. The significance of itraconazole for treatment of fungal infections of skin, nails and mucous membranes. J Dtsch Dermatol Ges. 2009;7:11–20.
- Méndez-Tovar LJ, Manzano-Gayosso P, Velásquez-Hernández V, Millan-Chiu B, Hernández-Hernández F, Mondragón-González R, et al. Resistance to azolic compounds in clinical *Trichophyton* spp. strains. Rev Iberoam Micol. 2007;24: 320-2.