

CONTROVERSIES IN DERMATOLOGY

I. Sánchez-Carpintero,^{a,*} R. Ruiz-Rodriguez,^a J.C. López-Gutiérrez^b

^a Servicio de Dermatología, Clínica Ruber, Madrid, Spain ^b Servicio de Cirugía Pediátrica, Hospital Infantil La Paz, Madrid, Spain

Received 22 January 2011; accepted 11 May 2011

KEYWORDS

Hemangioma; Angioma; Vascular tumor; Propranolol; β-blockers; Adverse events

PALABRAS CLAVE

Hemangioma; Angioma; Tumor vascular; Propranolol; β-bloqueante; Efectos secundarios Abstract The therapeutic arsenal for hemangiomas in early childhood can now be considered to include oral β -blockers, mainly propranolol. These drugs are thought to act as vasoconstrictors, regulating angiogenic pathways and inducing apoptosis of vascular endothelial cells. Although infantile hemangioma is not among the approved indications for β -blockers, many specialized clinics will prescribe propranolol before resorting to corticosteroids. A dosage of 2 mg/kg/d, is usually employed with a dosing interval of 8 hours. Propranolol is safe, causing few side effects, although cases of hypoglycemia, hypotension, diarrhea, reflux, cold hands and feet, bronchospasm, and hyperkalemia have been described. Generally, these adverse effects have not had serious consequences. Prescription in PHACE syndrome is controversial. In all cases, a cardiologist should assess the patient before treatment begins, blood pressure should be monitored, and pediatric follow-up should be scheduled. This review covers our current understanding of the indications, clinical response, and adverse effects of propranolol, a drug has revolutionized our attitude toward infantile hemangioma and the way we approach therapy. Clinical trials under way are also reviewed.

© 2011 Elsevier España, S.L. and AEDV. All rights reserved.

Propranolol en hemangiomas infantiles: eficacia clínica, riesgos y recomendaciones

Resumen Los ß-bloqueantes orales -principalmente el propranolol- se consideran una opción más en el tratamiento de los hemangiomas infantiles. Se ha sugerido que pueden actuar a través del efecto vasoconstrictor, mediante la regulación de las vías implicadas en la angiogénesis y ocasionando apoptosis de las células endoteliales. Aunque su uso no está aprobado para esta indicación, en muchos centros se indican antes que los corticoides. La dosis más empleada es 2 mg/kg/día repartida cada 8 h. Es un fármaco seguro con escasos efectos secundarios. Se ha descrito hipoglucemia, hipotensión, diarrea, reflujo, frialdad de manos y pies,

^{*} Please cite this article as: Sánchez-Carpintero I, et al. Propranolol en hemangiomas infantiles: eficacia clínica, riesgos y recomendaciones. Actas Dermosifiliogr. 2011;102:766-779.

^{*} Corresponding author.

E-mail address: ignacio@ricardoruiz.es (I. Sánchez-Carpintero).

^{1578-2190/\$ -} see front matter © 2011 Elsevier España, S.L. and AEDV. All rights reserved.



broncoespasmo e hiperpotasemia, generalmente sin repercusiones graves. Su indicación en el síndrome de PHACES es controvertida. Antes de iniciar el tratamiento se recomienda en todos los casos la realización de una evaluación cardiológica, la determinación de la presión arterial y el seguimiento pediátrico. En esta revisión se evalúan los conocimientos actuales sobre las indicaciones, la respuesta clínica, los efectos secundarios y los ensayos clínicos en curso de esta modalidad terapéutica que ha revolucionado la visión y el abordaje de los hemangiomas infantiles.

© 2011 Elsevier España, S.L. y AEDV. Todos los derechos reservados.

Introduction

Hemangiomas of infancy are benign vascular tumors that develop in 3 phases: in the first, the tumor proliferates, the second is a rest phase, and the third is marked by tumor involution. The unanimous opinion is that these hemangiomas should be treated in the proliferative phase under the following circumstances: vision is affected or might be. visceral organ involvement may become life-threatening, rapid growth leads to anatomical distortion that may resolve only partially and leave sequelae, an airway is affected, and the tumor is causing congestive heart failure.^{1,2} Although a wait-and-see approach to uncomplicated infantile hemangiomas persists, an interest in more active management has begun to emerge. A passive attitude might be justified by the benign nature of these tumors and their tendency to resolve spontaneously, but many patients still require intervention at the end of the period of involution if the tumor has not completely disappeared. The difficulty of predicting how long involution will take and how complete it will be justifies taking a more active approach to starting treatment at an early age.³

Treatment should be decided on the basis of individual circumstances, such as the size and location of the tumor, complications, the phase at the time of evaluation, the involvement of other organs, and psychological factors. Here we will discuss the novel and highly promising use of β -blockers to treat hemangiomas of infancy. Propranolol is proving very effective in this setting and its use is therefore growing. As a result, surgical intervention is usually needed only when involution has been incomplete and removal of residual tissue or other corrective measures are required.

Corticosteroids or β-Blockers?

Oral corticosteroids have been the drugs of choice for treating complicated hemangiomas of infancy to date,⁴ but oral β -blockers, which lead to better overall outcomes with few adverse effects, will probably overtake them in the near future. Although some practice guidelines still emphasize corticosteroids for first-line therapy, few of the major referral centers currently prescribe corticosteroids before propranolol. Our protocol has specified β -blockers as first choice for the last 2 years.

Accumulated clinical experience suggests that segmental hemangiomas (Fig. 1) respond better to propranolol than to oral corticosteroids; this is the reason we recommend propranolol as the first-line treatment. In focal hemangiomas (Fig. 2) outcome differences may be less pronounced; corticosteroid treatment can therefore still be considered, especially if the drug is to be injected directly into the tumor. Topical corticosteroids, such as 0.05% clobetasol propionate, have proven effective in small, superficial

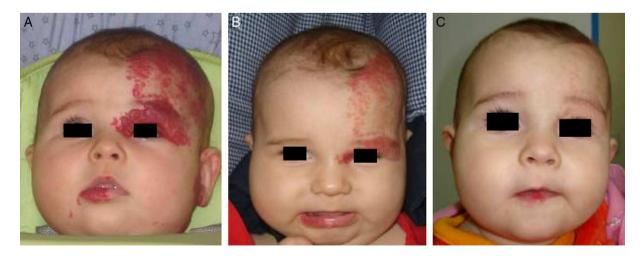

Figure 1 A, Segmental hemangioma in a 3-month old. B, Marked response after 3 months of treatment with propranolol (2 mg/kg/d). C, At 9 months, when treatment ended, the hemangioma had practically disappeared and there were no sequelae.

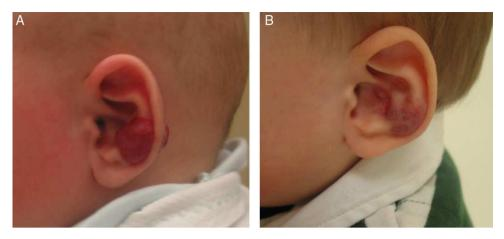

Figure 2 A, Four-month-old boy with a focal hemangioma on the auricle. B, After treatment with 2 mg/kg/d of oral propranolol, resolution was nearly complete after 4 months.

hemangiomas of infancy.⁵ It therefore seems more reasonable to prescribe topical clobetasol in such cases rather than propranolol, although topical β -blockers such as timolol can also be considered.

The treatment of hemangiomas of infancy has changed dramatically as a result of numerous reports of tumors that respond to propranolol after failing to respond to corticosteroids.⁶ With increased first-line use of βblockers, it will soon be impossible to know whether the hemangiomas so-treated might also have responded to corticosteroids. Two valuable clinical trials are currently comparing these treatments, however⁷: one trial calls for prescribing corticosteroids versus propranolol and the other a combination of a corticosteroid plus either propranolol or placebo (Table 1). Oral corticosteroid-treated patients who later also take propranolol, while being weaned from the corticosteroids, respond satisfactorily, similarly to those who receive propranolol alone. Combined treatment, therefore, does not seem to make much sense

Another interesting new aspect of propranolol therapy is the response of hemangiomas during the involutional phase in children aged 2 or 3 years.⁸⁻¹⁰ Propranolol is effective in this phase whereas corticosteroids only act during the proliferative phase. Response is less marked with delayed treatment and is absent in some cases, but experience suggests that trying treatment for at least 3 months is reasonable in many cases in which tumor involution is incomplete or slow.

β-Blockers

 β -Blockers antagonize the β -adrenergic pathway, blocking receptors in such organs as the heart, the pancreas, and the liver, as well as in peripheral blood vessels and bronchi. Some of these drugs (oxprenolol, pindolol, acebutolol, celiprolol) have intrinsic sympathomimetic activity, defined by an ability to both stimulate and block adrenergic receptors; thus, there is less risk of effects such as bradycardia and cold in the lower extremities. β -Blockers can also be grouped as

cardioselective or not, or as lipophilic versus hydrophilic. Hydrosoluble agents (eg, atenolol, celiprolol, nadolol, and sotalol) penetrate brain tissue to a lesser degree and cause fewer sleep disorders. Propranolol is a noncardioselective β -blocker.

Relatively short-acting β -blockers are taken 2 or 3 times daily, while others—such as atenolol, bisoprolol, carvedilol, and nadolol—can be taken in a single daily dose. Oral propranolol is fully absorbed, reaching maximum plasma concentration 1 or 2 hours after intake on an empty stomach. Up to 90% of the drug is metabolized in the liver and the mean half-life is 3 to 6 hours. The recommended dosing schedule is every 8 hours. Propranolol is distributed rapidly throughout the tissues, reaching high concentrations in the lungs, liver, kidneys, brain, and heart. Protein binding is 80% to 95%.

The principal indications for propranolol are hypertension, angina, acute myocardial infarct, certain arrhythmias, heart failure and hyperthyroidism, but it is also used to alleviate anxiety, to treat glaucoma, and to prevent migraine. Given that infantile hemangioma is not yet listed as an approved use of propranolol in the summary of product characteristics, its prescription must be carefully explained to families and their written informed consent obtained.

β-Blockers and Hemangiomas of Infancy

 β -blockers (mainly propranolol) joined the therapeutic arsenal as soon as their effectiveness in hemangiomas of infancy was first reported in 2008.¹¹ In most treatment centers they are considered the first line of therapy for this skin tumor even in the absence of official approval. The first report of use was in a series of 11 patients whose hemangiomas responded remarkably well to the drug,¹¹ and that success was subsequently confirmed by publications of new case series and reports of single cases. Only hemangiomas of infancy seem to respond to propranolol (Fig. 3). Lack of response has been observed in congenital hemangiomas and tufted angiomas (J.C.L.-G., unpublished Table 1 Current Clinical Trials to Test β -Blocker Treatment for Hemangiomas of Infancy.

Original Title	Objectives and Study Design
Double Blind, Randomised, Placebo-Controlled Study of Propranolol in Infantile Capillary Hemangiomas	- To determine the efficacy of 1 mo of treatment with propranolol (3mg/kg/d for 15 d, then 4 mg/kg/d for 15 days) vs placebo in infants <4 mo old for whom treatment is not imperative
Propranolol Versus Prednisolone for Treatment of Symptomatic Hemangiomas	- Oral propranolol 0.5 mg/kg, 4 times/d, for 4-6 mo
Propranolol vs Prednisolone for Infant Hemangiomas—A Clinical and Molecular Study	- Oral prednisolone, 1 mg/kg twice daily, 4-6 mo
Nadolol for Proliferating Infantile Hemangiomas: A Prospective Open Label Study With a Historical Control	 Oral nadolol, 0.5 mg/kg/d, taken in 2 fractions Weekly dose increases (0.5 mg/kg/d) if blood pressure and heart rate are acceptable, up to 2 mg/kg/d
Open-label, Uncontrolled Study of the Off Label Use of Propranolol for Infancy Hemangiomas to Identify Side Effects	 Initial treatment with 1 mg/kg/d of propranolol, increased after 24 h or longer if 3 sequential doses have been well tolerated without bradycardia or other adverse events Propranolol treatment of complicated hemangiomas vs physical treatment (cryotherapy or laser therapy) in a comparison group of 16 patients Propranolol 2 mg/kg/d in 3 fractions with or without concomitant therapy (surgery, laser therapy)
Topical Timolol 0.5% Solution for Proliferating Infantile Hemangiomas: A Prospective Double Blinded Placebo Controlled Study	- Topical 0.5% timolol in aqueous solution (2-3 drops) twice daily
A Comparative Study of the Use of Beta Blocker and Oral Corticosteroid in the Treatment of Proliferative and Involuting Cutaneous Infantile Hemangioma	 Oral propranolol, 2 mg/kg/d in 2 fractions for 60 d Oral prednisone, 2 mg/kg/d, in 2 fractions for 60 d
Corticosteroids With Placebo Versus Corticosteroids With Propranolol Treatment of Infantile Hemangiomas	 Oral prednisolone, 1-2 mg/kg/d for 7 days followed by slow dosage reduction until withdrawal of treatment after 3 wk (2 mo of treatment in total), with placebo Oral prednisolone, 1-2 mg/kg/d for 7 d followed by slow dosage reduction until withdrawal of treatment after 3 wk (2 mo of treatment in total), with oral propranolol, 2 mg/kg/d
A Randomised, Controlled, Multidose, Multicentre, Adaptive Phase II/III Study in Infants With Proliferating Infantile Hemangiomas (IHs) Requiring Systemic Therapy to Compare 4 Regimens of Propranolol (1 or 3 mg/kg/day for 3 or 6	- Oral propranolol, 1 or 3 mg/kg/d for 3 or 6 mo

Months) to Placebo (Double Blind)

Source: http://clinicaltrials.gov/ 7

observations), as well as in other vascular lesions, such as pyogenic granuloma, which are negative on GLUT-1 staining. $^{10}\,$

Mechanism of Action

The ultimate mechanism of action of β -blockers in this setting has not been determined, but 3 possibilities have been suggested¹²: *a*) there may be a vasoconstrictive effect, reflected in the change in coloring; *b*) the expression of proangiogenic genes may be downregulated via reduced activity of the Raf-mitogen-activated protein kinase pathway (reducing the expression of factors such as vascular endothelial growth factor and basic fibroblast growth factor)¹³; and *c*) endothelial cell apoptosis may be induced.¹⁴

Current research seems to suggest that hemangiomas of infancy and retinopathy of prematurity share mechanisms involving a key role for vascular endothelial growth factor.¹⁵ The proposed use of β -blockers for retinopathy of prematurity¹⁶ is based on observations in an oxygen-induced animal model of the condition, in which topical timolol has been shown to prevent retinopathy in 40% of the cases and to mitigate its severity in remaining cases. Our need for a better understanding of the pathogenesis of this disease and its response to β -blockers has opened a new line of investigation that will also help us understand the mechanism that underlies their effect in hemangiomas of infancy.

Adverse Events

 β -blockers slow heart rate and depress myocardial activity and are therefore contraindicated in patients diagnosed with second- or third-degree heart block. They should also be avoided in progressive or unstable heart failure, severe

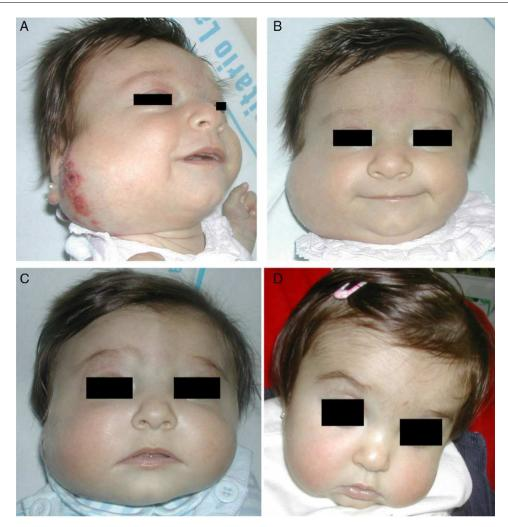

Figure 3 A, A 6-month-old girl with a parotid hemangioma. B-D, The response to propranolol (2 mg/kg/d) was rapid after 2, 3, and 5 months, respectively.

bradycardia, hypotension, sinus node diseases, and cardiogenic shock. These drugs can trigger an asthma crisis and prescription to asthmatics or in situations of bronchospasm should be avoided. Other effects that might appear are severe hypotension, bradycardia and congestive heart disease, digestive system disorders, shortness of breath, fatigue, sleep disorders (such as nightmares or insomnia), paresthesia, nausea and dizziness, depression and other psychological disorders, purpura, thrombocytopenia, hallucinations, exacerbation of psoriasis and alopecia, fatigue, and cold extremities. These drugs can also impair glucose tolerance and interfere with the metabolic and vegetative response to hypoglycemia. Other adverse effects that are the consequence of peripheral vasoconstriction are intermittent claudication and Raynaud syndrome. The frequency of many of these effects can be diminished by using selective β_1 -blockers.

Generally speaking, oral propranolol is safe in children and associated with few adverse events¹⁷; therapy needs to be withdrawn only rarely. Although unforeseen long-term side effects might still develop, we must remember that propranolol is a drug that has been used for some 50 years and has proven safe in children as well as in adults.^{18,19} We note, therefore, that the possible side effects of propranolol are currently being contrasted with those of oral corticosteroids. What tests do we order before prescribing oral corticosteroids for these patients? We do not check hypothalamic-adrenal functioning, nor do we monitor the immune system or check blood pressure systematically. Why should infants who are candidates for propranolol therapy be admitted to hospital and an echocardiogram ordered, blood pressure checked, and blood sugar determined? Propranolol toxicity is unquestionably mild: by mistake, a patient in our hospital ingested a dose that was 10-fold higher than prescribed for 3 days and developed only moderate hypotension. In contrast, oral corticosteroid therapy has been linked to a patient's death,²⁰ and in our hospital we witnessed a death due to cryptococcal infection secondary to the immunodepressive effects of 9 months of corticosteroid therapy to treat a segmental hemangioma (J.C.L.-G., unpublished observations). Should such a death occur in relation to propranolol treatment, it would probably be the subject of a lead article in a high-impact journal. However, we do take heed of a recent commentary recalling the initial enthusiasm for interferon, a

drug that is hardly prescribed now because of irreversible neurologic effects; propranolol use might still have a similar history.²¹

Few serious adverse events in infants treated with propanolol for hemangioma have been reported. Three patients developed severe hypoglycemia (associated with hypothermia in 2 infants).²² Cases of bradycardia and hypoglycemia²¹ or hypoglycemia alone²³ have also been reported. In another case, an infant with multiple hepatic and cutaneous hemangiomas, without brain involvement, had a seizure caused by hypoglycemia.²⁴ Hypoglycemia is known to be more common in the neonatal period and therefore its development must be watched for, but it does not seem to be dependent on propranolol dose as it has been reported in patients on low-dose regimens of 1 to 2 mg/kg/d.²² Likewise, hypoglycemia does not seem to be a complication that develops on initiating treatment, as it has been detected in patients after as long as 9 months on propranolol. Although long periods of fasting have been blamed for hypoglycemia, a clear association has not been established: low blood sugar has been known to appear only 2 to 3 hours after a meal. Therefore, parents have been warned to avoid long periods of fasting, although frequent feeding does not seem to offer an infallible safeguard against this complication. It also does not seem to help to avoid dose increases at the start of therapy or to take propranolol in 2 or 3 fractions of the daily dose. Given the uncertainties surrounding propranolol use, we must wonder if it is really necessary to closely monitor these infants, even hospitalizing them for 48 hours as some protocols have recommended. It seems more reasonable to educate parents to recognize the early signs of hypoglycemia (eg, sweating, trembling, tachycardia, hunger) and late manifestations (eg, excessive sleeping, lethargy, apneic episodes, seizures, poor appetite, loss of consciousness, and hypothermia).

Diarrhea and reflux have also been described among the side effects of β -blockers. Diarrhea has only been reported in 3 infants treated for hemangiomas at twice-daily doses of 1 mg/kg²⁵ and in 3 other infants in a series of 17 with periocular hemangiomas.⁹ Diarrhea may also be caused by the excipient used in certain preparations of the drug in maltitol-containing suspensions (the case of Syprol in the United Kingdom).²⁵ Allergic reactions are rare and may also be related to a compound in the excipient. Reflux has been described in around 10% of cases in a series of 30 patients.²⁶ Parents also report cold hands and feet. More worrying would be the possibility of hyperkalemia, which was recently described in 4-month-old girl under treatment for a hemangioma of the abdominal wall.²⁷ High potassium concentrations were attributed in that case to massive lysis of hemangioma cells and impaired cell uptake of potassium due to the effect of the β -blocker.

Caries developed in incisors after administration of propranolol to a 10-month-old with a hemangioma on the lip.²⁸ This complication might also be due to the excipient, which contained sucrose, or it may derive from reduced salivation, a consequence of adrenergic antagonism. Finally, excessive sleepiness was reported in around 27% of patients in a series of 30.²⁶

Numerous publications report that propranolol is safe in these young patients, with no reports of death or serious complications,²⁹ even in premature infants being treated for other conditions.^{30,31} Also supporting safety is the lack of any reports of serious complications when β -blockers have been used to treat hemangiomas of infancy.

What Dose Regimen Is Right and How Long Should Treatment Last?

Dose regimens have varied from series to series. Most have called for 1 to 3 mg/kg/d of propranolol divided into 3 doses.^{6,32} We found a single report of using dose increments until 2 mg/kg/d was reached in 2 patients, who took the drug twice a day and experienced no adverse effects such as hypoglycemia.³³ Propranolol is usually taken orally; because a formulation appropriate for use in hemangioma of infancy is not vet available commercially, a solution in syrup is prepared. One report described injecting the drug intravenously for the first 5 days of treatment in 1 infant.³⁴ Thus, no dosing regimen, including duration and monitoring periods, has yet been defined. We have observed no differences in clinical response with dosages of either 2 or 3 mg/kg/d, and have elected to begin with the 2-mg daily amount in a 3-dose regimen and maintain it if the clinical response is good. Experience thus far does not suggest that the rate of adverse effects rises when the initial dosage is 2 mg/kg/d in comparison with a regimen of gradual increases building up to that level.

Regrowth sometimes occurs if treatment is withdrawn when the tumor is still in the proliferative phase.³⁵ Propranolol can be restarted in these cases and the outcome is usually good,³⁶ but the general recommendation is to maintain treatment until the proliferative phase has ended or until 12 months of age.³² Hemangiomas of infancy do not seem to disappear completely under propranolol treatment; however, the areas of telangiectasis that often remain can be eliminated later by pulsed dye laser treatment (Fig. 4). Experience with other β -blockers, such as acebutolol or nadolol, is more limited.³⁷ In our dermatology department therapy is maintained until the age of 8 to 10 months or longer if the tumor continues to respond to treatment.

The sudden withdrawal of propanolol in angina pectoris can trigger or aggravate the angina and cardiac arrhythmia and even lead to acute myocardial infarction. In hemangioma of infancy, gradual weaning does not seem to be necessary, although some hospitals do include a period of dose reductions,^{6,34} theoretically minimizing the risk of a hyperadrenergic response. Some authors propose halving the dose for 2 weeks and then halving it again for 2 more weeks before stopping treatment entirely.⁶ Although propranolol is routinely withdrawn without a weaning period and without adverse effects, it seems prudent to advise gradual reduction so as to watch for regrowth and avoid any unforeseen problems. As tumor rebound occurs gradually, it is easy to decide to restart treatment in time.

Monitoring

No consensus has developed on how to monitor infants on propranolol. Nor do we know that monitoring is strictly

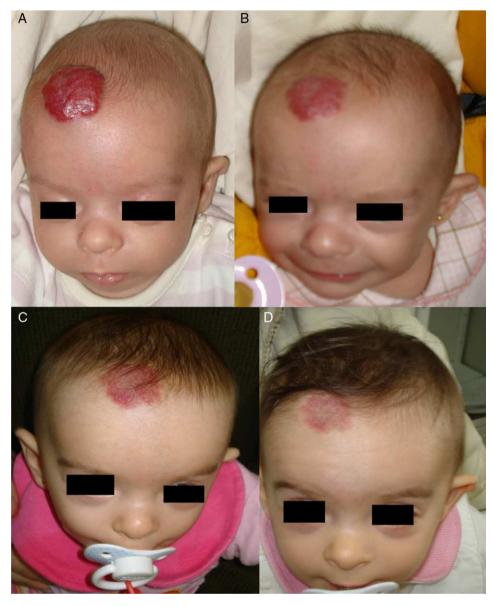

Figure 4 A, A 7-month-old boy with a scalp hemangioma. B and C, After propranolol treatment for 2 and 4 months (2 mg/kg/d) improvement was substantial and included flattening of the lesion. D, The hemangioma did not fully disappear. Telangiectasis often persists and can later be removed by pulsed dye laser.

necessary. Pretreatment evaluation by a pediatric cardiologist, unanimously believed to be essential, should include an electrocardiogram and assessment of blood pressure and heart rate. Some protocols also call for an echocardiogram, but we do not believe one is necessary if the results of the previous tests are normal. Some hospitals admit infants for the first 24 to 48 hours of treatment for closer monitoring of blood sugar, blood pressure, and heart rate,¹⁷ but a benefit of hospitalization has not been demonstrated and this precaution seems to us and to others³⁸ to be unnecessary. We recommend outpatient monitoring of blood sugar, blood pressure, and heart rate 48 hours after start of treatment. We then check blood pressure and heart rate weekly in the first month and monthly thereafter. Periodic blood sugar tests are not necessary. As mentioned above, we believe it is more sensible to teach parents how to recognize the symptoms of hypo-glycemia.

Propranolol or Another β-Blocker?

Propranolol, a noncardioselective drug, has so far been the most commonly prescribed β -blocker in infantile hemangioma. The few groups that have used other β -blockers (nadolol and acebutolol) have reported similar results.^{37,39} As no trials have compared different β -blockers, there is no reason to prefer one over another.

Blanchet and colleagues³⁷ reported good clinical response to acebutolol in 2 out of the 3 patients they

treated for subglottic hemangiomas. Acebutolol is a selective β_1 -blocker that theoretically has fewer side effects than propranolol and is also easier to take, as dosing is every 12 hours. The recommended regimen begins with 2 mg/kg/d and continues with gradual increases until 8 to 10 mg/kg/d.³⁷ Sold in France under the trade name of Sectral in a 40-mg/mL solution, this drug has been used to treat arrhythmia and hypertension in pediatric patients. Nadolol (sold as Solgol and used at doses similar to those of propranolol) has also been effective in our experience with over 20 patients (J.C.L.-G., unpublished observations). Given the history of our clinical experience with propranolol, it seems wise to continue using this β -blocker until information from additional trials becomes available.

Topical β-Blockers

The success of oral propranolol suggested that topical application might be effective in cases of small, superficial hemangiomas of infancy. In the first published series of 6 patients with such hemangiomas, good response to topical treatment was observed⁴⁰ and has also been confirmed in isolated cases, such as that of a 4-month-old girl with a periorbital hemangioma causing blepharoptosis and covering the pupil.⁴¹ Substantial improvement (reduction of size, thickness, and coloring) was seen when 0.5% timolol maleate was applied twice a day for 5 weeks. In another series, 5 patients were treated with timolol gel.⁴² Response was remarkable in 1 infant and was partial in the remaining 4 infants, with no local or systemic side effects. Response was also good in another recent case of hemangioma with PHACE syndrome, in which a timolol lotion was applied.43

A randomized, double-blind placebo-controlled trial of 0.5% timolol in solution is now underway and will undoubtedly tell us more.⁷ In our experience with a small number of cases, results have been uneven to date: while some patients have improved significantly (Fig. 5) change has scarcely been evident in others. Formulations of 0.1% timolol gel and 0.5% timolol eye drops are available for ophthalmologic use in Spain. Topical β -blockers can be considered for treating uncomplicated small superficial hemangiomas of infancy; this option should be

B

weighed alongside alternatives such as imiquimod and corticosteroids. $^{\rm 5,44}_{\rm }$

Special Circumstances

Ulcerated Hemangiomas

Ulceration is the most common complication of infantile hemangioma, affecting between 5% and 16% of patients.^{1,45} As resolution may not occur spontaneously for several months, a physician should take an active approach to treating the ulcers. Oral corticosteroids and pulsed dye laser treatment have both been found to be effective.^{46,47} Topical imiquimod⁴⁸ and becaplermin⁴⁹ have also given satisfactory results when applied.

Likewise, oral propranolol has been used successfully in this setting, $^{6,36,50,51}_{6,36,50,51}$ although not all ulcerated hemangiomas respond and some may even worsen^{6,52} under this treatment (Fig. 6). In a series of 30 infants with ulcerated hemangiomas, 10 with small lesions responded well, but the results for deeper ulcers were less satisfactory.⁶ In another recent study of 33 infants with this complication, a mean of 4.3 weeks was required to cure the ulcers of 30 patients.⁵³

Periorbital Hemangiomas

Among the most important hemangiomas to treat early are those located near the eye. Even 2 weeks of impaired vision can lead to irreversible damage. The treatment of choice until recently was oral or intratumoral corticosteroids. However, the possibility of embolization⁵⁴ after injection, causing occlusion of the retinal artery followed by blindness, has led to reaction against intratumoral injection.

Propranolol is thus a good alternative for treating periorbital hemangiomas of infancy (Fig. 7). Most articles report rapid response, with remarkable reduction in size within 48 to 72 hours of starting treatment.^{55,56} In a series of 17 patients with periorbital hemangiomas, the tumor shrank after only a month of treatment in 82%.⁹ The authors did not say so, but it can be inferred that response differed according to whether the hemangioma was focal, segmental, or undetermined. In another

C

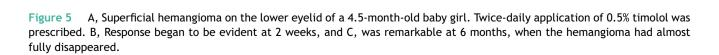

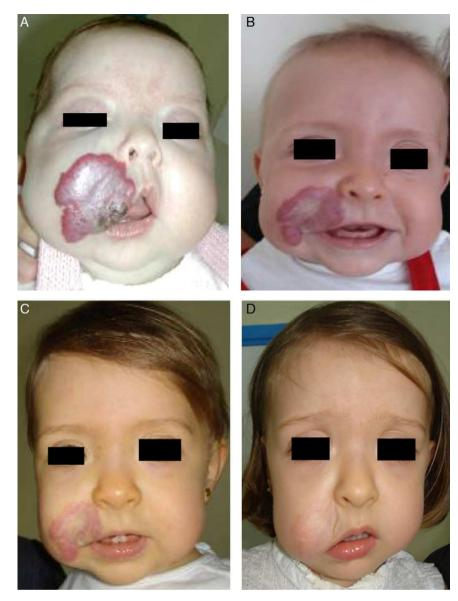

Figure 6 A, The hemangioma of this 2-month-old baby girl affected the parotid, cheek, and lip, with associated ulceration. B and C, Clinical response was highly satisfactory after 1 and 3 months of treatment with oral propranolol (2 mg/kg/d). D, At the end of 9 months of treatment, there is redundant, atrophied tissue and slight deformity of the facial structure that can be treated with laser surgery.

series, response was observed in all 10 infants treated with 2 mg/kg/d of propranolol. Furthermore, the amblyopia of 5 of the infants improved substantially in 3 of them.⁵⁶ Outcome was good in all 4 patients in another small series in which no side effects occurred during treatment that started with low doses of 0.1 to 0.25 mg/kg/d and increased to 2 mg/kg/d.⁸ Propranolol was even effective in a patient who started treatment at the age of 2 years, 5 months.

Airway Hemangiomas

Facial and cervical hemangiomas, which may compromise the upper airway, are usually superficial, unilateral, and subglottic.⁵⁷ To date, corticosteroids have been the firstline treatment, although a tracheotomy becomes necessary in a large percentage (40%) of cases. Carbon dioxide laser therapy can also be used.⁵⁸

Various authors have reported propranolol to be effective in the treatment of upper airway hemangiomas, most of which have been subglottic, and for most it has been the first treatment chosen.^{59–61} Clinical improvement was observed in all 14 patients in a series described by Leboulanger and colleagues³⁹: airway obstruction was evident in only 22% after 2 weeks of treatment and in 12% after 4 weeks.

Resistance to propranolol has been observed in isolated cases. Leboulanger and colleagues³⁹ reported relapse when

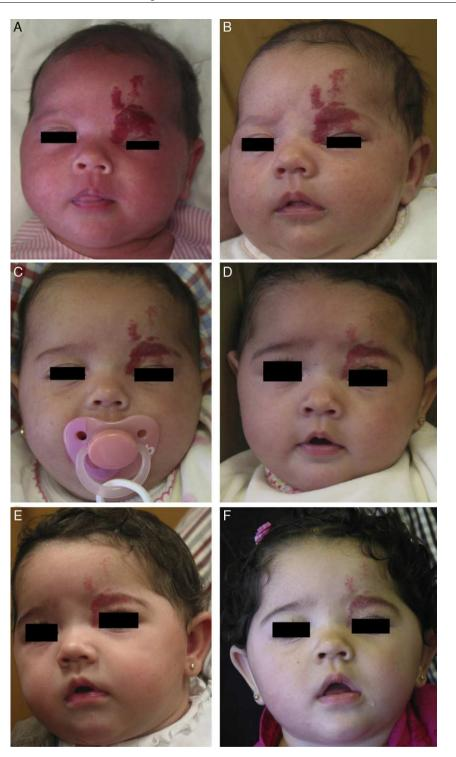

Figure 7 A, Infant girl at 6 weeks with a rapidly growing segmental hemangioma on the forehead and eyelid. Ptosis was marked and progressive. On magnetic resonance the position of the entire eye could be seen to be shifted due to retrobulbar growth of the hemangioma. Oral propranolol treatment was started at a dosage of 2 mg/kg/d. B, Improvement could already be seen at 72 hours. C-F, Under this treatment the clinical course was highly satisfactory at 1.5, 3, 4, and 6 months, respectively.

propranolol was stopped after 1 month in a patient, and when treatment was restarted resistance was noted. In another patient whose airway was initially 95% occluded, 50% reduction was observed after 2 weeks of propranolol treatment; however, obstruction increased again to 80% after several months in spite of treatment with 2 mg/kg/d.^{62} These patients did not improve when the dosage was increased.

In most reports, infants with airway hemangiomas have also been receiving concomitant corticosteroids,¹⁰ but

remarkable improvement was recently reported in 2 infants taking only propranolol from the start of treatment.³³ Combining the 2 therapies appears to be unnecessary.

Finally, we wish to highlight the case of a 12-month-old who required β -mimetic drugs during cardiac surgery. He had experienced good response to 6 months of treatment with propranolol and was already on a low and decreasing dose regimen (0.5 mg/kg/d) at the time of surgery. Tubes could not be removed after surgery and a tracheotomy was required. On examination, 95% of the airway was found to be occluded. Increasing the propranolol dose to 2 mg/kg/d reduced the stenosis again and after 1 month of treatment only 5% of the airway remained obstructed.³⁷

Good response to acebutolol, without adverse effects, has also been described.^{37,39} Two out of 3 patients in 1 report responded satisfactorily to a regimen that started with 2 mg/kg/d, taken in 2 doses, and was later increased to 10 mg/kg/d.³⁷

Hemangiomatosis and Visceral Hemangiomas

When multiple hemangiomas are distributed widely over the surface of the body, the condition is termed hemangiomatosis. When visceral organs are involved, the most likely location for a hemangioma is the liver. When a hepatic hemangioma is found in association with hemangiomatosis, an infant is at high risk of heart failure⁶³ and should be monitored regularly to detect complications requiring prompt treatment. Fortunately, the prognosis in these cases will surely change for the better, given the satisfactory response to propranolol that has been observed in some patients, in whom tumors have disappeared completely and the associated heart failure and hypothyroidism have also resolved.⁶⁴ There have also been reports of cases of diffuse hepatic hemangioma that have responded rapidly and definitively to propranolol, after prior treatment with corticosteroids, vincristine, interferon, and cyclophosphamide.^{65,66} Finally, life-saving treatment in isolated cases of mediastinal, subglottic infantile hemangioma have also been reported.⁶⁷

Propranolol in Patients With PHACE Syndrome

For a diagnosis of PHACE syndrome it is not necessary to observe all the characteristic findings: tortuosity of large posterior (P) cerebral vessels, large facial hemangiomas (H) accompanied by arterial (A), cardiac (C) and eye (E) anomalies.^{68,69} In an estimated 70% of PHACE syndrome cases, the infant has only extracutaneous manifestations. Dandy-Walker malformation has been described among the cerebral abnormalities, along with structural arterial abnormalities such as aneurysmatic dilatations and abnormal branching of the internal carotid artery.⁶⁸ Cardiac defects and aortic malformations, such as coarctation, may be present in a third of these patients.⁷⁰

The use of propranolol in infants with PHACE syndrome is controversial as the drug may lead to potentially dangerous complications such as cerebral infarct. Propranolol is not contraindicated in patients with vascular stenosis, but ischemic strokes resulting from hypotension or bradycardia secondary to the β-adrenergic blockade are possible if this treatment is used when PHACE syndrome involves arterial malformations with reduced flow.^{6,71} This complication has not been described to date, however, although it must be admitted that the number of these patients treated so far is very small.^{39,72} One very interesting study that is relevant to this controversy looked at cerebral perfusion by single-photon emission computed tomography, a technique that has proven useful in neurovascular conditions such as Sturge-Weber syndrome.⁷³ When 7 infants with PHACE syndrome took 2 mg/kg/d of propranolol, the authors observed normal uptake in frontal and temporal regions after 3 or 6 months in spite of malformations that had been identified by magnetic resonance angiography. Symptoms and hemangioma size also improved significantly. Another series included an infant with PHACE syndrome with aortic coarctation and absence of the right vertebral artery; this patient also responded well to propranolol.⁶ In conclusion, when PHACE syndrome is suspected, a cardiologist should perform a complete diagnostic work-up and neuroimaging studies should be ordered to confirm the diagnosis before starting propranolol treatment. Thus far, there is no reason to assume that the incidence of stroke in infants with PHACE syndrome is related to the treatment chosen; rather it would be attributable to the degree of cerebrovascular involvement. In fact, corticosteroids and interferon are used indiscriminately in PHACE-syndrome patients in spite of the antiangiogenic effects on the hemangioma and the brain, yet these treatments are not reported to increase the incidence of stroke.

Conclusions

 β -Blockers will probably become the treatment of choice for hemangiomas of infancy in the near future, but many points remain to be discussed. The optimal dose regimen, the type of β -blocker that is most effective, and the type of monitoring required during treatment, among other concerns, must still be studied. Until we have more information based on clinical experience and trials, we should be particularly cautious when prescribing. Given the excellent responses to these drugs to date, however, the indications will certainly be increasing. Parents must be warned that β -blockers are not yet approved for hemangiomas of infancy-and it is helpful to mention that corticosteroids are not so-approved either-and their written informed consent must be obtained. Although adverse effects have been described in isolated cases, we can say that β blockers are safe in infants with these tumors. Publications describing ever larger series are confirming the absence of adverse events,⁷⁴ even in low-birth-weight newborns.⁷⁵ Until the results of clinical trials become available, the protocols for monitoring infants during treatment will continue to vary from hospital to hospital. In our opinion, outpatient follow-up by a pediatrician seems to be the wisest approach. We also recommend referring parents to specialists in vascular abnormalities for diagnostic confirmation and prescription of this treatment. Diligent follow-up and comprehensive treatment should be provided, given that some of these children may require additional laser or surgical treatment.

Conflicts of Interest

Dr Juan Carlos López Gutiérrez is principal investigator of the multicenter adaptive phase 2/3 randomized controlled trial of multiple dosages of propranolol in children with hemangiomas, funded by Pierre Fabre (registry number V00400SB201).

Ethical Considerations

Data protection. The authors declare that they followed their hospitals' regulations regarding the publication of patient information and that written informed consent for voluntary participation was obtained for all patients. None of the children photographed for this article were participants in the trial.

Right to privacy and informed consent. The authors obtained informed consent for the mention of patients in this article. All consent forms are in the possession of the corresponding author.

References

- 1. Haggstrom AN, Drolet BA, Baselga E, Chamlin SL, Garzon MC, Horii KA, et al. Prospective study of infantile hemangioma: clinical characteristics predicting complications and treatment. Pediatrics. 2006;118:882–7.
- Frieden IJ, Haggstrom AN, Drolet BA, Mancini AJ, Friedlander SF, Boon L, et al. Infantile hemangiomas: current knowledge, future directions. Proceedings of a research workshop on infantile hemangiomas, April 7-9, 2005, Bethesda, Maryland, USA. Pediatr Dermatol. 2005;22:383–406.
- Sánchez-Carpintero I, Waner M, Mihm MC. Hemangiomas infantiles. In: Torres Losada V, Camacho FM, Sober A, Mihm MC, Sánchez-Carpintero I, editors. Dermatología Práctica Ibero-latinoamericana. Cali: Ediciones Nieto; 2005. p. 1284–305.
- Kelly ME, Juern AM, Grossman WJ, Schauer DW, Drolet BA. Immunosuppressive effects in infants treated with corticosteroids for infantile hemangiomas. Arch Dermatol. 2010;146: 767–74.
- Garzón MC, Lucky AW, Hawrot A, Frieden IJ. Ultrapotent topical corticosteroid treatment of hemangiomas of infancy. J Am Acad Dermatol. 2005;52:281–6.
- Manunza F, Syed S, Laguda B, Linward J, Kennedy H, Gholam K, et al. Propranolol for complicated infantile haemangiomas: a case series of 30 infants. Br J Dermatol. 2010;162: 466–8.
- 7. http://clinicaltrials.gov/ [cited: 14/01/2010].
- Li YC, McCahon E, Rowe NA, Martin PA, Wilcsek GA, Martin FJ. Successful treatment of infantile haemangiomas of the orbit with propranolol. Clin Experiment Ophthalmol. 2010;38: 554–9.
- Al Dhaybi R, Milet A, McCuaig C, Ospina L, Powel J. Treatment of periocular infantile hemangiomas with propranolol: a review of 17 cases. Pediatr Dermatol. 2010;26:665–6.
- Truong MT, Perkins JA, Messner AH, Chang KW. Propranolol for the treatment of airway hemangiomas: a case series and treatment algorithm. Int J Pediatr Otorhinolaryngol. 2010;74:1043-8.
- Léauté-Labrèze C, Dumas de la Roque E, Hubiche T, Boralevi F, Thambo JB, Taïeb A. Propranolol for severe hemangiomas of infancy. New Engl J Med. 2008;358:2649-51. Comment in:

N Engl J Med. 2008;359:2846; author reply 2846-7; J R Coll Physicians Edinb. 2010;40:128-9.

- 12. Storch CH, Hoeger PH. Propranolol for infantile haemangiomas: insights into the molecular mechanisms of action. Br J Dermatol. 2010;163:269-74.
- D'Angelo G, Lee H, Weiner RI. cAMP-dependent protein kinase inhibits the mitogenic action of vascular endothelial growth factor and fibroblast growth factor in capillary endothelial cells by blocking Raf activation. J Cell Biochem. 1997;67: 353-66.
- Sommers Smith SK, Smith DM. Beta blockade induces apoptosis in cultured capillary endothelial cells. In Vitro Cell Dev Biol Anim. 2002;38:298–304.
- 15. Praveen V, Vidavalur R, Rosenkrantz TS, Hussain N. Infantile hemangiomas and retinopathy of prematurity: possible association. Pediatrics. 2009;123:484–9.
- Filippi L, Cavallaro G, Fiorini P, Daniotti M, Benedetti V, Cristofori G, et al. Study protocol: safety and efficacy of propranolol in newborns with Retinopathy of Prematurity (PROP-ROP): ISRCTN18523491. BMC Pediatr. 2010;18:83.
- 17. Lawley LP, Siegfried E, Todd JL. Propranolol treatment for hemangioma of infancy: risks and recommendations. Pediatr Dermatol. 2009;26:610–4.
- Bidabadi E, Mashouf M. A randomized trial of propranolol versus sodium valproate for the prophylaxis of migraine in pediatric patients. Paediatr Drugs. 2010;12:269–75.
- Love JN, Sikka N. Are 1-2 tablets dangerous? Beta-blocker exposure in toddlers. J Emerg Med. 2004;26:309–14.
- Koeleman JG, Rustemeijer C, Wijermans PW, Mc Laren DM. Cryptococcal meningo-encephalitis after prolonged corticosteroid therapy. Neth J Med. 1990;36:242–5.
- 21. Frieden IJ, Drolet BA. Propranolol for infantile hemangiomas: promise, peril, pathogenesis. Pediatr Dermatol. 2009;26: 642–4.
- Holland KE, Frieden IJ, Frommelt PC, Mancini AJ, Wyatt D, Drolet BA. Hypoglucemia in children taking propranolol for the treatment of infantile hemangioma. Arch Dermatol. 2010;146: 775–8.
- Breur JM, De Graaf M, Breugem CC, Pasmans SG. Hypoglycemia as a Result of Propranolol During Treatment of Infantile Hemangioma: a case report. Pediatr Dermatol. 2011;28: 169–71.
- Fusilli G, Merico G, Gurrado R, Rosa T, Acquafredda A, Cavallo L. Propranolol for infantile haemangiomas and neuroglycopenic seizures. Acta Paediatrica. 2010;99:1756–7.
- Abbott J, Parulekar M, Shahidullah H, Taibjee S, Moss C. Diarrhea associated with propranolol treatment for hemangioma of infancy (HOI). Pediatr Dermatol. 2010;27:558.
- Buckmiller LM, Munson PD, Dyamenahalli U, Dai Y, Richter GT. Propranolol for infantile hemangiomas: early experience at a tertiary vascular anomalies center. Laryngoscope. 2010;120: 676–81.
- Pavlakovic H, Kietz S, Lauerer P, Zutt M, Lacomek M. Hyperkalemia complicating propranolol treatment of an infantile hemangioma. Pediatrics. 2010;126:1589–93.
- Girón-Vallejo O, López-Gutierrez JC, Fernández-Pineda I, Méndez NA, Ruiz Jiménez JI. Dental caries as a side effect of infantile hemangioma treatment with propranolol solution. Pediatr Dermatol. 2010;27:672–3.
- Love JN, Litovitz TL, Howell JM, Clancy C. Characterization of fatal beta blocker ingestion: a review of the American Association of Poison Control Centers data from 1985 to 1995. J Toxicol Clin Toxicol. 1997;35:353–9.
- Smith C, Thomsett M, Choong C, Rodda C, McIntyre HD, Cotterill AM. Congenital thyrotoxicosis in premature infants. Clin Endocrinol. 2001;54:371–6.
- 31. Garin EH, Araya CE. Treatment of systemic hypertension in children and adolescents. Curr Opin Pediatr. 2009;21:600-4.

- Tan ST, Itinteang T, Leadbitter P. Low-dose propranolol for infantile haemangioma. J Plast Reconstr Aesthet Surg. 2011;64:292–9.
- Maturo S, Hartnick C. Initial experience using propranolol as the sole treatment for infantile airway hemangiomas. Int J Pediatr Otorhinolaryngol. 2010;74:323–5.
- Fay A, Nguyen J, Jakobiec FA, Meyer-Junghaenel L, Waner M. Propranolol for isolated orbital infantile hemangioma. Arch Ophthalmol. 2010;128:255–8.
- López Gutiérrez JC. Propranolol and haemangiomas. An Pediatr (Barc). 2009;71:461.
- 36. Sans V, De la Roque ED, Berge J, Grenier N, Boralevi F, Mazereeuw-Hautier J, et al. Propranolol for severe infantile hemangiomas: follow-up report. Pediatrics. 2009;124: 423–31.
- Blanchet C, Nicollas R, Bigorre M, Amedro P, Mondain M. Management of infantile subglottic hemangioma: acebutolol or propranolol? Int J Pediatr Otorhinolaryngol. 2010;74: 959–61.
- Bayliss SJ, Berk DR, Van Hare GF, Balzer D, Yamada K, Lueder G, et al. Propranolol treatment for hemangioma of infancy: risks and recommendations. Pediatr Dermatol. 2010;27:319–20.
- Leboulanger N, Fayoux P, Teissier N, Cox A, Van Den Abbeele T, Carrabin L, et al. Propranolol in the therapeutic strategy of infantile laryngotracheal hemangioma: a preliminary retrospective study of French experience. Int J Pediatr Otorhinolaryngol. 2010;74:1254–7.
- Bonifazi E, Colonna V, Mazzotta F, Balducci G, Laforgia N. Propranolol in rapidly growing hemangiomas. Eur J Ped Dermatol. 2008;18:185–92.
- Guo S, Ni N. Topical treatment for capillary hemangioma of the eyelid using b-blocker solution. Arch Ophthalmol. 2010;128:255-6.
- 42. Pope E, Ajith C. Timolol gel for infantile hemangiomas: a pilot study. Pediatric Dermatology. 2010;26:664.
- Khunger N, Pahwa M. Dramatic response of a large hemifacial infantile hemangioma associated with a PHACE syndrome to topical timolol lotion. Br J Dermatol. 2011;164:886–8.
- Martínez MI, Sánchez-Carpintero I, North PE, Mihm MC. Infantile hemangioma: clinical resolution with 5% imiquimod cream. Arch Dermatol. 2002;138:881–4.
- 45. Chamlin SL, Haggstrom AN, Drolet BA, Baselga E, Frieden IJ, Garzon MC, et al. Multicenter prospective study of ulcerated hemangiomas. J Pediatr. 2007;151:684–9.
- Hunzeker CM, Geronemus RG. Treatment of superficial infantile hemangiomas of the eyelid using the 595-nm pulsed dye laser. Dermatol Surg. 2010;36:598–601.
- Kim HJ, Colombo M, Frieden I. Ulcerated hemangiomas: clinical characteristics and response to therapy. J Am Acad Dermatol. 2001;44:962–72.
- Hazen PG, Carney JF, Engstrom CW, Turgeon KL, Reep MD, Tanphaichitr A. Proliferating hemangioma of infancy: successful treatment with topical 5% imiquimod cream. Pediatr Dermatol. 2005;22:254–6.
- Sugarman JL, Mauro TM, Frieden IJ. Treatment of an ulcerated hemangioma with recombinant platelet-derived growth factor. Arch Dermatol. 2002;138:314–6.
- Naouri M, Schill T, Maruani A, Bross F, Lorette G, Rossler J. Successful treatment of ulcerated haemangioma with propranolol. J Eur Acad Dermatol Venereol. 2010;24:1109–12.
- Michel JL, Patural H. Response to oral propranolol therapy for ulcerated hemangiomas in infancy. Arch Pediatr. 2009;16:1565–8.
- Nadal C, Taberner R, Cañellas MA, Filgueira A, Vidal MC. Hemangiomatosis diseminada neonatal asociada a necrosis de pabellón auricular. Il Jornada Multidisciplinar de Anomalías Vasculares; 2010, Septiembre 17; Palma de Mallorca: Grupo Español de Anomalías Vasculares; 2010.

- Saint-Jean M, Léauté-Labrèze C, Mazereeuw-Hautier J, Bodak N, Hamel-Teillac D, Kupfer-Bessaguet, et al., en nombre del Groupe de Recherche Clinique en Dermatologie Pédiatrique. Propranolol for treatment of ulcerated infantile hemangiomas. J Am Acad Dermatol. 2011;64:827–32.
- Ruttum MS, Abrams GW, Harris GJ, Ellis MK. Bilateral retinal embolization associated with intralesional corticosteroid injection for capillary hemangioma of infancy. J Pediatric Ophtalmol Strabismus. 1993;30:4–7.
- 55. Jadhav VM, Tolat SN. Dramatic response of propranolol in hemangioma: report of two cases. Indian J Dermatol Venereol Leprol. 2010;76:691–4.
- Cheng JF, Gole GA, Sullivan TJ. Propranolol in the management of periorbital infantile haemangioma. Clin Experiment Ophthalmol. 2010;38:547–53.
- Brodsky L, Yoshpe N, Rulaen R. Clinical-pathological correlates of congenital subglottic hemangiomas. Ann Otol Rhinol Laryngol. 1983;105:4–18.
- Rahbar R, Nicollas R, Roger G, Triglia JM, Garabedian EN, McGill TJ, et al. The biology and management of subglottic hemangioma: past, present, future. Laryngoscope. 2004;114:1880–91.
- Rosbe KW, Suh KY, Meyer AK, Maguiness SM, Frieden IJ. Propranolol in the management of airway infantile hemangiomas. Arch Otolaryngol Head Neck Surg. 2010;136:658–65.
- Santos S, Torrelo A, Tamariz-Martel A, Domínguez MJ. Clinical observations on propranolol use for paediatric airway hemangiomas. Acta Otorrinolaringol Esp. 2010;61:365–70.
- Jephson CG, Manunza F, Syed S, Mills NA, Harper J, Hartley BE. Successful treatment of isolated subglottic haemangioma with propranolol alone. Int J Pediatr Otorhinolaryngol. 2009;73:1821–3.
- 62. Canadas KT, Baum ED, Lee S, Ostrower ST. Case report: Treatment failure using propanolol for treatment of focal subglottic hemangioma. Int J Pediatr Otorhinolaryngol. 2010;74: 956-8.
- 63. Boon LM, Burrows PE, Paltiel HJ, Lund DP, Ezekowitz RA, Folkman J, et al. Hepatic vascular anomalies in infancy: a twenty seven years experience. J Pediatr. 1996;129:346–54.
- 64. Mazereeuw-Hautier J, Hoeger PH, Benlahrech S, Ammour A, Broue P, Vial J, et al. Efficacy of propranolol in hepatic infantile hemangiomas with diffuse neonatal hemangiomatosis. J Pediatr. 2010;157:340–2.
- 65. Marsciani A, Pericoli R, Alaggio R, Brisigotti M, Vergine G. Massive response of severe infantile hepatic hemangioma to propranolol. Pediatr Blood Cancer. 2010;54:116.
- Sarialioglu F, Erbay A, Demir S. Response of infantile hepatic hemangioma to propranolol resistant to high-dose methylprednisolone and interferon-alpha therapy. Pediatr Blood Cancer. 2010;55:1433-4.
- Truong MT, Chang KW, Berk DR, Heerema-McKenney A, Bruckner AL. Propranolol for the treatment of a life-threatening subglottic and mediastinal infantile hemangioma. J Pediatr. 2010;156:335–8.
- 68. Frieden IJ, Reese V, Cohen D. PHACE syndrome. The association of posterior fossa brain abnormalities, hemangiomas, arterial anomalies, coarctation of the aorta and cardiac defects, and eyes abnormalities. Arch Dermatol. 1996;132:307–11.
- 69. Haggstrom AN, Garzon MC, Baselga E, Chamlin SL, Frieden IJ, Holland K, et al. Risk for PHACE syndrome in infants with large facial hemangiomas. Pediatrics. 2010;126:418-26.
- 70. Metry DW, Dowd CF, Barkovich, Frieden IJ. The many faces of PHACE syndrome. J Pediatr. 2001;139:117-23.
- Metry DW, Haggstrom AN, Drolet BA, Baselga E, Chamlin S, Garzon M, et al. A prospective study of PHACE syndrome in infantile hemangiomas: demographic features, clinical findings and complications. Am J Med Genetics. 2006;140A: 975–86.

- 72. Denoyelle F, Leboulanger N, Enjolras O, Harris R, Roger G, Garabedian EN. Role of Propranolol in the therapeutic strategy of infantile laryngotracheal hemangioma. Int J Pediatr Otorhinolaryngol. 2009;73:1168–72.
- 73. López Gutiérrez JC, Coya J. The role of brain perfusion SPECT in patients with PHACE syndrome under propranolol treatment. In: Poster. 18th ISSVA Meeting. 2010.
- 74. Bagazgoitia L, Torrelo A, Gutiérrez JC, Hernández-Martín A, Luna P, Gutiérrez M, et al. Propranolol for Infantile Hemangiomas. Pediatr Dermatol. 2011;165:144–51.
- 75. Erbay A, Sanrialioğlu F, Malbora B, Yildirim SV, Varan B, Tarcan A, et al. Propranolol for infantile hemangiomas: a preliminary report on efficacy and safety in very low birth weight infants. Turk J Pediatr. 2010;52:450–6.