634 CASE AND RESEARCH LETTERS

in medium- and high-risk areas was observed only in 1.20%. Previously published articles have reported a cure rate of more than 95% for BCC treated with CE when it is performed by experts and suitable selection criteria are applied. In summary, our experience is that CE can be a very effective and inexpensive technique for treating BCC, not only on low-risk areas but also on medium- and high-risk areas if:
a) it is performed by experts; and b) suitable selection is performed (primary, nonfibrosing BCC with the diameters stated above). As with any other procedure, proper training is a crucial factor in its effectiveness and should always be borne in mind in the comparison of results between different techniques.

References

 Aguayo-Leiva IR, Ríos-Buceta L, Jaén-Olasolo P. Surgical vs nonsurgical treatment of basal cell carcinoma. Actas Dermosifiliogr. 2010;101:683-92.

- Thissen MR, Neumann MH, Schouten LJ. A systematic review of treatment modalities for primary basal cell carcinomas. Arch Dermatol. 1999;135:1177–83.
- 3. Silverman MK, Kopf AW, Grin CM, Bart RS, Levenstein MJ. Recurrence rates of treated basal cell carcinomas, part 1: overview. J Dermatol Surg Oncol. 1991;17:713–8.
- Rodríguez-Vigil T, Vázquez-López F, Pérez-Oliva N. Recurrence rates of primary basal cell carcinoma in facial risk areas treated with curettage and electrodesiccation. J Am Acad Dermatol. 2007;56:91–5.

T. Rodríguez-Vigil, F. Vázquez-López,* N. Pérez-Oliva

Servicio de Dermatología, Hospital Universitario Central de Asturias, Oviedo, Spain

* Corresponding author.

E-mail address: fvlopez@telecable.es (F. Vázquez-López).

doi:10.1016/j.adengl.2011.01.005

Epidermal Effacement in Malignant Melanoma*

Adelgazamiento epidérmico en melanomas malignos

To the Editor:

Epidermal effacement, also known as consumption of the epidermis, is a histologic feature that can be seen in a number of malignant melanomas. 1-4 It consists of the thinning or disappearance of epidermal cell layers overlying the melanoma. 1,2 Hantschke et al 1 found epidermal effacement in 88 (86%) of 102 melanomas but in only 12 (9.6%) of 125 Spitz nevi. They also studied 61 spitzoid lesions without a clear diagnosis using genomic hybridization techniques and found epidermal effacement in 6 (14%) of 42 lesions that were reclassified as benign lesions and in 14 (74%) of 19 lesions that were reclassified as malignant lesions. Walters et al² found epidermal effacement in 92 (43%) of 213 melanomas but in just 4 (4.2%) of 94 melanomas in situ or high-grade dysplastic nevi. There was no effacement in 146 benign nevi (114 low-grade dysplastic nevi, 8 congenital nevi, and 24 common nevi). In other words, epidermal effacement could be used, with caution, as a diagnostic criterion for differentiating melanoma from Spitz nevus or dysplastic nevus.

Even though epidermal effacement is a relatively common finding in melanomas (found by Hantschke et al¹ and Walters et al² in 86% and 43% of cases, respectively), very few studies have analyzed it. Furthermore, we believe that this histologic feature is unfamiliar to the majority of dermatologists.

We recently saw 2 cases of malignant melanoma with epidermal effacement. The first was a superficial spreading melanoma (SSM), located on the right arm, that had entered the vertical growth phase (Breslow depth of 0.95 mm and Clark level III) (Fig. 1). The second was also a SSM in the vertical growth phase (Breslow depth of 1.87 mm and Clark level IV) but located on the abdomen (Fig. 2). The tumors had been removed from a 51-year-old and a 50-year-old man, respectively.

It has been postulated that epidermal effacement is the result of an autoimmune or immunologic process as this histologic feature has also been seen in certain halo nevi (pseudo-epidermal effacement). ¹⁻³ Walters et al² do not believe this to be the case as they found no association between epidermal effacement and either tumor regression or inflammatory infiltrates. It might also be a physical phenomenon related to the compression caused by tumor growth¹⁻³; this, however, would not explain why epidermal

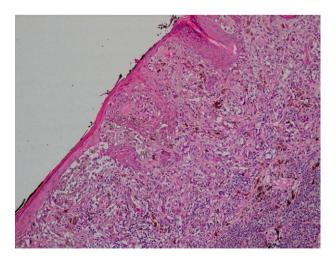

Figure 1 Epidermal effacement overlying malignant melanoma (hematoxylin-eosin, original magnification $\times 100$).

[☆] Please cite this article as: Corbalán-Vélez R, et al. Adelgazamiento epidérmico en melanomas malignos. Actas Dermosifiliogr.2011;102:634-5.

CASE AND RESEARCH LETTERS 635

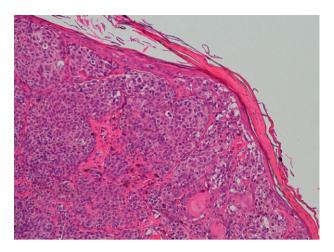

Figure 2 Superficial spreading melanoma: the overlying epidermis consists of just a single layer of cells in some areas (hematoxylin-eosin, original magnification ×100).

effacement is found in some thin melanomas (with a low Breslow depth) or indeed why it is not found in the vast majority of thick melanomas. Epidermal effacement has also been seen in areas adjacent to melanoma ulceration as well as in association with fissures, clefting, and areas of dermal-epidermal separation, explaining why numerous studies have suggested that this histologic feature might be a marker of subsequent progression to ulceration.¹⁻⁴ In support of this theory, we have seen epidermal effacement in several epidermotropic metastatic melanomas.

Further studies are necessary to determine whether epidermal effacement, like ulceration, is associated with poorer prognosis in melanoma. ^{5,6} Moreover, epidermal effacement is observed more frequently in association with other indicators of poorer prognosis in malignant melanomas ^{5,6}: increasing Breslow depth, number of mitoses per field, ulceration, and vertical growth. ² Until it is determined whether or not epidermal effacement, like ulceration, is associated with poorer prognosis, we believe that it should be included in protocols for melanoma histopathology reports. ⁷ It is also interesting to note that paratumoral epidermal hyperplasia, which is precisely the opposite of epidermal effacement, located in zones adjacent to melanoma is associated with better prognosis in thick melanomas. ⁸

The question remains as to why epidermal effacement and ulceration occur in certain malignant melanomas independently of tumor duration, Breslow depth, or faster growth. Epidermal effacement (and therefore subsequent ulceration) might be caused by the action of metallo-

proteases or the alteration of certain calcium-dependent adhesion molecules such as E-cadherin. 2,3,9,10

References

- Hantschke M, Bastian BC, LeBoit Ph E. Consumption of the epidermis. A diagnostic criterion for the differential diagnosis of melanoma and Spitz nevus. Am J Surg Pathol. 2004;28:1621-5.
- 2. Walters RF, Groben PA, Busam K, Millikan RC, Rabinovitz H, Cognetta A, et al. Consumption of the epidermis: A criterion in the differential diagnosis of melanoma and dysplastic nevi that is associated with increasing Breslow depth and ulceration. Am J Dermatopathol. 2007;29:527–33.
- Braun-Falco M. Clef formation and consumption of the epidermis in cutaneous melanocytic lesions reply. Human Pathol. 2006;37:247.
- Dy LC, Buckel LJ, Hurwitz RM. Melanoma in situ with epidermal effacement: a compelling adjunctive finding. J Drugs Dermatol. 2007:6:708–11.
- Botella-Estrada R, Sanmartín Jiménez O. Diferentes alteraciones genéticas causan diferentes melanomas y nuevas posibilidades terapéuticas. Actas Dermosifiliogr. 2010;101: 394–400
- Payette MJ, Katz M, Grant-Kels JM. Melanoma prognostic factors found in the dermatopathology report. Clin Dermatol. 2009;27:53-74.
- Nagore E, Monteagudo C, Pinazo MI, Botella-Estrada R, Oliver V, Bañuls J, et al. Propuesta de protocolo para el informe histológico del tumor primario de los pacientes con un melanoma cutáneo del Grupo de Trabajo para el Melanoma Cutáneo de la Comunidad Valenciana. Actas Dermosifiliogr. 2007;98:459-65.
- 8. Drunkenmölle E, March WCh, Lübbe D, Helmbold P. Paratumoral epidermal hyperplasia: a novel prognostic factor in thick primary melanoma of the skin? Am J Dermatopathol. 2005;27:482–8.
- Hsu MY, Meier F, Herlyn M. Melanoma development and progression. A conspiracy between tumor and host. Differentiation. 2002:70:522-36.
- Hoffman UB, Westphal JR, Van Muijen GN, Ruiter DJ. Matrix metalloproteinases in human melanoma. J invest Dermatol. 2000;115:337–44.
- R. Corbalán-Vélez, a,* I. Oviedo-Ramírez, b
- E. Martínez-Barba, b A. Clemente-Ruiz de Almiróna
- ^a Servicio de Dermatología, Hospital Universitario Virgen de la Arrixaca, Murcia, Spain
- ^b Servicio de Anatomía Patológica, Hospital Universitario Virgen de la Arrixaca, Murcia, Spain
- * Corresponding author.

E-mail address: raulcorb@gmail.com (R. Corbalán-Vélez).

doi:10.1016/j.adengl.2010.11.002