CASES AND RESEARCH LETTERS 551

Blue Toe Sign as the Initial Manifestation of a Popliteal Artery Aneurysm^{*}

Signo del dedo azul como manifestación inicial de aneurisma de la arteria poplítea

To the Editor:

Blue toe syndrome (BTS) is defined as the development of a blue or violaceous discoloration of 1 or more toes in the absence of trauma, serious cold-related injury, or alterations that could cause diffuse cyanosis.¹

We present the case of a 46-year-old man, a smoker with a past history of hypertension and hypertriglyceridemia, who was on treatment with enalapril, torasemide, diltiazem, doxazosin, and gemfibrozil. He came to the emergency department because ''his toes had gone blue'' a few hours after noting an acute, intense pain in the left calf 10 days earlier.

The patient reported no endovascular or surgical procedures in the previous months and no history of intermittent claudication. Physical examination revealed a bluish discoloration of the fourth and fifth toes of the left foot that was spreading in the form of patchy, reticulated erythematous-violaceous macules over the rest of the foot, the ankle, and the distal part of the lower leg (Figs. 1 and 2). The examination was otherwise normal. Chest x-ray, urinalysis, and blood tests including a complete blood count, biochemistry, antinuclear antigen, anticardiolipin antibodies, complement, and immunoglobulins were normal or negative.

Skin biopsy of 1 of the bluish macules on the left foot revealed foci of thrombosis in a medium-sized arteriole with no signs of vasculitis (Fig. 3). The epidermis was normal. No cholesterol crystals were found.

Arteriography showed turbulent flow in the popliteal artery, a finding consistent with the presence of an aneurysm of the popliteal artery; the rest of the arteriography, including proximal and distal arteries, was normal.

Computed tomography (CT) confirmed the presence of a popliteal artery aneurysm 2 cm in diameter with mural thrombus. It excluded other alterations, such as popliteal artery entrapment syndrome. Abdominal CT showed no abnormalities, and aortic aneurysm was ruled out.

The results of additional tests performed to determine the etiology and pathogenesis of the aneurysm were not consistent with a diagnosis of Marfan syndrome, leading us to consider that the aneurysm might be atheromatous in origin.

Popliteal-popliteal bypass was performed with inverted internal saphenous vein. The skin lesions resolved within a few days with no sequelae, and follow-up to 2 years after surgery was favorable.

In 1961, Feder et al² described the cases of 6 patients who developed painful purple toes 3 to 8 weeks after starting

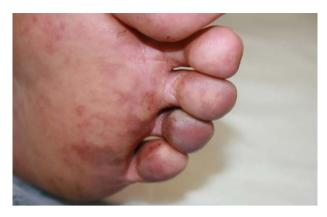

Figure 1 Blue discoloration of the fourth and fifth toes of the left foot, with reticulated violaceous macules on the other toes and on the sole of the foot.

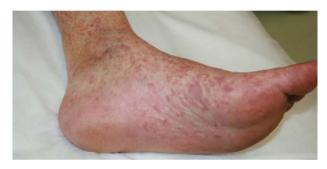

Figure 2 Reticulated violaceous macules extending onto the rest of the foot and towards the distal region of the lower leg.

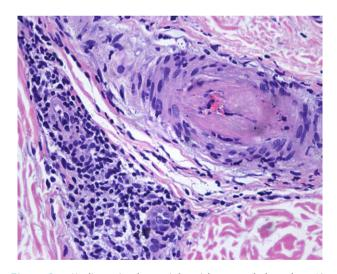

Figure 3 Medium-sized arteriole with a mural thrombus. No signs of vasculitis were observed (hematoxylin-eosin, original magnification x40).

treatment with oral coumarins. The term *blue toe syndrome* was coined 15 years later in an article describing 31 patients with angiographic evidence of proximal vascular emboli, usually originating in the femoral or popliteal arteries but also released from aortic aneurysms.³

Since its initial description in 1961, numerous etiologies that can give rise to this sign have been reported (Table 1).

^{*} Please cite this article as: Martínez-Morán C, García-Donoso M C, Moreno A, Borbujo Jet al. Signo del dedo azul como manifestación inicial de aneurisma de la arteria poplítea. Actas Dermosifiliogr.2011;102:551-52.

Table 1 Etiology of the Blue Toe Sign.

1. Reduced arterial flow

1.1. Fmbolism

Atheroembolic disease

Arterial aneurysm

Cardiac or aortic tumor

Myxoma, intimal angiosarcoma of the aorta

Vegetations in the heart

Infectious endocarditis

Noninfectious thrombotic endocarditis

1.2. Thrombosis

Antiphospholipid syndrome

Tumors (paraneoplastic acral vascular syndrome)

Thrombotic thrombocytopenic purpura

Disseminated intravascular coagulation

Anticoagulant-induced skin necrosis

1.3. Disorders associated with vasoconstriction

Acrocyanosis

Chillblain

Lupus pernio

Familial lupus pernio or Aicardi-Goutières syndrome

Drugs that induce vasoconstriction

1.4. Infectious and noninfectious inflammatory disorders Syphilis

Purulent infections

Behçet disease

Thromboangiitis obliterans

Other forms of vasculitis

1.5. Other obstructive vascular disorders

Calcified vascular disease. Calciphylaxis

- 2. Reduced venous return
- 2.1. Extensive venous thrombosis

Phlegmasia cerulea dolens and venous gangrene

- 3. Alterations of blood circulation
- 3.1. Paraproteinemia-induced hyperviscosity
- Myeloproliferative syndromes (polycythemia vera, primary thrombocytemia)
- 3.3. Cryofibrinogenemia
- 3.4. Cryoglobulinemia
- 3.5. Cold agglutinins

Adapted from Hirschmann JV et al,.1

While it has always been known as a *syndrome*, the term should more properly be called a sign because it refers to the description of a clinical condition that can be observed by a physician. Hence our use of "blue toe sign" in the title of the present article.

Our patient presented acute reduction of arterial perfusion due to the occlusion of arteriolar vessels by emboli arising from a mural thrombus in a popliteal artery aneurysm. Although relatively rare, popliteal artery aneurysm is the most common peripheral arterial aneurysm and it is associated with aneurysmal disease at other sites

in up to 45% of patients.^{4,5} Imaging studies should therefore be performed to exclude the presence of other aneurysms.

The most feared complication of popliteal artery aneurysm is acute distal ischemia of the limb after a thrombotic event within the aneurysm. Such ischemia can affect the lower leg below the knee if the thrombus completely occludes the popliteal artery. However, if microemboli block distal arteries or arterioles, the condition will affect a more limited area of the limb, giving rise to blue toe syndrome and other changes.

As this clinical sign can have many causes and is not specific, the etiologic diagnosis of the disease causing the condition must be based on a detailed clinical history and directed additional tests.

Early diagnosis is essential as, depending on the cause of the blue toe sign, the patient's life, or at least limb, could be at risk.

We present a patient with blue toe syndrome or, as we propose, blue toe sign caused by embolism from a popliteal artery aneurysm, an etiology rarely reported for this syndrome.^{6,7} In this case, early diagnosis contributed to a good clinical outcome.

References

- 1. Hirschmann JV, Raugi GJ. Blue (or purple) toe syndrome. J Am Acad Dermatol. 2009;60:1–20.
- Feder W, Auerbach R. "Purple toes": an uncommon sequela of oral coumarin drug therapy. Ann Intern Med. 1961;55: 911-7.
- Karmody AM, Powers SR, Monaco VJ, Leather RP. "Blue toe" syndrome. An indication for limb salvage surgery. Arch Surg. 1976:111:1263-8.
- Ehrlich F, Patetsios P, Raynato B, Vijaya N, Satish K. A unique case of thrombosed giant popliteal aneurysm. Am Surg. 2008;74:146–68.
- 5. Loukas M, Klaassen Z, Tubbs RS, Apaydin N. Popliteal artery aneurysms: a review. Folia Morphol. 2007;66:272–6.
- Kugler CF, Poser M, Mosel F, Ruehm S, Rudofsky G. Spontaneous dissection of the popliteal artery in a young man. A rare cause of the blue toe syndrome. Int Angiol. 2006;25:93-7.
- 7. Spronk S, den Hoed PT, Veen HF. Case report: Blue toe syndrome caused by a true crural aneurysm. J Vasc Nurs. 2003;21: 70–1.
- C. Martínez-Morán, a,* M.C. García-Donoso, A. Moreno, b
- J. Borbujo^a

^a Servicio de Dermatología, Hospital Universitario de Fuenlabrada, Madrid, Spain

^b Servicio de Anatomía Patológica, Hospital Universitario de Fuenlabrada, Madrid, Spain

* Corresponding author.

E-mail addresses: crismmoran@hotmail.com, cmartinez.hslr@salud.madrid.org

(C. Martinez-Morán).