CASE REPORT

Agminated Spitz Nevi on a Hyperpigmented Macule

L Hueso, a Á Hernández, a A Torrelo, a I Colmenero, b and A Zambrano a

aServicio de Dermatología and aServicio de Anatomía Patológica, Hospital del Niño Jesús, Madrid, Spain

Abstract. We present the case of a 2-year-old boy with multiple Spitz nevi clustered on a hyperpigmented macule that obeyed a quadrant distribution. Multiple Spitz nevi are rare and can be disseminated or clustered. A third of the cases of agminated lesions appear on hyperpigmented macules.

Key words: nevus, Spitz nevus, spindle and epithelioid cell nevus, mosaicism.

NEVOS DE SPITZ AGRUPADOS SOBRE UNA MÁCULA HIPERPIGMENTADA

Resumen. Presentamos el caso de un niño de 2 años con múltiples nevos de Spitz agrupados sobre una mácula hiperpigmentada, que seguía un patrón en cuadrante. Los nevos de Spitz múltiples son raros y pueden presentarse de forma diseminada o agrupada. Un tercio de las lesiones agrupadas puede aparecer sobre una mácula hiperpigmentada.

Palabras clave: nevo, nevo de Spitz, nevo de células epitelioides y fusiformes, mosaicismo.

Introduction

Spitz nevus, or spindle and epithelioid cell nevus, normally presents as a single lesion that tends to appear in the first 2 decades of life. It consists of a shiny red-to-brown papule. Multiple Spitz nevi are much less frequent and can occur in disseminated or agminated form. They have been classified into 4 groups: disseminated, agminated on normal skin, agminated on a hypopigmented area, and agminated on a hyperpigmented area. Of these, the disseminated form is the least frequent and tends to occur in adults. ^{2,3}

Less than 20 cases of agminated Spitz nevi appearing on a pigmented macule have been described in the literature. We present the case of a patient with multiple Spitz nevi agminated on a mildly hyperpigmented, quadrant-shaped macule.

Case Description

We describe a 2-year-old boy, with no significant medical history, admitted to our center presenting a wide pigmented

Correspondence: Antonio Torrelo Hospital del Niño Jesús Menéndez Pelayo, 65 28009 Madrid, Spain atorrelo@aedv.es

Manuscript accepted for publication February 8, 2007.

lesion on the shoulder, scapula, and right arm. A large pigmented macule had been observed for the first time at this site when the patient was 3 months old, and at 13 months multiple papules began to gradually appear on the macule. Physical examination showed a light brown homogeneous macule with a quadrant-shaped or flagshaped outline, with well-delimited irregular edges on the shoulder, scapula, and external side of the right arm: it was roughly square-shaped with an inner edge at the midline of the back and perpendicular upper and lower edges at the height of the shoulder and subscapular region, respectively. The macule extended to the outer anterior aspect of the arm with a perpendicular lower edge 2 cm below the cubital fossa. More than 20 papules, ranging from pink to light or dark brown, 1- to 5-mm diameter, were diffusely distributed over the macule. Larger lesions were lighter, somewhat shiny, hard to the touch, and domeshaped (Figure 1 and Figure 2). The lesion was completely asymptomatic. A biopsy was performed on one of the papules showing a predominantly intradermal proliferation of symmetrical, deep, mature, epithelioid and spindle melanocytes (Figure 3 and Figure 4). The histopathological diagnosis was intradermal Spitz nevus. Subsequently, the patient underwent surgical excision of 10 more papules that were all diagnosed as Spitz nevi. Histopathology of the underlying hyperpigmented macule only demonstrated basal layer hyperpigmentation without melanocyte proliferation (Figure 5).

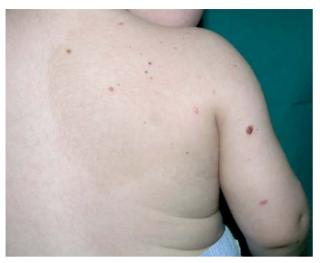

Figure 1. Macule in the form of a quadrant with brown papules of various hues within its margins.

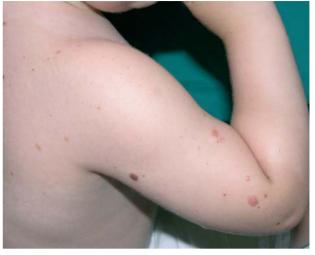

Figure 2. ELesion extending to the right arm.

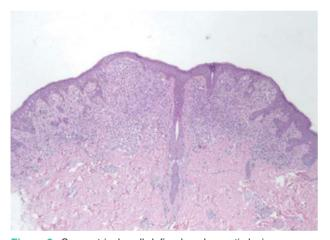

Figure 3. Symmetrical, well-defined, melanocytic lesion (hematoxylin-eosin stain, $\times 10$).

Discussion

It has been suggested that all nevi reflect mosaicism and different clinical cutaneous patterns have been described that reflect the presence of genetic mosaicism.⁴ Quadrant or flag-shaped outlines, or checkerboard patterns when there are several alternating lesions, appear in some melanocytic or vascular lesions that, as in our case, affect a well-defined rectangular area on 1 side of the body without crossing the midline. The agminate pattern appears in some melanocytic lesions or collagenous tissue lesions that are closely grouped together, and is therefore also known as a speckled pattern.

The term agminate is frequently used in the literature regarding most clustered Spitz nevi.⁵ This is not a good choice to describe cases with more dispersed lesions on

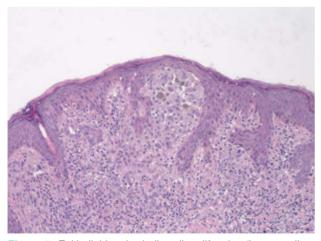

Figure 4. Epithelioid and spindle cell proliferation (hematoxylineosin stain, ×100).

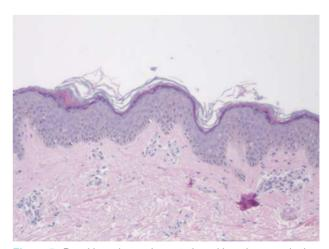

Figure 5. Basal layer hyperpigmentation with no increase in the number of melanocytes (hematoxylin-eosin stain, ×40).

normal or hyperpigmented skin because these take the form of a quadrant, as in the case presented.^{1,5-8}

Around 40 cases of agminated Spitz nevi have been reported in journals published in English. 9,10 These can appear on apparently healthy skin, hyperpigmented skin or, less frequently, hypopigmented skin. The number of Spitz nevi present in these lesions range between 2 and several hundred. There seems to be no predominance by sex, more than 50% of the cases occur in patients under 5 years, and the most frequent site is the face, followed by the arms. 9

A third of the cases of multiple Spitz nevi appear on a hyperpigmented macule. 9,11 This type of macule has been clinically described as a "café au lait macule," a "brown macule," or a "nevus-spilus-like macule". In other cases, the appearance of agminated Spitz nevi on an existing nevus spilus has been described. Many of the published cases lack a histological study of the hyperpigmented macule, 16,17 but in some cases this has been regarded as a junctional nevus, basal hyperpigmentation, with or without melanocyte proliferation, 7,16 or nevus spilus. It is quite likely that the histological differences between the hyperpigmented macule of a nevus spilus and a café au lait macule are only minor, and thus an agminated Spitz nevus on a hyperpigmented macule could be regarded as a spilus nevus subtype. 17

The cause of multiple Spitz nevi is unknown. Multiple etiologies have been suggested that have been associated with sunlight exposure and burns, ¹⁸ previous excision of an isolated lesion, ¹⁰ pregnancy, ¹⁵ and previous radiation therapy. ¹⁹ It has been suggested that external stimuli could induce these lesions in a genetically predisposed individual. ²⁰ Nevertheless, very often there are no associated predisposing factors, as in our case. It seems reasonable to assume that there may be a mutation in an oncogene or suppressor gene some time during embryogenesis giving rise to a clone of cells with greater potential for developing Spitz nevi. ¹⁶

Due to the difficulty in differentiating melanoma from Spitz nevus, there is a trend toward excising isolated lesions, ²¹ but this could be very difficult in individuals with multiple lesions. No case of conversion of multiple Spitz nevi to malignant melanoma has ever been reported. Thus, conservative treatment may be an option. ^{22,23} However, the known possibility of a malignant transformation of a nevus spilus and limited experience of agminated Spitz nevi means that there should at least be strict clinical follow-up of these lesions and biopsy of atypical elements, in addition to monitoring should any suspicious change occur.

Conflicts of Interest

The authors declare no conflicts of interest.

References

- Prose NS, Heilman E, Felman YM, Tanzer F, Silber J. Multiple benign juvenile melanoma. J Am Acad Dermatol. 1983;9: 236-42.
- Morgan CJ, Nyak N, Cooper A, Pees B, Friedmann PS. Multiple Spitz naevi: report of both variants with clinical and histopathological correlation. Clin Exp Dermatol. 2006;31: 368-71.
- Dawe RS, Wainwright NJ, Evans AT, Lowe JG. Multiple widespread eruptive Spitz naevi. Br J Dermatol. 1998;138: 872-4.
- 4. Torrelo A, Baselga E, Nagore E, Zambrano A, Happle R. Delineation of the various shapes and patterns of nevi. Eur J Dermatol. 2005;15:1-12.
- 5. Glasgow MA, Lain EL, Kincannon JM. Agminated Spitz nevi: report of a child with a unique dermatomal distribution. Pediatr Dermatol. 2005;22:546-9.
- Lancer HA, Muhlbauer JE, Sober AJ. Multiple agminated spindle cell nevi: unique clinical presentation and review. J Am Acad Dermatol. 1983;8:707-11.
- Hulshof MM, Van Haeringen A, Gruis NA, Snels DC, Bergman W. Multiple agminated Spitz nevi. Melanoma Res. 1998;8:156-60.
- 8. Krasovec M, Gianalda B, Hohl D. Giant recurrence of a multiple agminated Spitz nevus. J Am Acad Dermatol. 1995;33:386-8.
- 9.Boër A, Wolter M, Kneisel L, Kaufmann R. Multiple agminated Spitz nevi arising on a café au lait macule: review of the literature with contribution of another case. Pediatr Dermatol. 2001;18:494-7.
- 10. Sabroe RA, Vaingankar NV, Rigby HS, Peachey RDG. Agminate Spitz naevi occurring in an adult after the excision of a solitary Spitz naevus: report of a case and review of the literature. Clin Exp Dermatol. 1996;21:197-200.
- 11. Hamm H, Happle R, Bröcker EB. Multiple agminate Spitz nevi: review of the literature and report of a case with distinctive immunohistological features. Br J Dermatol. 1987;117: 511-22.
- 12. Woerdeman MJ. Multiple agminated juvenile melanoma in a nevus-spilus-like hyperpigmented area. Br J Dermatol. 1984;110:119-20.
- Betti R, Inselvini E, Palvarini M, Crosti C. Agminated intradermal Spitz nevi arising on an unusual speckled lentiginous nevus with localized lentiginosis: a continuum? Am J Dermatopathol. 1997;19:524-7.
- 14. Hofmann-Wellenhof R, Soyer HP, Smolle J, Kerl H. Spitz nevus arising on a nevus spilus. Dermatology. 1994;189: 265-8.
- Aloi F, Tomasini C, Pippione. Agminated Spitz nevi occurring within a congenital speckled lentiginous nevus. Am J Dermatopathol. 1995;17:594-8.
- Herd RM, Allan SM, Biddlestone L, Buxton PK, Mclaran KM. Agminate Spitz naevi arising on the hyperpigmented patches. Clin Exp Dermatol. 1994;19:483-6.
- Akasaka T, Imamura Y, Kon S. Multiple agminated juvenile melanoma arising on a hyperpigmented macule. J Dermatol. 1993;20:638-42.
- Krakowski A, Tur E, Brenner S. Multiple agminated juvenile melanoma: a case with sunburn history, and a review. Dermatologica. 1981;163:270-5.

- 19. Weimar VM, Zuehlke RL. Multiple agminate spindle and epithelioid cell nevi in an adult. Arch Dermatol. 1978;114: 383-4.
- 20. Smith SA, Day CL, Vander Ploeg DE. Eruptive widespread Spitz naevi. J Am Acad Dermatol. 1986;15:1155-9.
- 21. Ĝelbard SN, Tripp JM, Marghoob AA, Kopf AW, Koenig KL, Kim JY, et al. Management of Spitz nevi. A survey of
- dermatologists in the United States. J Am Acad Dermatol. 2002;47:224-30.
- 22. Renfro L, Grant-Kels JM, Brown SA. Multiple agminate Spitz nevi. Pediatr Dermatol. 1989;6:114-7.
- 23. Bullen R, Snow SN, Larson PO, Kircik LH, Nychay S, Briggs P. Multiple agminated Spitz nevi: report of two cases and review of the literature. Pediatr Dermatol. 1995;12:156-8.