LETTERS TO THE EDITOR

Generalized Syringoma: A Case Study

P Fernández-Crehuet, A Herrera-Saval, J Domínguez-Cruz, and FM Camacho

Departamento de Dermatología, Hospital Universitario Virgen Macarena, Sevilla, Spain

To the Editor:

Syringomas are benign adnexal tumors of eccrine ductal origin, characterized by small, firm, rounded, flesh-colored or yellowish papules located on the eyelids, anterior region of the neck, trunk, or abdomen. The highly characteristic histology consists of an epithelial growth in the form of tubules or nests made up of 2 flat cell layers; these structures develop a "tadpole-shaped" tail. The most widely used treatment is ultrapulsed CO₂ laser, although no studies have confirmed its

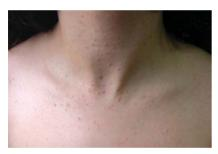

Figure 1. Multiple asymptomatic pink papules at the neckline and anterior region of the neck.

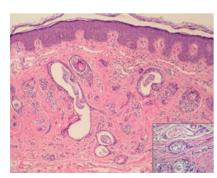

Figure 2. Diffuse dermal neoplasm with cystic structures and epithelial nests in slightly sclerotic stroma (hematoxylin-eosin, ×10). Insert: detail of a cystic ductal structure lined with an eosinophilic cuticle and cells containing a pale cytoplasm (hematoxylin-eosin, ×40).

efficacy. These lesions are rarely selflimiting, and recurrences are common.

We describe a 25-year-old woman with no relevant history who consulted for asymptomatic, flesh-colored papules of 1-2 mm, distributed on the anterior area of the neck and neckline (Figure 1). The symptoms started 10 years earlier on the lower eyelids, gradually spreading to the abdomen, neck, and neckline, with outbreaks after periods of sun exposure.

Histological study with hematoxylineosin showed an epithelial growth in the superficial and middle dermis, composed of cells with a pale eosinophilic cytoplasm and rounded, monomorphous nuclei. The cells were arranged in tubules and solid nests, some with a tadpole shape. The neoplasm showed a sclerotic stroma (Figure 2).

The diagnosis based on clinical presentation and pathology was generalized syringomas. The patient was informed of the possible therapeutic options, initially choosing to refrain from treatment.

Syringomas are uncommon neoplasms, described mainly in women before and during puberty, probably in relation to the presence of hormone receptors and the fact that dermatology consultation for cosmetic purposes is more common among women. They manifest as firm, rounded, pale pink or yellow-colored papules of 1-3 mm diameter. Syringomas have traditionally been classified according to site and form of onset on eyelids, the most common, and eruptive.1 In 1987, Friedman and Butler² attempted to classify the multiple sites and described 4 clinical forms (Table): localized, familial, Down syndrome-associated, and generalized. Generalized syringomas included a multifocal form and another, more common, eruptive form. The eruptive form, described by Jaquet and Darier in 1887 as "eruptive hidradenoma," is characterized by outbreaks of papular elements in the anterior and lateral region of the neck, trunk, axillae, abdomen, genital area, and limbs between 4 and 10 years of age. It has been related to heat stimuli.³

Eruptive syringomas have been associated with Down syndrome, palpebral syringomas with Marfan and Ehlers-Danlos syndromes, and syringomas presenting with milia and atrophoderma vermiculata have been associated with Nicolau Balus syndrome. Cases of familial inheritance and others related to diabetes, alopecia, and tumors, such as carcinoids, have also been reported.

There are atypical presentations such as unilateral forms,⁶ urticaria pigmentosa, or milia.

Table. Clinical Variants of Syringomas

Localized

Solitary

Multiple-single foci

- Papular
- Infraocular
- Genital
- Acral
- Unilateral
- Frontal
- Occult
- Scalp: alopecia
- Simulating lichen planus
- Genital
- Simulating milia
 - Infraocular
 - Perianal

In unilateral plaque

Generalized

Multifocal

- Simulating lichen planus
- Simulating urticaria pigmentosa
- Simulating milia

Down syndrome

Familia

Adapted from Friedman and Butler.2

These tumors show a normal analytical profile, although 1 incidental case with elevated carcinoembryonic antigen has been published.⁷

Pathology studies have shown an epithelial growth in the upper half of the reticular dermis consisting of cells with a pale eosinophilic cytoplasm arranged in nests or tubules and surrounded by a sclerotic stroma. The tubular areas contain basophilic granular cells and ductal differentiation with central lumens lined with a compact eosinophilic cuticle. Epithelial growths in the form of a "tadpole's tail" or "comma" is characteristic. The variant known as clear-cell syringoma is more common among diabetics and is characterized by glycogen-laden cells.

Immunohistochemical studies of this tumor show positivity for EKH-6, which would support the eccrine ductal origin. The description of eczematous lesions that leave eruptive syringomas as sequelae would raise the hypothesis that the classic eruptive form is actually a reactive hyperplasia against inflammatory processes in the sweat gland ducts.⁹

The histological differential diagnosis should be done with milia, microcystic adnexal carcinoma, and desmoplastic trichoepithelioma.

These tumors may benefit from physical treatments such as superficial

cryotherapy, fulguration, and electrodesiccation, or from chemical agents such as isotretinoin, tretinoin, adapalene, or a 1% aqueous topical solution of atropine. At present, the best treatment is considered to be ablation with ultrapulsed CO₂ laser and preliminary treatment with trichloroacetic acid to minimize scarring. None of these treatments are considered satisfactory or prevent recurrences.

Because of the age at onset, the fact that the condition did not always appear in outbreaks, and that it affected various skin areas, including the eyelid, we considered our patient to present a form of multifocal generalized syringomas that started on the eyelid.

Acknowledgements

We would like to thank Dr JJ Ríos-Martín of the Anatomical Pathology Department at Hospital Universitario Virgen Macarena de Sevilla in Seville, Spain.

References

 Soler-Carrillo J, Estrach T, Mascaro JM. Eruptive syringoma: 27 new cases and review of the literature. J Eur Acad Dermatol Venereol. 2001;15:242-6.

- Friedman SJ, Butler DF. Syringoma presenting as milia. J Am Acad Dermatol. 1987;16:310-4.
- Iglesias M, Serra J, Salleras M, Sola MA, Creus L, Sánchez M, et al. Siringomas diseminados de inicio acral, aparecidos en la octava década. Actas Dermosifiliogr. 1999;90:253-7.
- Salas JC, Palou J, del Río R, Ferrando J. Alopecia cicatricial asociada a estructuras siringoma-like. Actas Dermosifiliogr. 1993;84:517-20.
- Berbis P, Fabre JF, Jancovici E, Privat Y. Late-onset syringomas of the upper extremities associated with a carcinoid tumor. Arch Dermatol. 1989;125:848-9.
- Creamer D, Macdonald A, Briffiths WA. Unilateral linear syringomata. A case report. Clin Exp Dermatol. 1999;24:428-30.
- 7. Sadahira C, Yoneda K, Kubota Y. Elevated levels of serum carcinoembryonic antigen in a patient with eruptive syringoma. J Am Acad Dermatol. 2005; 53:532-3.
- Metze D, Jurecka W, Gebhart W. Disseminated syringomas of the upper extremities. Dermatologica. 1990;180: 228-35.
- Guitart J, Rosenbaum M, Requena L. Eruptive syringoma: a misnomer for a reactive eccrine gland ductal proliferation? J Cutan Pathol. 2003; 30:202-5.
- Frazier CC, Camacho AP, Cockerell CJ. The treatment of eruptive syringoma in an African-American patient with a combination of trichloroacetic acid and CO² laser destruction. Dermatol Surg. 2001;27:489.

Psoriasis at the Site of Healed Herpes Zoster: Wolf's Isotopic Response

F Allegue,^a C Fachal,^b M Romo,^c MI López-Miragaya,^d and S Pérez^d

Secciones de a Dermatología, b Anatomía Patológica, c Hematología, and d Microbiología, Hospital do Meixoeiro-CHUVI, Vigo, Pontevedra, Spain

To the Editor:

A wide variety of dermatological processes can occur at the site of healed herpes zoster, mainly granulomatous processes, lymphomas, pseudolymphomas, and primary skin tumors or metastasis. These conditions occasionally appear in

immunosuppressed patients with neoplasms or human immunodeficiency virus infection, but in other patients there may be no underlying disease. The interval between viral infection and second disease is extremely variable, from days to years. We describe a patient with

paroxysmal nocturnal hemoglobinuria who developed guttate psoriasis lesions on the site of previous herpes zoster.

A 41-year-old man who had undergone allogeneic transplantation of bone marrow for paroxysmal nocturnal hemoglobinuria and received