- Bilen N, Bayramgürler D, Devge C, Bajdas F, Yildiz F, Töre G. Lymphoscintigraphy in yellow nail syndrome. Int J Dermatol. 1998;37:444-6.
- Geyer AS, Onumah N, Uyttendaele, Scher RK. Modulation of linear nail growth to treat diseases of the nail. J Am Acad Dermatol. 2004;50:229-34.
- Pitarch-Bort G, Roche-Gamon E. Síndrome de las uñas amarillas. Piel. 2005;20:530-2.
- Ginarte M, Monteagudo B, Toribio J. Yellow nail syndrome and lung lymphoma. Clin Exp Dermatol. 2004;29:432-3.
- 8. Iqbal M, Rossoff LJ, Marzouk KA, Steinberg HN. Yellow nail syndrome resolution of yellow nails after successful treatment of breast cancer. Chest. 2000;117:1516-8.
- Tosti A, Piraccini BM, Iorizzo M. Systemic itraconazole in the yellow nail syndrome. Br J Dermatol. 2002; 146: 1064-7.
- Arroyo JF, Cohen ML. Improvement of yellow nail syndrome with oral zinc supplementation. Clin Exp Dermatol. 1993;18:62-4.
- 11. Baran, R. The new oral antifungal drugs in the treatment of the yellow nail syndrome. Br J Dermatol. 2002; 147: 180-95.
- 12. Luyten C, Andre J, Walraevens C, De Doncker P. Yellow nail syndrome and onychomycosis. Experience with itraconazole pulse therapy combined with vitamin E. Dermatology. 1996; 192: 406-8.
- 13. Abell E, Samman PD. Yellow nail syndrome treated by intralesional triamcinolone acetonide. Br J Dermatol. 1973;88:200-1.

Radiotherapy-Induced Scalp Angiosarcoma

IM Coronel-Pérez,^a C Cantalejo-Rodríguez,^a A Herrera-Saval,^a C Mesa-Sáenz,^b JJ Ríos-Martín,^c and F Camacho-Martínez^a

^aDepartamento de Dermatología Médico-Quirúrgica y Venereología, Hospital Universitario Virgen Macarena, Sevilla, Spain ^bServicio de Oncología Radioterápica, Hospital Universitario Virgen Macarena, Sevilla, Spain

Departamento de Anatomía Patológica, Hospital Universitario Virgen Macarena, Sevilla, Spain

To the Editor:

We describe a 57-year-old man with multiple basal cell carcinomas on the scalp, where he had undergone radiation therapy in childhood. He consulted for a pearly mass adjacent to a violaceous mass of 5 cm that was poorly defined, indurated, asymptomatic, and with several peripheral nodules (Figure 1), but no local or regional lymph node enlargement. The biopsy showed a basal cell carcinoma and a highly malignant angiosarcoma, with mixed epithelioid and fusiform cell type, high mitotic index, and considerable vascular invasion (Figure 2). Immunohistochemistry showed strong positivity for CD31 (Figure 3), partial for cytokeratins, and low for CD34 and VIII antigen. The computed tomography scans and magnetic resonance imaging revealed infiltration of the subcutaneous cellular tissue and a lesion in the left frontoparietal lobe, the nature of which could not be determined, as the patient declined angiography. Biopsies of the underlying bone and cerebral parenchyma showed no evidence of infiltration. Surgery and local radiation therapy were performed. However, at

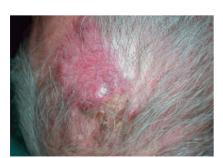

Figure 1. Violaceous, indurated, and poorly delimited lesion, with peripheral nodules, in the left parietal region of the scalp.

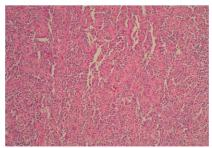

Figure 2. Hematoxylin-eosin stain. Anastomosed, dilated vascular channels with proliferation of atypical endothelial cells.

2 months, new nodules appeared on the scalp as well as enlarged retroauricular lymph nodes; these were treated by local radiation therapy. Pulmonary metastases have appeared recently, and the patient is undergoing systemic chemotherapy at the time of writing.

Angiosarcoma is a rare malignant tumor. A third of these tumors occur in the skin, with a predisposition for superficial soft tissues.¹ The condition is more common in older white men. Lymphedema, chronic radiodermatitis, and immunosuppression are related factors.

The pathogenesis is unknown, although it appears to have a multifocal origin in the lymphatic vessels. As occurs with basal cell carcinomas, gene mutations have been found in the gene for p53, which would induce overexpression of vascular endothelial growth factor.^{2,3}

Angiosarcoma can display 4 clinical presentations: idiopathic angiosarcoma of the scalp and face, angiosarcoma associated with chronic lymphedema, angiosarcoma secondary to radiation therapy, and primary angiosarcoma of the breast. Initially, all of these types

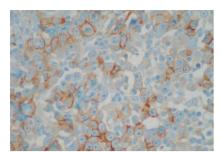

Figure 3. Immunohistochemistry: CD31-positive.

appear as asymptomatic reddishviolaceous lesions that resemble inflammation or ecchymosis. During progression, ulcers that bleed easily and fast-growing nodules appear.

Histology reveals proliferation of atypical endothelial cells with papillary projections toward the lumen; these form irregular vascular channels with a tendency to anastomose, lined by one or more cell layers. The tumor cells infiltrate, dissecting the collagen fibers and adipose tissue. Weibel-Palade bodies are absent and the markers CD31, CD34, Factor VIII-related antigen, and *Ulex europaeus* agglutinin are positive.⁴

Radiation-induced angiosarcoma is the least common form and has been described after treatment of both tumors and benign diseases. The latency period is 12 and 23 years, respectively.⁵ Angiosarcoma of the scalp accounts for more than 50% of all angiosarcomas, irrespective of previous history of irradiation. Only 1 case similar to ours has been reported, in which a woman was diagnosed with an angiosarcoma 80 years after she received radiation therapy for tinea in childhood, with several previous basal cell carcinomas.⁶

Mean survival is low, and tumor size at diagnosis is the main prognostic factor. There are no treatment protocols. Surgery associated with postoperative radiation therapy is the treatment of choice in small tumors, although poorly defined margins will hinder treatment. Advanced stages are treated using radiation therapy,⁷ palliative chemotherapy,^{8,9} or immunotherapy, either alone¹⁰ or in combination.¹¹

References

- Caldwell JB, Ryan MT, Benson PM, James WD. Cutaneous angiosarcoma arising in the radiation site of a congenital hemangioma J Am Acad Dermatol. 1995;33:865-70.
- Naka N, Tomita Y, Nakanishi H, Araki N, Hongyo T, Ochi T, et al. Mutations of p53 tumor-suppressed gene in angiosarcoma. Int J Cancer. 1997;71: 952-55.
- Krump-Konvalinkova V, Kleideiter E, Friedrich U, Klotz U, Kirkpatrick J. Tumorigenic conversion of endothelial cells. Exp Mol Pathol. 2003;75:154-59.

- Ohsawa M, Naka N, Tomita Y, Kawamori D, Kanno H, Aozasa K. Use of immunohistochemical procedures in diagnosing angiosarcoma. Cancer. 1995; 75:2867-74.
- Goette DK, Detlefs RL. Postirradiation angiosarcoma. J Am Acad Dermatol. 1985;12:922-26.
- Stone NM, Holden CA. Postirradiation angiosarcoma. Clin Exp Dermatol. 1997;22:46-7.
- 7. Sasaki R, Soejima T, Kishi K, Imajo Y, Hirota S, Kamiconya N, et al. Angiosarcoma treated with radiotherapy: impact of tumor type and size on outcome. Int J Radiat Oncol Biol Phys. 2002;52:1032-40.
- Eiling S, Lishner S, Busch JO, Rothaupt D, Christophers E, Hauschild A. Complete remission of a radioresistant cutaneous angiosarcoma of the scalp by systemic treatment with liposomal doxorrubicin. Br J Dermatol. 2002;147:150-3.
- Fata E, O'Reilly E, Ilson D, Pfister D, Leffel D, Kelsen DP, et al. Paclitaxel in the treatment of patients with angiosarcoma of the scalp or face. Cancer. 2000;86:2034-7.
- Ohguri T, Imada H, Nomoto S, Hashimoto H, Tokura Y, Nakamura K, et al. Angiosarcoma of the scalp treated with curative radiotherapy plus recombinant interleukin-2 immunotherapy. Int J Radiat Oncol Biol Phys. 2005; 61:1446-53.
- Miura H, Inui S, Sakai H, Nobushige H, Itami S, Yoshikawa K. Angiosarcoma of scalp treated with OK-432 and rIL-2. Int J Dermatol. 2002;41:286-88.

Classic Disseminated Histoplasmosis with Cutaneous Involvement

JR Ferreres,^a A Jucglà,^a A Moreno,^b and J Peyrí^a

^aServicio de Dermatología, Hospital Universitario de Bellvitge, Barcelona, Spain
^bServicio de Anatomía Patológica, Hospital Universitario de Bellvitge, Barcelona, Spain

To the Editor:

Classical histoplasmosis is a fungal infection caused by *Histoplasma capsulatum* var *capsulatum*, most often seen in the United States, Central America, and Southeast Asia.

We describe a 42-year-old patient with human immunodeficiency virus

(HIV) infection from Ecuador who had been residing in Spain for the past 3 years. He consulted for fever, toxic syndrome, and cough that began 2 months earlier.

The physical examination revealed erythematous violaceous papules on the face (Figure 1), fever of 39°C, and enlarged liver and spleen, but no other findings of interest. The laboratory workup revealed pancytopenia, elevated transaminase levels, and a CD4 count of 111/mm³. The tuberculin intradermal reaction test (purified protein derivative) was negative. A diffuse, bilateral reticular-nodular pattern was seen on