



Full English text available at www.actasdermo.org



CASE AND RESEARCH LETTER

[Translated article] Shellac: A Retrospective Analysis of Our 5-Year Experience With This Problematic Allergen

Shellac: un alérgeno problemático. Experiencia durante un periodo de 5 años

To the Editor,

Shellac is the purified form of a resin produced by the female lac bug, *Kerria lacca*. It is widely used in the wood, cosmetics, food, and pharmaceutical industries.^{1–3} It is precisely the ubiquitous nature of shellac that makes it difficult to interpret positive results in patch tests.²

In order to determine the relevance of positive results to shellac and their clinical correlation, we retrospectively reviewed positive results to this allergen over a 5-year period (2016-2020) in our contact dermatitis unit. All patients were assessed using the standard series of the Spanish Contact Dermatitis and Skin Allergy Research Group (Grupo Español de Investigación en Dermatitis de Contacto y Alergia Cutánea [GEIDAC]) and a cosmetics series (Chemotechnique). Furthermore, depending on the clinical setting, we used specific series and the patient's own products. We recorded patient-related variables (age, sex, association with profession, and diagnosis of atopic dermatitis), as well as the allergens evaluated, the patch test results (positive allergens and their relevance), and the distribution of lesions in the individual patient. During the study period, we assessed 1093 patients, of whom 176 were tested with shellac-containing cosmetics series, yielding 21 positive results. One-third (33%) of the shellac-positive patients were involved in household chores and 23.8% in health care. Table 1 shows the MOAHLFA index of the 21 shellac-positive patients and of the whole sample. The reaction was weak (+) in 16 of the 21 patients (76%) (Fig. 1A) and more intense (++) in the remaining 5 (24%) (Fig. 1B). Doubtful responses (+?) were not recorded owing to their high frequency. Shellac generated the sole positive result in only 2 patients.

DOI of original article: https://doi.org/10.1016/j.ad.2022.06.017

https://doi.org/10.1016/j.ad.2022.06.022

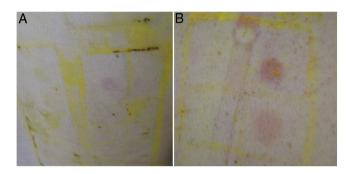

Figure 1 (A) Example of a weak positive reaction (+) to shellac. (B) Example of a positive reaction (++) to shellac. This is the positive reaction seen in the upper quadrant; the lower quadrant corresponds to a reaction (+) to gallate mix.

Other commonly detected allergens in these patients were nickel (8 patients), gold (4 patients), and Kathon CG, methylisothiazolinone, and linalool (3 patients). The clinical manifestations of shellac-positive patients were facial dermatitis in 11 cases, desquamative cheilitis in 4, exclusively palpebral dermatitis in 2, and disseminated eczematous lesions on the face, hands, and axillae in 1 case. The patch test results were considered relevant (present relevance) in only 1 of the 21 shellac-positive patients (4.7%). This relevance was established after revising the components of the patient's own products and verifying the progress of eczema in the clinical history once the patient had avoided the allergy.

Traditionally, shellac has had several applications. In the food industry (food additive E-904), its uses include food packaging, food-safe resin, biodegradable films, emulsifiers, and foaming agents.³ In health care, it can be found in dental molds and drug packaging. In the cosmetic industry, its properties as a film-forming agent, emollient, and adhesive have enabled it to be used as lipstick, mascara, eyeliner, spray, lacquer, and hair dye. Specifically, most cases of allergic contact dermatitis caused by shellac have been associated with lipstick, mascara, and eyeliner.¹ The symptoms reported in these cases typically manifest as facial dermatitis or erosive cheilitis.⁴⁻⁷

The shellac-positive patients in our study also consulted mainly for cheilitis and palpebral or facial eczema. However, in our experience, it proved problematic in most cases to confirm the definitive relevance of this positive result

0001-7310/© 2022 AEDV. Published by Elsevier España, S.L.U. This is an open access article under the CC BY-NC-ND license (http:// creativecommons.org/licenses/by-nc-nd/4.0/).

	Patients with positive results to shellac <i>N</i> = 21	%	Total no. of patients assessed N = 1093	%
Μ	1	4.76	349	31.93
0	1	4.76	37	3.39
А	3	1.43	170	15.55
Н	3	1.43	398	36.41
L	0	0	101	9.24
F	21	100	262	23.97
А	18	85.71	834	76.30

 Table 1
 MOAHLFA Index for Patients With Positive Reactions to Shellac and for all Patients Assessed During the Same Study

 Period (2016–2020).

Abbreviation: MOAHLFA, male, occupational dermatitis, atopic dermatitis, hand dermatitis, leg dermatitis, face dermatitis age (>40 y).

owing to various factors. First, a high percentage of the responses were weak (76%). Second, this allergen was ubiquitous. Third, it was considerably difficult to obtain the exact composition of the patients' own products, since very often they only brought lipstick or eyeshadow, with no data on the ingredients. Lastly, almost all the patients (19/21) were concomitantly sensitized to other allergens that could potentially cause similar symptoms. Therefore, given the high proportion of weak or doubtful responses, shellac should be considered a problematic allergen (ratio of positive results [quotient of mild allergic responses divided by total allergic responses $\times 100] \ge 55\%$).⁸

We require prospective studies that systematically include this allergen in order to clarify both the effectiveness of its use in patch tests and its present relevance, as well as its true role in patients with symptoms of facial and palpebral dermatitis or cheilitis.^{7,9} In fact, shellac has been included among the components of the extended standard GEIDAC series.¹⁰ We expect that the analysis of data from the Spanish Contact Dermatitis Registry (REIDAC) will go some way to clarifying these issues.

Conflict of Interests

The authors declare that they have no conflict of interest.

References

- 1. Das S, Jacob SE. Shellac. Dermatitis. 2011;22, http://dx.doi.org/10.2310/6620.2011.10091.
- Veverka KK, Killian JM, Yiannias JA, Hall MR, Drage LA, Davis MDP. Shellac: a tertiary care center experience. Dermatitis. 2018;29, http://dx.doi.org/10.1097/DER.00000000000394.
- Yuan Y, He N, Xue Q, Guo Q, Dong L, Haruna MH, et al. Shellac: a promising natural polymer in the food industry. Trends Food Sci Technol. 2021;109, http://dx.doi.org/10.1016/j.tifs.2021.01.031.

- Warshaw EM, Voller LM, Maibach HI, Zug KA, DeKoven JG, Atwater AR, et al. Eyelid dermatitis in patients referred for patch testing: retrospective analysis of North American Contact Dermatitis Group data, 1994–2016. J Am Acad Dermatol. 2021;84, http://dx.doi.org/10.1016/j.jaad.2020.07.020.
- Huang CX, Yiannias JA, Killian JM, Shen JF. Seven common allergen groups causing eyelid dermatitis: education and avoidance strategies. Clin Ophthalmol. 2021;2021:15, http://dx.doi.org/10.2147/OPTH.S297754.
- 6. Orton DI, Salim A, Shaw S. Allergic contact cheilitis due to shellac. Contact Dermatitis. 2001;44, http://dx.doi.org/10.1034/j.1600-0536.2001.440409-5.x.
- 7. Gallo R, Marro I, Pavesi A. Allergic contact dermatitis from shellac in mascara. Contact Dermatitis. 2005;53, http://dx.doi.org/10.1111/j.0105-1873.2005.0670f.x.
- Warshaw EM, Nelsen DD, Sasseville D, Belsito DV, Maibach HI, Zug KA, et al. Positivity ratio and reaction index: patchtest quality-control metrics applied to the North American Contact Dermatitis Group database. Dermatitis. 2010;21, http://dx.doi.org/10.2310/6620.2010.09092.
- García-Gavín J, Mercader P, Descalzo MA, Garcia-Doval I, Silvestre JF, Sánchez-Pérez J, et al. Efficiency in patch testing: the number needed to test to get one relevant result as a new approach in the evaluation of baseline series. Br J Dermatol. 2020;183, http://dx.doi.org/10.1111/bjd.18975.
- Hervella-Garcés M, García-Gavín J, Silvestre-Salvador JF. Actualización de la serie estándar española de pruebas alérgicas de contacto por el Grupo Español de Investigación en Dermatitis de Contacto y Alergia Cutánea (GEIDAC) para 2016. Actas Dermosifiliogr. 2016;107, http://dx.doi.org/10.1016/j.ad.2016.04.009.
- J. Gimeno Castillo*, P. Rosés Gibert, A. Menéndez Parrón, R. González Pérez

Departamento de Dermatología, Hospital Universitario Araba, Vitoria-Gasteiz, Álava, Spain

* Corresponding author.

E-mail address: javiergimenocastillo@gmail.com (J. Gimeno Castillo).