

ACTASDermo-Sifiliográficas

Full English text available at www.actasdermo.org



CASE AND RESEARCH LETTER

[Translated article] Atypical Fibroxanthoma and Pleomorphic Dermal Sarcoma: A Two-Center Retrospective Study of 74 Cases



Fibroxantoma atípico y sarcoma pleomórfico dérmico: estudio bicéntrico retrospectivo de 74 casos

To the Editor.

Atypical fibroxanthoma (AFX) and pleomorphic dermal sarcoma are rare mesenchymal tumors. 1-4 Historically, the classification of these tumors was based on a changing and imprecise terminology, which has made them difficult to study, and until recently, little data was available regarding their potential aggressiveness.^{2,5} In 2012, the term pleomorphic dermal sarcoma (PDS) was coined to describe dermal tumors without clear cell differentiation and with histologic characteristics similar to those of AFX, but with clinical and/or histologic characteristic of aggressiveness. 1,2,4 The presence of necrosis, lymphovascular or perineural invasion, and/or evident invasion of the subcutaneous cell tissue are the defining histopathology criteria for PDS. 1,2,4 Currently, AFX and PDS tend to be considered as part of the same spectrum, with very similar general epidemiologic and histologic characteristics, but with different clinical behavior and aggressiveness.^{3,6} In this study, we review 43 cases of AFX and 31 cases of PDS diagnosed and treated between 2005 and 2020 at Instituto Valenciano de Oncología and Hospital Clínico Universitario, Valencia, Spain, with the objective of identifying the differences in the clinical and pathologic characteristics and the behavior of the 2 tumors. The clinical and histologic characteristics assessed are shown in the supplemental material (supplemental Tables 1-4), together with the statistical analyses performed. In all cases, the absence of a defined line of cellular differentiS100, desmin, pan-cytokeratin (CKAE1-AE3), and CD34. In some cases, additional staining was also performed, including CD10, CD31, and smooth-muscle actin (SMA). Seventy (94.6%) of the cases were men, with a mean age of 79.5 years. A total of 97.3% of the patients had a past history of chronic exposure to sunlight and the most common location of the tumor was the scalp (58.1%). The median size of the lesions was 15 mm in diameter (range, 5-60 mm). Median time between appearance of the lesion until diagnosis was 3 months (range, 1-48 mo). In terms of the general clinical and epidemiologic characteristics, we found no significant differences between the 2 tumors with regard to distribution by sex, age, location of the tumor, or by time until diagnosis. The median size of the AFX was 13.5 mm, whereas that of the PDS was 23 mm (P < .001) (Table 1). No significant differences were observed between AFX and PDS with regard to tumor growth pattern, degree of cell pleomorphism, predominant cell type, number of mitoses, ulceration, degree of inflammation, predominant location of the inflammatory infiltrate, and predominant inflammatory cell type. The median tumor thickness of the PDS (7.2 mm) was significantly greater than that of the AFX (4.1 mm). Furthermore, we found significant differences in the maximum invasion area and presence of necrosis, lymphovascular invasion, perineural invasion, and invasion of the subcutaneous cell tissue (Table 1). In total, 18 cases (24.3%) recurred after the initial treatment, of which 4 (22.2%) were AFX and 14 (77.8%) were PDS. Eight cases (10.8%) were locally advanced at some point in the course of the tumor - all of these were PDS (Fig. 1). The median follow-up time was 16 months (range, 1–228 mo). Four cases (5.4%) presented metastasis (1 lymph node, 2 lung, and 1 lung and brain) and 3 patients (4.1%) died as a result of the disease, all of whom had PDS. Finally, we performed a survival analysis using the Kaplan-Meier estimator and found significant differences between the 2 tumors: disease-free survival after 2 years was 88.2% for AFX, compared to 46.7% for PDS (hazard ratio, 6.1; HR 95% CI, 2.017-18.753; logrank

ation was confirmed, requiring an absence of staining with

Due to the historical confusion that has surrounded the classification of these tumors, the behavior and true potential aggressiveness of AFX and PDS were relatively unknown until recently.^{2-4,7} Some years ago, the term AFX was used to denote cutaneous tumors, including those with

DOI of original article: https://doi.org/10.1016/j.ad.2021.09.008

P < .001) (Fig. 2).

Table 1 Clinical and Pathologic Characteristics That Showed Differences Between Atypical Fibroxanthoma and Pleomorphic Dermal Sarcoma.

Characteristic	AFX	PDS
Tumor size, mm	Mean, 14.5 Median, 13.5	Mean, 25.2 Median, 23
Tumor thickness, mm	Mean, 4.04 Median, 4.1	Mean, 7.7 Median, 7.2
Maximum invasion	Dermis	1 dermis 17 SCT
area		9 galea
		aponeurotica 3 cartilage
		1 muscle
Necrosis	None	10/31
Vascular invasion	None	12/31
Perineural infiltration	None	10/31
Infiltration of SCT	None	30/31
Recurrence	None 39	None 17
	1 relapse 3	1 relapse 5
	More than 1	More than 1
	relapse 1	relapse 9
DFS after 2 y	88.2%	46.7%

Abbreviations: AFX indicates atypical fibroxanthoma; DFS, disease-free survival; PDS, pleomorphic dermal sarcoma; SCT, subcutaneous cell tissue.

subdermal extension, and several cases of AFX with locoregional and systemic metastasis were described. 1-3,7 More recent reviews, however, have clarified the fact that, today, those tumors would be diagnosed as PDS

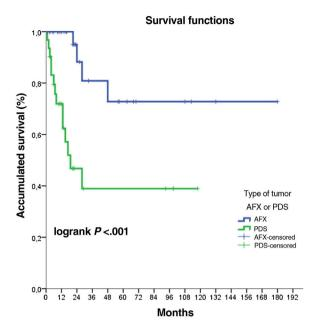

Figure 2 Estimated disease-free survival based on tumor type (atypical fibroxanthoma [AFX] or pleomorphic dermal sarcoma [PDS]): disease-free survival after 2 years was 88.2% for AFX, compared to 46.7% for PDS (hazard ratio, 6.1; logrank P < .001).

or even as mesenchymal tumors of nondermal origin.³ Since the introduction of the term PDS, the publication of well-defined series of AFX and PDS has allowed for better characterization of the behavior of these tumors. Using strict diagnostic criteria, AFX has eminently benign clinical behavior, whereas PDS may present local aggressiveness in a

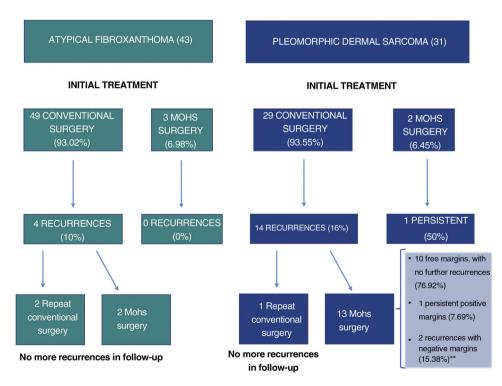

Figure 1 Flow diagram illustrating the management of cases of atypical fibroxanthoma and pleomorphic dermal sarcoma in the study.

not insignificant proportion of cases, and may even present distant metastasis. 1-3,5,8,9 Nevertheless, the risk factors that make it possible to predict a worse outcome have not been identified and no broad consensus exists to date regarding treatment and follow-up of these tumors.^{3,7} In the treatment of AFX. Mohs surgery is superior to conventional surgery. 10 but sufficient data are not yet available in PDS (although recent studies suggest that Mohs surgery may be more useful). In our series, in line with the available literature, we found no differences between the general clinical and pathologic characteristics of the 2 tumors but we did find differences in those characteristics linked to aggressiveness (tumor size, tumor thickness, percentage of recurrences). A considerable percentage of PDS cases recurred after treatment with conventional surgery (Fig. 1) and diseasefree survival after 2 years was significantly higher for AFX. In conclusion, we present a broad and well-characterized series of AFX and PDS, which highlight the general clinical and pathologic similarities between the 2 tumors and their different behavior and potential aggressiveness.

Appendix A. Supplementary data

Supplementary data associated with this article can be found, in the online version, at doi:10.1016/j.ad.2022.05.007.

References

- Miller K, Goodlad JR, Brenn T. Pleomorphic dermal sarcoma adverse histologic features predict aggressive behavior and allow distinction from atypical fibroxanthoma. Am J Surg Pathol. 2012;36:1317-26, http://dx.doi.org/10. 1097/PAS.0b013e31825359e1.
- Tardio JC, Pinedo F, Aramburu JA, Suárez-Massa D, Pampín A, Requena L, et al. Pleomorphic dermal sarcoma: a more aggressive neoplasm than previously estimated. J Cutan Pathol. 2016;43:101–12, http://dx.doi.org/10.1111/cup.12603.
- Iglesias-Pena N, Martínez-Campayo N, López-Solache L. Relation between atypical fibroxanthoma and pleomorphic dermal sarcoma: histopathologic features and review of the literature. Actas Dermosifiliogr. 2020;112:392–405, http://dx.doi.org/10.1016/j.ad.2020.11.018.

- Brenn T. Pleomorphic dermal neoplasms: a review. Adv Anat Pathol. 2014;21:108-30, http://dx.doi.org/10. 1097/PAP.00000000000000009.
- Iglesias-Pena N, López-Solache L, Martínez-Campayo N, Meilán-Sánchez I, Yebra-Pimentel MT, Balboa-Barreiro V, et al. Incidence rate and clinicopathological features of 62 atypical fibroxanthomas in a North-Western Spanish population. Aust J Dermatol. 2019;61:e22-7, http://dx.doi.org/10.1111/ajd.13102.
- Ríos-Viñuela E, Serra-Guillén C, Llombart B, Requena C, Nagore E, Traves V, et al. Pleomorphic dermal sarcoma: a retrospective study of 16 cases in a dermato-oncology centre and a review of the literature. Eur J Dermatol. 2020;30:545–53, http://dx.doi.org/10.1684/ejd.2020.3875.
- 7. Soleymani T, Aasi SZ, Novoa R, Hollmig ST. Atypical fibroxanthoma and pleomorphic dermal sarcoma: updates on classification and management. Dermatol Clin. 2019;37:253–9, http://dx.doi.org/10.1016/j.det.2019.02.001.
- Persa OD, Loquai C, Wobser M, Baltaci M, Dengler S, Kreuter A, et al. Extended surgical safety margins and ulceration are associated with an improved prognosis in pleomorphic dermal sarcomas. J Eur Acad Dermatol Venereol. 2019;33:1577–80, http://dx.doi.org/10.1111/jdv.15493.
- Mentzel T, Requena L, Brenn T. Atypical fibroxanthoma revisited. Surg Pathol Clin. 2017;10:319–35, http://dx.doi.org/10.1016/j.path.2017.01.007.
- Tolkachjov SN, Kelley BF, Alahdab F, Erwin PJ, Brewer JD. Atypical fibroxanthoma: systematic review and meta-analysis of treatment with Mohs micrographic surgery or excision. J Am Acad Dermatol. 2018;79, http://dx.doi.org/10.1016/j.jaad.2018.06.048, 929-934.e6.
- E. Ríos-Viñuela a,*, M. Pons Benavent b, C. Monteagudo c, E. Nagore a, O. Sanmartín a
- ^a Servicio de Dermatología, Fundación Instituto Valenciano de Oncología, Valencia, Spain
- ^b Servicio de Dermatología, Hospital Clínico Universitario, Valencia, Spain
- ^c Servicio de Anatomía Patológica, Hospital Clínico Universitario, Valencia, Spain
- * Corresponding author.

E-mail address: elisariosvi@hotmail.com (E. Ríos-Viñuela).