



Full English text available at www.actasdermo.org



PRACTICAL DERMOSCOPY

Dermoscopy for the Diagnosis of Palmar Lichen Nitidus



Dermatoscopia para el diagnóstico de liquen nítido palmar

Case problem

A male in his 20s presented with a 1-month history of itchy red patches over both his palms. Examination revealed multiple, non-tender erythematous plaques and pale papules (Fig. 1). On close inspection, few plaques over the fingers had a purpuric element interspersed with tiny skin-colored papules and minimal scaling. There were no similar skin lesions elsewhere on the body.

Dermoscopy

Images – Polarized dermoscopy examination showed multiple yellowish plugs within oval pits and empty depressions with peripheral scaling distributed over palms along the dermatoglyphics in a back ground of erythema (Fig. 2). Higher magnification showed areas of punctate hemorrhages also (Fig. 3).

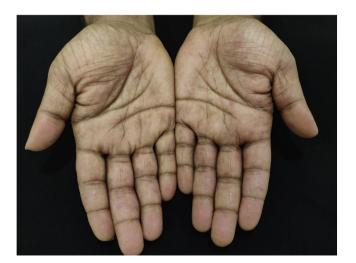

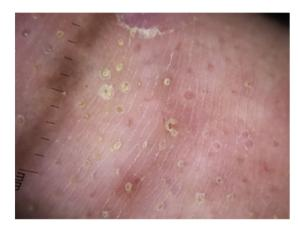

Figure 2 Dermoscopic image showing oval depressions and pits filled with yellowish plugs, peripheral scaling, linear vessels in a background erythema.

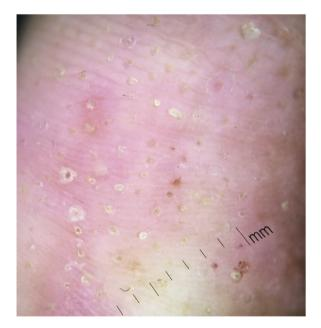

Figure 3 Dermoscopic image showing finger lesions with punctate hemorrhages along with pits.

What is the diagnosis?

Figure 1 Clinical image of both palms showing erythematous patches.

https://doi.org/10.1016/j.ad.2022.01.037

0001-7310/© 2022 AEDV. Published by Elsevier España, S.L.U. This is an open access article under the CC BY-NC-ND license (http:// creativecommons.org/licenses/by-nc-nd/4.0/).

Lichen Nitidus of Palms

Comment

Lichen nitidus is an uncommon dermatosis characterized by discrete, minute, skin-colored, or pale-colored monomorphic shiny papules. Children and young adults are most often affected. The trunk and external genitalia are commonly involved sites. Lesions may be pruritic or asymptomatic. Dermoscopic features include ill-defined hypopigmentation or white structureless areas without skin markings. Diffuse erythema with linear vessels is present within the lesion with peripheral scaling. The presence of a brown shadow inside the white areas has also been described.¹ Histopathology examination is confirmatory with a typical '*claw clutching a ball*'' appearance due to lymphohistiocystic infiltrate enclosed by acanthotic rete ridges.²

Palms, soles, mucosa, and nails are only rarely affected, and isolated palmar involvement is rarer still. Palmar lesions can be hard to differentiate from eczema, pompholyx, perforating type of lichen planus, and porokeratotic eccrine and ostial dermal duct nevus (PEODDN).³

Dermoscopy showed multiple oval depressions and pits with yellowish plugs along the dermatoglyphics of the palm in a background of erythema (Fig. 2). There was circumferential scaling and short linear vessels in some areas. Some foci had areas of punctate hemorrhages as well (Fig. 3). These findings agreed with the dermoscopic features previously described in palmar lichen nitidus.⁴ The diagnosis

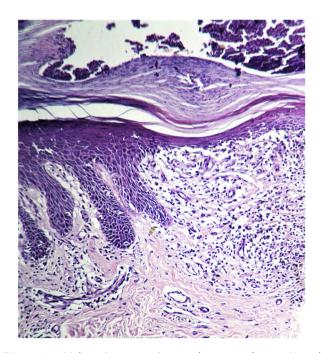

Figure 4 Light microscopy image shows parakeratosis and supra-papillary thinning. Rete ridges are elongated and acanthotic, enclosing lymphohistiocytic infiltrate and dilated capillaries. (hematoxylin–eosin, original magnification $\times 10$).

was confirmed by histopathology examination of biopsy sample from a finger lesion (Fig. 4). Parakeratosis, thinning of supra-papillary plate and loss of granular layer was seen. The elongated and acanthotic rete ridges enclosed circumscribed collection of lymphohistiocytic infiltrate which give rise to the yellowish areas seen on dermoscopy. Dilated capillaries were also present in the dermis which can contribute to the background erythema. Punctate hemorrhages on dermoscopy can be secondary to scratching of the lesions.

In contrast, cases of pompholyx show only featureless areas and vesicles on dermoscopy.⁵ Lichen planus lesions invariably have a violaceous hue and Wickham's striae even when presenting as hyperkeratotic pitted plaques. Adultonset PEODDN may also affect the palms, but the classical dermoscopic description is of white pinhead sized lesions over an erythematous background.⁶

Lichen nitidus on palms can be difficult to diagnose, especially in adults, and dermoscopy can be a useful auxiliary tool.

References

- Jakhar D, Grover C, Kaur I, Sharma S. Dermatoscopic features of lichen nitidus. Pediatr Dermatol. 2018:1–2, http://dx.doi.org/10.1111/pde.13576. Epub 2018 Jun 26.
- Qian G, Wang H, Wu J, Meng Z, Xiao C. Different dermoscopic patterns of palmoplantar and nonpalmoplantar lichen nitidus. J Am Acad Dermatol. 2015;73:e101-3, http://dx.doi.org/10.1016/j.jaad.2015.06.024.
- Podder I, Mohanty S, Chandra S, Gharami RC. Isolated palmar lichen nitidus – a diagnostic challenge: first case from Eastern India. Indian J Dermatol. 2015;60:308–9, http://dx.doi.org/10.4103/0019-5154.156398.
- Cheng C-Y, Chiu C-S, Huang Y-H. Palmar purpuric lichen nitidus—clinicopathological and dermoscopic findings. Dermatol Sin. 2013;31:137–9, http://dx.doi.org/10.1016/j.dsi.2012.09.006.
- Behera B, Kumari R, Gochhait D, Ayyanar P. Unilateral pompholyx in a patient of anterior horn disease: an unusual presentation. Dermatol Pract Concept. 2021;11:e2021047, http://dx.doi.org/10.5826/dpc.1103a47, eCollection 2021 Jul.
- Alomran H, Kanitakis J. Adult-onset porokeratotic eccrine ostial and dermal duct nevus: dermatoscopic findings and treatment with tazarotene. Dermatol Online J. 2020;26, http://dx.doi.org/10.5070/d3262047423, 13030/qt1tf94054. Published 2020 Feb 15.

P. Jayasree^{a,*}, F. Kaliyadan^{b,c}, K.T. Ashique^c

^a Consultant Dermatologist, Medical Trust Hospital, Cochin, Kerala, India ^b Professor, Sree Narayana Institue of Medical

Sciences, Cochin, Kerala, India

^c Medical Director & Senior Consultant Dermatologist, Amanza Skin Clinic, Perinthalmanna, Kerala, India

* Corresponding author.

E-mail address: dr.jayasree@medicaltrusthospital.in (P. Jayasree).