648 CARTAS CIENTÍFICO-CLÍNICAS

- Helm KF, Menz J, Gibson LE, Dicken CH. A clinical and histopathologic study of granulomatous rosacea. J Am Acad Dermatol. 1991;25:1038

  –43.
- Cribier B, Lieber-Mbomeyo A, Lipsker D. Clinical and histological study of a case of facial Afro-Caribbean childhood eruption (FACE). Ann Dermatol Venereol. 2008;125: 663–7.
- 11. Misago N, Nakafusa J, Narisawa Y. Childhood granulomatous periorificial dermatitis: lupus miliaris disseminatus faciei in children? J Eur Acad Dermatol. 2005;19:470–3.
- Marchell R, Thiers B, Judson M. Sarcoidosis. En: Wolff K, Godsmith L, Katz S, Gilchrest B, Paller A, Leffell D. Fitzpatrick's Dermatology in general medicine. McGraw Hill; 2008. p. 1484–92.

doi:10.1016/j.ad.2010.02.011

V. Monsálvez<sup>a,\*</sup>, R. Chico<sup>a</sup>, A. Ballen<sup>b</sup> y C. Postigo<sup>a</sup>

<sup>a</sup>Servicio de Dermatología, Hospital 12 de Octubre, Madrid, España

<sup>b</sup>Servicio Anatomía Patológica, Hospital 12 de Octubre, Madrid, España

\*Autor para correspondencia.

\*Correo electrónico: monsalvezhonrubia@hotmail.com
(V. Monsálvez).

## Linear Basal Cell Carcinoma Carcinoma basocelular lineal

### To the Editor:

Linear basal cell carcinoma was first described by Lewis<sup>1</sup> in 1985 as a rare morphological variant of basal cell carcinoma. Since that time, 35 cases have been reported in the literature. The most common site is the periocular region.<sup>2,3</sup>

We report a new case of linear basal cell carcinoma, in which the clinical diagnosis was based on physical examination and dermoscopy and was confirmed by histological study. We review the current literature on linear basal cell carcinoma and discuss its principal features.

The patient, a 42-year-old woman, came to our department for a slowly enlarging, linear pigmented lesion on the right lower eyelid that had appeared one year earlier. She had skin phototype IV. There was no history of trauma or of a previous lesion at that site.

On physical examination there was a linear pigmented lesion measuring  $1.5 \times 0.4$  cm. The lesions had a pearly border and central scarring (Figure 1).

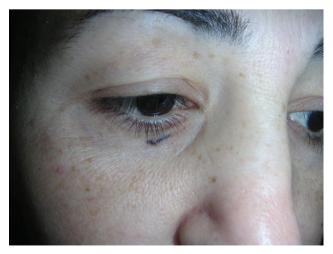

Figure 1 Linear pigmented lesion on the right lower eyelid.

Dermoscopy revealed the absence of a pigmented network pattern and the presence of a specific BCC dermoscopy pattern: multiple blue-gray ovoid nests, arborizing telangiectatic vessels with a feathery appearance, and slight ulceration (Figure 2). The diagnosis of BCC was confirmed by histological study of a punch biopsy (Figure 3A).

The lesion was removed by simple excision, with primary closure of the wound. The surgical margins were free of tumor cells (Figure 3B). Pigmentation was present in tumor and in the stroma (Figure 3C). After 4 years of follow-up there has been no recurrence.

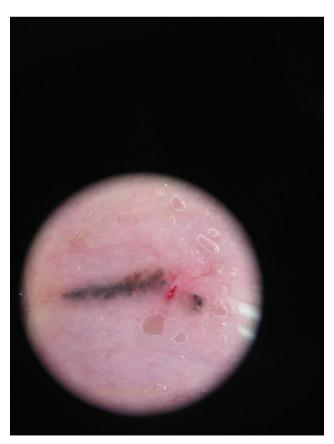

Figure 2 Dermoscopic aspect.

CARTAS CIENTÍFICO-CLÍNICAS 649

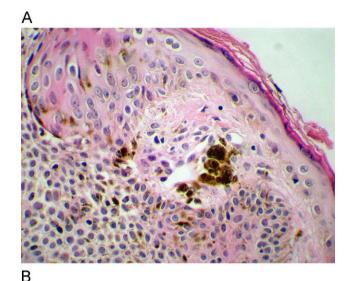

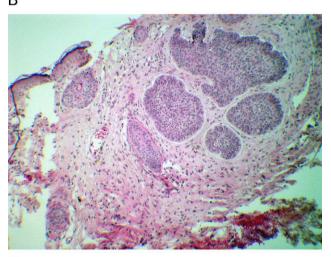

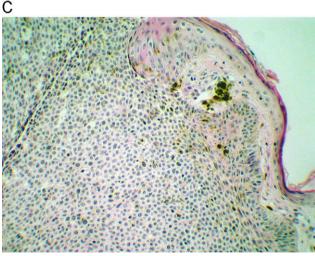

Figure 3 (A) Superficial and pigmented basal cell carcinoma (hematoxylin–eosin,  $\times$  400). (B) Nodular basal cell carcinoma (hematoxylin–eosin,  $\times$  250). (C) Pigmentation in tumor and in stoma of basal cell carcinoma (hematoxylin–eosin,  $\times$  400).

In 1985, Lewis<sup>1</sup> reported a new clinical subtype of basal cell carcinoma in a patient with a 20 mm linear pigmented lesion on the left cheek. Five years later he reported a

further 4 cases.<sup>4</sup> Since then, 33 cases of linear basal cell carcinoma have been reported as a distinct morphological entity.<sup>3,5</sup> In 2007, Pardavilla et al.<sup>3</sup> reported 2 more patients with this lesion, bringing the total to 35. We report a new case of linear basal cell carcinoma.

Some authors believe that linear basal cell carcinoma has specific clinical and histological features and can be regarded as a distinct entity. Mavrikakis et al.<sup>5</sup> more objectively define linear BCC as a lesion that appears to extend preferentially in one direction, resulting in a lesion with relatively straight borders and with a length much greater than the width (ratio of 3:1). Histologically, it may vary from a predominantly nodular to an aggressive subtype.

Linear basal cell carcinoma occurs in equal proportions in men and women, in an age range from 40 to 87 years, though more than 92% of patients were aged over 60 years. The periocular area was the site most commonly affected (17 of the 35 cases), with the majority occurring on the lower eyelid or cheek (as in our case). The second most common site was the neck, followed by the trunk, lower face, and inguinal skin crease. 2,5

Some of the mechanisms that have been suggested to explain this mode of growth include limitation of lateral spread of the lesion by dermal fibrosis or interactions of the stroma with the Langer lines (3). Other authors have speculated on the possibility of a Koebner phenomenon, based on its linear patterns and the fact that these tumors are oriented along the tension lines of the skin. However, there have only been 3 patients with a history of trauma among the 35 cases reported. The Koebner phenomenon cannot be implicated in our case as there was no history of trauma.

Scott and Menzies<sup>7</sup> described the dermoscopic features of pigmented basal cell carcinoma. They stated that the diagnosis of a pigmented BCC required absence of the negative feature of a pigmented network and the presence of one or more of the following 6 positive features: large, blue-gray ovoid nests; multiple blue-gray globules; maple leaf-like areas; spoke wheel areas; ulceration; and arborizing "tree-like" vessels. In our case there were 3 positive features and the negative element was absent. The feather-like images were a new finding in this linear basal cell carcinoma and we would suggest that this could be included in the dermoscopic diagnosis of linear BCC.

The most common histological subtype in all 35 reported cases was nodular basal cell carcinoma, followed by the pigmented subtype. <sup>2</sup> Of the 17 cases in the periocular region only 2 cases were pigmented. Pigmented BCCs are common in individuals with skin phototype IV, which was also our patient's skin type. Tunisia has a climate that predisposes to prolonged exposure to the sun, and this could therefore also have played a role.

Linear BCC can also be seen in linear unilateral basal-cell nevus syndrome with comedones. This extremely rare disease, which is characterized by the unilateral distribution of basal-cell carcinomas, comedones, epidermoid cysts and areas of stria-like atrophy, is believed to be distinct from the nevoid basal-cell carcinoma syndrome.<sup>8</sup>

Orientation along the tension lines of the skin allows technically simple excision (as in this case), and the healing and cosmetic results are good. The presence of the tumor along the relaxed tension lines, subclinical spread, and aggressive tumor behavior have been reported, and it is

650 CARTAS CIENTÍFICO-CLÍNICAS

therefore suggested that margin-controlled excision should be considered for linear BCC.

In some cases, Mohs surgery is the second surgical option. However, some authors consider this technique to be the treatment of choice.  $^{5,6}$ 

Linear basal cell carcinoma is an uncommon morphological variant that requires clinical recognition and adequate treatment. Our patient is particularly interesting due to her relatively young age, the pigmented lesion, feather-like dermoscopic images, and good healing without recurrence.

## References

- Lewis JE. Linear basal cell carcinoma. Int J Dermatol. 1985;24:124–5.
- Mavrikakis I, Malhotra R, Selva D, Huilgol SC, Barlow R. Linear basal cell carcinoma: a distinct entity. J Plast Reconstr Aesthet Surg. 2006;59:419–23.
- 3. Pardavila R, Rosón E, de la Torre C, González B, Posada C, Feal C, et al. Linear basal cell carcinoma. Report of two cases. Actas Dermosifiliogr. 2007;98:291–5.
- 4. Lewis JE. Linear basal cell epithelioma. Int J Dermatol. 1989;28:682–4.

doi:10.1016/j.ad.2010.02.007

- Mavrikakis I, Malhotra R, Barlow R, Huilgol SC, Selva D. Linear basal cell carcinoma: a distinct clinical entity in the periocular region. Ophthalmology. 2006;113:338–42.
- Lim KK, Randle HW, Roenigk RK, Brodland DG, Bernstein SC, Marcil I. Linear basal cell carcinoma: report of seventeen cases and review of the presentation and treatment. Dermatol Surg. 1999;25:63–7.
- Menzies SW. Dermoscopy of pigmented basal cell carcinoma. Clin Dermatol. 2002;20:268–9;
   Menzies SW. Dermoscopy of pigmented basal cell carcinoma.
  - Menzies SW. Dermoscopy of pigmented basal cell carcinoma Review. 2002;20:268–9.
- 8. Jih MH. Linear unilateral basal-cell nevus syndrome with comedones. Dermatol Online J. 2002;8:12.

A. Jellouli<sup>a,\*</sup>, S. Triki<sup>b</sup>, M. Zghal<sup>b</sup>, I. Chedly<sup>c</sup> and I. Mokhtar<sup>b</sup>

<sup>a</sup>Department of Internal Medicine, Hôpital des FSI, La Marsa, Tunisia

<sup>b</sup>Department of Dermatology, EPS Habib Thameur, Tunis, Tunisia

<sup>c</sup>Department of Anatomopathology, EPS Habib Thameur, Tunis, Tunisia

\*Corresponding author.

E-mail address: amel.jellouli@laposte.net (A. Jellouli).

# Púrpura palpable perifolicular como manifestación inicial de infección por VIH

## Perifollicular Palpable Purpura as the Initial Manifestation of HIV Infection

### Sr. Director:

La vasculitis leucocitoclástica es una entidad clinicopatológica que se relaciona con numerosas causas<sup>1</sup>. Clínicamente se caracteriza por la presencia de lesiones purpúricas palpables en las extremidades inferiores. Se ha descrito, en los pacientes con VIH, que estas lesiones tienden a localizarse perifolicularmente<sup>2–4</sup>.

Caso 1. Un varón de 28 años, homosexual, sin antecedentes de interés, acudió a urgencias por lesiones pruriginosas en piernas de dos meses de evolución, que cursaban en brotes y se asociaban a artralgias en rodillas y tobillos. En la exploración física presentaba pápulas purpúricas de predominio perifolicular en la cara anterior de ambas piernas (fig. 1). No presentaba datos sugestivos de escorbuto como sangrado gingival, pápulas hiperqueratósicas o alteraciones del pelo. La biopsia cutánea mostró una vasculitis leucocitoclástica (fig. 2). Las pruebas complementarias detectaron una serología positiva para el virus de la inmunodeficiencia humana (VIH) serotipo 1. La cifra de CD4 totales era de 120 cel/µl con una ratio CD4/CD8 de 0,13. Las IgG e IgA estaban aumentadas, con unos valores de 2120 mg/dl y 1130 mg/dl respectivamente. demás pruebas complementarias

bioquímica, sistemático de orina, complemento, niveles de vitamina C, autoanticuerpos, factor reumatoide, IgM, IgE, crioaglutininas, serologías de sífilis, VHB, VHC, CMV, toxoplasma, VHS y VVZ, radiografía de tórax y mantoux) fueron normales.

Caso 2. Un varón de 21 años, homosexual, sin antecedentes de interés, acudió a urgencias por lesiones asintomáticas en pies y piernas de 3 días de evolución. Cinco días antes había iniciado un tratamiento con Amoxicilina-clavulánico por una faringoamigdalitis de repetición. Negaba otra sintomatología en la anamnesis por aparatos. En la exploración física presentaba pápulas purpúricas de disposición perifolicular en dorso de ambos pies y en piernas. La biopsia cutánea mostró

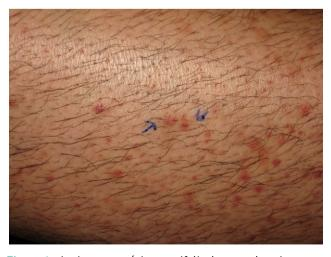

Figura 1 Lesiones purpúricas perifoliculares en las piernas en el caso 1.