# Journal Pre-proof

## PERSISTENT ERYTHEMA AND THICKENING OF THE NASAL SKIN

B. Rebollo Caballero S. Mallo García B. Ocaña Castillo



PII: S0001-7310(25)00856-7

DOI: <https://doi.org/doi:10.1016/j.ad.2025.104580>

Reference: AD 104580

To appear in: *Actas dermosifiliograficas*

Received Date: 25 March 2024

Accepted Date: 11 May 2024

Please cite this article as: Rebollo Caballero B, Mallo García S, Ocaña Castillo B, PERSISTENT ERYTHEMA AND THICKENING OF THE NASAL SKIN, *Actas dermosifiliograficas* (2025), doi: <https://doi.org/10.1016/j.ad.2025.104580>

This is a PDF of an article that has undergone enhancements after acceptance, such as the addition of a cover page and metadata, and formatting for readability. This version will undergo additional copyediting, typesetting and review before it is published in its final form. As such, this version is no longer the Accepted Manuscript, but it is not yet the definitive Version of Record; we are providing this early version to give early visibility of the article. Please note that Elsevier's sharing policy for the Published Journal Article applies to this version, see: <https://www.elsevier.com/about/policies-and-standards/sharing#4-published-journal-article>. Please also note that, during the production process, errors may be discovered which could affect the content, and all legal disclaimers that apply to the journal pertain.

© 2025 Published by Elsevier España, S.L.U. on behalf of AEDV.

## Sección. Challenging cases

### PERSISTENT ERYTHEMA AND THICKENING OF THE NASAL SKIN

B. Rebollo Caballero<sup>1</sup>, S. Mallo García<sup>1</sup>, and B. Ocaña Castillo<sup>2</sup>

<sup>1</sup> Servicio de Dermatología. Hospital General Universitario Reina Sofía Murcia (Murcia, Spain)

<sup>2</sup> Servicio de Anatomía Patológica. Hospital General Universitario Reina Sofía  
(Murcia, Spain)

Corresponding author:

Blanca Rebollo Caballero.

E-mail address: blanca.rebollo97@gmail.com

### CLINICAL HISTORY

A 72-year-old man with a history of alcohol use and stable chronic lymphocytic leukemia (CLL) not requiring treatment presented to dermatology with a 3-year history of lesions located on the nasal dorsum for evaluation. The patient had previously been diagnosed with rosacea and rhinophyma and had received topical and oral antibiotic therapy without improvement.

### PHYSICAL EXAMINATION

Physical examination revealed evident swelling along with erythema and soft-tissue enlargement throughout the nasal dorsum, with marked induration on palpation (Fig. 1).

### HISTOPATHOLOGY

Biopsy showed an unremarkable epidermis and a lymphocytic infiltrate in the dermis composed of small lymphocytes with hyperchromatic nuclei and scant cytoplasm (Fig. 2). Immunohistochemistry demonstrated positivity for CD20, CD23, and BCL-2 (Fig. 3A, B, and C).

### DIAGNOSIS

CLL-induced cutaneous infiltration.

### COURSE OF THE DISEASE AND TREATMENT

Given progression of the CLL, with progressive enlargement of cervical, axillary, and inguinal lymph nodes, the Hematology unit started ibrutinib therapy. The patient showed a good hematologic response, along with notable parallel improvement of the cutaneous lesions, with a marked reduction in nasal induration and erythema 1 month into therapy.

### COMMENT

CLL is the most common type of leukemia in adults and is characterized by the accumulation of monoclonal B lymphocytes in the blood, bone marrow, spleen, and

lymph nodes. Cutaneous involvement can be observed in approximately 25% of cases, mainly as nonspecific signs, such as infectious complications, exaggerated reactions to insect bites, or vasculitis, among others.<sup>1</sup> In addition, specific lesions due to cutaneous infiltration by tumor cells may occur, a condition known as leukemia cutis (LC).<sup>1</sup>

The leukemia subtype most frequently associated with LC is acute myeloid leukemia, especially monocytic and myelomonocytic variants. Clinically, LC typically presents as solitary or grouped papules, plaques, or nodules, often arising in areas of skin previously affected by herpetic lesions.<sup>1</sup>

Cases have been reported in the literature of LC presenting as rosacea-like eruptions.<sup>2–5</sup> It has been proposed that the development of LC in the same location as prior rosacea lesions may represent a form of Wolf's isotopic response, similar to what occurs after prior varicella-zoster or herpes simplex infection.<sup>2</sup> Chronic stimulation by *Demodex folliculorum* of skin-associated lymphoid tissue has also been suggested as a potential pathway leading to lymphoma development, analogous to the relationship between *H. pylori* and gastric MALT lymphoma.<sup>2,3</sup>

In our patient, the striking swelling confined exclusively to the nasal area and the absence of the sebaceous skin quality characteristic of rosacea prompted us to reconsider the diagnosis and perform a biopsy. Histology revealed the presence of a superficial and deep perivascular dermal lymphocytic infiltrate that may resemble the perivascular cuffing seen in tumid lupus.<sup>6</sup> However, the absence of interstitial mucin deposition, the patient's hematologic history, and immunohistochemistry findings allowed us to reach the diagnosis of CLL-induced LC.

This case illustrates a very unusual clinical presentation of LC and underscores the importance of including this entity in the differential diagnosis of atypical rosacea-like lesions that are refractory to standard treatments.

## REFERENCES

1. Morozova EA, Olisova OY, Nikitin EA. Cutaneous manifestations of B-cell chronic lymphocytic leukemia. *Int J Hematol*. 2020;112(4):459–65. Disponible en: <http://dx.doi.org/10.1007/s12185-020-02978-8>
2. Vázquez-Osorio I, Chamorro-Chamorro P, Gonzalvo-Rodríguez P, Rodríguez-Díaz E. Leucemia cutis simulando una rosácea granulomatosa: presentación clínica de una leucemia linfoide crónica. *Actas Dermosifiliogr*. 2022;113(3):326–8. Disponible en: <http://dx.doi.org/10.1016/j.ad.2020.03.018>
3. di Meo N, Stinco G, Trevisan G. Cutaneous B-cell chronic lymphocytic leukaemia resembling a granulomatous rosacea. *Dermatol Online J*. 2013;19(10):20033. Disponible en: <http://dx.doi.org/10.5070/d31910020033>
4. Murad A, Fortune A, O' Keane C, Ralph N. Granulomatous rosacea-like facial eruption in an elderly man: leukaemia cutis. *BMJ Case Rep*. 2016;bcr2016215568. Disponible en: <http://dx.doi.org/10.1136/bcr-2016-215568>

5. Ng E, Patel V, Engler D, Grossman M. Chronic lymphocytic leukemia associated leukemia cutis presenting as acne rosacea. *Leuk Lymphoma*. 2012;53(11):2304–6.  
Disponibile en: <http://dx.doi.org/10.3109/10428194.2012.676171>
6. Thomas RM, Harrell JE, Rudnick E, Auerbach J, DeBenedetto A, Torres A, Motaparathi K. Leukemia cutis mimicking tumid lupus as the presenting sign in a case of mixed T/B-cell acute lymphoblastic leukemia. *JAAD Case Rep*. 2020 May 5;6(7):598-602

Journal Pre-proof

Figure 1. Erythema and soft-tissue enlargement of the nasal dorsum.



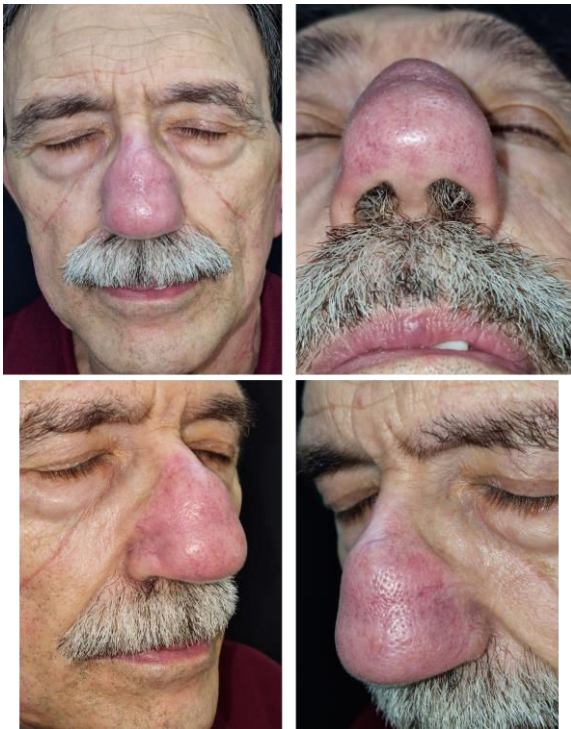

Figure 2. A, B, C. Hematoxylin–eosin stain: dermal lymphocytic infiltrate without epidermotropism.

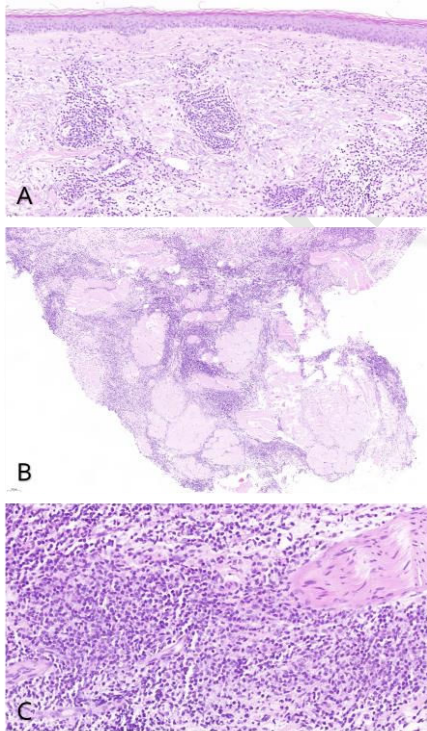

Figure 3. A. Immunohistochemistry positive for CD20; B. CD23; C. BCL-2.

