

REVIEW

Cutaneous Manifestations of Systemic Malignancies: Part $\mathbf{2}^{st}$

M. Yuste Chaves,* P. Unamuno Pérez

Servicio de Dermatología, Hospital Universitario de Salamanca, Salamanca, Spain

Received 7 May 2012; accepted 7 May 2012 Available online 23 July 2013

KEYWORDS

Cutaneous manifestations; Neoplasm; Cutaneous paraneoplastic syndrome Abstract The skin can be key to early diagnosis of systemic malignancies. In the second part of this review, we present various skin conditions that can, in certain contexts, reveal the presence of malignancy. The skin conditions are presented in groups based on a diverse range of morphological characteristics. Specifically, the following groups are analyzed: erosive and blistering lesions; inflammatory papules and nodules; xerosis, ichthyosis, and generalized exfoliative dermatitis; symptoms such as pruritus; abnormal hair distribution patterns; sweating disorders; benign tumors that can form part of hereditary syndromes associated with a risk of visceral cancer; and finally, oral and nail abnormalities.

This review highlights the importance of the skin in the study of systemic malignancies. © 2012 Elsevier España, S.L. and AEDV. All rights reserved.

PALABRAS CLAVE

Alertas cutáneas; Neoplasia; Síndromes paraneoplásicos cutáneos

Alertas cutáneas en malignidades sistémicas (parte 2)

Resumen La piel puede ser ''clave'' en el diagnóstico precoz de neoplasias sistémicas. En esta segunda parte se abordan una serie de dermatosis agrupadas por sus características morfológicas, muy diversas, que en un contexto apropiado contribuyen a desenmascarar procesos malignos. Se analizan las lesiones erosivas y ampollares, las pápulas y nódulos inflamatorios, la xerosis, ictiosis, dermatitis exfoliativa generalizada, síntomas como el prurito, alteraciones de la distribución del pelo, trastornos de la sudoración, tumores benignos que pueden formar parte de síndromes heredofamiliares en cuya evolución se puede desarrollar cáncer visceral. Por último se describen las lesiones ungueales y bucales en relación con malignidad sistémica. En definitiva, se destaca la importancia de la piel en el estudio de las neoplasias sistémicas. © 2012 Elsevier España, S.L. y AEDV. Todos los derechos reservados.

* Please cite this article as: Yuste Chaves M, Unamuno Pérez P. Alertas cutáneas en malignidades sistémicas (parte 2). Actas Dermosifiliogr. 2013;104:543–53.

* Corresponding author.

E-mail address: manuelayuste@hotmail.com (M. Yuste Chaves).

Introduction

The skin should never be overlooked in systemic diseases, as it is perhaps the body's most accessible organ and can be examined using noninvasive techniques.

Furthermore, it can provide the first clues to a diagnosis in 1% of internal malignancies. These clues, combined with

1578-2190/\$ - see front matter © 2012 Elsevier España, S.L. and AEDV. All rights reserved.

Facial reddening, swelling, and flushing
Hyperpigmentation
Annular lesions
Erythematosquamous and hyperkeratotic lesions
Skin thickening and hardening
Vascular lesions
Erosive and bullous lesions
Inflammatory papules and nodules
Xerosis, ichthyosis exfoliative dermatitis (erythroderma)
Pruritus and prurigo
Hirsutism and hypertrichosis
Hyperhidrosis and anhidrosis
Cutaneous tumors
Mouth changes
Nail changes

a thorough clinical history, can play an important role in alerting the clinician to the presence of an underlying tumor.

Cutaneous manifestations of internal malignancies may be due to direct effects, i.e., invasion of the skin by a tumor or its metastases, or to indirect effects that trigger the cutaneous signs or symptoms but are not a direct manifestation of the primary tumor. While some of these manifestations occur in isolation, others form part of complex paraneoplastic syndromes. In both cases, however, they can indicate the presence of an underlying neoplasm.¹⁻⁷

In the second part of this review, we will continue with our analysis of cutaneous signs and symptoms that can lead to a diagnosis of an underlying malignancy irrespective of whether or not they form part of a paraneoplastic syndrome. We look at a wide range of conditions, some of which are considered classic paraneoplastic syndromes (marked with an asterisk [*]) and others that correspond to a diverse group of skin conditions frequently seen in routine practice. While this second group of conditions do not normally indicate malignancy, in certain situations and with certain features, they can alert the dermatologist to the presence of an underlying tumor. In all cases, a high index of clinical suspicion is required. In such cases, the dermatologist will be responsible for ordering additional tests, if warranted, and for monitoring the patient. This is particularly important in conditions that are not commonly associated with malignancy or that are associated with a higher risk of certain tumors. We have used 2 asterisks (**) to denote conditions that are occasionally associated with an internal malignancy and 3 asterisks (***) to denote those that are only rarely associated (Table 1).

The signs and symptoms are classified according to clinical morphologic criteria and listed in random order (Table 1). The first lesions dealt with in the second part of this review are erosive and bullous lesions.

Erosive and Bullous Lesions

The presence of erosions and blisters on the skin and mucous membranes can indicate the presence of conditions such as lichen planus, erythema multiforme exudativum, and autoimmune bullous disorders. These erosive and bullous lesions can sometimes coexist in certain conditions
 Table 2
 Skin Disorders With Erosive and Bullous Lesions

 Potentially Associated With an Internal Malignancy.

Paraneoplastic pemphigus*	
Other erosive-bullous diseases	
Bullous pemphigoid ^{***}	
Cicatricial pemphigoid***	
Dermatitis herpetiformis***	
Linear immunoglobulin A bullous dermatosis***	
Epidermolysis bullosa acquisita***	
Pemphigus foliaceus***	
Exudative erythema multiforme***	

* True paraneoplastic condition.

*** Condition exceptionally associated with an internal malignancy.

(e.g., paraneoplastic pemphigus^{8,9}) in association with an underlying malignancy, affecting both children¹⁰ and adults (Table 2).

Paraneoplastic Pemphigus (*)

Paraneoplastic pemphigus has certain features that distinguish it from pemphigus vulgaris, namely, persistent severe, painful stomatitis; involvement of other mucosa; and, in certain cases, the presence of polymorphous, vesicular, lichenoid skin eruptions that sometimes mimic the lesions seen in erythema multiforme exudativum, toxic epidermal necrolysis, erythroderma, or lichen planus. Acral lesions affecting the palms and soles and paronychia are common in paraneoplastic pemphigus but rarely observed in pemphigus vulgaris (Figs. 1 and 2).

Histologic examination of skin biopsy specimens from patients with paraneoplastic pemphigus shows interface dermatitis, vacuolization of the basement membrane, necrotic keratinocytes, suprabasal clefting, and acantholysis. The lichenoid inflammatory infiltrate may also be

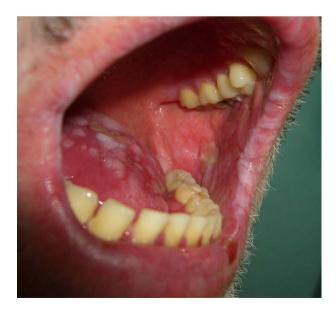

Figure 1 Paraneoplastic pemphigus (erosive lesions on the oral mucosa).

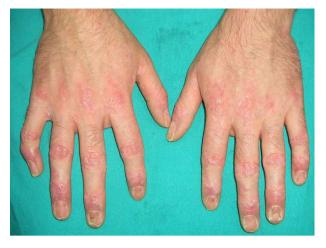

Figure 2 Paraneoplastic pemphigus (lichenoid lesions on the hands and nail dystrophy).

more predominant than in pemphigus vulgaris. Direct immunofluorescence testing reveals immunoglobulin (Ig) G and C3 deposits in intercellular epidermal spaces and at the dermal-epidermal junction, but negative results are also a characteristic feature of paraneoplastic pemphigus.¹¹ Circulating antiplatelet antibodies are detected in peripheral blood.

In two-thirds of cases, the underlying neoplasm is diagnosed before the onset of pemphigus. The most commonly associated malignancies are non-Hodgkin lymphoma, chronic lymphoid leukemia, and Castleman disease (which is more common in children). Less common malignancies are thymoma, Waldenström macroglobulinemia, lung adenocarcinoma, follicular lymphoma, retroperitoneal liposarcoma, and on occasions, hepatocellular carcinoma.¹²

In the remaining one-third of cases, the neoplasm appears after the pemphigus lesions, hence the importance of screening for occult disease in patients with persistent mucosal lesions that are refractory to treatment. Respiratory failure due to bronchiolitis obliterans is common—and fatal—in patients with paraneoplastic pemphigus, who may die within a month to 2 years of diagnosis of this lung disease.^{13,14}

The autoimmune bullous diseases listed below may also be paraneoplastic, but their association with underlying neoplasms is a subject of debate as an association has only occasionally been observed and therefore might be coincidental.

- Bullous pemphigoid (***) occurs in elderly patients at a rate that would be expected for this age group. However, there have been reports of cases refractory to conventional treatment in patients with cancer.
- Cicatricial pemphigoid (***) has been classified as paraneoplastic in certain cases of antiepiligrin cicatricial pemphigoid.
- Patients with celiac disease and dermatitis herpetiforme (***), a blistering disease frequently associated with gluten enteropathy, can develop intestinal lymphoma.
- Linear IgA bullous dermatosis (***) has been described in association with lymphoproliferative diseases and renal cell carcinoma.¹⁵⁻¹⁷

Table 3Skin disorders With Inflammatory Papules and Nodulesules Potentially Associated With an Internal Malignancy.

Necrobiotic xanthogranuloma^{**} Multicentric reticulohistiocytosis^{**} Sweet syndrome^{**} Pyoderma gangrenosum^{**} Cutaneous sarcoidosis^{***} Erythema nodosum^{***} Necrotizing panniculitis, or subcutaneous fat necrosis^{**}

** Condition occasionally associated with an internal malignancy.

*** Condition exceptionally associated with an internal malignancy.

- A diagnosis of epidermolysis bullosa acquisita (***), which is characterized by antibodies to type VII collagen, may indicate the presence of a lymphoreticular or other tumor.¹⁸
- There has been an anecdotal report of pemphigus foliaceus (***) associated with non-Hodgkin lymphoma that responded to treatment with rituximab.¹⁹
- Persistent, atypical erythema multiforme exudativum (***) has been associated with renal cell carcinoma, gastric adenocarcinoma, and extrahepatic cholangiocarcinoma.²⁰

Skin Disorders With Inflammatory Papules and Nodules

In this section, we will look at skin disorders that are predominantly characterized by the presence of papules, plaques, and nodules occasionally accompanied by inflammation. Some of these conditions, for instance, necrobiotic xanthogranuloma, multicentric reticulohistiocytosis, and Sweet syndrome, are strongly associated with underlying neoplasms. Others, however, such as erythema nodosum and cutaneous sarcoidosis, are more weakly associated^{21,22} (Table 3).

Necrobiotic Xanthogranuloma (**)

Necrobiotic xanthogranuloma is characterized by multiple yellowish plaques and subcutaneous nodules located in the periorbital region and on the head, the neck, the flexures of the extremities, and the trunk. Ulceration and scarring are common. The condition is associated with benign monoclonal gammopathy in 80% of cases. Associated malignancies include lymphoproliferative diseases, myeloma, chronic lymphoid leukemia, and Hodgkin and non-Hodgkin lymphoma.^{3,23}

Multicentric Reticulohistiocytosis (**)

Multicentric reticulohistiocytosis starts with skin-colored, pink, or brownish papules measuring between a few millimeters and 2 cm in diameter located on the dorsum of the fingers, around the nailfold. They have a characteristic coral-bead appearance. The lesions can subsequently spread to other sites, such as the periorbital region, the

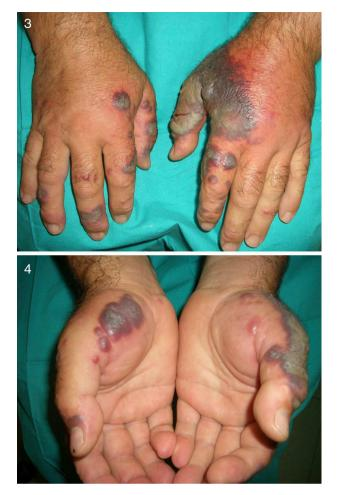

Figures 3 and 4 Sweet syndrome (hemorrhagic lesions on the hands).

elbows, the knees, the feet, and the shoulders. Histologic findings include a histiocytic infiltrate with multinucleated giant cells with an eosinophilic cytoplasm and a ground-glass appearance. Patients also develop destructive symmetric arthritis of the hands and knees. Between 20% and 25% of patients have an associated hematologicl malignancy or breast, stomach, ovarian, or cervical cancer.^{3,23-26}

Sweet Syndrome or Acute Febrile Neutrophilic Dermatosis (**)

Sweet syndrome is characterized by the sudden onset of asymmetric skin lesions on the face, the extremities, and the upper part of the trunk. The lesions include multiple erythematous or violaceous papules, indurated plaques, and painful inflammatory nodules that are typically accompanied by fever, neutrophilia, and systemic alterations

Skin biopsy shows a dense neutrophilic infiltrate in the papillary dermis, with a variable degree of edema and absence of vasculitis.

Between 10% and 40% of patients with Sweet syndrome have an associated malignancy, which can precede or arise at the same time as the skin lesions. The most common malignancies are acute myeloid leukemia and other hematological disorders. Solid tumors (genitourinary, breast, lung,

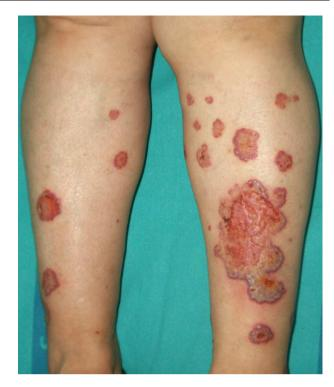

Figure 5 Superficial pyoderma gangrenosum.

and gastrointestinal cancer) are less common. Sweet syndrome is not necessarily associated with malignancy, as it may be idiopathic or induced by other factors such as infectious agents or drugs. There are, however, certain groups of patients in whom it is necessary to rule out an underlying neoplasm. Examples are elderly patients and children without leukocytosis or neutrophilia but with concomitant anemia and thrombopenia; these patients are generally afebrile and have painful lesions on the head, the neck, and the arms; these lesions often take the form of vesicles, pustules, blood-filled blisters, or ulcers, and tend to affect the mucous membranes (Figs. 3 and 4).^{3,27-31}

It has been suggested that pyoderma gangrenosum and Sweet syndrome may be part of the same spectrum. In fact, atypical pyoderma gangrenosum (**), which is an ulcerative neutrophilic dermatosis, is more closely associated with hematological malignancies similar to those seen in Sweet syndrome than classical pyoderma gangrenosum. It is characterized by superficial bullous lesions that form ulcers and are typically located on the head and neck, although they can affect other parts of the body (Figs. 4 and 5).^{2,3,21,29}

Cutaneous Sarcoidosis (***)

Cutaneous sarcoidosis has a wide clinical spectrum that includes papules, plaques, nodules, lupus pernio, scar induration, ulceration, alopecia, hypopigmentation, lichenoid or psoriasiform lesions, and more rarely, nail dystrophy or ichthyosiform lesions. Its association with malignancy is attributed to an immune imbalance. The most common associated malignancies are hematological disorders, but a wide variety of solid tumors have also been reported.²²

Table 4Conditions With Dry Skin Potentially AssociatedWith an Internal Malignancy.

Eczema craquelé or asteatotic eczema^{***} Ichthyosis acquisita^{**} Generalized exfoliative dermatitis (erythroderma)^{**}

** Condition occasionally associated with an internal malignancy.

*** Condition exceptionally associated with an internal malignancy.

On rarer occasions, other inflammatory lesions such as erythema nodosum (***) may indicate the presence of Hodgkin lymphoma. These lesions are atypical as they last between 1 and 5 months and do not respond to conventional treatment.³²

Necrotizing Panniculitis or Subcutaneous Fat Necrosis(**)

Necrotizing panniculitis, also known as pancreatic panniculitis as it occurs in pancreatic disorders (including cancer of the pancreas), is caused by the excessive production of pancreatic lipase, an enzyme that induces fat necrosis. It is clinically characterized by the presence of painful ery-thematous plaques on the buttocks and pretibial regions, although the trunk and the upper limbs may also be affected. The lesions ulcerate, acquiring an abscess-like appearance, and discharge a brownish substance resulting from the lique-faction of subcutaneous fat. Other symptoms, such as fever, arthralgia, and eosinophilia, are also occasionally observed. Patients with necrotizing panniculitis should be evaluated for the presence of acinar cell carcinoma of the pancreas.³³

Xerosis, Ichthyosis, Exfoliative Dermatitis (Erythroderma)

Xerosis is a common sign that can be constitutional or form part of atopic dermatitis. It may occasionally indicate the presence of an underlying malignancy (Table 4).

Xerosis is common in elderly patients, in whom it typically affects the pretibial region of the lower legs; its severe form is known as eczema craquelé or asteatotic eczema (***). Patients with hormonal disorders and malnutrition are particularly prone to this extreme form of dry skin.

Eczema craquelé has been described in association with lymphomas, gastric adenocarcinoma, glucagonoma, and adenocarcinoma of the pancreas.³⁴ When the lesions acquire a more inflammatory appearance, are more evident on the trunks and upper legs, and furthermore are refractory to treatment with topical corticosteroids, it is advisable to examine lymph nodes, check for hepatosplenomegaly, and perform blood tests, a chest radiograph, and an abdominal ultrasound to rule out the presence of neoplastic disease.^{35,36}

Ichthyosis acquisita (**) is a more severe form of eczema craquelé characterized by small white or brownish rhomboid scales on the extensor surfaces of the extremities and on the trunk. The palms, soles, and flexures are spared (Figs. 5 and 6). Ichthyosis acquisita is mostly seen

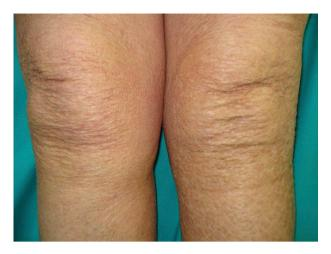

Figure 6 Ichthyosis acquisita.

in association with Hodgkin lymphoma, but it can also occur in association with other lymphoproliferative diseases (e.g., mycosis fungoides, reticulolymphosarcoma, multiple myeloma) and nonlymphoproliferative diseases (ovarian dys-germinoma, leiomyosarcoma, transitional cell cancer of the kidney, hepatocellular carcinoma, breast cancer, and Kaposi sarcoma). One characteristic feature of ichthyosis acquisita is that it typically appears several weeks or months after diagnosis of the tumor. Its pathogenesis is attributed to reduced synthesis of lipids or to an abnormal immune response.^{3,37–39}

Finally, several patients develop, either initially or at a later stage, generalized exfoliative dermatitis (**) with an erythrodermal appearance and severe scaling. They frequently also have alopecia, nail dystrophy, generalized lymphadenopathy, hypothermia, hypoalbuminemia, and heart failure. In most cases, the condition is associated with direct invasion by a cutaneous T-cell lymphoma, but, more rarely, it can occur in association with other lymphomas or with leukemias or solid tumors.^{32,40}

Pruritus and Prurigo (**)

Pruritus is a common dermatologic symptom with many causes. In the case of generalized dermatitis, it is important to consider the possibility of an underlying malignancy once the usual benign diseases have been ruled out. Generalized pruritus can be a nonspecific sign of malignancy. It has a complex pathogenesis in which T cell-dysregulation and the production of mediators such as histamine and serotonin by certain tumors has been implicated.^{2,23}

The most common malignancy associated with generalized pruritus is Hodgkin lymphoma; this skin condition is observed in over 25% of patients with this cancer and is refractory to conventional treatments.³² It may also occur in breast cancer, carcinoid syndrome, cutaneous Tcell lymphoma, and gastrointestinal and hepatocellular carcinomas.⁴¹

Patients with severe generalized pruritus may have scratch lesions and excoriated papules (prurigo) in accessible areas, namely, the upper third of the back and the arms and legs.^{23,42}

Table 5Hair Growth Disorders Potentially Associated Withan Internal Malignancy.

Hirsutism ^{***}	
Acquired hypertrichosis lanuginosa*	
	_

* True paraneoplastic condition.

*** Condition exceptionally associated with an internal malignancy.

Localized pruritus is very rarely a sign of an underlying malignancy. One example is nasal pruritus, which is a poor prognostic factor in patients with brain tumors.²

Hirsutism and Hypertrichosis

Hypertrichosis refers to the growth of hair in an excessive amount or thickness on any part of the body, while hirsutism refers to the excessive growth of body or facial hair with male characteristics and a male distribution pattern in women (Table 5).

Hirsutism (**) can be caused by the excessive production of hormones by the adrenal or pituitary glands, but it can also be idiopathic. Abrupt onset sometimes suggests the presence of an androgen-producing tumor (typically ovarian) and is accompanied by hormone changes and other signs of virilization.⁷

Acquired hypertrichosis lanuginosa is a rare but typically paraneoplastic condition (^{*}) characterized by the sudden appearance of fine, unpigmented hair on the face (Figs. 6 and 7) and then on the trunk, the axillae, and the extremities, with sparing of the palms, soles, and genital area. In women, there are no other signs of virilization. It is strongly paraneoplastic and is more common in women than in men. Accompanying symptoms may include painful glossitis, angular cheilitis, and papillary hypertrophy of the tongue.

In men, acquired hypertrichosis lanuginosa is most commonly associated with lung cancer, followed by colorectal cancer. In women, the most common neoplasms are, in order of frequency, colorectal cancer, lung cancer, and breast cancer. However, the condition has also been described in association with cancers of the ovary, uterus, bladder, pancreas, and kidney, as well as with lymphomas and leukemia. It can precede or follow the diagnosis of the tumor, and is usually a sign of poor prognosis.^{23,29,43,44}

Hyperhidrosis and Anhidrosis (***)

Hyperhidrosis has multiple causes and on rare occasions can indicate the presence of an underlying tumor (Table 6).

- 1. Generalized hyperhidrosis is observed in pheochromocytoma, carcinoid tumors, Hodgkin lymphoma (night sweating), and tumors of the cerebral cortex.
- Localized craniofacial hyperhidrosis occurs in situations of minimum stress. When it affects a single cheek and is triggered by the ingestion of certain foods and accompanied by salivation, it is known as Frey syndrome, which results from damage to the parasympathetic fibers in the auriculotemporal nerve. Also known as gustatory

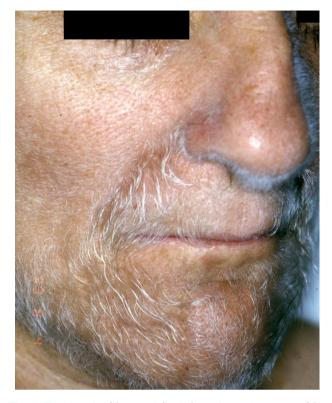

Figure 7 Acquired hypertrichosis lanuginosa (courtesy of Dr. J Sánchez Estella).

sweating, it occurs in parotid disorders, which may be neoplastic. $^{\rm 45,46}$

- 3. Segmental hyperhidrosis is caused by intrathoracic neoplasms that alter the trunk of the sympathetic nerve (lymphomas, mesotheliomas, Pancoast tumor, contralateral lung cancer, or superior mediastinal neurinoma⁴⁷). The condition is also known as Harlequin syndrome and is characterized by asymmetric flushing and unilateral sweating induced by heat and exercise. It can also be idiopathic.
- 4. Anhidrosis occurs in neurogenic tumors that affect the central nervous system at the level of the hypothalamus or the spinal cord; it can also occur in association with segmental hyperhidrosis.

Cutaneous Tumors

Certain benign and malignant tumors are not indicative of malignancy on their own, but they commonly form part of complex syndromes, including certain genodermatoses, that

Table 6ConditionsInvolvingSweatingDisordersPotentiallytiallyAssociatedWith an Internal Malignancy.

Generalized hyperhidrosis^{***} Frey syndrome^{***} Segmental hyperhidrosis (Harlequin syndrome)^{***} Anhidrosis^{***}

*** Condition exceptionally associated with an internal malignancy.

Table 7Cutaneous Tumors Potentially Associated With anInternal Malignancy.

^{**} Condition occasionally associated with an internal malignancy.

are associated with a higher incidence of neoplasms.⁶ Familiarity with these syndromes is key to early diagnosis and treatment and consequently improved survival (Table 7).

- 1. Seborrheic keratoses are very common in elderly patients, but a sudden eruption or increase in the number and size of lesions, accompanied by intense itching, may be indicative of malignancy. This phenomenon is known as the sign of Leser-Trélat (**). The paraneoplastic nature of these lesions, however, has long been the subject of debate as seborrheic keratoses and neoplasms are relatively common in elderly individuals. The sign of Leser-Trélat (**) has been linked to malignant acanthosis nigricans as they sometimes occur together.48 In such cases, the lesions are most often located on the back and can follow a Christmas tree-like pattern. Pruritus is an important symptom. The sign of Leser-Trélat has been associated with gastrointestinal adenocarcinomas and lymphoproliferative diseases, and, less commonly, with lung, bladder, renal, ovarian, and breast cancer.^{3,23,31,49}
- A similar condition, dermatosis papulosa nigra (^{**}), affects black individuals and has occasionally been linked to malignancy.⁵⁰
- 3. Cutaneous florid papillomatosis (*) consists of the development of multiple wartlike lesions on the trunk, face, and extremities. With an identical appearance to that of viral warts, these lesions multiply rapidly and become confluent, occasionally causing unsightly growths and disfigurement of the hands and feet. It is a paraneoplastic disorder that in the opinion of some authors is a clinical variant of malignant acanthosis nigricans.³⁷ It has been described in association with gastric, breast, lung, and ovarian cancer.^{51–54}
- Multiple sebaceous gland tumors (sebaceous adenomas and carcinomas) located on the trunk are part of Muir-Torre syndrome (**), which runs in families and

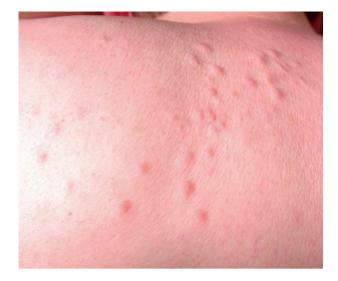

Figure 8 Segmental leiomyomas on the left shoulder.

is associated with carcinomas of the gastrointestinal tract. When there is a single tumor located on the head or neck, it is not usually indicative of malignancy.²⁹

- 5. The coexistence of trichilemmomas, lipomas, and angiomas suggests a diagnosis of Cowden disease (**) (multiple hamartoma syndrome), a hereditary disorder associated with an increased risk of breast, thyroid, endometrial, lung, and colon cancer.²⁹
- 6. Gardner syndrome (**), which is characterized by the occurrence of large, multiple epidermal cysts, fibromas, leiomyomas, trichoepitheliomas, and neurofibromas, is an autosomal dominant condition that can occur in association with colon cancer.²⁹
- Fibrofolliculomas and trichodiscomas are seen in Birt-Hogg-Dubé syndrome (**), an autosomal dominant disorder associated with an increased risk of lung and renal cell carcinoma.²⁹
- Multiple leiomyomas in a bandlike or segmental distribution (Figs. 7 and 8) may be associated with renal cell tumors, forming part of a syndrome known as hereditary leiomyomatosis and renal cell cancer (**).²⁹
- Familial atypical multiple mole melanoma (FAMMM) syndrome (***) is a relatively unknown genetic disorder associated with a high risk of melanoma and pancreatic cancer.²⁹
- 10. Multiple mucosal neuroma syndrome (multiple endocrine neoplasia syndrome) (**) is characterized by the development of multiple neuromas of the lips, the tongue, the lip mucosa, and the gums. It is an autosomal dominant condition associated with a higher incidence of pheochromocytoma and medullary carcinoma of the thyroid.²⁹
- 11. Neurofibromatosis type I (von Recklinghausen disease) (*) is an autosomal dominant neurocutaneous syndrome with freckling in the axillary and groin regions, café au lait spots, neurofibromas, and on occasions, plexiform neurofibromas (Figs. 8 and 9). It can be complicated by the malignant transformation of plexiform neurofibromas. As the disease evolves, patients can develop certain malignancies, such as Wilms tumor, rhabdomyosarcoma, retinoblastoma,

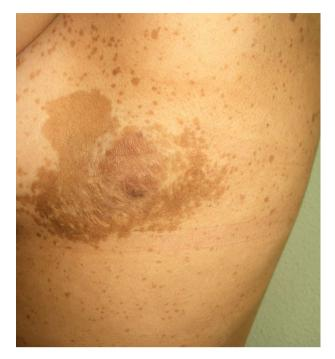

Figure 9 Neurofibromatosis type I (plexiform neurofibroma).

melanoma, intestinal leiomyosarcoma, medulloblastoma, and leukemia. Pheochromocytomas are benign in 90% of cases. There have also been reports of familial early-onset breast cancer and other gynecological tumors.^{2,29}

- 12. Tuberous sclerosis (**) is an autosomal dominant condition that causes the growth of hamartomas on the skin, the brain, the kidney, and the heart. Characteristic skin lesions include facial angiofibromas (Figs. 9 and 10), periungual fibromas (Koenen tumors) (Figs. 10 and 11), shagreen patches, and hypopigmented ash-leaf macules. The most common tumors in patients with tuberous sclerosis are cerebral astrocytomas, followed by clear cell renal cell carcinomas.²
- Gorlin syndrome, also known as nevoid basal cell carcinoma syndrome (**), is an autosomal dominant condition consisting of multiple basal cell carcinomas, jaw cysts, palmoplantar pits, and bone anomalies, among other features (Figs. 12 and 13). Patients

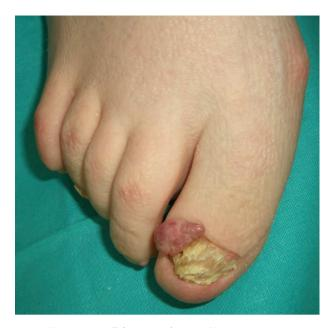

Figure 11 Tuberous sclerosis (Koenen tumor).

with this syndrome may also develop other malignancies such as medulloblastomas, oligodendrogliomas, ovarian fibrosarcoma, and Hodgkin and non-Hodgkin lymphoma.²

Mouth Changes

The mouth is the site of many manifestations related to several paraneoplastic signs that have already been discussed (Table 8). These include macroglossia (**) in systemic amyloidosis and myeloma; glossitis (*) in migratory necrolytic erythema and acquired hypertrichosis lanuginosa; erosive lesions in paraneoplastic pemphigus (*); wartlike growths and papillomatosis on the tongue and lips (*) in malignant nigricans acanthosis and cutaneous florid papillomatosis⁵¹; and mouth ulcers (**) in Sweet syndrome.⁵⁵ Oral leukoplakia in dyskeratosis congenita⁵⁶ and pachyonychia congenita⁵⁷ will be discussed in the following section on nail changes as these are the main manifestations of these conditions.

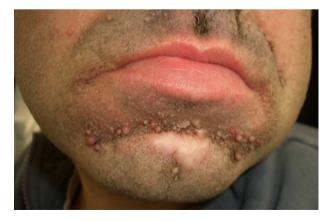

Figure 10 Tuberous sclerosis (facial angiofibromas).

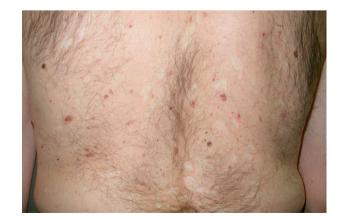

Figure 12 Gorlin syndrome (multiple basal cell carcinomas).

Table 8Mouth Changes Observed in Internal Malignancies.

Macroglossia**
Glossitis in hypertrichosis lanuginosa and migratory
necrolytic erythema [*]
Erosive lesions in paraneoplastic pemphigus*
Wartlike growths and papillomatosis on the tongue and lips
in malignant acanthosis nigricans [*]
Leukoplakia***
*
[*] True paraneoplastic condition. ^{**} Condition occasionally associated with an internal

malignancy. *** Condition exceptionally associated with an internal malignancy.

Nail Changes

Nail changes in isolation do not tend to have much relevance in systemic malignancies, but nail dystrophy is a symptom of numerous paraneoplastic conditions, some of which have already been discussed in the first part of this review. These conditions include acrokeratosis paraneoplastica of Bazex (horizontal or longitudinal ridges and total nail dystrophy); pachydermoperiostosis or hypertrophic osteoarthropathy (acropathy); paraneoplastic pemphigus (paronychia and lichenoid nail dystrophy); tuberous sclerosis (Koenen tumors); and, probably other conditions with late onset of nail changes, including carcinoid syndrome, erythema gyratum repens, and generalized exfoliative dermatitis.

In certain syndromes, however, nail dystrophy is a key sign indicating the possible presence of an underlying neoplasm. The most relevant of these syndromes are listed in Table 9.

Yellow Nail Syndrome (**)

Yellow nail syndrome is a rare condition of unknown etiology, although it is known that hypoplasia of the lymphatic system plays an important role. There have also been occasional reports of the syndrome affecting members of the same family. Yellow nail syndrome is characterized by thick, overcurved greenish nails with loss of cuticle and on occasions the presence of onycholysis (Figs. 13 and 14). Nail growth cessation is not uncommon. The changes can occur alone or in association with a systemic disorder, and it is therefore advisable to rule out respiratory diseases, primary lymphedema, autoimmune diseases such as rheumatoid arthritis, and malignant tumors such as breast cancer and lymphomas.^{58,59}

Table 9 Nail Changes in Internal Malignancies.

Yellow nail syndrome** Dyskeratosis congenita** Pachyonychia congenita**

^{**} Condition occasionally associated with an internal malignancy.

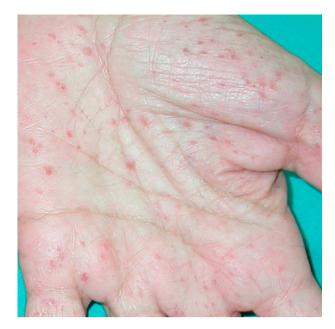

Figure 13 Gorlin syndrome (palmar pits).

Dyskeratosis Congenita (**)

Dyskeratosis congenita is a multisystemic X-linked recessive disorder characterized by the triad of nail changes, reticulated hyperpigmentation, and leukoplakia of any of the mucous membranes, although the oral mucosa is the most frequently affected.

Nail changes occur early on in the disease. The nails are initially fragile and uneven. They remain small and can even be absent or barely noticeable. The changes first affect the fingernails and then the toenails.

Patients with dyskeratosis congenita have a high risk of aplastic anemia, myelodysplastic syndrome, leukemia, and solid tumors. Leukoplakia, in turn, is associated with a

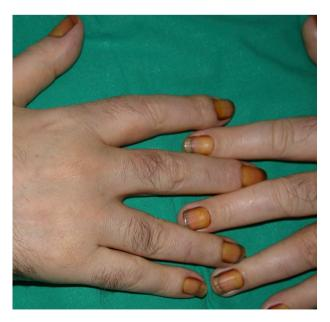

Figure 14 Yellow nail syndrome.

higher incidence of squamous cell carcinoma of the mouth, the rectum, the cervix, the vagina, the esophagus, and the skin. $^{\rm 56}$

Pachyonychia Congenita (**)

Pachyonychia congenita refers to a group of ectodermal dysplasias with an autosomal dominant pattern of inheritance. There are 2 main types: pachyonychia congenita type 1 (Jadassohn-Lewandowsky) and pachyonychia congenita type 2 (Jakson-Lawler). Type 1 is characterized by palmoplantar keratoderma, follicular keratosis of the knees and elbows, and oral leukokeratosis and requires close follow-up to check for the development of squamous cell carcinoma. Pachyonychia congenita type 2, in turn, is characterized by steatocystoma multiplex and vellus hair cysts, in addition to many other alterations.

Both types are characterized by considerable thickening of the nails due to subungual hyperkeratosis in the distal portion. The nails acquire a yellow-grayish color and have transverse overcurvature. Nail dystrophy develops during childhood.⁵⁷

Conflicts of Interest

The authors declare that they have no conflicts of interest.

References

- Brenner S, Tamir E, Maharshak N, Shapira J. Cutaneous manifestations of internal malignancies. Clin Dermatol. 2001;19:290–7.
- Kleyn CE, Lai-Cheong JE, Bell HK. Cutaneous manifestations of internal malignancy: diagnosis and management. Am J Clin Dermatol. 2006;7:71–84.
- Chung VQ, Sci M, Moschella SL, Zembowicz A, Liu V. Clinical and pathologic findings of paraneoplastic dermatoses. J Am Acad Dermatol. 2006;54:745–62.
- Unamuno P. Síndromes paraneoplásicos de expresión cutánea. In: Farreras-Rozman, editor. Medicina Interna. 16.ª ed. Madrid: Elsevier España, S.A; 2008. p. 1366–9, Cap. 167.
- Buggiani G, Krysenka A, Grazzini M, Vašků V, Hercogová J, Lotti T. Paraneoplastic vasculitis and paraneoplastic vascular syndromes. Dermatol Ther. 2010;23:597–605.
- Abreu Velez AM, Howard MS. Diagnosis and treatment of cutaneous paraneoplastic disorders. Dermatol Ther. 2010;23:662–75.
- Jabbour SA. Skin manifestations of hormone-secreting tumors. Dermatol Ther. 2010;23:643–50.
- Nguyen VT, Ndoye A, Bassler KD, Shultz LD, Shields MC, Ruben BS, et al. Classification, clinical manifestations, and immunopathological mechanisms of the epithelial variant of paraneoplastic autoimmune multiorgan syndrome: a reappraisal of paraneoplastic pemphigus. Arch Dermatol. 2001;137:193–206.
- 9. Sehgal VN, Srivastav G. Paraneoplastic pemphigus/paraneoplastic autoimmune multiorgan syndrome. Int J Dermatol. 2009;48:162–9.
- Mimouni D, Anhalt GJ, Lazarova Z, Aho S, Kazerounian S, Kouba DJ, et al. Paraneoplastic pemphigus in children and adolescents. Br J Dermatol. 2002;147:725–32.
- Cummins DL, Mimouni D, Tzu J, Owens N, Anhalt GJ, Meyerle JH. Lichenoid paraneoplastic pemphigus in the absence of detectable antibodies. J Am Acad Dermatol. 2007;56:153–9.

- Yokokura H, Demitsu T, Kakurai M, Umemoto N, Azuma R, Yamada T, et al. Paraneoplastic pemphigus mimicking erosive mucosal lichen planus associated with primary hepatocellular carcinoma. J Dermatol. 2006;33:842–5.
- 13. Zhu X, Zhang B. Paraneoplastic pemphigus. J Dermatol. 2007;34:503-11.
- 14. Cervini AB, Tosi V, Kim SH, Bocian M, Chantada G, Nousari C, et al. Paraneoplastic pemphigus or paraneoplastic autoimmune multiorgan syndrome. Report of 2 cases in children and a review of the literature. Actas Dermosifiliogr. 2010;101:879–86.
- Van Der Waal RIF, Van de Scheur MR, Pas HH, Jonkman MF, Van Groeningen CJ, Nieboer C, et al. Linear IgA bullous dermatosis in a patient with renal cell carcinoma. Br J Dermatol. 2001;144:870-3.
- Benoit Corven C, Khalaf A, Courville L, Sibert L, Gobet F, Joly P. Renal chromophobe cell carcinoma and paraneoplastic linear IgA bullous dermatosis. J Urol. 2003;169:270–1.
- Gantzer A, Bouaziz JD, Valeyrie-Allanore L, Ingen-Housz-Oro S, Ortonne N, Bagot M. Acute linear IgA bullous dermatosis with circulating IgA monoclonal antibody associated with Hodgkin's disease. Ann Dermatol Venereol. 2010;137:819–20.
- Etienne A, Ruffieux P, Didierjean L, Saurat JH. Epydermolyse bulleuse acquise et cancer du col utérin metastatique. Ann Dermatol Venereol. 1998;125:321–3.
- Prodanovic EM, Korman NJ. A case of non-Hodgkin's lymphomaassociated pemphigus foliaceus and use of rituximab for treatment. J Dermatol Treat. 2008;19:1–3.
- 20. Tzovaras V, Liberopoulos EN, Zioga A, Pavlidis N, Elisaf M. Persistent erythema multiforme in a patient with extrahepatic cholangiocarcinoma. Oncology. 2007;73:127–9.
- Alexandrescu DT, Riordan NH, Ichim TE, Kauffman CL, Kabigting F, Dutton CT, et al. On the missing link between inflammation and cancer. Dermatol Online J. 2011;17:10.
- 22. Alexandrescu DT, Kauffman CL, Ichim TE, Riordan NH, Kabigting F, Dasanu CA. Cutaneous sarcoidosis and malignancy: An association between sarcoidosis with skin manifestations and systemic neoplasia. Dermatol Online J. 2011;17:2.
- Pipkin CA, Lio PA. Cutaneous manifestations of internal malignancies: an overview. Dermatol Clin. 2008;26:1–15.
- 24. Kishikawa T, Miyashita T, Fujiwara E, Shimomura O, Yasuhi I, Niino D, et al. Multicentric reticulohistiocytosis associated with ovarian cancer. Mod Rheumatol. 2007;17:422–5.
- 25. Nicol C, Quereux G, Renaut JJ, Renac F, Dreno B. Paraneoplastic multicentric reticulohistiocytosis. Ann Dermatol Venereol. 2011;138:405–8.
- 26. Bayer-Garner IB, Smoller BR. The spectrum of cutaneous disease in multiple myeloma. J Am Acad Dermatol. 2003;48:497–507.
- 27. Hospach T, von den Driesch P, Dannecker GE. Acute febrile neutrophilic dermatosis (Sweet's syndrome) in childhood and adolescence: two new patients and review of the literature on associated diseases. Eur J Pediatr. 2009;168:1–9.
- Yuste M, González-Morán A, Narváiz J, Cermeño F, Velasco R. Síndrome de Sweet asociado a adenocarcinoma gástrico. Actas Dermosifilogr. 1989;80:205–8.
- 29. Thiers BH, Sahn RE, Callen JP. Cutaneous manifestations of internal malignancy. CA Cancer J Clin. 2009;59:73–98.
- Colaco SM, Miller T, Ruben BS, Fogarty PF, Fox LP. IgM-lambda paraproteinemia with associated cutaneous lymphoplasmacytic infiltrate in a patient who meets diagnostic criteria for POEMS syndrome. J Am Acad Dermatol. 2008;58:671–5.
- 31. Talsania N, Harwood CA, Piras D, Cerio R. Paraneoplastic Acanthosis Nigricans: The importance of exhaustive and repeated malignancy screening. Dermatol Online J. 2010;15:16–8.
- Rubenstein M, Duvic M. Cutaneous manifestations of Hodgkin's disease. Int J Dermatol. 2006;45:251–6.
- Lakhani A, Maas L. Necrotizing panniculitis: a skin condition associated with acinar cell carcinoma of the pancreas. South Med J. 2008;101:554–5.

- Kraigher O, Brenner S. Eczema craquelé with purpura: a sign of internal malignancy or malabsorption syndrome? Cutis. 2009;83:75–6.
- Sparsa A, Boulinguez S, Liozon E, Roux C, Peyrot I, Doffoel-Hantz V, et al. Predictive clinical features of eczema craquelé associated with internal malignancy. Dermatology. 2007;215: 28–35.
- 36. Pierard GE, Quatresooz P. What do you mean by eczema craquelé? Dermatology. 2007;215:3-4.
- 37. Moore RL, Devere TS. Epidermal manifestations of internal malignancy. Dermatol Clin. 2008;26:17–29.
- Ennibi K, Rabhi M, Al Bouzidi A, Bahrouch L, Boudlal M, Zinebi A, et al. Acquired ichthyosis revealing an Hodgkin's disease. Rev Med Interne. 2008;29:418–20.
- Berrady R, Baybay H, Khammar Z, Lahlou M, Lamchachti L, Gallouj S, et al. Acquired ichthyosis and haematological malignancies: five cases. Ann Dermatol Venereol. 2012;139:9–14.
- Andriamanantena D, Boye T, Gervaise A, Vieu C, Splingard B, Dot JM, et al. An unusual paraneoplastic manifestation in lung cancer: eosinophilic erythroderma. Rev Pneumol Clin. 2009;65:32–5.
- 41. Yosipovitch G. Chronic pruritus: a paraneoplastic sign. Dermatol Ther. 2010;23:590-6.
- 42. Dalle S, Merle P, Gouillat C, Thomas L. Hepatocellular carcinoma revealed by prurigo. Ann Dermatol Venereol. 2006;133: 243–5.
- Sánchez-Estella J, Yuste M, Santos JC, Alonso MT. Hipertricosis lanuginosa adquirida paraneoplásica. Actas Dermosifilogr. 2005;96:459–61.
- Vulink AJ, ten Bokkel Huinink D. Acquired hypertrichosis lanuginosa: a rare cutaneous paraneoplastic syndrome. J Clin Oncol. 2007;20:1625–6.
- Díez-Caballero N, Blanco G, Fournier D, Hernando F, Jarabo JR, López E. Alternativas actuales en el tratamiento de la hiperhidrosis. Dermatología-Información y avances. 2006 (mayo):4–11.
- Callejas MA, Grimalt R. Hiperhidrosis. Visión actual. Clin Dermatol. 2009;9:8–19.

- Yuste M, Santos JC, Sánchez-Estella J, Alonso MT. Edema facial en síndrome de vena cava superior: descripción de dos casos. Med Cutan Iber Lat Am. 2004;32:254–8.
- 48. Kebria MM, Belinson J, Kim R, Mekhail TM. Malignant acanthosis nigricans, tripe palms and the sign of Leser-Trélat, a hint to the diagnosis of early stage ovarian cancer: A case report and review of the literature. Gynecol Oncol. 2006;101:353–5.
- Bursztejn AC, Doumat-Batch F, Granel-Brocard F, Perrin A, Cuny JF, Barbaud A, et al. Sézary syndrome and Leser-Trélat sign: a chance association? Ann Dermatol Venereol. 2008;135:287–90.
- Schwartzberg JB, Ricotti Jr CA, Ballard CJ, Nouri K. Eruptive dermatosis papulosa nigra as a possible sign of internal malignancy. Int J Dermatol. 2007;46:186–7.
- 51. Janniger EJ, Schwartz RA. Florid cutaneous papillomatosis. J Surg Oncol. 2010;102:709–12.
- Singhi MK, Gupta LK, Bansal M, Jain V, Kachhawa D. Florid cutaneous papillomatosis with adenocarcinoma of stomach in a 35 year old male. Indian J Dermatol Venereol Leprol. 2005;71:195–6.
- Csete B, Moezzi M, Lengyel ZS, Hodosi B, Zombai E, Battyani Z. Florid Cutaneous papillomatosis leading to social exclusion. Br J Dermatol. 2005;153:664–99.
- Zustovich F, Lombardi G, Cartei G. Paraneoplastic diffuse cutaneous papillomatosis. J Eur Acad Dermatol Venereol. 2009;23:220–1.
- Woo VL, Abdelsayed R. Oral manifestations of internal malignancy and paraneoplastic syndromes. Dent Clin North Am. 2008;52:203–30.
- 56. Walne AJ, Dokal I. Advances in the understanding of dyskeratosis congenita. Br J Haematol. 2009;145:164-72.
- Vucićević-Boras V, Kotrulja L, Cekić-Arambasin A, Pirkić A, Vucić M. Pachyonychia congenita. Case report. Minerva Stomatol. 2005;54:691–4.
- Ginarte M, Monteagudo B, Toribio J. Yellow nail syndrome and lung lymphoma. Clin Exp Dermatol. 2004;29:432–3.
- Morell L, Bassas-Vila J, Ferrándiz C. El síndrome de las uñas amarillas. Piel. 2010;25:504–6.