

Terapia fotodinámica como respuesta al reto de tratar una queratosis actínica en el área palpebral

Around 90% of nonmelanoma skin cancers arise on the head and neck and about 10% of these occur in the area of the eyelids.¹ Surgery continues to be the treatment of choice,² but concerns about the risk of postoperative complications, local recurrence, or a poor cosmetic and functional outcome have led to the investigation of alternative options, such as cryotherapy, radiation therapy, chemotherapy, retinoids, topical immunomodulators, and photodynamic therapy (PDT). The choice of treatment will depend on the age of the patient, the site and size of the tumor, and the experience of the dermatologist.

We present the case of an 82-year-old man who was seen for a desquamating, partially exophytic erythematous plaque of 1.5 cm in diameter that had developed on the right lower eyelid and affected the free border (Fig. 1A). Biopsy showed the lesion to be an actinic keratosis (Fig. 2A). Photodynamic therapy (PDT) was chosen for treatment in

accordance with the recommended protocol for the treatment of basal cell carcinoma.^{3,4} Topical methyl 5aminolevulinate cream (Metvix) was applied to the lesion. The cream was removed after 3 hours and uptake by the lesion was confirmed with the aid of a Wood lamp. A sterile, opaque black plastic shield was used to protect the eve: topical anesthetic eye drops (0.1% tetracaine hydrochloride plus 0.4% oxybuprocaine hydrochloride) should be instilled into the eye 5 minutes before inserting the shield, and a viscoelastic substance such as Gonioftal gel (latex-free hydroxyethylcellulose) should be used to minimize contact with the surface of the eye. The lesion was infiltrated with local anesthetic (1% mepivacaine) and then illuminated using a light-emitting diode lamp with a wavelength of 634 nm (Aktilite; PhotoCure, Galderma), administering 37 J/cm^2 over a period of 8 minutes at a distance of 10 cm. The patient's sensation of burning was reduced by the application of fine sprays of thermal water or liquid nitrogen from a distance. After completing the treatment session. we removed the shield by pulling down on the lower eyelid, thus minimizing the risk of corneal injury, and the patient was prescribed chloramphenicol eye drops for administration every 8 hours for the first 3 days. A second treatment session was performed 2 weeks later. The therapy was well tolerated and in the treated area there was only mild ervthema and edema, which resolved within a few days.

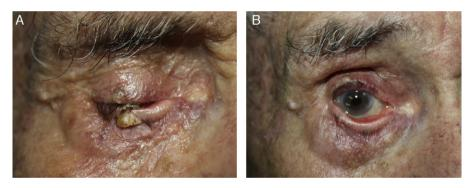

Figure 1 A, Clinical image before treatment, showing the presence of a tumor on the free border of the lower right eyelid. B, Final result at 6 months, after 2 sessions of photodynamic therapy and curettage of the residual lesion.

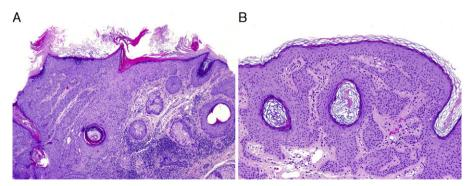

Figure 2 A, Histology showing the presence of hyperkeratosis alternating with parakeratosis and atypical keratinocytes occupying part of the thickness of the epidermis. B, Histology of the residual lesion. Observe the presence of epidermal acanthosis and corneal pseudocysts typical of seborrheic keratosis.

^{*} Please cite this article as: Toledo- Alberola F, et al. Terapia fotodinámica como respuesta al reto de tratar una queratosis actínica en el área palpebral. Actas Dermosifiliogr. 2012;103:938–9.

There was a marked reduction in the size of the lesion. Subsequent treatment with imiquimod 5% cream 3 times a week for 4 weeks produced no inflammation or improvement, and curettage biopsy was therefore performed for histological study, with electrocoagulation of the residual lesion (Fig. 1B). The biopsy revealed only seborrheic keratosis (Fig. 2B).

The incidence of actinic keratosis on the eyelids has increased in the last 2 decades. PDT has been shown to be effective in the treatment of basal cell carcinoma, actinic keratosis, and Bowen disease. A recently published case series described the effectiveness of PDT for patients with tumors on the eyelids.¹ The authors of that report recommended initial curettage of the lesion, the use of topical methyl 5-aminolevulinate, and repetition of the treatment after a week. PDT offers better cosmetic and functional results and is associated with a lower morbidity and cost than surgery.⁵ One of the important limitations of this treatment is the risk of phototoxic eye damage and the need for follow-up due to the long-term risk of recurrence.

Another effective therapeutic option in selected cases is topical imiquimod 5% cream. Its application 5 times a week for 6 weeks has been shown to be effective in the treatment of periocular tumors.⁶ However, its use is controversial in tumors situated at less than 5 mm from the free border of the eyelid because of the possibility of local adverse effects.

Our patient presented a satisfactory clinical course after PDT, with only a residual seborrheic keratosis that remained present after treatment. In conclusion, we must insist that tumors in the area of the eyelids are a therapeutic challenge for the dermatologist. Surgery continues to be the treatment of choice for tumors situated in areas difficult to treat,

References

- Togsverd-Bo K, Hædersdal M, Wulf HC. Photodynamic therapy for tumors on the eyelid margins. Arch Dermatol. 2009;145:944–7.
- deSousa J-L, Leibovitch I, Malhotra R, O'Donnell B, Sullivan T, Selva D. Techniques and outcomes of total upper and lower eyelid reconstruction. Arch Ophthalmol. 2007;125:1601–9.
- Braathen LR, Szeimies RM, Basset-Seguin N, Bissonnette R, Foley P, Pariser D, et al. Guidelines on the use of photodynamic therapy for nonmelanoma skin cancer: an international consensus. International Society for Photodynamic Therapy in Dermatology, 2005. J Am Acad Dermatol. 2007;56:125–43.
- Kotimäki J. Photodynamic therapy of eyelid basal cell carcinoma. J Eur Acad Dermatol Venereol. 2009;23:1083–7.
- Vanaclocha F, Daudén E, Badía X, Guillén C, Conejo-Mir JS, Sainz de Los Terreros M, et al. Cost-effectiveness of treatment of superficial basal cell carcinoma: surgical excision vs imiquimod 5% cream. Br J Dermatol. 2007;156:769–71.
- Choontanom R, Thanos S, Busse H, Stupp T. Treatment of basal cell carcinoma of the eyelids with 5% topical imiquimod: a 3-year follow-up study. Graefes Arch Clin Exp Ophtalmol. 2007;245:1217–20.

F. Toledo- Alberola,* I. Belinchón-Romero, J. Guijarro-Llorca, P. Albares-Tendero

Servicio de Dermatología, Hospital General Universitario de Alicante, Alicante, Spain

* Corresponding author.

E-mail address: ftoledo@coma.es (F. Toledo- Alberola).

Primary Cutaneous Aspergillosis Complicating Tumor Necrosis Factor- α Blockade Therapy in a Patient With Psoriasis^{ppha}

Aspergilosis cutánea primaria que complica el tratamiento con inhibidores del factor de necrosis tumoral α en un paciente con psoriasis

To the Editor:

A 52-year-old male farmer with a history of generalized plaque psoriasis and psoriatic arthritis was being treated with etanercept 50 mg once weekly for 3 years with a good response. He presented to our department with painful erythematous nodular lesions on the right forearm (Fig. 1A)

and in the left periorbital region (Fig. 1B). The lesions had appeared 10 days earlier, following a rabbit bite on the forearm. There were no associated systemic symptoms or fever.

A cutaneous biopsy was performed, and as we suspected a fungal infection, the patient was started on itraconazole 100 mg twice daily and etanercept was withdrawn. The biopsy showed an inflammatory infiltrate consisting primarily of polymorphonuclear cells forming abscess-like areas (Fig. 2). Periodic acid-Schiff (PAS) and Grocott-Gomori methenamine-silver staining did not reveal any fungi, but skin culture on solid Sabouraud medium with gentamicin and chloramphenicol ($25 \,^{\circ}$ C) revealed *Aspergillus fumigatus* (Fig. 3). The potassium hydroxide (KOH 10%) test did not show hyphae in the microbiological sample and the polymerase chain reaction (PCR) for fungal DNA in the skin was negative. Blood tests and the chest X-ray were normal.

The lesions resolved completely with 4 weeks of treatment with itraconazole. One week after the end of treatment, the patient restarted etanercept and developed no further lesions.

Aspergillus species are ubiquitous and infection occurs most commonly in immunosuppressed individuals,¹⁻³ like our patient; indeed, after *Candida* species, these fungi are

^{*} The work should be attributed to: Department of Dermatology and Venereology, Centro Hospitalar de São João EPE, Porto, Portugal.